


22500545728

200.0000

Med
K51545



Digitized by the Internet Archive
in 2017 with funding from
Wellcome Library

<https://archive.org/details/b2982011x>

Topographical Anatomy
of the Dog

All rights reserved

Topographical Anatomy of the Dog

BY

O. CHARNOCK BRADLEY

M.D., D.Sc., F.R.C.V.S.

PRINCIPAL, ROYAL (DICK) VETERINARY COLLEGE, EDINBURGH; LECTURER
ON COMPARATIVE ANATOMY, UNIVERSITY OF EDINBURGH

THIRD EDITION

OLIVER AND BOYD

EDINBURGH: TWEEDDALE COURT

LONDON: 33 PATERNOSTER ROW, E.C.

1935



14753437

| | |
|-------------------------------|----------|
| WELLCOME INSTITUTE LIBRARY | |
| Coll. | WelMOmec |
| Coll. | |
| No. | V |
| | |
| | |
| | |

TO
THOMAS GOODALL NASMYTH
M.D., D.Sc., F.R.C.S.E.

PREFACE

ADVANTAGE has been taken of the opportunity afforded by the issue of a new edition to make such alterations, emendations and additions as the use of this book as a dissection-manual has shown to be desirable. The whole text has been revised, certain parts have been rewritten, and new matter has been added. Many of the illustrations that appeared in former editions have been replaced by new figures, and a number of new illustrations have been added.

Thanks are due, and are now gratefully tendered to my colleagues Major T. Grahame and Mr J. A. Taylor for valuable suggestions and ungrudging help, and to Mr C. E. Pierce for the patience and care given to the preparation of the drawings for the new illustrations.

O. C. B.

October 1935.

ILLUSTRATIONS

| FIG. | | PAGE |
|------|--|------|
| 1. | Diagram of the brachial plexus | 5 |
| 2. | Dissection of the penis | 9 |
| 3. | Longitudinal section of the glans penis | 10 |
| 4. | The sheath of the rectus abdominis muscle | 15 |
| 5. | Dissection of the abdomen and thorax | 19 |
| 6. | Dissection of the abdomen and thorax | 20 |
| 7. | Dissection of the abdomen and thorax | 21 |
| 8. | Transverse section of the abdomen | 22 |
| 9. | Transverse section of the abdomen | 23 |
| 10. | Transverse section of the abdomen | 24 |
| 11. | The cranial mesenteric artery and its branches | 28 |
| 12. | Transverse section of the thorax | 35 |
| 13. | Transverse section of the thorax | 36 |
| 14. | Visceral surface of the liver | 39 |
| 15. | The spleen | 40 |
| 16. | Dissection of the male abdomen and thorax | 42 |
| 17. | The cœliac artery and its branches | 43 |
| 18. | The portal vein and its tributaries | 45 |
| 19. | Lateral surface of the right lung | 47 |
| 20. | Medial aspect of the right lung | 48 |
| 21. | Lateral surface of the left lung | 49 |
| 22. | Medial aspect of the left lung | 50 |
| 23. | Left aspect of the heart | 53 |
| 24. | Right aspect of the heart | 54 |
| 25. | Longitudinal section of the heart. Left segment | 58 |
| 26. | Longitudinal section of the heart. Right segment. | 59 |
| 27. | Bronchi and their branches | 64 |
| 28. | Diagram of the thoracic duct | 67 |
| 29. | Diagram of part of the sympathetic nervous system | 68 |
| 30. | Diagram of the connections of the caudal cervical and first thoracic ganglia | 69 |
| 31. | Diagram of the gall-bladder and its associated ducts | 71 |
| 32. | Dissection of the female abdomen | 74 |
| 33. | Dissection of the male abdomen | 77 |
| 34. | Renal artery and renal pelvis | 79 |
| 35. | Dissection of the inguinal region and the medial aspect of the thigh | 85 |
| 36. | Dissection of the medial aspect of the thigh | 87 |
| 37. | Superficial dissection of the gluteal region and lateral aspect of the thigh | 92 |
| 38. | Deep dissection of the gluteal region and lateral aspect of the thigh. | 93 |
| 39. | Diagram of the arteries of the dorsum of the pes | 97 |
| 40. | Diagram of the nerves of the dorsum of the pes | 98 |
| 41. | Dissection of the lateral aspect of the leg | 101 |

| FIG. | | PAGE |
|------|---|------|
| 42. | Transverse section across the middle of the leg | 103 |
| 43. | Dissection of the medial aspect of the leg | 104 |
| 44. | Diagram of the plantar arteries of the pes | 110 |
| 45. | Diagram of the plantar nerves of the pes | 111 |
| 46. | Interior of the anal part of the rectum | 118 |
| 47. | Dissection of the male pelvis | 120 |
| 48. | Diagram of the lumbo-sacral plexus | 125 |
| 49. | Dissection of the female pelvis | 128 |
| 50. | Superficial dissection of the shoulder and arm | 131 |
| 51. | Dissection of the shoulder and neck | 133 |
| 52. | Dissection of the medial aspect of the shoulder and arm | 135 |
| 53. | Dissection of the lateral aspect of the shoulder and arm | 139 |
| 54. | Dissection of the lateral aspect of the forearm | 141 |
| 55. | Dissection of the medial aspect of the forearm | 145 |
| 56. | Tendons of the dorsum of the manus | 146 |
| 57. | Transverse section across the middle of the forearm | 147 |
| 58. | Diagram of the nerves of the dorsum of the manus | 148 |
| 59. | Diagram of the volar nerves of the manus | 150 |
| 60. | Diagram of the dorsal arteries of the manus | 152 |
| 61. | Diagram of the volar arteries of the manus | 155 |
| 62. | The muscles of the back | 162 |
| 63. | Dissection of the junction of the thorax and neck | 164 |
| 64. | Dissection of the neck | 166 |
| 65. | Dissection of the ventral aspect of the neck | 168 |
| 66. | Dissection of the ventral aspect of the neck | 169 |
| 67. | The deep muscles of the neck | 173 |
| 68. | Dissection of the region of the pharynx and larynx | 184 |
| 69. | Lateral aspect of the pharynx and tongue | 185 |
| 70. | The permanent teeth | 194 |
| 71. | The tongue and pharynx | 197 |
| 72. | The cartilages of the larynx | 200 |
| 73. | Dissection of the larynx. Lateral aspect | 203 |
| 74. | Dissection of the larynx. Dorsal aspect | 204 |
| 75. | Dissection of the larynx | 205 |
| 76. | Dissection of the orbit | 213 |
| 77. | The cartilages of the nose | 226 |
| 78. | Transverse section of the nose | 227 |
| 79. | Cauda equina | 232 |
| 80. | Diagram of a transverse section of the spinal cord | 234 |
| 81. | Transverse sections of the spinal cord at different levels | 235 |
| 82. | The base of the brain | 237 |
| 83. | Arteries at the base of the brain | 239 |
| 84. | Lateral surface of the cerebral hemisphere | 243 |
| 85. | Dorsal aspect of the cerebral hemisphere | 244 |
| 86. | Medial aspect of the cerebral hemisphere | 245 |
| 87. | Median sagittal section of the brain | 246 |
| 88. | Dissection to show the corpus callosum, lateral ventricle, etc. | 248 |
| 89. | Dissection to show the lateral ventricles, mid-brain and floor of the fourth ventricle | 251 |
| 90. | Lateral aspect of the mid-brain and hind-brain | 253 |
| 91. | Diagram of the tympanum and internal ear | 263 |

TOPOGRAPHICAL ANATOMY OF THE DOG

THE dissection of the dog is best begun with the animal lying on its back. If the subject is a female, the mammary glands should be examined as far as possible before any dissection is carried out.

The Mammary Glands (*Mammæ*).—The mammary glands of the dog are eight to ten in number, arranged in a double row—often asymmetrical—along the ventral aspect of the thorax and abdomen. When ten glands are present, they can generally be designated as four thoracic, four abdominal, and two pubic.

Though nipples are present in both sexes, mammary glands, as such, are seldom demonstrable in the male. Even in the female, except during the period of lactation, the *mammæ* do not generally form very distinct projections.

Each *nipple* (*papilla mammæ*) is conical in form, covered with hairless skin, and pierced at its apex by numerous (eight to twelve) openings. Each small orifice leads to a *milk canal* (*ductus lactiferus*), which traverses the length of the teat from a *milk sinus* (*sinus lactiferus*) at its base.

Dissection.—Make a longitudinal incision along the mid-ventral line from the middle of the neck to near the external genital parts, and a transverse incision from the medial aspect of one elbow to a corresponding point on the opposite limb. Two short and two long flaps of skin should now be reflected. In doing this, be careful to avoid removal of the mammary glands. On arriving at the base of the nipple, make a circular cut through the skin so as to leave the teat uninjured and attached to its gland. In turning outwards the flaps in the neck, avoid removal of the cutaneous muscle, which here forms a thin layer of transverse fibres.

If the mammary glands are not active the gland-tissue will be scanty and form merely a thin layer under the skin. Generally the thoracic glands are separate from each other, while those over the abdomen appear to be confluent. The character of the glands is much more obvious during lactation, when they form a continuous, lobulated sheet stretching from the cranial border of the pectoral muscles to the neighbourhood of the external genital parts.

Dissection.—Remove the thoracic mammary glands and define the pectoral muscles. Then proceed with the dissection as in the male.

Dissection of the Male.—If the subject is a male, make an incision along the mid-ventral line from the middle of the neck to the prepuce. Then make a transverse incision from the medial aspect of one elbow to a similar point on the opposite limb. Turn back four flaps of skin. In doing so, an extensive but thin subcutaneous muscular sheet—*m. cutaneus*—will be exposed in the neck, where its fibres are transverse, and over the abdomen, where they are oblique.

Define the pectoral muscles.

In clearing the fascia from the pectoral muscles note small vessels and nerves (about six), which appear close to the mid-ventral line and proceed laterally over the surface of the muscles. The vessels are the perforating branches of the internal thoracic artery. In the xiphoid region an artery and vein (branches of the cranial epigastric vessels) appear from under the border of the deep pectoral muscle, and run obliquely in a caudo-lateral direction to supply the mammary region. These are larger in the female.

M. pectoralis superficialis.—In the main the fibres of the superficial pectoral muscle run transversely to the long axis of the body. The origin of the muscle is from the first two segments of the sternum and from the septum between it and its fellow muscle, and its insertion—hidden as yet by the brachio-cephalic muscle—is to the line on the humerus running distalwards from the tuberculum majus.

Crossing the superficial pectoral muscle close to its insertion, and lying in a narrow space bounded by this and the brachio-cephalic muscle, are two vessels: namely, a communicating branch from the cephalic vein to the external jugular vein, and the deltoid ramus of the thoraco-acromial artery.

Dissection.—Reflect the superficial pectoral muscle by cutting across it close to its origin, and notice in doing so that the muscle increases in thickness towards its cranial border. Clean the surface of the deep pectoral muscle and dissect the various structures lying in a triangular space at the root of the neck. In reflecting the superficial muscle observe its nerve of supply (from the brachial plexus) bending round the cranial border of the deep pectoral muscle, accompanied by the pectoral ramus of the thoraco-acromial artery and its satellite vein.

M. pectoralis profundus.—The deep pectoral muscle is much more extensive than the superficial member of the same group. Consequently, a considerable extent of it is visible before the superficial muscle is reflected. Its fibres are disposed with a varying degree of obliquity. The most caudal fibres are the most oblique. The caudal border of the muscle is rendered somewhat indefinite from the presence of a narrow band sometimes isolated, and always separable, from the rest.

The origin of the muscle is from the sternum from the level of the second costal cartilage to the xiphoid process. Its insertion is into the lesser (medial) tubercle (tuberculum minus) of the humerus, and, by means of a thin tendon that crosses the origin of the biceps, to the greater (lateral) tubercle (tuberculum majus) also. The most caudal fibres of the muscle are connected with the cutaneous muscle of the abdomen.

At the root of the neck is a triangular space of some moment on account of the structures contained therein. The lateral limit of the space is formed by the brachio-cephalic muscle. Medially the sterno-cephalic muscle forms its boundary; while its base—caudal in position—lies at the edge of the pectoral muscles.

Within the space will be found the external jugular vein, a branch of the cephalic vein, the omo-cervical arterial and venous trunks, and the nerves to the superficial pectoral and brachio-cephalic muscles. In the depths of the triangle is part of the brachial plexus of nerves.

All these structures will be more fully exposed during the dissection of the axillary space.

Dissection.—Reflect the deep pectoral muscle by cutting through it a short distance from its origin. This exposes the axillary space, the structures in which should be cleaned with great care. In reflecting the muscle, a lymph-gland (the axillary) will be found lying over the distal part of the teres major and between this and the pectoral muscle. Branches from the brachial plexus of nerves should also be noted bending round the axillary vessels to sink into and supply the deep pectoral muscle.

Axilla.—The axilla is bounded laterally by the scapula and the subscapular muscle, and medially by the chest-wall and the muscles clothing it. In the natural condition the space can scarcely be said to exist except as a narrow chink filled by areolar and fatty tissue; but on dissection its medial and lateral walls are separated from each other and a definite space is produced. Dorsally the two walls meet at a very acute angle; ventrally, however, they diverge slightly, and the floor of the space is defined by the pectoral muscles. Cranially the axilla communicates with the neck; whereas caudally it is closed in by the latissimus dorsi and cutaneous muscles. The principal contents of the space are the axillary vessels and the brachial plexus of nerves.

V. et a. axillaris.—The axillary vessels are among the structures first exposed on reflecting the deep pectoral muscle. The vein drains the blood from the limb, and joins the external jugular vein at the entrance to the chest, thus constituting one of the roots of the innominate vein. Its chief collateral tributaries are the external thoracic, subscapular and omo-cervical veins, and small vessels from the pectoral muscles. Occasionally the omo-cervical venous trunk joins the jugular direct. Of the tributaries the subscapular vein is by far the largest, its volume depending mainly upon the circumstance that it receives the cephalic vein.

The axillary artery is a continuation of the subclavian artery. Commencing on a level with the first rib, it runs down the limb as far as the tendon of insertion of the teres major muscle. Most of its branches will be examined in connection with the scapular and arm regions, but two should now be noted as supplying the

pectoral muscles and their neighbourhood. These are the thoraco-acromial and external thoracic arteries.

A. thoracoacromialis.—The thoraco-acromial artery soon divides into two branches, a *ramus deltoideus* and a *ramus pectoralis*. Both of these have been already noted in connection with the dissection of the pectoral muscles. Very often the deltoid ramus arises from the omo-cervical trunk.

A. thoracica externa.—The external thoracic artery arises some little distance from the border of the first rib, supplies the pectoral muscles, and runs along the deep face of the deep pectoral muscle to end in the cutaneous muscle over the abdomen.

Truncus omocervicalis.—The omo-cervical trunk is a branch of the subclavian artery. Arising within the first rib, it passes medial to the axillary artery and the brachial plexus to divide before long into the ascending cervical and transverse scapular arteries.

The *ascending cervical artery* (a. cervicalis ascendens) runs for a distance on the medial surface of the brachio-cephalic muscle, and finally enters the substance of this muscle.

The *transverse scapular artery* (a. transversa scapulæ) passes towards the cranial border of the subscapular muscle and divides into several branches, the main one of which accompanies the suprascapular nerve.

N. phrenicus.—The phrenic nerve will be found between the axillary vein and artery dorsal to the omo-cervical arterial trunk. It arises by three roots from the ventral divisions of the fifth, sixth, and seventh cervical nerves, and leaves the present dissection by entering the thorax. Later, it will be traced to the diaphragm to which it carries motor (possibly also sensory) impulses.

Dissection.—Cut across the axillary vessels, close to the first rib. This allows of a more complete inspection of the brachial plexus.

Plexus brachialis.—The brachial plexus is a complex arrangement of nerves formed by branches from the last three cervical and the first two thoracic nerves. It is placed between the axillary vessels and scalenus muscle.

Its branches are: *Nerve to the brachio-cephalic muscle*, n. *suprascapularis*, n. *subscapularis*, n. *musculocutaneus*, n. *axillaris*, n. *radialis*, n. *medianus*, n. *ulnaris*, n. *thoracodorsalis*, nn. *pectorales*, and n. *thoracalis longus*.

Most of these will be examined in the dissection of the limb; but the following points should be noted at the present moment. The pectoral nerves (nn. pectorales) are mainly distributed to the pectoral muscles, but one of them supplies the skin and cutaneous muscle on the side of the chest and abdomen. The thoraco-dorsal nerve (n. thoracodorsalis) supplies the latissimus dorsi muscle.

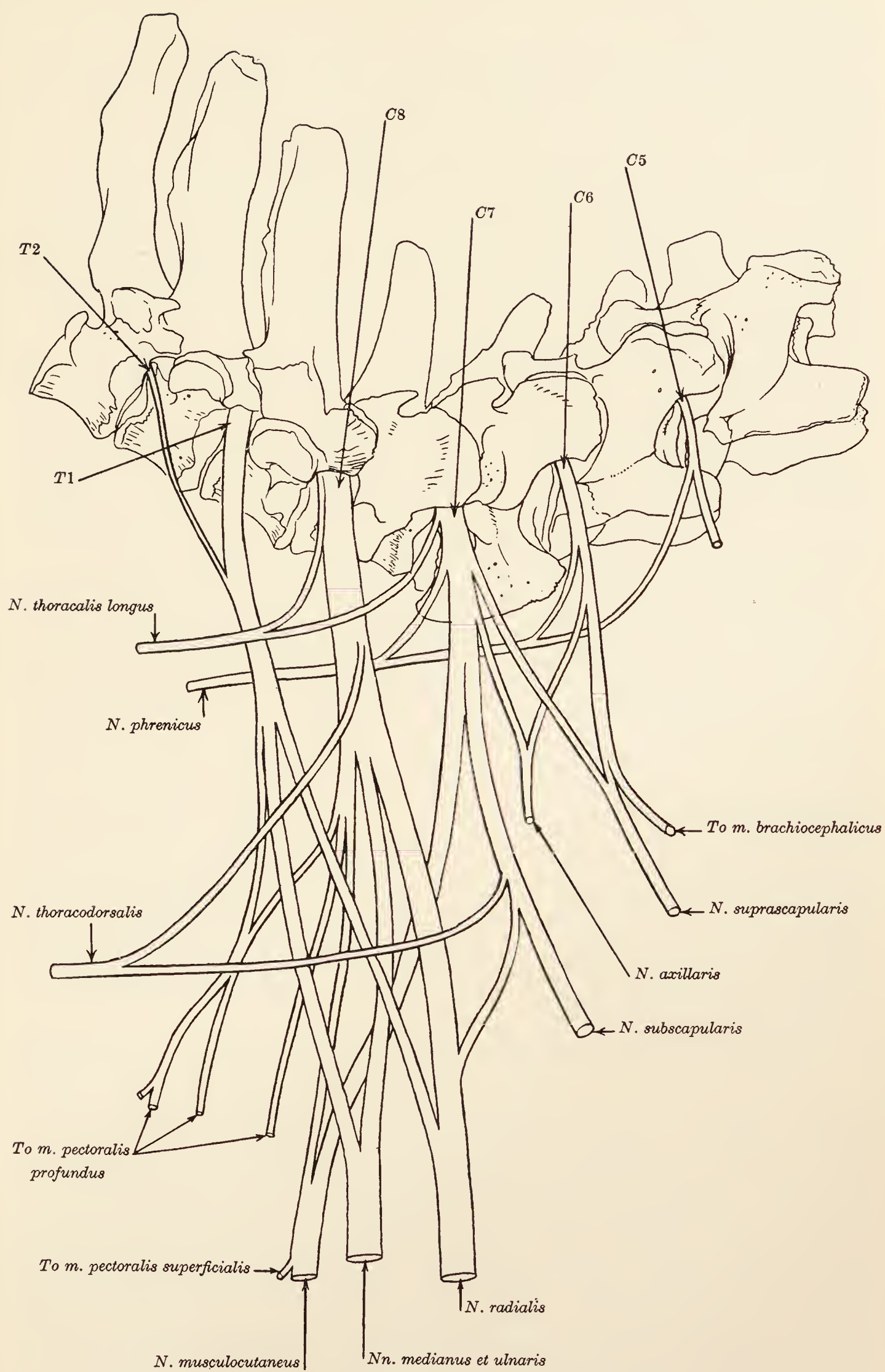

FIG. 1.—Diagram of the brachial plexus.

If the subject is a male the external genital organs should next be dissected.

External Genital Parts (*Partes genitales externæ*).—The male external genital parts consist of the scrotum, the penis, and the prepuce.

The *scrotum* is a membranous bag with a double cavity in which the testes are lodged. It lies between the thighs, and forms a rounded prominence crossed in a cranio-caudal direction (usually obliquely) by a shallow groove in which a faint line, the *raphe scroti*, may be detected. The skin of the scrotum is thin and provided with comparatively few hairs.

Dissection.—Make an incision through the skin along the raphe of the scrotum, and expose the underlying tissues.

The wall of the scrotum can be resolved into three or four layers. Of these the most superficial consists of skin. Under this is a sheet of fibrous and muscular tissue known as the *tunica dartos*, which, with its fellow of the other side, forms the median septum between the two scrotal cavities—the *septum scroti*.

Removal of the dartos exposes a very ill-defined *scrotal fascia*, covering the innermost layer of the scrotal wall, the *tunica vaginalis*.

The *tunica vaginalis* consists of a fibrous lamina lined with a serous membrane. The fibrous layer of the tunic is continuous with the fascia covering the deep face of the transverse abdominal muscle, and is in the form of an elongated pear-shaped sac the narrow tubular neck of which is connected with the superficial end of the inguinal canal. Along the dorsal face of the narrower part of the sac there is a muscular slip, the *external cremaster muscle* (m. cremaster externus), associated with the internal oblique muscle of the abdominal wall, on the one hand, and terminating, on the other hand, in an aponeurosis that fuses with the fibrous layer of the vaginal tunic.

The thin serous lining of the vaginal tunic is continuous, through the inguinal canal, with the peritoneum. Like other serous membranes it is composed of a parietal and a visceral part, between which is the potential *vaginal cavity* (cavum vaginale), connected with the peritoneal cavity through the narrow *vaginal ring* (annulus vaginalis). The parietal portion of the serous layer of the tunic lines and is intimately adherent to the fibrous layer, and thus forms a smooth, moist, and glistening lining to the scrotum. The visceral part will be described after an examination of the testis and its surroundings has been made.

Dissection.—Cut through the tunica vaginalis with a pair of scissors, and examine the interior and contents of the scrotum.

Testis and Epididymis.—The testes are two oval organs slightly flattened laterally (especially on the medial surface), each

lodged in its own compartment of the scrotum. The long axis of each testis is oblique, and runs upwards and backwards. The two surfaces, medial and lateral, are smooth and convex, as is also the ventral border. The dorsal border and the two extremities are connected with the epididymis and the spermatic cord.

The epididymis of the dog is relatively large. It consists of an elongated, laterally compressed mass formed by the tortuous windings of a long tube held together by dense connective tissue and covered by the tunica vaginalis. The *body* (corpus epididymidis), or main part of the structure, lies dorsal to the testis. The cranial and caudal ends, known respectively as the *head* (caput epididymidis) and the *tail* (cauda epididymidis), are adherent to the extremities of the testis. The cauda is also firmly bound to the wall of the scrotum. From the cauda the *ductus deferens* takes origin. The duct, at first somewhat convoluted but afterwards straighter, runs cranialwards to pass into the inguinal canal.

The Spermatic Cord (*Funiculus spermaticus*).—The spermatic cord consists of the ductus deferens and certain blood-vessels, nerves, and lymphatics. The vein within the cord is richly coiled and forms a prominent object (the pampiniform plexus), extending from the head of the epididymis into the inguinal canal. Partly buried within the venous mass is the internal spermatic artery.

The visceral part of the tunica vaginalis may now be followed. It is applied closely to the testis and epididymis, and dips in between these two organs to form a cavity, the *sinus epididymidis*, the entrance to which is lateral in position. Continued towards the inguinal canal, the tunic encloses the spermatic cord, from which and from the epididymis it is reflected as a thin membrane (containing fine nerve filaments) that effects continuity between the parietal and visceral parts of the tunic. It will be observed that the deferent duct is enclosed in a special fold of the tunic which is an offset from the covering of the other constituents of the spermatic cord.

The Prepuce (*Præputium*).—The prepuce is a tubular sheath of integument enclosing the glans of the penis, and, in the retracted state of this organ, circumscribing a cavity that communicates with the surface by a slit-like orifice. The prepuce consists of two layers: a double parietal layer, and a visceral layer intimately adherent to the glans penis. The superficial sheet of the parietal layer is composed of skin differing little from that of the neighbourhood. This should be reflected by making a longitudinal incision from the preputial orifice to the scrotum. Care must be taken to preserve the preputial muscle (m. præputialis) that, as a flattened band, springs from the abdominal aponeurosis in the xiphoid region, and runs immediately under the skin to

form a loop of decussating fibres about the orifice of the prepuce.

If the deep sheet of the parietal layer be now slit open with a pair of scissors, its resemblance to mucous membrane will be manifest. The surface looking towards the penis is longitudinally folded and studded with irregular rows of flattened, rounded elevations caused by masses of lymphoid tissue. The membrane is directly continuous with the visceral layer of the prepuce, which extends over the glans penis to the urethral orifice where it meets the urethral mucous membrane.

It should now be noted that the prepuce is supplied with blood by the external pudendal artery.

Dissection.—The penis should now be freed from its surroundings as far as its root. In cleaning the organ, note and preserve a narrow, pale muscle, the retractor of the penis, running along its urethral surface from the anus to the vicinity of the glans. Preserve also the dorsal vessels and nerves that will be found on the opposite surface.

The Penis.—The penis consists of a middle part (the *body* or *corpus penis*), a *root* (*radix penis*) attached to the arch formed by the two ischial bones, and a free extremity (*glans penis*) of considerable length.

The term *dorsum penis* is applied to that aspect of the organ which is in contact with the gracilis muscles and the abdominal wall; whereas the opposite aspect is called the *urethral surface* (*facies urethralis*).

The body of the penis lies in the middle line, dorsal to the testes and crossed laterally and very obliquely by the narrow portion of the tunica vaginalis and the spermatic cord contained therein. It is composed of three bodies running parallel to each other.

The *corpora cavernosa penis*¹ are two rods of erectile tissue surrounded and bound together by a dense and thick fibrous envelope, the *tunica albuginea* [*corporum cavernosorum*], and separated from each other by a fibrous septum (*septum penis*). In the ischial region the two corpora diverge, each forming a *crus penis*, which is attached to the border of the ischium. From about the middle of the penis, the corpora are continued onwards as a bone, the *os penis*. This may be considered as formed by two narrow plates joined dorsally and diverging ventrally to enclose a groove in which the urethra lies. The caudal end of the bone is truncated. The cranial end is more pointed, and to it is appended a curved process composed of fibrous tissue of cartilage-like density.

The third erectile body of the penis is the *corpus cavernosum*

¹ These are sometimes described as a single body (*corpus cavernosum penis*) divided into two halves by the *septum penis*.

urethræ, associated, as its name indicates, with the urethra, and lodged in a groove on the urethral surface of the penis.

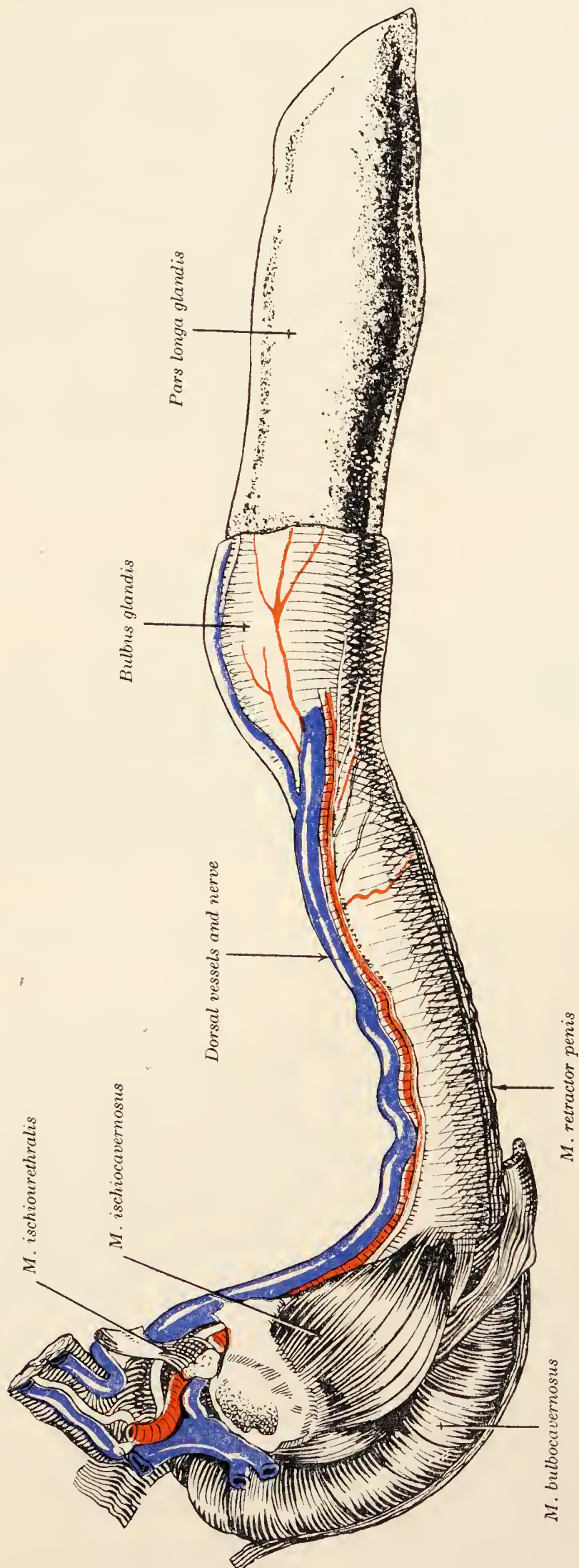

FIG. 2.—Dissection of the penis.

The two crura penis, forming the *radix penis*, are covered by the ischio-cavernous muscles. In the middle line, between the

crura, the corpus cavernosum urethræ forms a bi-lobed expansion, the *bulbus urethræ*, also covered by a muscle, the *m. bulbo-cavernosus*.

The glans penis of the dog is of considerable length. Thinnest about the middle, it expands at each end. The caudal expansion, known as the *bulbus glandis*, is large and developed on the dorsal side of the os penis. From it the dorsal veins of the penis take origin.

The rest of the glans (*pars longa glandis*) forms the free extremity of the penis and is more cylindrical in form than the bulbus glandis. Its terminal part is pointed and has the urethral orifice at its apex.

Superficially the bulbus glandis and pars longa glandis form a continuous unity, but dissection reveals a definite demarcation of, and structural difference in, their erectile tissues.

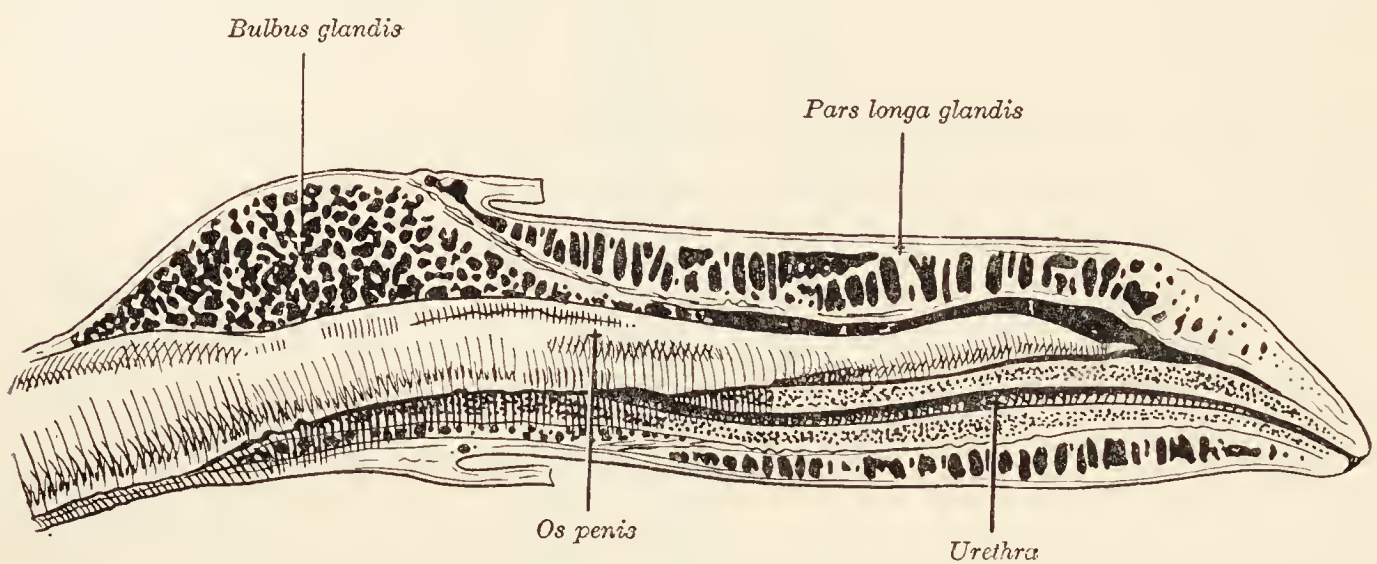

FIG. 3.—Longitudinal section of the glans penis.

Running along the urethral surface of the glans is a feeble fold of the visceral prepuce known as the *frænulum præputii*.

Vv. dorsales penis.—The two dorsal veins of the penis arise in the erectile tissue of the bulbus glandis. Running along the dorsum of the penis to its root, they bend round the border of the ischia and form the main roots of the internal pudendal veins.

Aa. dorsales penis.—The dorsal arteries of the penis lie lateral to the veins of the same name. Each forms the largest terminal branch of the internal pudendal artery of its own side, and, leaving the pelvis by curving round the border of the ischium, can be readily followed to the glans penis.

Nn. dorsales penis.—The dorsal nerves of the penis, branches of the pudendal, accompany the dorsal vessels, each nerve lying lateral to the artery that it follows.

Dissection.—Cut through the roots of the brachial plexus and clean up the ventral and lateral aspects of the thorax and abdomen. In doing this, first define the extent and attachments of the cutaneous muscle as far as the present dissection permits. Preserve the branches of the intercostal and lumbar vessels

and nerves that appear about midway between the mid-dorsal and mid-ventral lines of the trunk. Observe that the branch from the third or fourth intercostal nerve is of some size and crosses the border of the latissimus dorsi muscle to reach the lateral aspect of the arm. It is connected with a pectoral nerve from the brachial plexus.

In removing the remains of the prepuce of the male, or the mammæ of the female, take care not to destroy the external pudendal vessels and the external spermatic nerve, which may be found embedded in an accumulation of fat in the inguinal region. The artery and vein can generally be traced to an anastomosis with branches from the cranial epigastric vessels.

A group of lymph-glands will also be found in the inguinal region.

Several vessels and nerves pierce the abdominal wall. Of these the circumflex iliac vessels and the lateral cutaneous femoral nerve are the most conspicuous. They appear close to the angle of the ilium (*tuber coxæ*) and are distributed in the cutaneous muscle of the abdomen and in the skin over the lateral proximal part of the thigh. A little cranial to the point of appearance of the circumflex iliac vessels, the phrenico-abdominal artery pierces the oblique muscle of the abdomen. Branches of the ilio-inguinal and ilio-hypogastric nerves should also be noted and preserved.

A. pudenda externa.—The external pudendal artery is commonly a branch of the deep femoral, but it may arise from a common trunk (pudendo-epigastric) from which springs the caudal epigastric artery as well. The origin of the vessel cannot be examined at present. Crossing the spermatic cord medially, the artery runs towards the umbilicus and supplies the inguinal lymph-glands, the prepuce, and the surrounding skin. In the female it is larger and furnishes blood to some of the mammary glands and to the vulva.

N. spermaticus externus.—The external spermatic nerve is derived from the genito-femoral nerve. Appearing through the abdominal wall along with the external pudendal vessels, it crosses the spermatic cord and is expended in the external genital parts, or the mammary glands, and the skin of the inguinal region. It is sometimes connected with the ilio-inguinal nerve.

M. obliquus externus abdominis.—The external oblique is the most superficial muscle of the abdominal wall. Its origin is by digitations from the ribs from the fifth or sixth to the last, and from the lumbo-dorsal fascia. The muscular fibres run in a caudo-ventral direction as far as the border of the straight abdominal muscle. Here they give place to an aponeurosis that is attached to the linea alba. An important part of the aponeurosis stretches from the lateral angle of the ilium to the pubis near its symphysis. This constitutes the *inguinal ligament of Poupart* (ligamentum inguinale [Pouparti]), in association with which is the superficial opening of the inguinal canal. Opposite this opening the pectineus muscle takes part of its origin from the inguinal ligament. At the same point a thin reflection of the aponeurosis to take part in the formation of the scrotum should

be noticed. Medial to the inguinal canal, *i.e.* in the pubic region, the aponeurosis is thin and mixed with fibres from the other abdominal muscles.

From the aponeurosis of the oblique muscle a thin, ill-defined sheet is reflected on to the medial aspect of the thigh.

M. latissimus dorsi.—As its name indicates, this is a very broad muscle covering the dorso-lateral part of the thorax. Its origin is from the lumbo-dorsal fascia, by means of which it is attached to the spinous processes of the last seven thoracic vertebræ, and by fleshy strips from the last two or three ribs. Its insertion is by a flattened tendon into the crista tuberculi minoris of the humerus. The whole of the muscle cannot be conveniently examined at the present stage of the dissection.

M. transversus costarum.—This is a small, thin, irregularly triangular muscle placed over the union of the bony and cartilaginous segments of the first two or three ribs. Its origin is from the first rib, and its insertion, by means of a thin and not very sharply defined aponeurosis, is into the sternum from the third to the fifth or sixth costo-sternal joint.

Dissection.—Until such time as the inguinal canal has been examined, the abdominal wall should be dissected on one side only. Reflect the external oblique abdominal muscle after making two incisions. The first incision should be longitudinal and through the aponeurotic tendon of the muscle a short distance from the fleshy margin. The second incision must be transverse and through the fleshy part of the muscle about midway between the thigh and the last rib. Now turn the aponeurosis as far towards the middle line as possible. Note that, forming the medial boundary of the superficial opening of the inguinal canal, there is a stout band connected with the origin of the pectineus muscle. This is formed by a blending of the aponeuroses of the two oblique and the transverse abdominal muscles. Immediately cranial to this the external oblique aponeurosis can be reflected to the middle line (*linea alba*), but as the xiphoid region is approached the reflection becomes less and less complete owing to a fusion with the internal oblique aponeurosis.

M. obliquus internus abdominis.—Many of the fibres of the internal oblique muscle of the abdomen run in a cranio-ventral direction, but towards the region of the groin they become more and more transverse. The margin of the fleshy part of the muscle forms a sinuous curve, the most caudal part of which is superficial to the rectus muscle. The muscle has a dorsal attachment to the lumbo-dorsal fascia, the inguinal ligament, and the last two ribs. Ventrally it is continued as an aponeurosis in which two layers can be demonstrated.

The superficial layer assists the aponeurosis of the external oblique muscle in the formation of the superficial sheath of the rectus muscle, and thus reaches the *linea alba*. The fibres of the two aponeuroses become interwoven medial to an oblique line

stretching from the middle line of the body near the pubis to about the middle of the breadth of the rectus muscle at the costal arch.

The deep layer of the aponeurosis is incomplete and does not exist caudal to the umbilicus. As will be seen later, it blends with the aponeurosis of the transverse muscle of the abdomen to form the deep sheath of the rectus muscle.

Dissection.—Make a longitudinal incision through the superficial sheath of the rectus muscle along a line a few millimetres within the lateral edge of the muscle. The incision should be made with care as the sheath is not very thick. Turn the sheath towards the middle line, and in doing so observe its firm attachment to the tendinous inscriptions of the underlying straight muscle. Cut across the fleshy part of the internal oblique muscle in the same manner as was done with the external oblique. Reflect the transverse muscle of the ribs.

M. rectus abdominis.—The fibres of the straight muscle of the abdomen run parallel to the middle line of the body. Usually six tendinous inscriptions cross the muscle in an irregularly oblique manner. Of these one occurs on a level with the umbilicus; two are caudal, and three are cranial to this point. As has already been seen, the superficial sheath of the muscle is firmly adherent to the inscriptions.

The cranial attachments of the rectus muscle are by means of a thin aponeurotic tendon (partly covered by the expanded insertion of the m. transversus costarum) from the cartilage of the first rib, and from the sternal end of the cartilages of the ribs from the second to the seventh. In addition fleshy slips leave the sternal ends of the eighth and ninth ribs.

Caudally the muscle is attached to the border of the pubis.

Dissection.—Reflect the straight muscle by a transverse incision about the middle of its length, and thus expose the cranial and caudal epigastric vessels as well as certain intercostal and lumbar nerves and vessels.

A. epigastrica caudalis.—The caudal epigastric artery either arises independently from the deep femoral artery, or has an origin in common with the external pudendal. The artery lies on the deep face of the rectus muscle of the abdomen and runs in a cranial direction. It is accompanied by the caudal epigastric vein (v. epigastrica caudalis).

A. et v. epigastrica cranialis.—The cranial epigastric vessels appear between the xiphoid process of the sternum and the ninth or tenth costal cartilage. They follow a slightly oblique direction on the deep surface of the rectus muscle and anastomoses with the caudal epigastric vessels can usually be determined.

Nerves of the Abdominal Wall.—Lying deep to the internal oblique and rectus muscles on the one hand, and superficial to

the transverse muscle on the other, are branches of the last five thoracic and the first three lumbar nerves.

The last four *intercostal nerves* are derived from the ventral primary divisions of the ninth, tenth, eleventh, and twelfth thoracic nerves. They appear from beneath the costal arch, cross the surface of the transverse muscle, and disappear under the rectus. The *last thoracic nerve* is similarly disposed.

The *cranial* and *caudal ilio-hypogastric* and *ilio-inguinal nerves* arise from the ventral primary divisions of the first, second and third lumbar nerves respectively. Each nerve divides into a superficial and a deep branch; the former piercing the two oblique muscles to pass ventralwards on the surface of the external oblique about midway between the last rib and the ilium, the latter crossing the transverse muscle after the manner of the intercostal nerves.

M. transversus abdominis.—As the name suggests, the fibres of the transverse muscle of the abdomen run, for the most part, in a direction at right angles to the long axis of the body. Towards the inguinal region, however, the fibres assume a caudo-ventral obliquity. For the greater part of its length the margin of the fleshy part of the muscle fails to reach the edge of the rectus muscle, but about midway between the umbilicus and the pubis the margin of the transverse overlaps the ventral surface of the straight muscle.

The fibres of the transverse muscle arise from the extremities of the transverse processes of the lumbar vertebræ, and from the medial surface of the last four or five ribs and their cartilages.

The aponeurotic tendon that succeeds the fleshy part of the muscle, and by which it finds attachment to the linea alba, is blended with the deep layer of the internal oblique aponeurosis cranial to the umbilicus. Thus it shares in the formation of the deep sheath of the rectus muscle. Caudal to the umbilicus the aponeurosis becomes thin, and, about midway between the umbilicus and the pubis, suddenly changes from the deep to the superficial surface of the rectus.

The Sheath of the Rectus Muscle (*Vagina m. recti abdominis*).—The constitution of the sheath of the straight muscle can now be fully determined. Its superficial or ventral layer is mainly formed by the aponeuroses of the external and internal oblique muscles; but, in the inguinal region, to these is added the aponeurosis of the transverse muscle. The superficial layer, therefore, is complete and of considerable strength. The deep or dorsal layer of the sheath, on the contrary, is incomplete. Where the straight muscle lies over the costal cartilages no sheath interposes. From the region of the xiphoid process to a variable distance from the umbilicus the sheath is formed by the

aponeurosis of the transverse muscle and the deeper layer of the aponeurosis of the internal oblique muscle. Caudal to this the transverse aponeurosis alone forms the sheath to a point about midway between the umbilicus and the pubis where, the aponeurosis passing superficial to the rectus, the deep sheath becomes deficient.

Where the sheaths of the two recti muscles meet in the middle

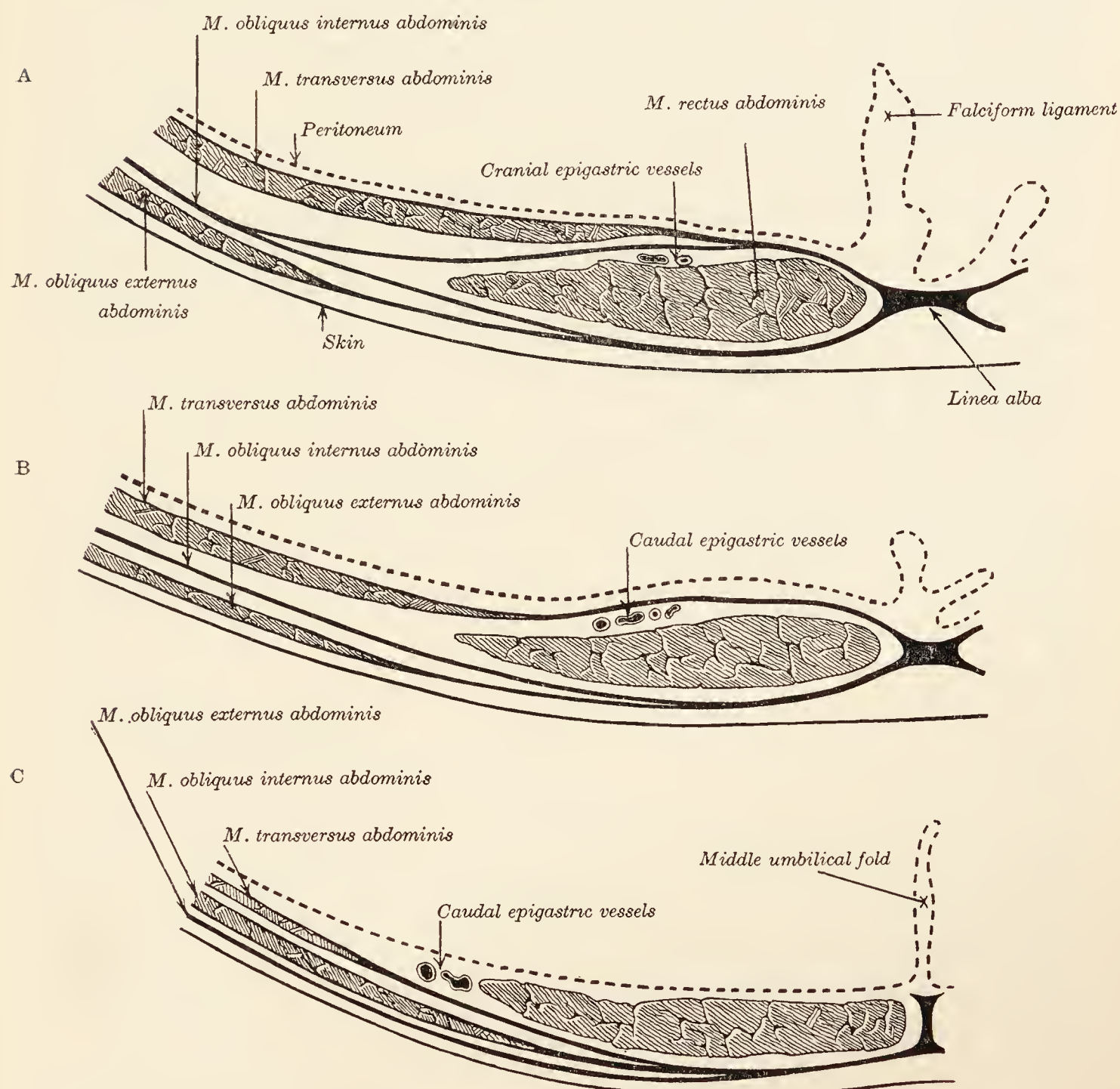

FIG. 4.—The sheath of the rectus abdominis muscle.
A. Cranial to the umbilicus. B. Caudal to the umbilicus. C. Near the pubis.

line a strong cord is formed. This, known as the *linea alba*, stretches from the xiphoid process of the sternum to the symphysis pubis. Composed of interlacing and decussating fibres derived from the aponeurosis of the oblique and transverse muscles, it is broadest in the xiphoid region, gradually narrowing towards the pubis. At a point on the linea alba, generally about two-thirds of the distance from the pubis to the xiphoid, is a scar, the *umbilicus*, marking the point of attachment of the umbilical cord of embryonic life.

The Inguinal Canal (*Canalis inguinalis*).—The inguinal canal is a passage through the abdominal wall in which lies the spermatic cord of the male or the round ligament of the female. In the male, moreover, the testis descends into the scrotum by way of the canal. The canal is lined by a tubular connection between the peritoneum of the abdomen and the tunica vaginalis of the scrotum. In direction it is oblique; its superficial extremity (*annulus inguinalis subcutaneus*) being caudal and medial to its deep extremity (*annulus inguinalis abdominalis*).

The canal should be examined on that side of the abdomen where the muscles are yet intact. Introduce a probe or glass rod into the canal, and clean, in the first place, the subcutaneous ring. This is an oval slit in the aponeurotic tendon of the external oblique muscle of the abdomen, its lateral boundary being formed by the stout part of the aponeurosis connected with the origin of the pectineus muscle. The medial boundary of the ring is formed by the combined aponeuroses of the external and internal oblique and the transverse muscles.

The canal itself has a length of some 30 mm. It crosses the lateral border of the rectus muscle obliquely, and, near the subcutaneous ring, runs along the grooved surface of the inguinal ligament (Poupart's ligament). The canal may be considered to have a ventral and a dorsal wall. The ventral (superficial) wall throughout the whole of its extent is formed by the aponeurosis of the external oblique, and, throughout the greater part of its extent, by the fleshy part of the internal oblique muscle also. Close to the abdominal ring, some fibres of the transverse muscle may assist in the formation of this wall, but more commonly the abdominal ring occurs solely in the fascia of this muscle. Close to the subcutaneous ring, the dorsal (deep) wall is formed for a very short distance by the combined oblique and transverse aponeuroses, but for the greater part of its extent it is constituted by the fascia of the transverse muscle covered internally by the peritoneum.

In the female, the inguinal canal contains a funnel-shaped cavity continuous with that of the peritoneum. Outside its serous lining there is a considerable accumulation of fat in the canal.

In intimate association with the inguinal canal are the external pudendal and caudal epigastric vessels. The external pudendal artery and vein cross the medial aspect of the spermatic cord at the subcutaneous ring. The caudal epigastric vessels also cross the canal medially, but they do so obliquely and at a variable point in its length. Running for a distance parallel to the inguinal canal, and in its dorsal wall, is the external spermatic nerve.

Dissection.—Open the abdominal cavity by making an incision along the whole length of the linea alba, and a transverse incision on each side through

the transverse muscle and the peritoneum. This having been done, a fold of peritoneum will be discovered passing along the linea alba to the urinary bladder. In this fold there is frequently a considerable accumulation of fat.

The Cavity of the Abdomen (*Cavum abdominis*).—The bony boundaries of the abdominal cavity are incomplete. Dorsally, the lumbar and sacral vertebræ with their transverse processes are covered by the thick muscles of the back. At the thoracic end of the cavity some of the ribs and their cartilages form a girdle round the abdomen, while the pelvic bones serve the same purpose at the opposite end. Otherwise the lateral and ventral walls are formed by soft structures only. The ventral wall, much longer than the dorsal, slopes downwards from the pubes to the xiphoid process of the sternum, the steepness of the slope differing in different breeds.

For descriptive purposes it is necessary to divide the general abdominal cavity into the *pelvic cavity* and the *abdomen proper*. The plane of separation is on a level with the promontory of the sacrum, the ilio-pectineal lines and the cranial border of pubes. It is, therefore, oblique to the long axis of the abdomen proper, inasmuch as it slopes caudalwards from the sacrum to the pubis.

Contents of the Abdomen Proper.—The organs lodged within the abdomen are numerous and serve widely different physiological purposes. They may be tabulated as follows :—

| | | | |
|-----------------------|---|---|---|
| Alimentary organs . | . | { | Stomach. |
| | | { | Small intestine. |
| | | { | Large intestine. |
| | | { | Liver. |
| | | { | Pancreas. |
| Urinary organs . | . | { | Kidneys. |
| | | { | Ureters. |
| | | { | Bladder. |
| Reproductive organs . | . | { | Deferent ducts and prostate in the male. |
| | | { | Ovaries, uterine tubes of Fallopius and uterus in the female. |

Spleen.

Adrenal glands.

Arteries.—The abdominal aorta and its various branches.

Veins.—The caudal vena cava and its tributaries. The portal vein and its tributaries. The commencement of the vena azygos.

Lymph-glands and lymphatic vessels including the cisterna chyli and the commencement of the thoracic duct.

The abdominal part of the sympathetic nervous system and the termination of the two vagus nerves.

The peritoneal lining of the cavity and investment of the organs contained therein.

On first opening the abdomen only a few of the contained organs are brought to view. On turning aside the walls of the

abdomen, indeed, little can be discovered but a double fat-laden membrane, the *greater omentum* (omentum majus), composed of four layers of peritoneum and containing, as will be explained later, a part of the peritoneal cavity called the *omental bursa* (bursa omentalis). On raising the omentum from the underlying coils of small intestine its connection with the greater curvature of the stomach, and its continuity with a peritoneal duplicature passing from the stomach to the spleen (ligamentum gastrolienale), will be revealed.

Projecting from under cover of the costal arch, the sharp ventral border of the liver will be visible. This border, it will be noticed, is deeply cut by fissures, in association with one of which the broad end of the gall-bladder can usually be seen.

The ventral extremity of the spleen lies immediately caudal to the liver on the left side of the abdomen. Not infrequently the visible part of the spleen is more caudal in position and extends farther than usual towards the middle line. This depends partly upon the size of the spleen, but largely upon the amount of distension of the stomach.

If the stomach is empty, possibly no part of it will be visible ; but when distended a considerable extent of the sac may protrude beyond the border of the liver.

On turning the omentum over the ribs as far as possible, other organs will be exposed. Coils of small intestine occupy the greater part of the field of view ; but close to the pubis the urinary bladder may form a conspicuous object if it happens to contain much urine. Sometimes part of the descending colon can be detected ; and, if the subject be a female, possibly part of the uterus may also be exposed. It will be observed that the interior of the abdominal wall, as well as the surface of the organs contained therein, is smooth and shiny. This is due to the presence of a serous membrane, the *peritoneum*, of which the greater omentum is a part.

The Small Intestine (*Intestinum tenue*).—The small intestine is a long, smooth tube, measuring about five times the length of the body ; and extending from the pylorus, where it is continuous with the stomach, to a point slightly caudal to the umbilicus and a short distance to the right of the median plane, where it ends by joining the cæcum. The small intestine is divided into : (1) The *duodenum* ; (2) the *jejunum* (intestinum jejunum), and (3) the *ileum* (intestinum ileum). The coils of the jejunum and ileum are freely movable, since they are suspended from the dorsal wall of the abdomen by a fold of peritoneum, known as the *mesentery* (mesenterium), by way of which the blood-vessels, nerves, and lymphatics gain access to the intestine. The duodenum is not so mobile, as will be seen at a later stage of the dissection. To

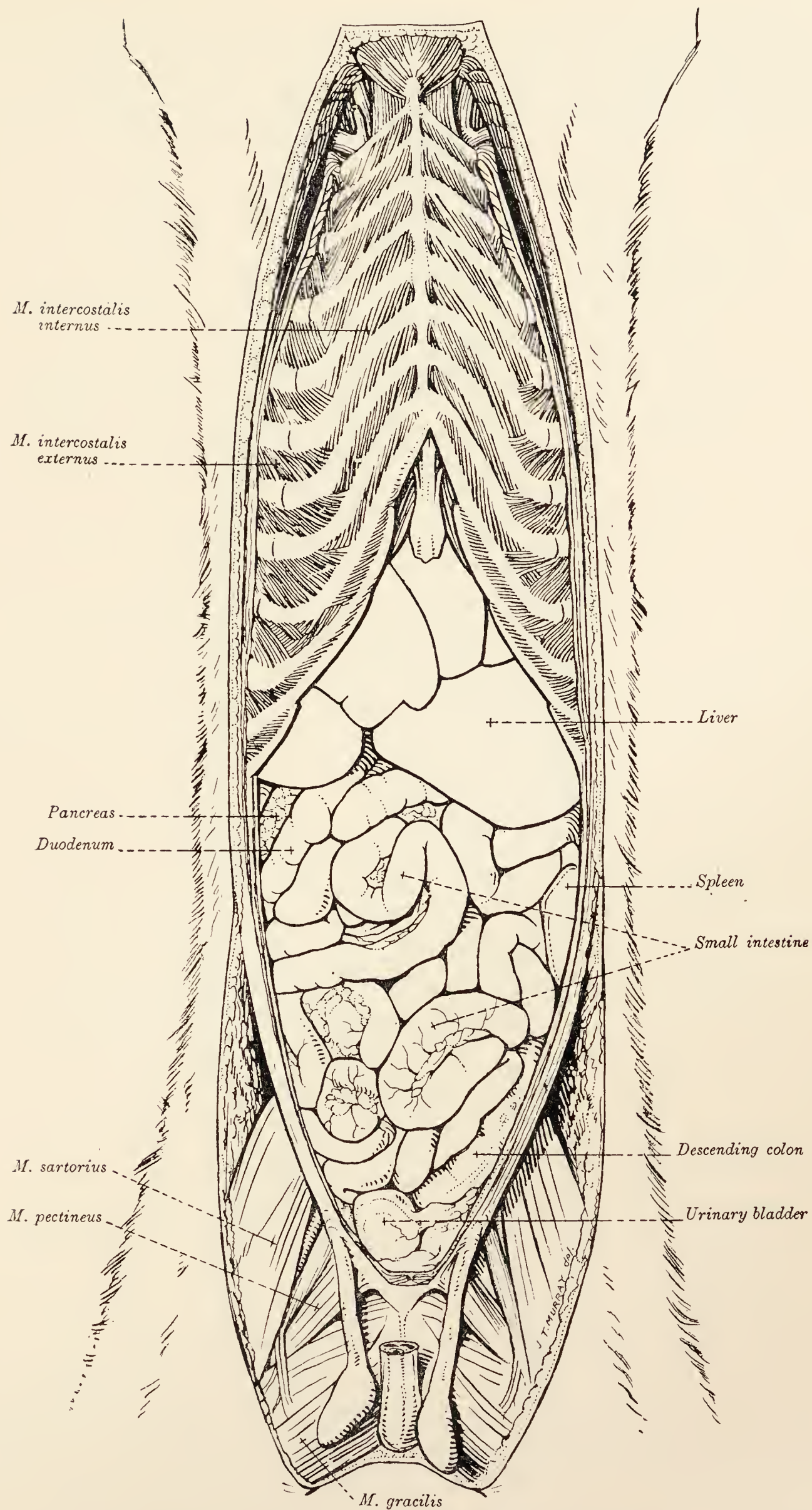

FIG. 5.—Dissection of the abdomen and thorax.

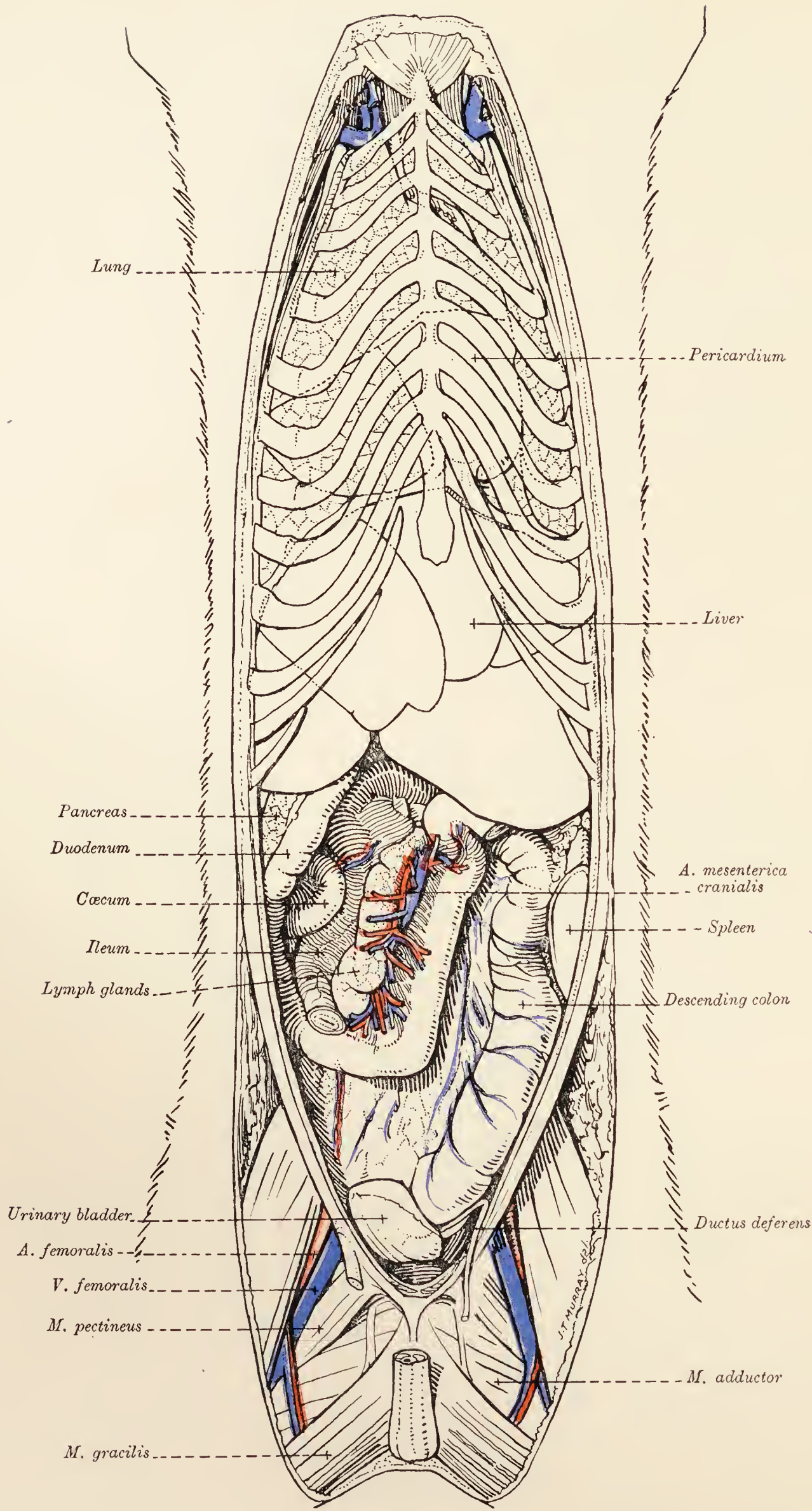

FIG. 6.—Dissection of the abdomen and thorax.

expose this part of the alimentary tube, it may be necessary to turn the rest of the small intestine to the left. This having been done, a portion of the duodenum will be found running along the right side of the abdomen. A second part passes in the opposite

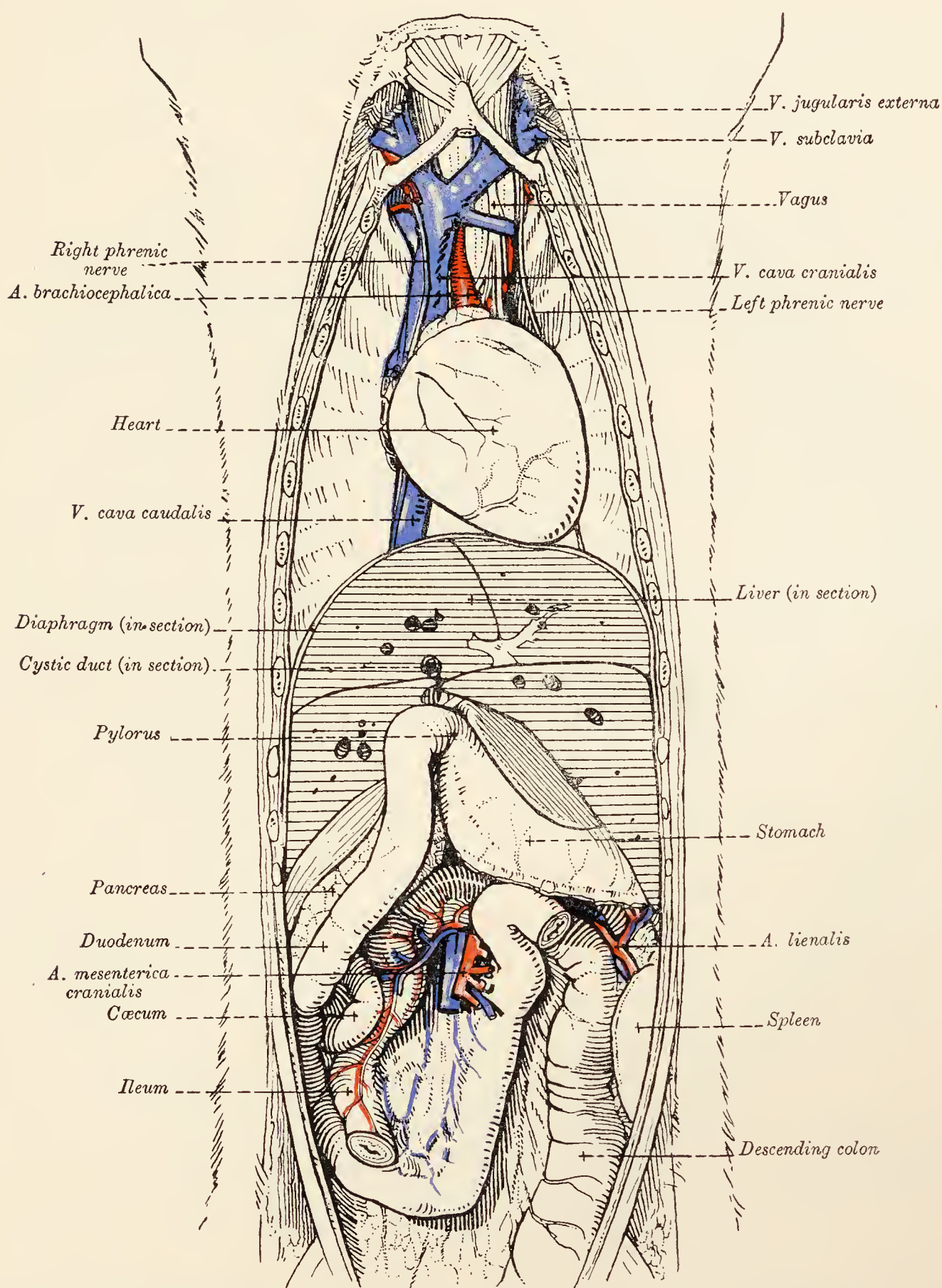

FIG. 7.—Dissection of the abdomen and thorax.

direction and ends at an abrupt ventral flexure not far from the pylorus. A closer examination of the duodenum is better left until later. In association with the duodenum one of the two limbs of the pancreas will be observed.

The terminal part of the ileum can usually be easily

recognised as it travels cranialwards from somewhere near the pelvic inlet to its point of termination in the cæcum.

The Large Intestine (*Intestinum crassum*).—In calibre the large intestine of the dog does not differ from the small intestine

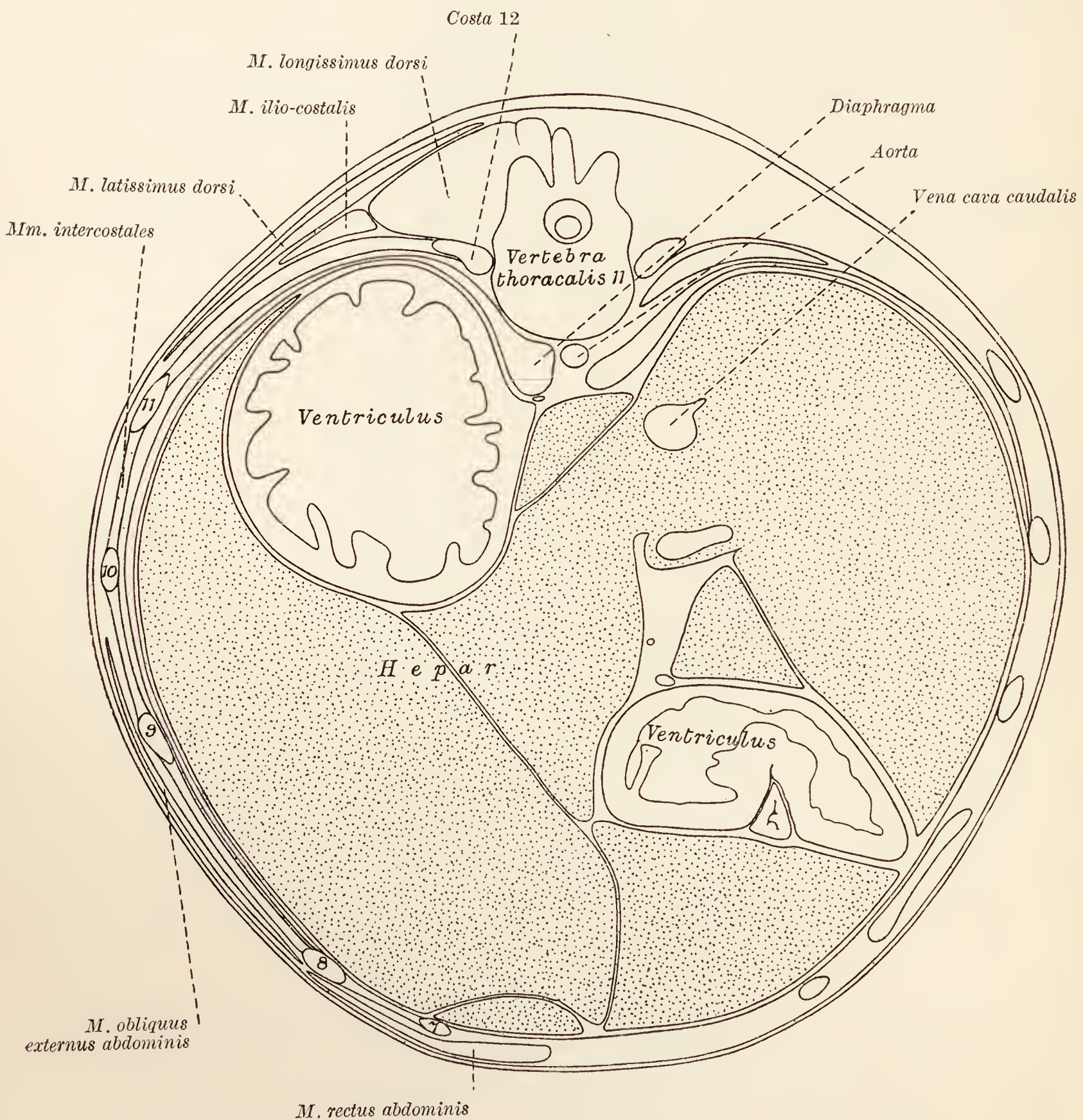

FIG. 8.—Transverse section of the abdomen on a level with the eleventh thoracic vertebra.
7, 8, 9, 10, 11 = seventh, eighth, ninth, tenth, and eleventh ribs.

so much as it does in the other domesticated mammals. In length it falls very short of the small intestine, measuring only about one-sixth of the length of the whole intestinal tube.

For descriptive purposes, the large intestine is divided into the cæcum, the colon, and the rectum.

The *cæcum* (intestinum *cæcum*) is a short spiral or bent tube, the free blind end of which points towards the pelvis. There is considerable variation in the length of this part of the intestine, and also in its form. It lies to the right of the median plane in the umbilical region.

The *colon* is divisible into three parts : (1) The *ascending colon* (*colon ascendens*) leaves the *cæcum* and runs cranialwards to the

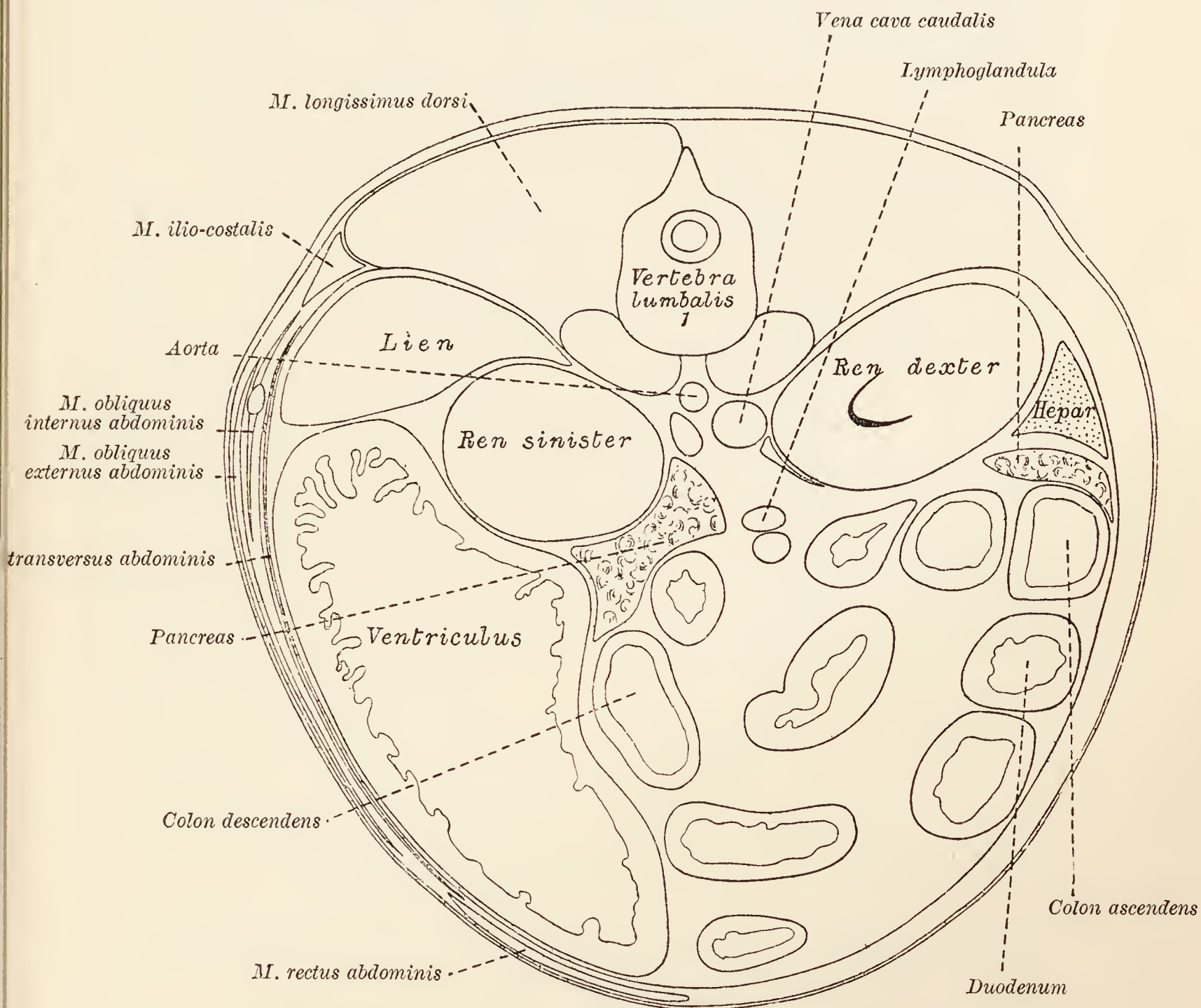

FIG. 9.—Transverse section of the abdomen on a level with the first lumbar vertebra. Sections of the jejunum and ileum are not named.

right of the median plane for a short distance and then turns to the left, thus forming the right colic flexure (*flexura coli dextra*); (2) the *transverse colon* (*colon transversum*), like the ascending, is generally very short. It crosses the median plane immediately cranial to the root of the mesentery, and, arriving on the left side of the abdomen, curves in a caudal direction at the left colic flexure (*flexura coli sinistra*); (3) the *descending colon* (*colon descendens*) forms by far the greater part of the whole tube. In

order to expose it, it is necessary to turn the mass of small intestine over to the right. The descending colon will then be revealed to the left of the median plane in the form of a fairly straight tube running towards the pelvis from the left colic flexure. On approaching the pelvis, a gradual slope towards the right causes the intestine to disappear into the pelvic cavity about the middle line. In the female the colon gains the pelvis by passing dorsal to the uterus; in the male, dorsal to the urinary bladder.

It will be observed that the whole length of the colon is

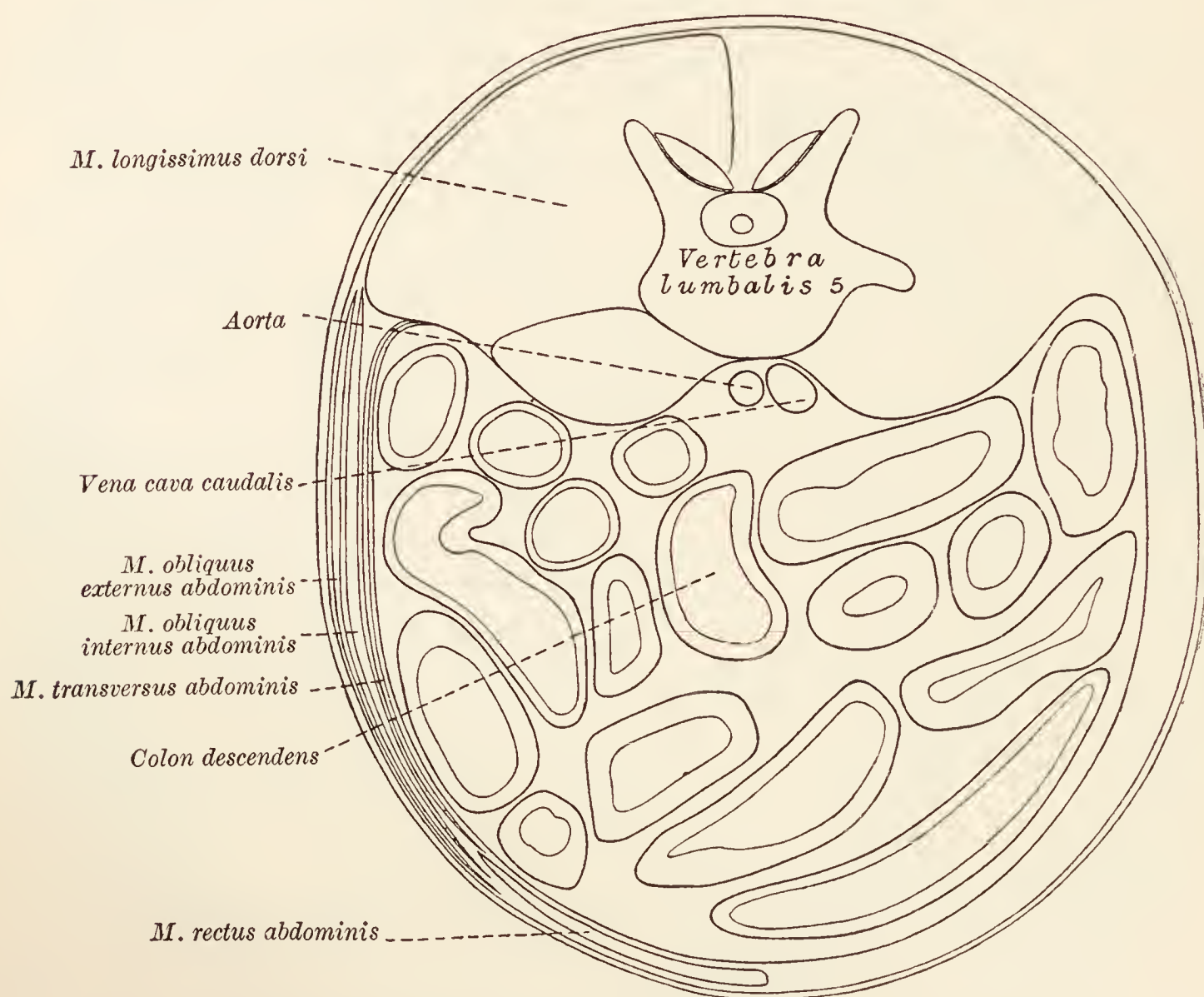

FIG. 10.—Transverse section of the abdomen on a level with the fifth lumbar vertebra. Sections of the small intestine are not named.

provided with a short mesentery (mesocolon) that is not entirely independent of the mesentery of the small intestine. The cæcum, unlike the rest of the large intestine, does not possess a mesentery. Peritoneum is reflected from it on to the terminal part of the ileum, to the side of which it is closely applied.

Peritoneum (*Peritonæum*).—The interior of the abdominal wall and the surface of the abdominal viscera are covered more or less completely by an elastic, smooth, and moist serous membrane known as the *peritoneum*, which is not confined to the abdomen proper but is continued into the cavity of the pelvis. Like the other serous membranes of the body, it is a completely

closed sac in the male. In the female, a small opening at the abdominal end of the uterine tube establishes an indirect communication between the peritoneal cavity and the exterior. As in the case of serous membranes in general, the peritoneum consists of a part lining the wall of the cavity—the *parietal peritoneum* (peritonæum parietale)—and a part covering the viscera contained within the cavity, the *visceral peritoneum* (peritonæum viscerale); but, unlike other serous membranes, the visceral peritoneum and its connections with the parietal peritoneum is very complicated because of the number and disposition of the abdominal organs.

It is best to begin the examination of the peritoneum where its disposition is simplest, namely, in the more caudal part of the abdomen. If, then, its arrangement be followed in a transverse direction a short distance from the entrance to the pelvis it will be found that the ventral, lateral, and dorsal walls of the abdomen are clothed by parietal peritoneum. This is reflected from the dorsal wall along a line a little to the left of the median plane, in order that the descending colon may be encircled. The membranous double layer that connects the descending colon to the abdominal parietes is named the *descending mesocolon* (mesocolon descendens), and is continued as a similar duplicature associated with the transverse colon, the *transverse mesocolon* (mesocolon transversum), and beyond this again on to the terminal part of the ascending colon as the *ascending mesocolon* (mesocolon ascendens).

The peritoneum should now be followed in a transverse direction at a level nearer the diaphragm; opposite, say, the commencement of the ascending colon. Beginning on the left side of the abdomen, the parietal peritoneum lines the lateral and dorsal walls of the cavity as far as the margin of the kidney, where it is continuous with the base of the descending mesocolon. Here it is diverted in a ventral direction in order to enclose the spleen. The membrane from the base of the mesocolon to the spleen is a part of the greater omentum. From the right face of the descending mesocolon a double layer of peritoneum extends over to the right side of the abdomen and encloses the various parts of the duodenum, the pancreas, and the commencement of the ascending colon. The jejunum and ileum are suspended from the dorsal wall of the abdomen by the *mesentery* (mesenterium), a double fold of peritoneum, fan-shaped in form.

Next follow the peritoneum in a longitudinal direction beginning with the very obvious *greater omentum* (omentum majus). On first opening the abdomen, the greater omentum is revealed covering the whole of the intestinal mass, and extending from the stomach and spleen on the one hand, to the pelvic entrance

on the other. A careful examination of the omentum discloses the fact that it is formed by two membranes ; or, rather, by one membrane folded on itself, so that the folded margin lies in the region of the pelvis and the right side of the abdomen. Still closer examination shows that there are really four layers of peritoneum in its constitution. Two ventral layers are closely applied to each other, and two dorsal layers are similarly intimately related. Between the united layers there may be a considerable accumulation of fat.

If the two ventral layers of the omentum are followed to the stomach they will be found to separate at the greater curvature of this organ so as to form serous coverings for its two surfaces. At the lesser curvature they again come together and form a thin membrane, the *lesser omentum* (omentum minus), which extends from the lesser curvature of the stomach to the margins of the porta of the liver. Here once again the layers separate, this time to form the serous investment of the liver. The continuation of the ventral layer of the lesser omentum follows the caudal surface of the liver, crosses its ventral border and proceeds to the diaphragmatic surface, from which it is reflected on to the diaphragm, and thence can be followed along the ventral wall of the abdomen to the pelvis. The dorsal layer of the lesser omentum, in like manner, is continued on to the liver and from this organ to the diaphragm and the dorsal wall of the abdomen.

If the two dorsal layers of the greater omentum are followed towards the dorsal wall of the abdomen, they will be found to enclose the left limb of the pancreas before arriving at the wall itself. On the wall the two layers separate. One becomes confluent with the continuation of the dorsal layer of the lesser omentum. The other passes into the transverse mesocolon ; that is to say, it leaves the dorsal abdominal wall, surrounds the transverse colon, and again returns to the wall of the abdomen. Here it is continuous with the *root of the mesentery* (radix mesenterii).

Beyond this point the peritoneum proceeds along the abdominal wall into the pelvis and finally becomes that part of the membrane already followed along the ventral abdominal wall.

From what has just been said, it is clear that a compartment of the peritoneal cavity is enclosed within the greater omentum. Consequent upon its associations, this is known as the *omental bursa* (bursa omentalis). The communication between the main peritoneal cavity, entered when the abdomen was first opened, and the omental bursa, is by means of a comparatively small orifice, the *epiploic foramen of Winslow* (foramen epiploicum [Winslowi]). To find the foramen, pull the duodenum over towards the left and look for the caudate process of the liver, which will be readily

recognised as that part of the liver which is in contact with the right kidney. If now the index finger of the left hand be passed along the caudate process towards the middle line it will enter the epiploic foramen. The right hand should be introduced into the omental bursa through an opening in the omentum, and the epiploic foramen sought from the left side.

The greater part of the omental bursa is contained in that part of the greater omentum which covers the intestine. The rest of it is continued dorsal to the stomach, and between this organ and those two dorsal layers of the omentum that contain the left limb of the pancreas. The boundaries of the bursa are formed as follows: Ventrally, by the ventral layers of the omentum, by the stomach, by the lesser omentum, and by the omental process of the liver; dorsally, by the dorsal layers of the greater omentum and the pancreas; on the left, by the spleen and the gastro-splenic ligament (*ligamentum gastrolienale*), which connects the greater curvature of the stomach and the hilus of the spleen and is directly continuous with the ventral layers of the greater omentum.

The disposition of the peritoneum in connection with the liver cannot be adequately studied at this stage of the dissection: it will be better, therefore, to postpone its examination until the liver itself can be displayed completely.

A. mesenterica cranialis. — The cranial mesenteric artery should be looked for at the root of the mesentery about the point at which the transverse colon crosses the middle line. In exposing it, it will be necessary to remove a large lymph-gland, the largest in the body, which lies at the root of the mesentery and is associated with the commencement of the portal vein. This corresponds to the separate lymph-glands of the stomach, liver, and spleen, and some mesenteric glands of other animals. The commencement of the mesenteric artery has a sympathetic ganglion (*ganglion mesentericum craniale*) related to it. Nerves from the ganglion form the *cranial mesenteric plexus* (*plexus mesentericus cranialis*) and accompany the branches of the artery.

The cranial mesenteric artery is a branch of the abdominal aorta. It soon divides into (1) a main continuation from which arise the *intestinal arteries*, and (2) the common trunk of the *middle colic*, *right colic*, and *ileo-cæco-colic* arteries.

About fifteen *intestinal arteries* (*aa. intestinales*) arise at intervals from the main continuation of the mesenteric artery and run down the mesentery to the small intestine, but before reaching the alimentary tube each artery divides and the adjacent branches anastomose. Thus a series of arterial arches are produced. Along the side of the mesenteric artery opposite to that from which the intestinal arteries arise, a small group of

mesenteric lymph-glands will be found. The first of the intestinal arteries supplies a considerable amount of the duodenum and

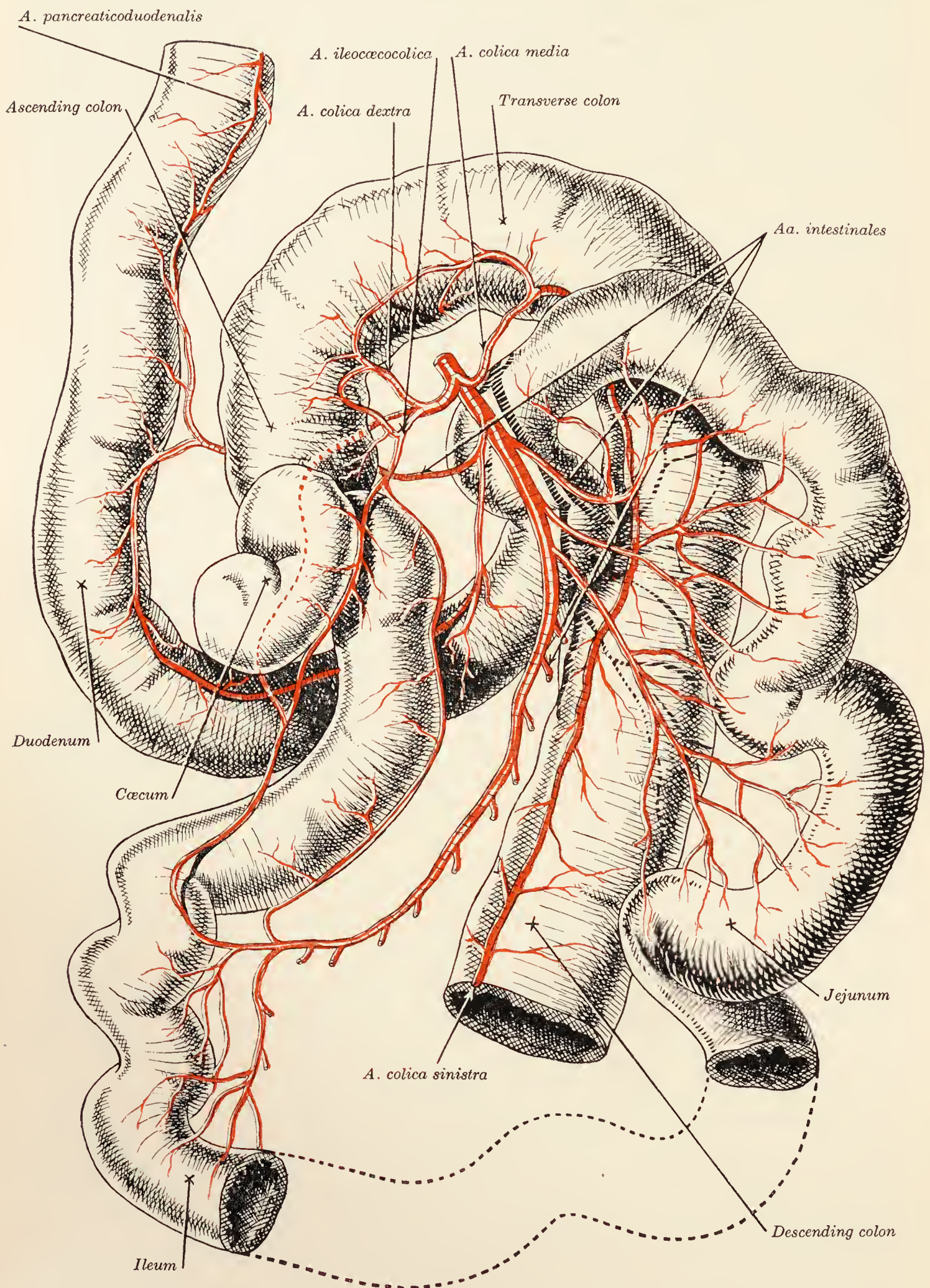

FIG. 11.—The cranial mesenteric artery and its branches.

anastomoses with the duodenal branch of the pancreatico-duodenal artery; and the last artery similarly anastomoses with the iliac branch of the ileo-cæco-colic artery.

The *middle colic artery* (a. colica media) leaves the common trunk early and is the largest branch of the trunk. It supplies the transverse colon and a considerable stretch of the descending colon.

The *right colic artery* (a. colica dextra), a comparatively small vessel, supplies the ascending colon.

The *ileo-cæco-colic artery* (a. ileocæcocolica) divides into three branches which supply the ileum, cæcum, and the commencement of the ascending colon. The iliac branch anastomoses with the last intestinal artery.

A. mesenterica caudalis.—The caudal mesenteric artery can be most readily found by dissecting between the two layers of the descending mesocolon about the level at which the duodenum crosses the middle line. Very much smaller than the cranial mesenteric artery, it leaves the aorta opposite the fifth or sixth lumbar vertebra. From its point of origin the artery runs towards the pelvis in the attached border of the mesocolon and divides into two branches—*left colic* and *cranial hæmorrhoidal arteries*.

The *left colic artery* (a. colica sinistra) runs towards the thorax along the descending colon. This it helps to supply, and finally ends by anastomosing with the middle colic artery.

The *cranial hæmorrhoidal artery* (a. hæmorrhoidalis cranialis) follows the direction of the parent vessel and ends in the pelvis where it supplies the terminal part of the colon and anastomoses with the caudal hæmorrhoidal artery.

Ganglion mesentericum caudale.—The small caudal mesenteric ganglion will be found associated with the root of the caudal mesenteric artery. From it filaments arise that follow the artery, so forming the *caudal mesenteric plexus* (plexus mesentericus caudalis).

A few small lymph-glands are lodged between the two layers of the mesocolon.

Dissection.—Apply a couple of ligatures a little distance apart around the colon where it is entering the pelvis, and also at the junction of the duodenum and jejunum. Cut between the ligatures and take away all the intestines, except the duodenum and the terminal part of the colon. Remove them to a sink and slit up the entire length of the tube with scissors, cutting along the line of attachment of the mesentery. Wash away the contents, and examine the interior.

Interior of the Intestines.—The interior of the intestines is lined by a soft, slimy, mucous membrane, generally more or less folded longitudinally. The folds, however, are not permanent, but may be obliterated by distension. In the small intestine, and more particularly in the ileum, elongated oval areas of mucous membrane can usually be distinguished as differing from their surroundings. These are the *aggregated lymph-nodules of Peyer*

(*noduli lymphatici aggregati* [Peyeri]). Sometimes they are difficult to demonstrate, and are most easily detected in young animals.

In the cæcum and in the commencement of the colon are numerous large *solitary nodules* (*noduli lymphatici solitarii*) composed, like the aggregated nodules, of lymphoid tissue.

The termination of the ileum should be specially examined. The orifice by which the ileum communicates with the commencement of the colon is narrow, and, viewed from the colon side, is surrounded by a low ridge of mucous membrane, the *valve of the colon* (*valvula coli*). Immediately adjacent to the iliac aperture is a constriction marking the junction of cæcum and colon.

Structure of the Intestines.—A piece of intestine should be pinned out on a sheet of cork with the mucous membrane downwards. The thin serous membrane (*tunica serosa*) should now be dissected off the underlying muscle. It will be noticed that the serous covering of the intestine is thinner than the membrane forming the mesentery with which it is continuous. Now turn the piece of intestine over and examine the mucous membrane (*tunica mucosa*). If the small intestine be sunk in water and the surface thoroughly cleared of mucin, it will present a velvety appearance—most marked in the jejunum—from the presence of delicate projections, the *villi*. A pocket lens facilitates the examination of these. Note that villi do not occur in the large intestine. The mucous tunic should now be removed. In doing so, the connective tissue between the membrane and the muscular coat of the intestine—the submucous tissue (*tela submucosa*)—will be noted as being of somewhat loose texture. An examination of the muscular coat (*tunica muscularis*) of the tube shows that the fibres are not all disposed in the same direction. The outer, more superficial fibres run longitudinally; whereas the more numerous inner fibres are circular in direction. The circular fibres form a somewhat thicker layer in the ileum than in the jejunum.

Dissection.—Turn to the wall of the thorax, and clean up the scalenus and ventral serratus muscles.

M. scalenus.—The scalenus muscle cannot be completely exposed at present, since its origin lies in the neck. The part that is to be examined now is applied to the chest-wall dorsal to the transverse muscle of the ribs.

The scalenus is divisible into three parts, the insertions of which are as follows: (1) The most dorsal is inserted to the cranial border of the third and fourth ribs. (2) The middle part of the muscle is attached to the fifth, sixth, seventh, and eighth ribs. (3) The most ventral part of the muscle is the shortest and

reaches the first rib only. A satisfactory differentiation of the dorsal and middle portions of the muscle is frequently impossible.

Dissection.—Cut across the scalenus muscle on a level with the second rib and remove the part inserted to the ribs.

M. serratus ventralis.—The ventral serratus muscle is extensive and powerful. Part of it is in the neck and cannot be examined at the present moment. The thoracic portion of the muscle, now exposed, arises by digitations from the first seven or eight ribs. The last two or three digitations are related to the origin of the external oblique muscle of the abdomen. The converging bundles of fibres are inserted into the vertebral border and a roughened area on the costal surface of the scapula.

The nerve supply of the ventral serratus muscle—the *long thoracic nerve* (n. thoracalis longus)—is derived from the brachial plexus (from seventh and eighth cervical nerves); but, instead of accompanying the rest of the branches of the plexus, the nerve runs along the deep face of the scalenus muscle.

Between the last cervical and the first thoracic digitation of the serratus muscle, the transverse artery of the neck (a. transversa colli) and its companion vein should be noted. The vessels disappear under cover of the serratus.

Dissection.—Liberate the ventral serratus muscle from all the ribs except the first and turn it outwards. Then clean the spaces between the ribs as far in a dorsal direction as the attachment of the dorsal serratus muscle, a level generally marked by the appearance of branches from the intercostal vessels. The external oblique abdominal muscle should be detached from the ribs. Observe the extent of the external intercostal muscles. Remove the external muscles from two or three interspaces as far as the attachment of the dorsal serratus muscle, in order to show the underlying internal intercostal muscles.

Mm. intercostales externi.—On each side of the chest there are twelve external intercostal muscles. Each muscle passes from the border of one rib to the adjacent border of the next, with fibres running in a caudo-ventral direction. The first seven muscles terminate about the level of the union of the bony and cartilaginous segments of the ribs. Frequently the eighth muscle proceeds farther and may almost reach the sternum. The remaining muscles are also continued between the rib-cartilages, but generally there is an interruption in their continuity at the end of the bony segment of the rib.

In a dorsal direction the external intercostal muscles reach the vertebral column, but this cannot be determined as yet.

Mm. intercostales interni.—The twelve internal intercostal muscles differ from the external intercostals in that their fibres pass in a ventro-cranial direction, and each muscle is continued

along the entire length of an intercostal space. In the neighbourhood of the sternum, therefore, the internal muscles can be seen before the removal of the external intercostals.

Dissection.—Now carefully remove an internal intercostal muscle in order to demonstrate the intercostal vessels and nerve. These will be found lying along the caudal border of the rib, between the internal intercostal muscle and the lining membrane of the chest.

Aa. intercostales.—There are twelve intercostal arteries on each side of the chest. At the present stage of dissection, the origin of the arteries cannot be determined, but will be revealed when the wall of the thorax is examined from within. Nor can the division of each artery into a dorsal and ventral branch be exposed. At the present time it will be sufficient to note that the vessel now displayed is the ventral branch (*ramus ventralis*) of an intercostal artery. It travels down the caudal border of the rib between the corresponding vein, which is cranial in position, and the intercostal nerve.

The arteries of the first seven or eight intercostal spaces terminate by anastomosing with branches from the internal thoracic artery. The rest anastomose with the musculo-phrenic artery, or are continued into the wall of the abdomen.

Lateral cutaneous branches (*rami cutanei laterales*) of the intercostal arteries become superficial by piercing the overlying muscles about the middle of the length of each interspace.

Vv. intercostales.—Intercostal veins accompany the intercostal arteries and are to be sought between the artery and the rib.

Nn. intercostales.—Intercostal nerves course along the caudal border of the arteries of the same name. Each constitutes the ventral branch (*ramus ventralis*) of a thoracic spinal nerve. A *lateral cutaneous branch* (*ramus cutaneus lateralis*) leaves each nerve at the same point as does the like-named branch of the artery.

The first eight nerves end a short distance from the sternum by dividing into (1) a *ventral cutaneous branch* (*ramus cutaneus ventralis*), and (2) a smaller branch for the transverse thoracic and internal intercostal muscles. The ventral cutaneous ramus becomes superficial about the termination of the external intercostal muscles.

The last four intercostal nerves are continued beyond the costal arch into the wall of the abdomen, where they have already been found between the internal oblique and transverse muscles.

Dissection.—Remove the intercostal muscles from all the interspaces on both sides of the chest from the sternum to about the middle of the length of the interspace. The internal intercostal muscles should be removed with

the greatest care, so that the endothoracic fascia between the ribs may be preserved.

In the region of the sternum a muscle, the transverse thoracic, and an artery and a vein, the internal thoracic, are exposed on each side.

A. thoracica interna.—As will be seen later, the internal thoracic artery is a branch of the subclavian, and pursues an oblique course in the mediastinum to gain the ventral surface of the transverse thoracic muscle. Here the artery runs along in the region of the joints between the costal cartilages and the sternum, until it reaches the eighth cartilage, where it divides into the *musculo-phrenic* and *cranial epigastric arteries*.

The following are the collateral branches of the artery: (1) Two *intercostal branches* (rami intercostales) are distributed to the ventral end of each of the first seven intercostal spaces. These anastomose with the termination of an intercostal artery. (2) *Perforating branches* (rami perforantes) supply the transverse thoracic and pectoral muscles. (3) *Thymic arteries* (aa. thymicæ). (4) *Bronchial branches* (rami bronchiales). (5) *Mediastinal arteries* (aa. mediastinales). (6) *Pericardio-phrenic artery* (a. pericardiophrenica). With the exception of the first two, these branches are distributed to structures within the thorax, and, consequently, are not accessible at present.

A. musculophrenica.—In order to examine the termination of the internal thoracic artery properly, it may be necessary to cut away a part of the eighth costal cartilage. The musculo-phrenic artery runs along the border of the diaphragm, and is, at first, under cover of the eighth costal cartilage. The artery supplies the diaphragm, and anastomoses with some of the intercostal arteries.

A. epigastrica cranialis.—The cranial epigastric artery has already been examined as it runs along the deep face of the straight muscle of the abdomen. There only remains to examine its origin, and to note that it gains the abdominal wall by piercing the edge of the diaphragm.

M. transversus thoracis.—The transverse muscle of the thorax arises from the third or fourth to the seventh segments of the sternum and from the ninth costal cartilage. Its insertion is to the ribs and their cartilages from the second or third to the seventh or eighth, and to the endothoracic fascia of the intervals between the ribs.

The Thoracic Cavity (*Cavum thoracis*).—It is necessary that the dissector should have, at least, some general idea of the thoracic cavity and the organs contained therein before he proceeds with their examination. The thorax is a cavity with a bony wall formed by the thoracic vertebræ, the ribs, and the sternum. It resembles a laterally flattened cone, with a sloping

base bounded by the diaphragm, which forms the thin, muscular partition between the thorax and the abdomen. The diaphragm being markedly concave when viewed from the abdominal side, it is important to remember that the cavity of the thorax is not so spacious as an examination of the skeleton would lead one to imagine.

Between the first pair of ribs, *i.e.*, at the apex of the cone, numerous structures pass to or from the neck. The chief organs contained within the chest are the heart and the two lungs. The heart lies between the lungs and is enclosed in a fibro-serous sac, the *pericardium*. The lungs are lateral to the heart and fill the greater part of the thoracic cavity. Except where it is connected with the heart by large blood-vessels, and where it is joined to the trachea by the bronchus, each lung lies free in its own side of the thorax. A serous membrane, the *pleura*, covers each lung and lines the corresponding part of the thoracic wall. Where the two pleuræ come into contact with, or approach each other in, or near the median plane, they form the *mediastinal septum*, a partition in which are contained all the thoracic contents, with the exception of the lungs, the caudal vena cava, and the right phrenic nerve. Part of the septum and some features of the pleural cavity must now be displayed. That part of the pleura which covers the lungs is known as visceral: the rest of the membrane is the parietal pleura.

Dissection.—Carefully free the pleura from the ribs from the second to the seventh, and divide these ribs about the middle. Cut through the sternum between the first and second and between the seventh and eighth costal cartilages. Remove the sternum and portions of ribs so isolated.

The detached part of the sternum and the costal cartilages articulating therewith must be laid aside for the subsequent examination of the joints.

The dissection leaves the pleural sacs intact, with the costal pleura (that part of the pleura originally attached to the ribs) lying loose upon the lungs. The interior of the pleural cavities should now be exposed by making an incision through the costal pleura on each side close to the cut ends of the ribs, and a second incision at right angles to the first.

The Pleura.—The disposition of the pleura must now be examined. Two incisions have just been made through that portion of the parietal pleura which is applied to the ribs and is therefore called the *costal pleura* (pleura costalis). If this be traced in a ventral direction, it will be found to reach the middle line of the sternum, where it meets its fellow membrane of the opposite side. From the sternum each membrane is reflected dorsalwards as the *mediastinal pleura* (pleura mediastinalis). Close to the sternum the two pleuræ are intimately related and a thin double membrane is produced. Soon, however, the heart intervenes between the two mediastinal pleuræ [here specifically known as the *pericardiac pleura* (pleura pericardiaca)], with the

result that an extensive separation of the two membranes is produced. Followed over the heart—or more correctly, the pericardium—it will be discovered that the pleura is reflected

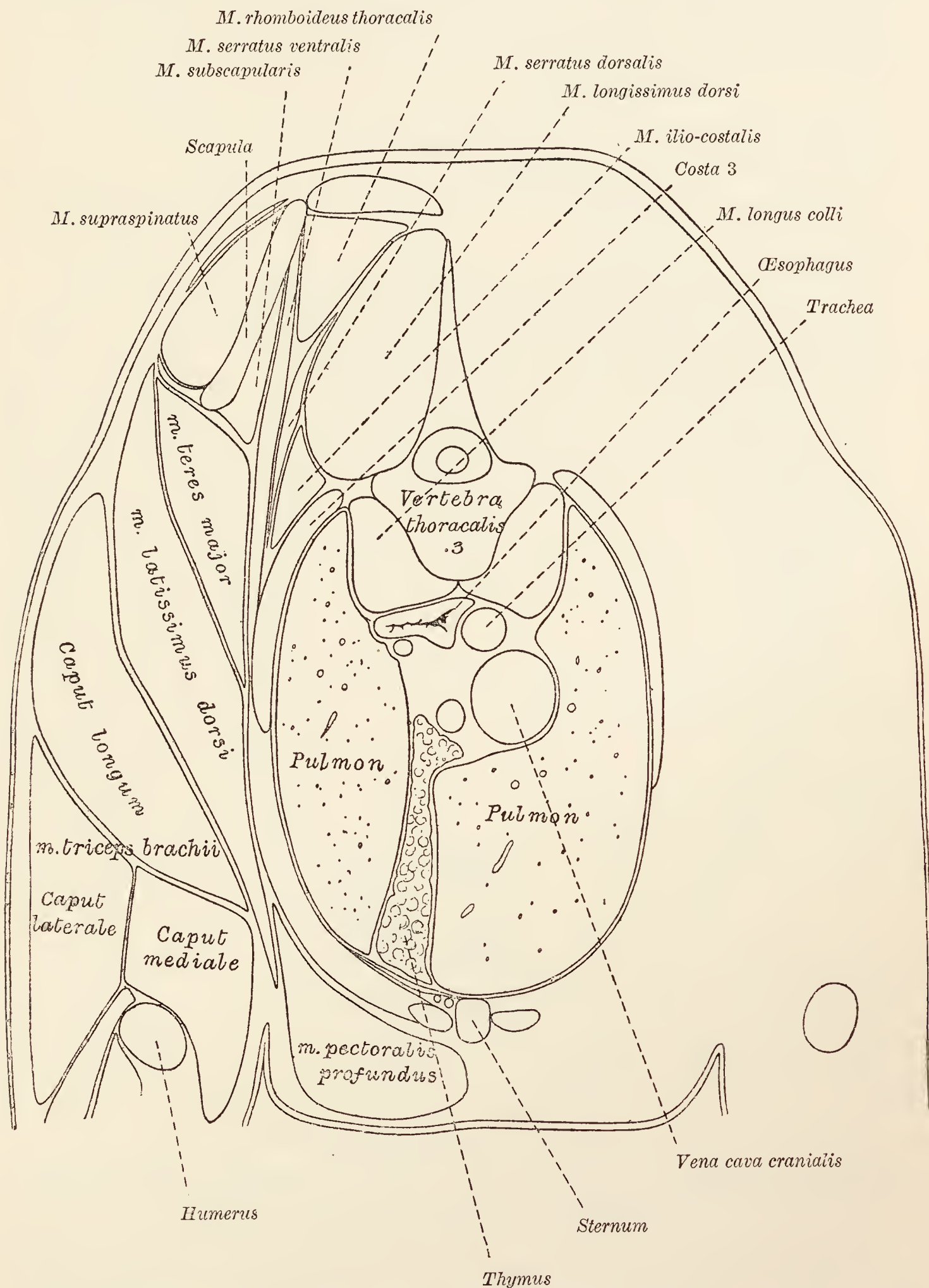

FIG. 12.—Transverse section of the thorax on a level with the third thoracic vertebra.

over the root of the lung to the lung itself; that is, the parietal pleura here becomes continuous with the visceral or *pulmonary pleura* (pleura pulmonalis). Caudal to the root of the lung the

reflection of mediastinal pleura does not cease but is continued as far as the diaphragm in the form of the *pulmonary ligament* (ligamentum pulmonale). The ligament runs obliquely from the root of the lung to the dorsal border of this organ, along which it is then continued to its termination.

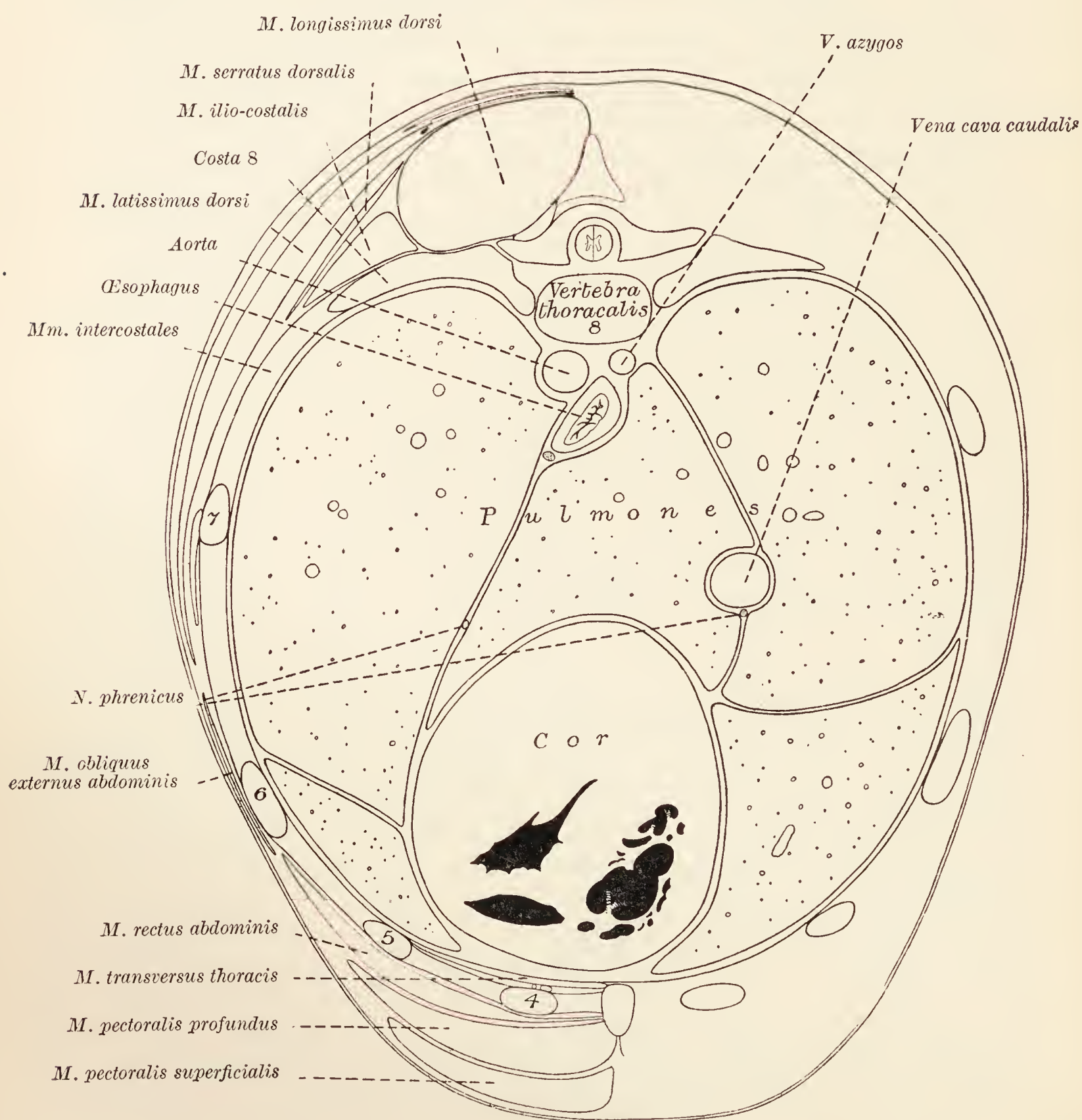

FIG. 13.—Transverse section of the thorax on a level with the eighth thoracic vertebra.
4, 5, 6, 7, = fourth, fifth, sixth, and seventh ribs.

Now trace the costal pleura in a dorsal direction. On reaching the vertebral column the membrane is reflected ventralwards as the mediastinal septum (mediastinal pleura), in which the oesophagus and aorta are conspicuous objects. Again the mediastinal pleura is continued on to the surface of the lung by way of the root of the lung and the pulmonary ligament.

Next investigate the disposition of the pleura at the apex of the chest. Here each sac ends blindly in a *cupula pleuræ* that extends for a short distance beyond the first rib, and is supported, in part, by the origin of the sterno-thyroid muscle. Finally, the costal pleura should be followed to the diaphragm—where it forms the *diaphragmatic pleura* (pleura diaphragmatica)—and from this once again to the mediastinal septum.

On the right side of the thorax the arrangement of the pleura is complicated by the presence of a fold that leaves the diaphragm and passes dorsalwards to surround the caudal vena cava and the right phrenic nerve.

The Mediastinal Septum (*Septum mediastinale*).—The mediastinal septum between the two pleural cavities is formed, as has been seen, by the apposition of the two pleural membranes at or about the median plane. The space between the two membranes is known as the *mediastinum* or *mediastinal cavity*, and is bounded laterally by the mediastinal pleuræ, ventrally by the sternum, dorsally by the vertebral column, and caudally by the diaphragm. Since the unpaired, more or less median structures of the chest occupy a position therein, the greater part of the dissection of the thorax takes place within the mediastinal cavity.

For convenience of description the cavity is divided into three parts: (1) A *precordial mediastinum*, cranial to the heart; (2) a *cardial mediastinum*, containing the heart and other structures occupying the same transverse zone of the chest; and (3) a *postcardial mediastinum*, of triangular outline and circumscribed by the heart, the diaphragm, and the vertebral column. The precordial and cardinal mediastina are median; but the postcardial mediastinum is pushed over to the left by the accessory lobe of the right lung.

The precordial mediastinum contains the large blood-vessels connecting the heart with the head, neck, and thoracic limbs, the terminal part of the thoracic duct, the vagus, recurrent, phrenic, sympathetic, and cardiac nerves, the œsophagus and trachea, and the thymus and lymph-glands.

The cardinal mediastinum contains the heart and its enveloping pericardium, the commencement of the arterial and the end of the venous systems, the œsophagus, the termination of the trachea, the vagus, left recurrent, phrenic, cardiac, and pulmonary nerves, and the thoracic duct.

The postcardial mediastinum contains the aorta, the azygos vein, the vagus, left phrenic and sympathetic nerves, the thoracic duct, and the œsophagus.

Sterno-costal articulations (*Articulationes sternocostales*).—Nine of the thirteen ribs on each side articulate with the sternum

by means of their cartilages. The end of the rib cartilage is received into a fovea on the lateral surface of the sternum and articulates therewith by a diarthrodial joint. Each articulation is enclosed by a joint-capsule (*capsula articularis*) and is provided with a synovial membrane. On each side of the joint the capsule is thickened to form the *radiate sterno-costal ligaments* (*ligg. sternocostalia radiata*).

The cartilages of the tenth, eleventh, and twelfth ribs do not reach the sternum, but each is bound by fibrous tissue to the cartilage preceding it. The cartilage of the last rib is generally quite independent of the second last.

Intersternal synchondroses (*Synchondroses intersternales*).—The eight bony segments of the sternum are joined to each other by cartilage, and the union is strengthened by an *internal proper sternal ligament* (*lig. sterni proprium internum*). Strong and well marked, the ligament is narrow over the first two or three segments of the sternum, but later it increases in width.

Dissection.—It will facilitate the further dissection of the thoracic contents if the fragment of the sternum and portions of the last few ribs be removed. This should be done by cutting through the ribs in line with the level at which the other ribs were divided previously. The attachment of the diaphragm to the ribs and sternum must be noted and then severed.

This dissection allows of the examination of the liver, stomach, spleen, and pancreas, which was not readily possible earlier.

The Liver (*Hepar*).—The liver is a large, solid, glandular organ of chocolate colour, closely applied to the abdominal face of the diaphragm. Approximately central in position, it lies partly under cover of the ribs, but usually a considerable proportion of its bulk projects beyond the costal arch.

The liver may be described as presenting two surfaces and a circumferent edge. The cranial surface (*facies diaphragmatica*) is applied closely to the diaphragm and part of the wall of the abdomen, and upon these it is moulded. It is consequently convex in all directions.

The opposite surface (*facies visceralis*) is, in the main, concave; but, owing to the influence of adjacent hollow organs, not regularly so. The viscera with which it is in contact are the stomach, intestines, pancreas, and the right kidney. The amount of intestinal contact naturally depends largely on the degree of distension of the stomach.

The margin of the liver is sharp ventrally and laterally, but blunt and notched dorsally. The dorsal portion of the margin cannot be satisfactorily examined at present. The ventral border, however, is readily examined, and will be seen to be interrupted by deep incisions that divide the organ into lobes.

Lobes of the Liver (Lobi hepatis).—Two deep incisions or notches (*incisuræ interlobares*) divide the substance of the liver into three lobes : a central, a left lateral, and a right lateral. The *central lobe*, readily distinguished by its position and the presence of the gall-bladder in association with it, is subdivided into right and left parts by an incision of considerable depth known as the *umbilical notch* (*incisura umbilicalis*) from the circumstance that the umbilical vein lies in it during embryonic life. The right part of the central lobe carries the gall-bladder lodged in a very deep depression, the *fossa vesicæ felleæ*.

The two lateral lobes are unequal in size, the *left lateral* being the larger. In addition it is the simpler, for to the *right lateral*

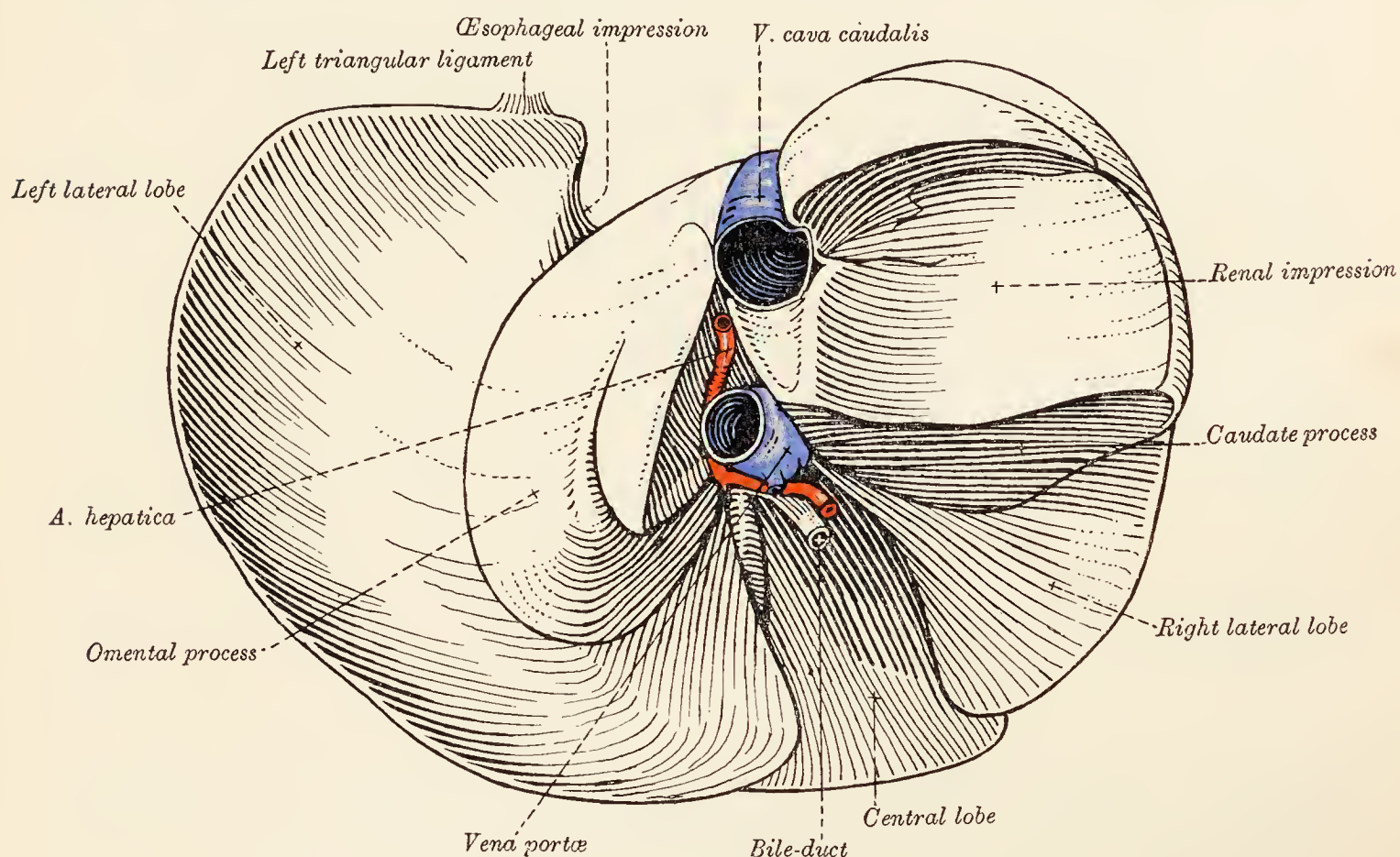

FIG. 14.—Visceral surface of the liver.

lobe are appended two processes : caudate and papillary or omental. The *caudate process* is the larger, and assists the right lateral lobe in forming a fossa for the reception of the right kidney. In its dorsal part is a deep groove or canal in which the vena cava lies ; and its ventral border is notched for the portal vein. The *omental process* lies to the left of the caudate process, and is in intimate relation with the lesser omentum, hence its name.

The *porta* of the liver (*porta hepatis*) is the deepest part of a depression circumscribed by the central lobe and the caudate and omental processes, and is the place of entrance of the portal vein, the hepatic artery and nerves, and the exit of the hepatic ducts and lymphatic vessels.

An examination of the ducts of the liver and the gall-bladder had better be deferred until a later stage of the dissection.

The Spleen (*Lien*).—The spleen is a solid organ, deeply placed within the left side of the abdomen, and extending from the vertebral region to the costal arch. Usually its ventral extremity reaches somewhat beyond the edge of the ribs, and is, therefore, visible as soon as the abdomen is opened.

The spleen has three surfaces, three borders, and two extremities. The lateral or *parietal surface* (*facies parietalis*) is applied to the abdominal wall and is consequently convex in a dorso-ventral direction. Since the dorsal part of this surface fits into the groove formed by the vertebral bodies and the ribs, the convexity is most marked in this region. The other two surfaces look towards the median plane. The *gastric surface* (*facies gastrica*) is concave and applied to the stomach. The

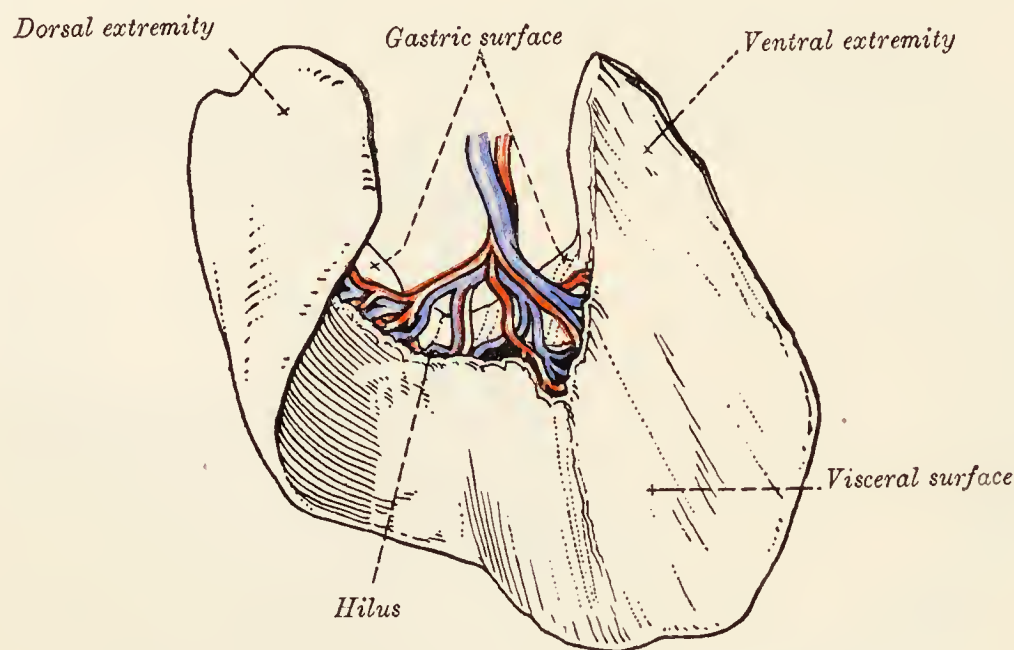

FIG. 15.—The spleen.

visceral surface (*facies visceralis*), also concave, is in contact with the left kidney and the intestines.

The cranial and caudal borders, bounding the lateral surface, are thin. The medial border—between the gastric and visceral surfaces—is much less prominent, but is important since it is the seat of the *hilus* (*hilus lienis*), by which the blood-vessels and nerves enter the organ. This border, moreover, has the *gastro-splenic ligament* (*lig. gastrolienale*) attached to it.

The Stomach (*Ventriculus*).—The stomach is a saccular dilation of the alimentary canal intervening between the œsophagus and the small intestine. The part of the stomach that is connected with the œsophagus is known as the *cardia*, to the left of which is the rounded *fundus*. When moderately distended the stomach is readily divisible into two parts: a rounded, wide *body* (*corpus ventriculi*) on the left, into which the œsophagus opens; and a narrow tubular *pyloric portion* (*pars pylorica*) communicating with the duodenum to the right. The position of the *pylorus* is indicated on the exterior by a faint circular constriction at

the junction of the stomach and duodenum. It is in contact with the right central lobe of the liver, and, very commonly, with the gall-bladder also. Referred to the surface of the abdomen, the pylorus is immediately to the right of the median plane, between the xiphoid process of the sternum and the costal arch. The pyloric orifice looks towards the vertebral column.

The two surfaces of the stomach are smooth and convex and covered by peritoneum. The borders are known as the curvatures. Of these, the dorsal or *lesser curvature* (*curvatura ventriculi minor*) is concave and from it the lesser omentum passes to the visceral surface of the liver. The ventral or *greater curvature* (*curvatura ventriculi major*) is convex and connected with the greater omentum and gastro-splenic ligament.

The Duodenum (*Duodenum*).—The duodenum is the most distinctive part of the small intestine. Most of the tube lies on the right side of the abdomen, in contact with the right lateral lobe of the liver and the abdominal wall, and dorsal to the bulk of the small intestine. Beginning at the pylorus, the duodenum forms a curve dorsalwards and to the right in contact with the liver. From this, the first flexure, begins the *descending part* (*pars descendens*), which passes along the right side of the abdomen to the level of the sixth lumbar vertebra. Here a second, wider curve to the left carries the intestine across the middle line. Next succeeds the *ascending part* (*pars ascendens*) that, travelling back again towards the stomach immediately to the left of the median plane, ends in contact with the left kidney and close to the root of the mesentery, at an abrupt caudo-ventral bend, the *duodeno-jejunal flexure* (*flexura duodenojejunalis*). The position of the duodenum is subject to only slight variation from the fact that its ascending part is intimately connected with the descending mesocolon.

The Pancreas.—The pancreas of the dog is an elongated, lobulated gland consisting of two limbs that diverge from the region of the pylorus. The left limb (*cauda pancreatis*) extends across the ventral aspect of the vertebral column in the dorsal wall of the omental bursa and dorsal to the stomach. Its left extremity is commonly in contact with the left kidney. The right limb (*caput pancreatis*) is contained within the mesentery of the duodenum and reaches from the pylorus almost to the point at which the duodenum bends to the left. The pancreas has two ducts. One, the *pancreatic duct* (*ductus pancreaticus*), drains the left limb of the gland, and opens into the duodenum, generally in company with the common bile-duct, but occasionally independently. The second duct, the *accessory duct* (*ductus pancreaticus accessorius*), carries away the secretion from the duodenal or right limb, and opens independently into the duodenum a short distance (30 to

50 mm.) caudal to the orifice of the chief duct. The two ducts intercommunicate in the interior of the gland.

In order to expose the ducts of the pancreas and the termination of the bile-duct, the stomach should be pulled over to the left as far as possible and the duodenum to the right. A dissection must then be carefully conducted between the pancreas and the

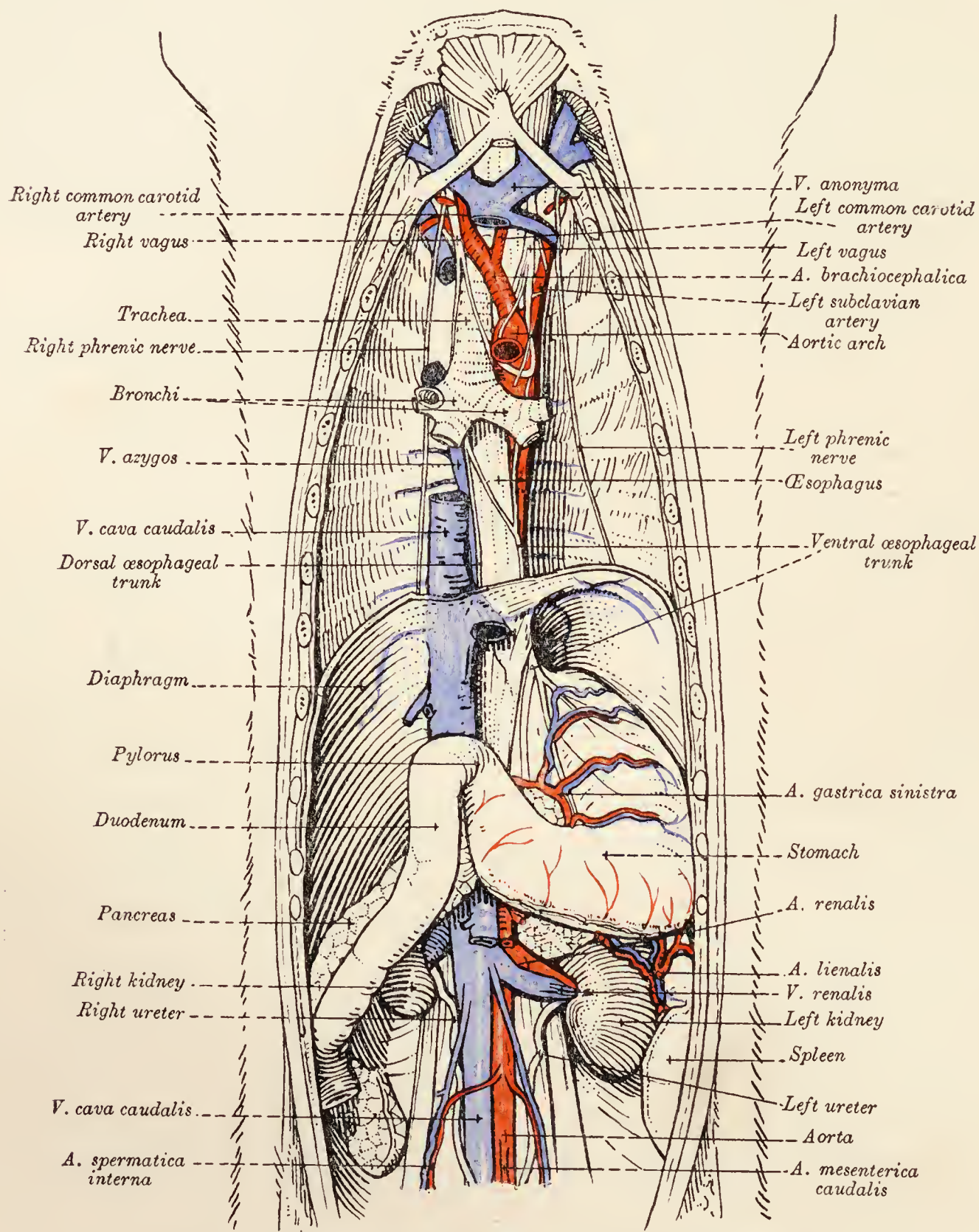

FIG. 16.—Dissection of the male abdomen and thorax.

duodenum, in the angle formed by the stomach and the adjacent part of the descending duodenum. This will also expose the pancreatico-duodenal artery and vein.

It should be noted that the ductus pancreaticus is generally quite small, whereas the ductus pancreaticus accessorius is large.

A. cœliaca.—The cœliac artery is dorsal to the left limb of the pancreas, and is difficult of dissection from its association with

the coeliac ganglia and plexus of the sympathetic nervous system. Possibly the easiest way to find the vessel is by following either the hepatic artery, already encountered at the porta of the liver, or the splenic artery that will be found at the hilus of the spleen.

The cœliac artery is very short and leaves the aorta between the two lumbar parts of the diaphragm. Its branches are the *hepatic, left gastric, and splenic arteries* ; the two last-named usually arising at the same point or even from a short common trunk.

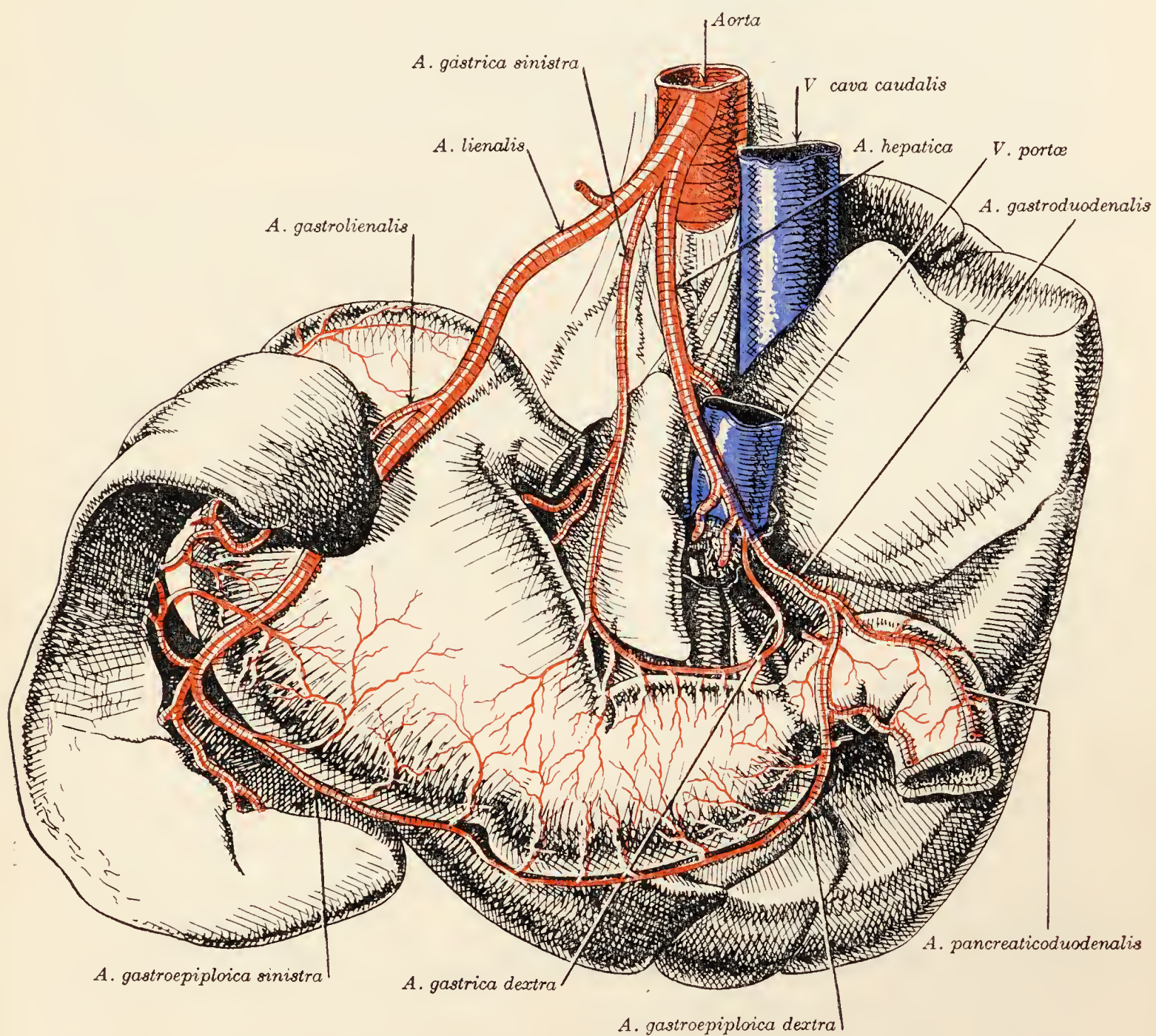

FIG. 17.—The coeliac artery and its branches.

A. hepatica.—The hepatic artery is far from being exclusively devoted to the supply of the liver. Indeed, the greater part of the blood that it carries is destined for the stomach, the duodenum, and the pancreas. Passing in a cranial and ventral direction, the artery reaches the porta of the liver, where it furnishes a variable number (2 to 5) of *proper hepatic arteries* (aa. hepaticæ propriæ) to the liver. Soon after the origin of the last branch to the liver, it contributes a small *right gastric artery* (a. gastrica dextra), which anastomoses with the left artery

of the same name on the lesser curvature of the stomach. About the same point there is commonly the origin of a pancreatic branch.

The hepatic artery continues in the lesser omentum from the porta of the liver to the neighbourhood of the pylorus, where it terminates as the *gastro-duodenal artery* (a. gastroduodenalis), which, in its turn, ends by dividing into *right gastro-epiploic* (a. gastroepiploica dextra) and *pancreatico-duodenal* (a. pancreaticoduodenalis) arteries. The former supplies numerous branches to the region of the pylorus and then follows the greater curvature of the stomach, in the ventral layer of the greater omentum, to anastomose with the left gastro-epiploic branch of the splenic artery.

The pancreatico-duodenal artery, somewhat larger than the gastro-epiploic, follows the lesser curvature of the duodenum. It supplies the duodenum and the adjacent limb of the pancreas, and ends by anastomosing with the first intestinal artery.

A. gastrica sinistra.—The left gastric artery is mainly concerned in the supply of the left part of the stomach (more particularly the lesser curvature) and the region of the cardia. One of its branches follows the lesser curvature and anastomoses with the right gastric branch of the hepatic artery.

A. lienalis.—The splenic artery runs towards the left, dorsal to the pancreas, and in the dorsal layer of the greater omentum. Its terminal branches supply the ventral extremity of the spleen, and its collateral branches of moment are two in number, the *gastro-splenic* and the *left gastro-epiploic* arteries. The former (a. gastrolienalis) terminates in the dorsal end of the spleen and contributes twigs to the stomach. The left gastro-epiploic artery (a. gastroepiploica sinistra) ramifies over the greater curvature of the stomach and finally anastomoses with the right artery of the same name.

The splenic artery supplies several branches (*rami pancreatici*) to the left limb of the pancreas.

Vena portæ.—Since it drains the intestines, stomach, spleen, and pancreas, the portal vein is a vessel of great importance. Found ventral to and to the right of the origin of the coeliac artery, the vein is formed by the union of two venous trunks of considerable size. One of these results from the junction of the splenic and gastric veins, which, in the main, are satellites of the arteries of the same name. The other trunk is produced by the union of the cranial and caudal mesenteric veins and their tributaries, also satellites of homonymous arteries. Thus constituted, the portal vein makes directly for the porta of the liver, and has been previously seen in relation to the hepatic artery and the bile-duct. Close to the porta it is joined by the

gastro-duodenal vein, and usually also by a fair-sized vessel from the pancreas.

Within the liver the portal vein comports itself after the manner of an artery; that is to say, it repeatedly divides and finally ends in capillary spaces, or sinusoids, between the microscopic cells of the liver.

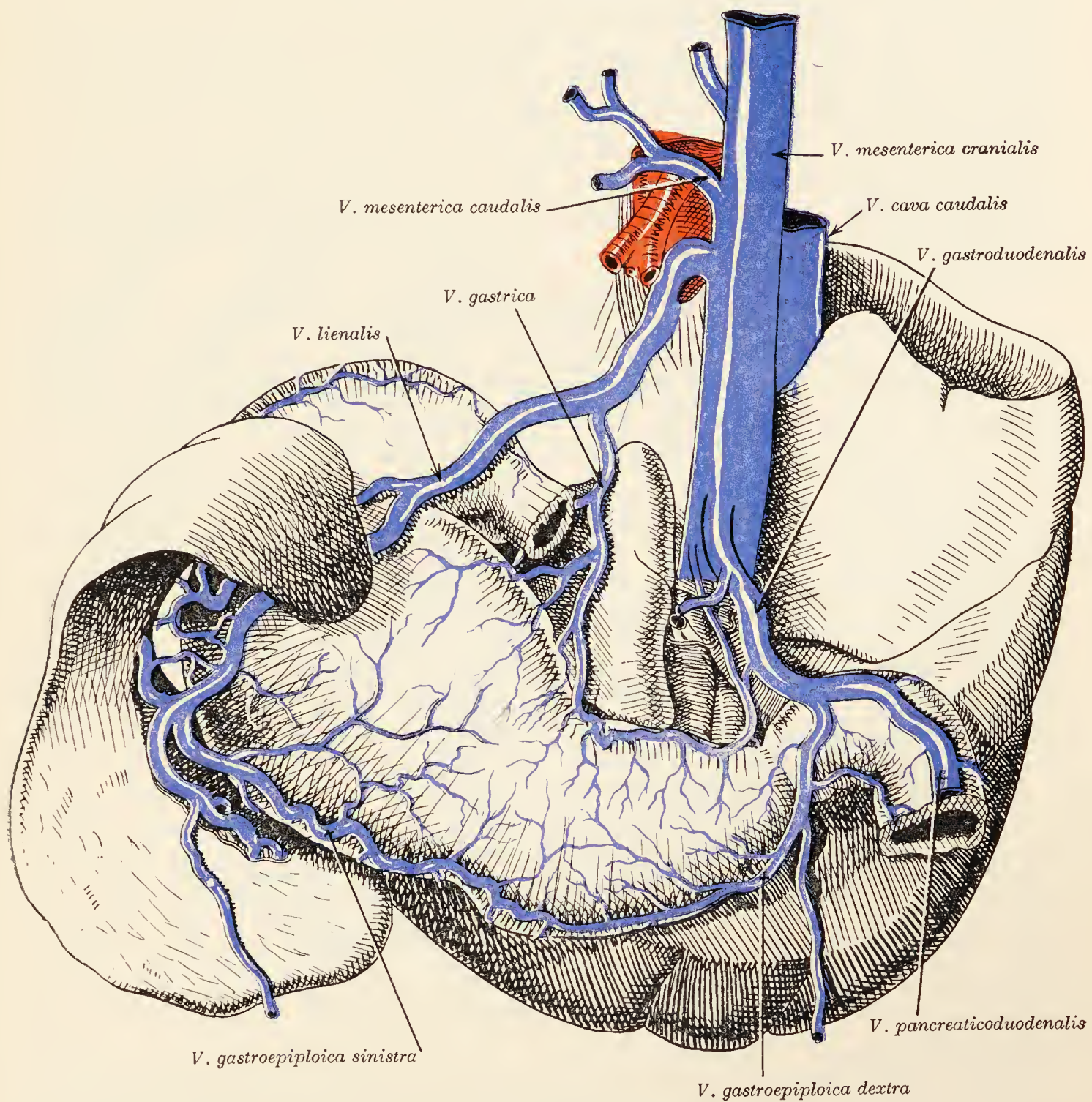

FIG. 18.—The portal vein and its tributaries.

Dissection.—Strip the mediastinal pleura from the surface of the pericardium and expose the phrenic nerves. At the same time the fat lying in the precardial mediastinum should be removed, in order that the entire length of the nerves may be demonstrated. If the subject is a young one, the thymus should be found in the precardial mediastinum. Other structures to be sought are the pericardiaco-phrenic, thymic, and mediastinal branches of the internal thoracic artery.

A. thoracica interna.—The greater part of the internal thoracic artery has already been examined. Its origin, the first

part of its course, and some of its earlier branches remain for consideration. The vessel is a branch of the subclavian artery and arises at the first rib. From this point it runs obliquely in a caudal and ventral direction in the precardial mediastinum, and thus reaches the sternum, where its relationship to the transverse thoracic muscle begins. The collateral branches now to be dissected are as follows :

(1.) The *pericardiacophrenic artery* (a. pericardiacophrenica) is usually very small and follows the phrenic nerve as far as the pericardium. (2) Branches to the thymus (aa. thymicæ) are naturally most easily demonstrated in the young. (3) Several small arteries are distributed in the precardial mediastinum (aa. mediastinales) and small bronchial branches (rami bronchiales) to the apical lobe of the lung.

V. thoracica interna.—The internal thoracic vein is a satellite of the artery of the same name and receives tributaries equivalent to the branches of the artery. The mode of termination of the vein is subject to some variation. It may open into the innominate vein of its own side, or into the cranial vena cava.

Thymus.—If the animal is more than two or three years old, there is little chance of seeing more than the merest trace of the thymus. When present and of good size, the organ is a greyish lobulated body lying in the precardial mediastinum, ventral to the trachea and large vessels, and flattened laterally in conformity with the place of its location. At its maximum development the thymus extends a little beyond the first rib on the one hand, and overlaps the pericardium slightly on the other.

The Lungs (*Pulmones*).—Each lung is a soft, spongy organ occupying a considerable part of one side of the thoracic cavity and, as has been seen, in intimate association with the pleura of that side. With the exception of attachments by its *root* (radix pulmonis) and the pulmonary ligament, each lung lies free. The lungs of the dog are frequently of a greyish colour due to pigmentation.

Deep fissures (incisuræ interlobares), cutting the substance of the organ to its root, divide each lung into lobes. The left lung is completely divided into two parts, of which the more cranial is, in its turn, partially subdivided. The completely isolated lobe is basal in position and related to the diaphragm—the *diaphragmatic lobe* (lobus diaphragmaticus). The imperfectly separated lobes are known as *apical* (lobus apicalis) and *cardiac* (lobus cardiacus) from their position and relations.

The right lung has apical, cardiac, and diaphragmatic lobes completely separated from each other, and, in addition, an *intermediate lobe* (lobus intermedius) occupying the space between the diaphragmatic lobes of the two lungs, the heart, and the

diaphragm. The intermediate lobe is irregularly pyramidal, with its base applied to the diaphragm. At its ventral angle there is a deep, rounded notch, in which are lodged the caudal vena cava, the right phrenic nerve, and the fold of pleura associated with these structures.

The lateral or *costal surface* (facies costalis) of each lung is smooth and glistening from the presence upon it of visceral pleura. Being applied closely to the wall of the chest, the surface follows the curve of the ribs and is, therefore, convex dorso-ventrally. When the lungs have been satisfactorily hardened by

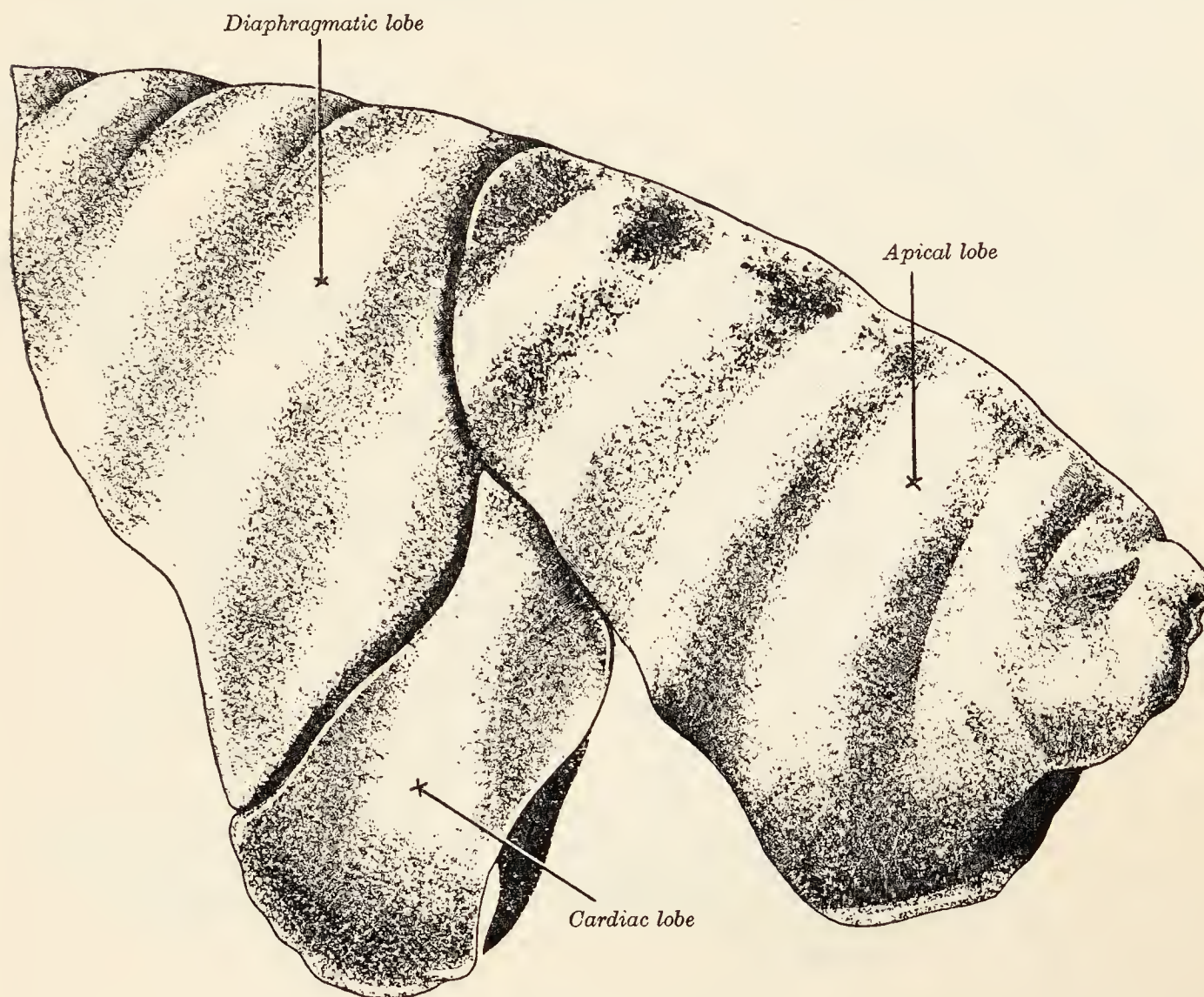

FIG. 19.—Lateral surface of the right lung.

preservative before the chest is opened, the surface is marked by grooves that indicate the position of the ribs.

The medial or *mediastinal surface* (facies mediastinalis) is of much smaller extent owing to the fact that the diaphragm encroaches more upon the thorax medially than laterally. The presence of the heart produces a deep depression on this face. Immediately dorsal to the cardiac depression is the *hilus pulmonis*—that is, the point of attachment of the root. Cranial to the cardiac depression, each lung, if well hardened, shows a curved groove for the internal thoracic artery.

Though these are the general features of the mediastinal surface, there are certain points of dissimilarity in the two lungs.

In addition to the cardiac depression, the left lung possesses a deep groove, dorsal to the hilus and the pulmonary ligament, in which lies the aorta. The rest of the surface is flattened.

The mediastinal surface of the right lung has an extensive cardiac depression, in the formation of which the intermediate lobe plays a part. Running from the neighbourhood of the lung apex is a broad groove for the cranial vena cava; and dorsal to the hilus, and connected with the caval groove, there is a deep, slightly curved channel for the vena azygos. Caudal to the lung

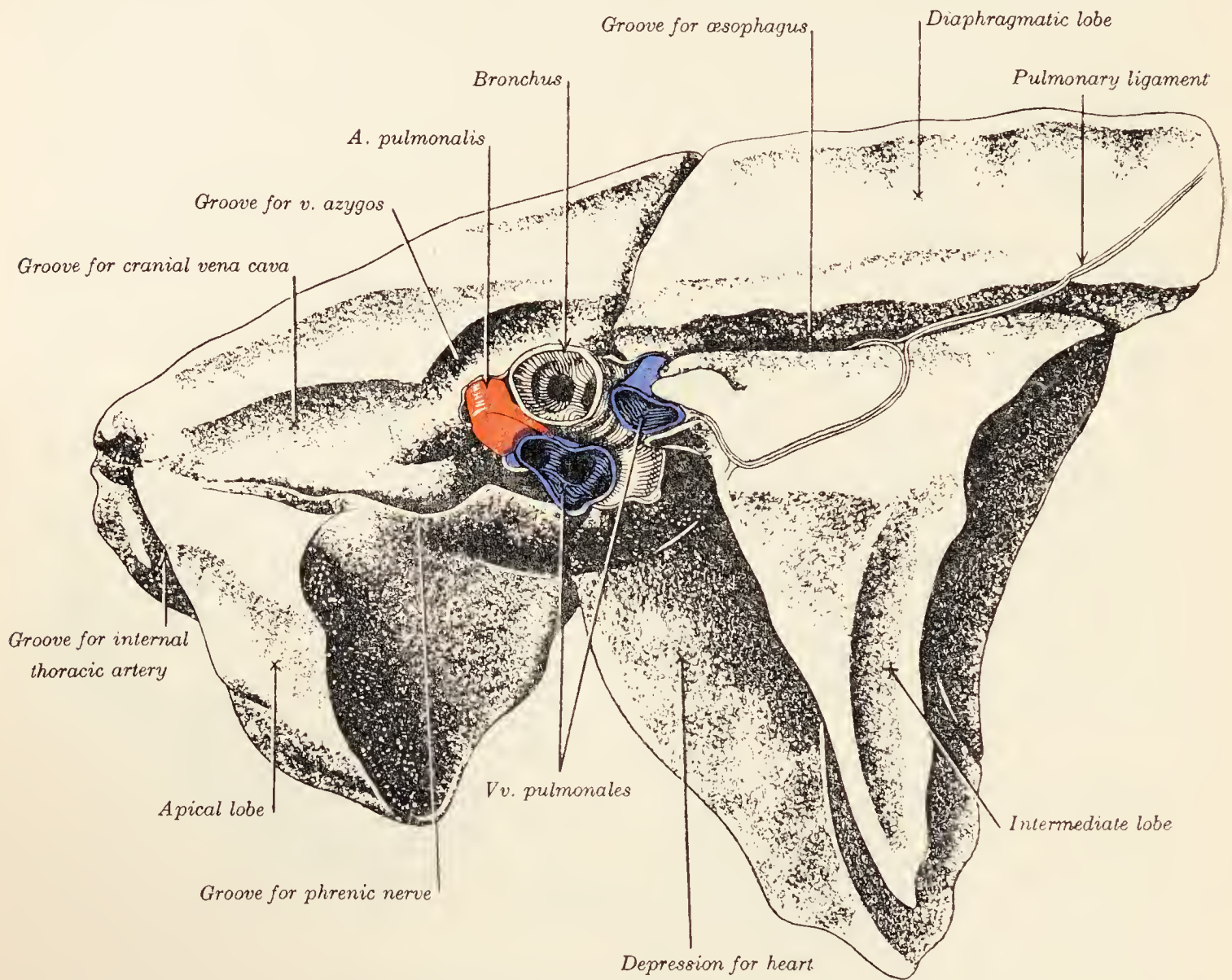

FIG. 20.—Medial aspect of the right lung.

root and partly formed by the intermediate lobe, there occurs a broad groove for the oesophagus. The intermediate lobe itself forms a prominent, pointed projection on the surface. Frequently the cardiac depression is crossed by a narrow, shallow groove caused by the right phrenic nerve.

The dorsal or *obtuse border* (margo obtusus) of each lung is adapted to the channel formed by the ribs and the vertebræ, and consequently is thin at the apex, but becomes thick and rounded towards the base of the organ.

The ventral or *acute border* (margo acutus) is much shorter and thin throughout. It occupies the narrow space (sinus costo-

mediastinalis) between the ribs and the mediastinal septum, and is notched for the accommodation of the heart (*incisura cardiaca*). The cardiac notch is much deeper in the right lung than it is in the left; consequently more of the heart is uncovered by lung on the right side of the chest than on the left.

The *apex* (*apex pulmonis*) of the lung is free, bluntly pointed, and laterally flattened. The *base* (*basis pulmonis*), being applied to the diaphragm, possesses a concave surface (*facies diaphragmatica*) that slopes in a caudal and lateral direction. Except medially, the border circumscribing the base is sharp and fits into the narrow space between the diaphragm and the ribs (*sinus phrenicocostalis*).

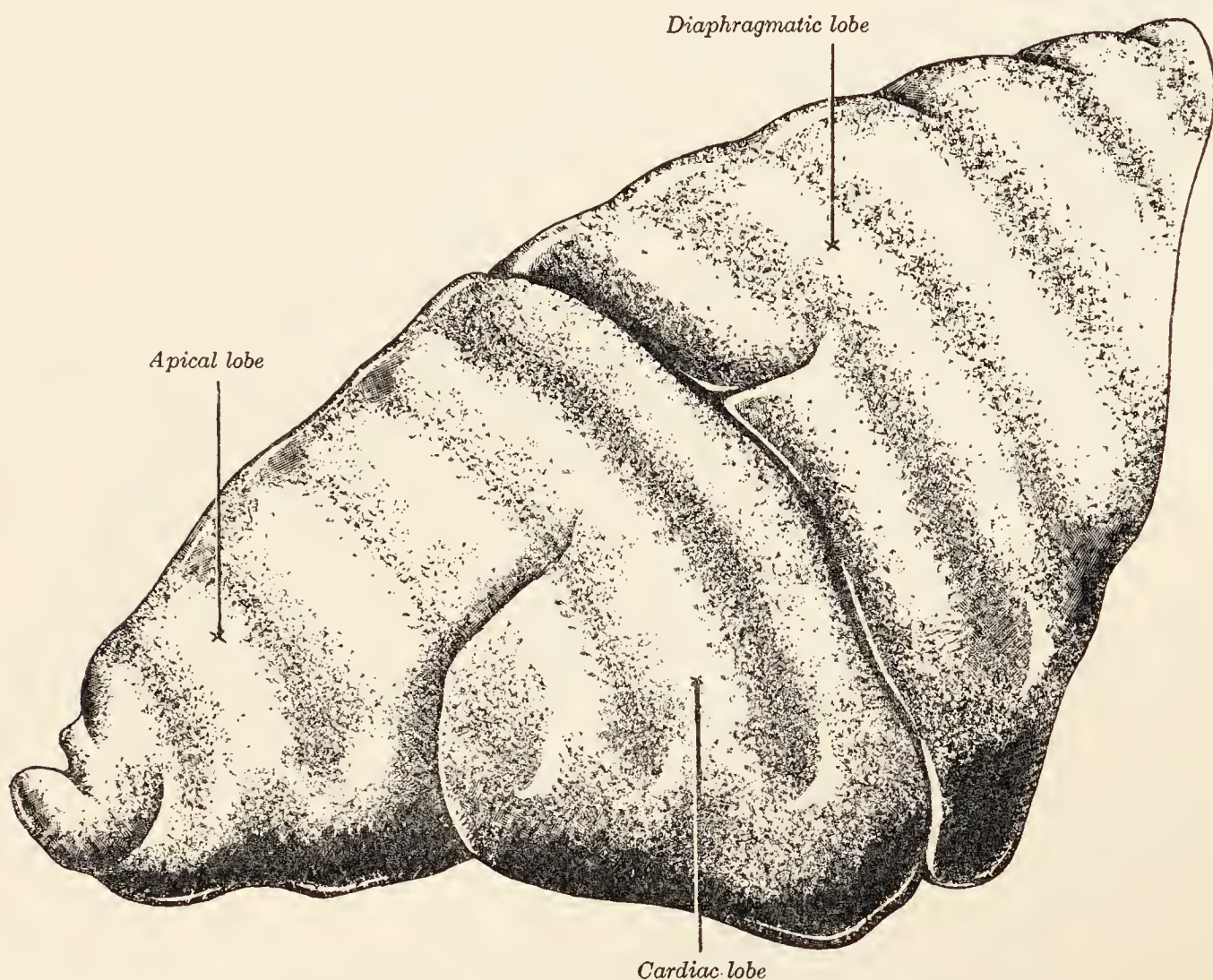

FIG. 21.—Lateral surface of the left lung.

It will be noticed that the two lungs differ in conspicuous respects. The *incisura cardiaca* is deeper in the right lung because the more bulky part of the heart, the base, inclines towards the right side of the body. The right lung is the larger and possesses an extra (intermediate) lobe. The apex of the right lung is blunter than that of the left.

Dissection.—The constituents of the root of the lung should now be isolated. In removing the pleura and the fatty connective tissue, great care should be exercised not to injure the pulmonary plexus of nerves that is cranial to the root. The plexus is more accessible on the left side, the vena cava interfering with its dissection on the right. The various structures should be followed into the interior of the lung, in order that their manner of branching may be observed.

The Root of the Lung (*Radix pulmonis*).—The root of each lung contains the following structures: (1) Several pulmonary veins conveying blood from the lung to the heart. Although it is difficult to indicate the relative position of the root constituents precisely without making the account of undue length, it may be said that, speaking generally, the pulmonary veins are most ventral. (2) Pulmonary artery distinguished from the veins by the greater thickness of its wall, and by a somewhat more dorsal position. (3) Bronchus, a large air-tube produced by the division

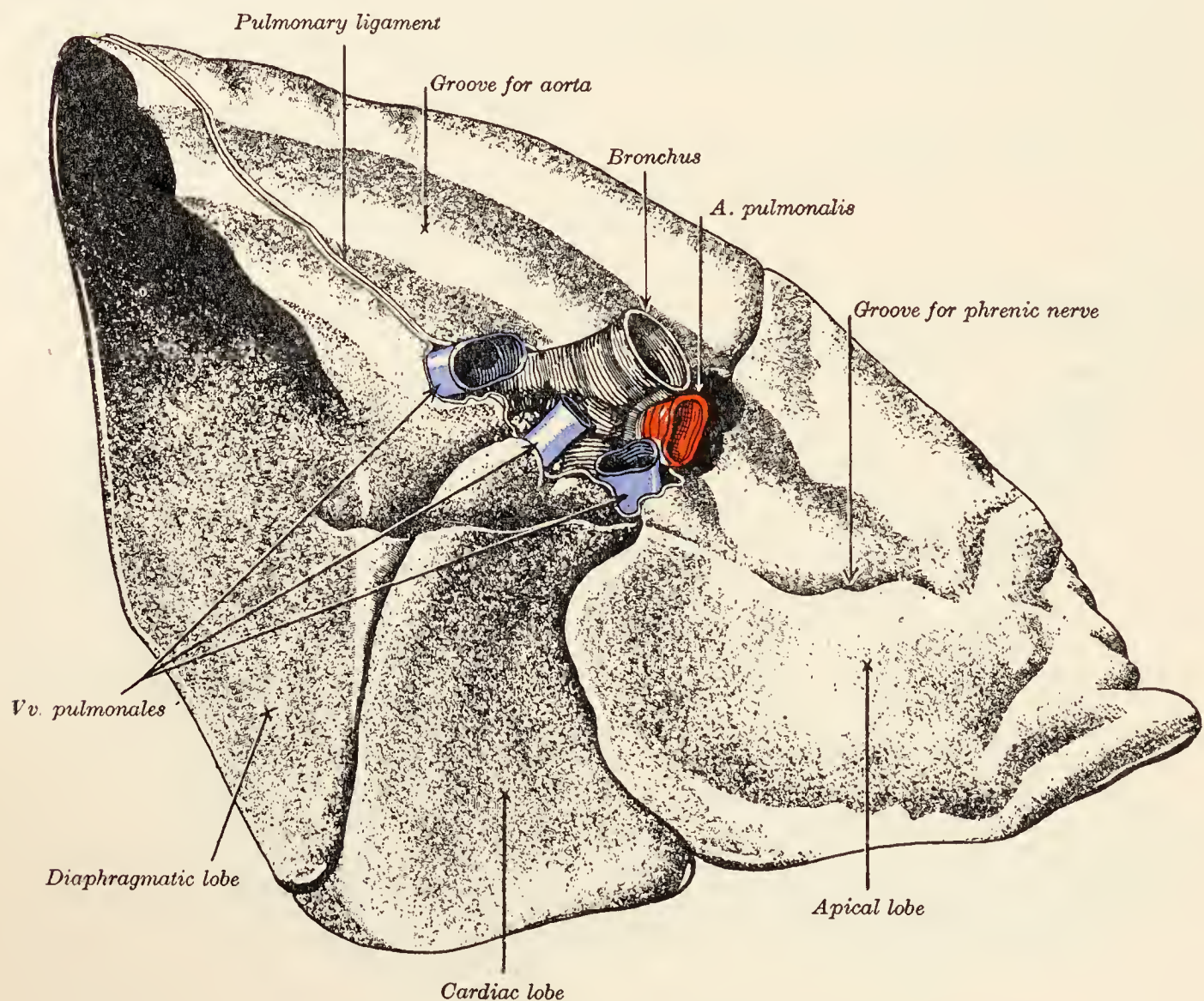

FIG. 22.—Medial aspect of the left lung.

of the trachea. The bronchus occupies the dorsal part of the lung root. (4) Bronchial arteries of small size. (5) Nerves in the form of the pulmonary plexus, which is produced by the intercommunicating branches from the vagus and sympathetic nerves, and is connected with the cardiac plexus. (6) Lymphatic vessels and lymph-glands (*lymphoglandulæ bronchiales*).

Each root has certain structures closely related to it. The vena azygos curves round the root of the right lung; and the aorta is similarly disposed on the left side. Both roots are crossed by the vagus nerve; and the phrenic nerve, though not in contact with, is ventral to the root. Both roots, moreover, have a pulmonary ligament continued towards the diaphragm.

It should be noted that, because of restriction exercised by associated structures and the conformation of certain parts of the thorax, the whole of the lung cannot play an equal part in the process of respiration. Clearly, expansion of the lung in the region of the hilus is impeded by the bronchus and large vessels, and at the apex by the comparative straightness and immobility of the ribs in the cranial part of the thorax. Expansion is greatest where the lung is related to the diaphragm and the ribs in its vicinity.

N. phrenicus.—The origin of the phrenic nerve by three roots from the fifth, sixth, and seventh cervical nerves has already been noted. Both right and left nerves enter the thorax ventral to a subclavian artery and pass through the precardial mediastinum. They then cross the pericardium ventral to the roots of the lungs. The left nerve continues through the post-cardial mediastinum to the diaphragm, but the right nerve courses along the lateral aspect of the caudal vena cava and is therefore not contained within the mediastinal septum, but in the special fold of pleura provided for the caval vein. There is a further difference in the relations of the two nerves. The left crosses the commencement of the aortic arch and the pulmonary artery, the pericardium intervening; whereas the right lies along the face of the cranial vena cava.

The Pericardium (*Pericardium*).—The pericardium is a fibro-serous sac enveloping the heart. It is conical in form with the base of the cone looking towards the vertebræ and the entrance to the chest. The apex points towards the sternum and the diaphragm. Between the pericardium and the sternum there is no attachment; but the apex of the sac is connected with the fleshy part of the diaphragm by a strong, flattened ligament. The outer face of the pericardium is covered by pleura (*pleura pericardiaca*), and, as has just been noticed, is crossed by the phrenic nerves.

The outer layer of the pericardium is composed of strong fibrous tissue, and is continued, as tubular investments, on to the large vessels associated with the base of the heart.

Dissection.—Make a crucial incision through the pericardium and examine its interior.

Within the fibrous pericardium is a serous membrane disposed after the customary manner of its kind: that is to say, the parietal part of the membrane lines the fibrous pericardium, and is reflected along the great vessels on to the heart itself as the visceral pericardium or *epicardium*. It will be observed that the aorta and pulmonary artery are enclosed within a common tubular sheath of the serous pericardium. Dorsal to these vessels

is a passage, the *transverse sinus of the pericardium* (sinus transversus pericardii).

The serous membrane endows the fibrous pericardium and the surface of the heart with a smooth glistening appearance, and, like all other serous membranes, is always moist.

Vena cava cranialis.—The cranial vena cava is a large vessel formed, on about the level of the middle of the first sternal segment, by the union of the right and left innominate veins. Each innominate vein (v. anonyma) in its turn results from the junction of the jugular and subclavian veins of its own side. As collateral tributaries, each innominate vein has the internal thoracic vein and a common trunk formed by the vertebral and costo-cervical veins flowing into it. Any of these, however, may join the vena cava directly.

The cranial vena cava lies in the precardial mediastinum ventral to the trachea, and pierces the pericardium to the right of the aortic arch. The vein terminates by opening into the right atrium of the heart.

During the process of cleaning the vena cava, several *mediastinal lymph-glands* (lymphoglandulæ mediastinales) will be revealed. Some of these are ventral to the vein: others are between the vein and the trachea.

Vena azygos.—The azygos vein begins in the abdomen and drains a considerable proportion of the wall of the chest. At the present moment only its terminal part can be examined. The vein joins the cranial vena cava just as this is entering the heart, or it may open into the right atrium itself.

Vena cava caudalis.—The caudal vena cava begins on a level with the last lumbar vertebra, and enters the thorax by the foramen venæ cavæ of the diaphragm. The thoracic part of the vein, which is all that should be examined now, lies in a notch in the intermediate lobe of the right lung, enclosed in a fold of pleura. The vein passes through the pericardium and opens into the right atrium of the heart.

The right phrenic nerve, as has already been seen, lies lateral and ventral to the vein.

Dissection.—In order to give more room for the dissection of the heart, etc., the lungs may now be removed.

The Heart (*Cor*).—The heart is a hollow muscular organ in the form of an irregular cone placed so obliquely in the chest that its *base* (basis cordis) looks slightly towards the vertebral column, but mainly towards the entrance to the thorax. The blunt *apex* (apex cordis), on the other hand, is directed mainly toward the diaphragm, but also towards the ventral aspect of the body and slightly towards the left.

The heart of the dog is flattened in an oblique dorso-ventral direction, so that it presents convex sterno-costal and diaphragmatic surfaces and thick right and left borders.

The exterior of the heart is divided into areas corresponding to the four cavities in the interior. Forming the base are the two atria, separated from the much larger ventricles by the *coronary groove* (sulcus coronarius), which is continuous round the whole heart except where interrupted by the pulmonary artery. Owing

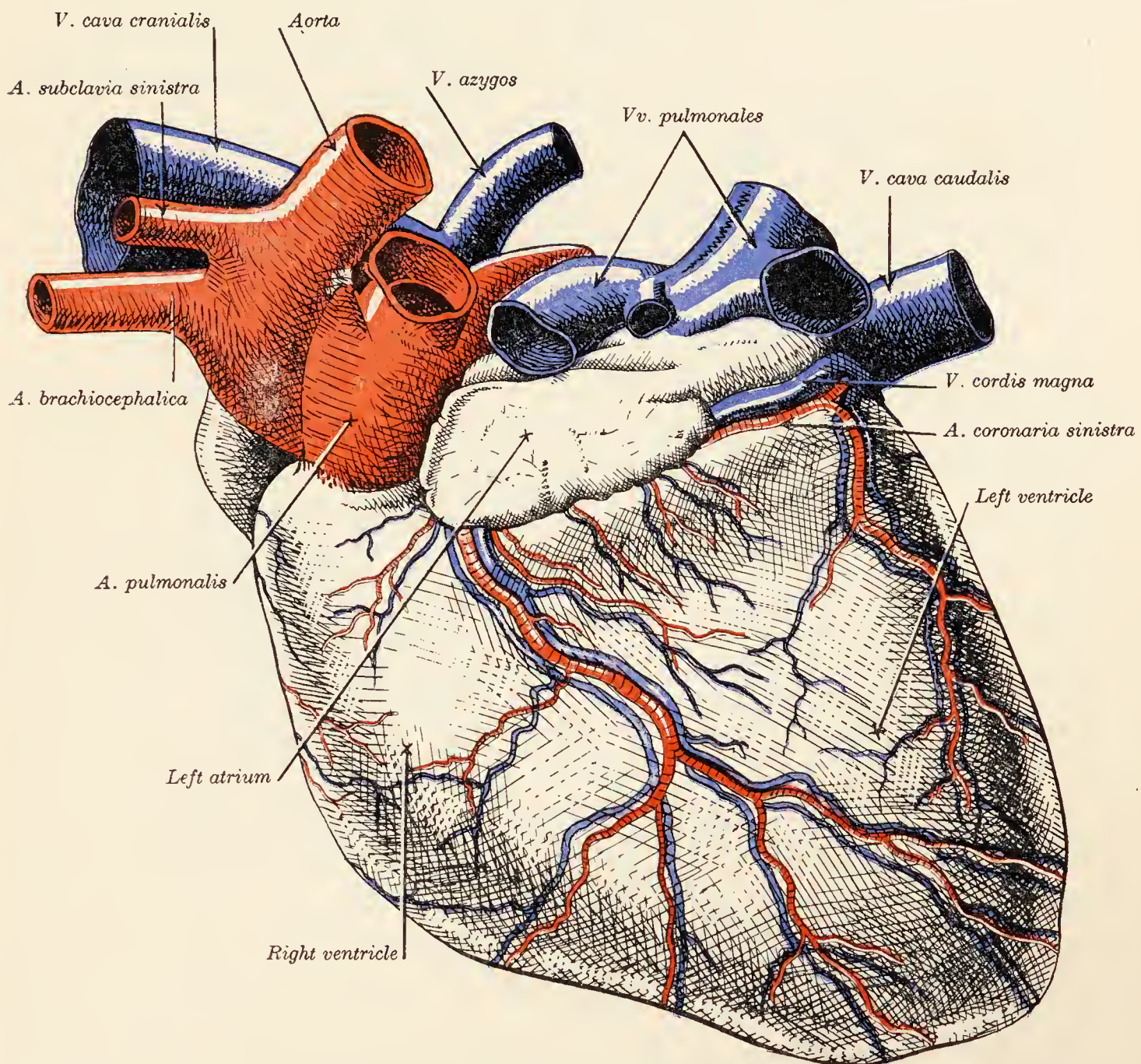

FIG. 23.—Left aspect of the heart.

to the presence of fat and blood-vessels, the depth of the sulcus cannot be properly estimated in the undissected heart.

Externally the distinction between the right and left atria is very imperfectly marked, except on the left side. Caudally there is only a faint line of demarcation between the two chambers in the form of a shallow groove between the pulmonary veins and the caudal vena cava. Consequently the common atrial mass is crescentic in form, the horns of the crescent being two free projections, the *auriculæ cordis*, separated from each other by the pulmonary artery and the aorta.

The ventricular part of the heart is responsible for the conical shape of the organ as a whole. Its base is connected with the atria, while its apex forms the apex of the entire organ. The common mass of the two ventricles presents two surfaces and two borders. The sterno-costal face (*facies sternocostalis*) is convex and is crossed obliquely by a furrow, the *left*¹ *longitudinal groove* (*sulcus longitudinalis sinistra*), which begins at the root of the pulmonary artery and extends as far as the right border. The

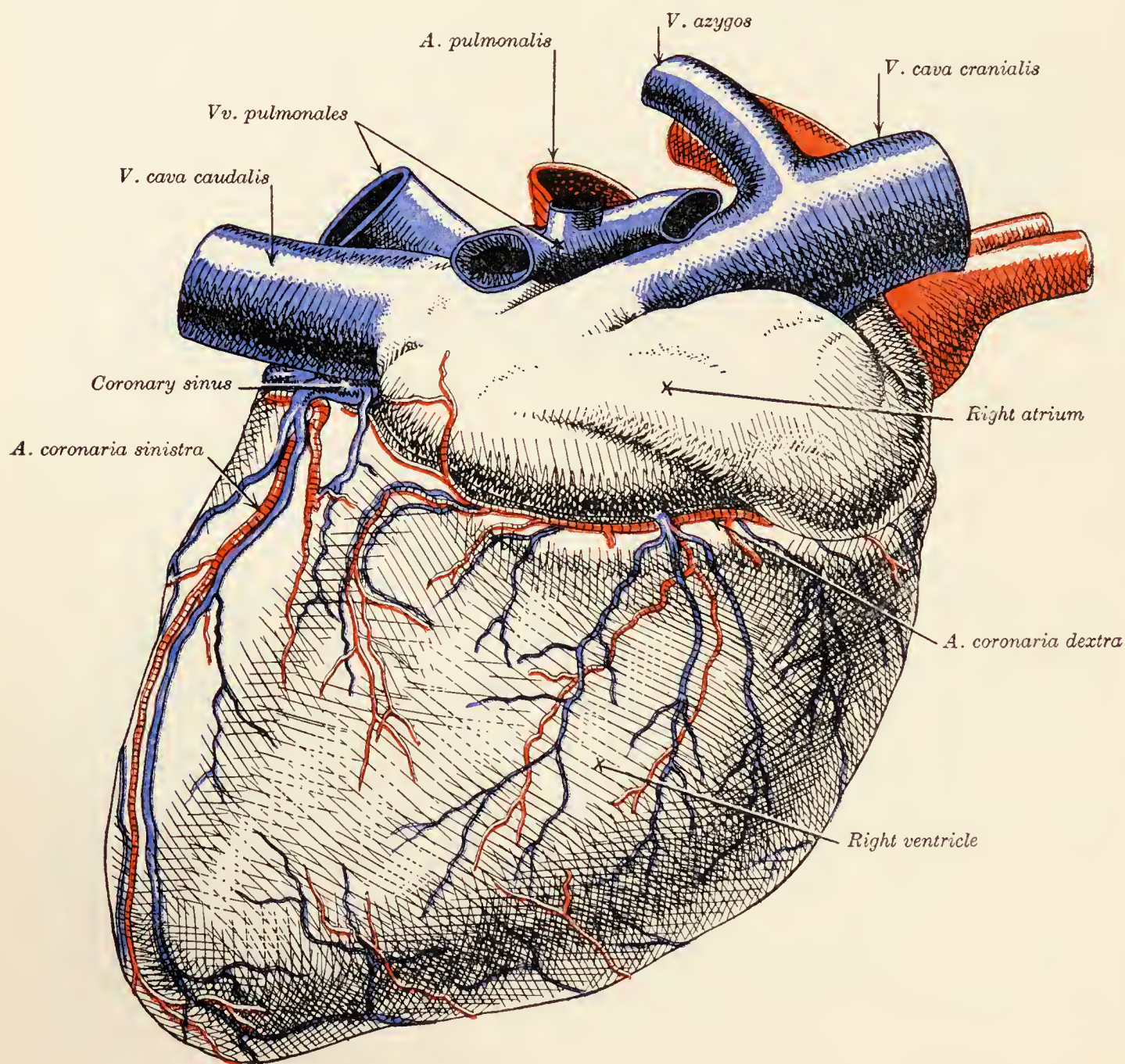

FIG. 24.—Right aspect of the heart.

diaphragmatic surface (*facies diaphragmatica*) differs in being not so convex and of much smaller extent. It is traversed by a *right*¹ *longitudinal groove* (*sulcus longitudinalis dextra*), which begins at the coronary sulcus opposite the terminal part of the caudal vena cava, and ends by joining the left longitudinal sulcus at the right border of the heart. The two grooves indicate the position of the septum between the two ventricles.

¹ Owing to the shape of the dog's heart and the direction of its long axis, the left and right longitudinal grooves are ventral and dorsal respectively.

The borders of the heart differ considerably. The right is the longer, the more convex, and much the sharper, and is notched where the two longitudinal grooves join a little to the right of the apex.

Dissection.—The vessels and nerves that supply the substance of the heart should now be examined. In order to do this it is necessary to remove the epicardium and subjacent fat from the grooves. The remains of the pericardium should also be cleared away.

The wall of the heart is supplied with blood by the two coronary arteries, right and left.

A. coronaria dextra.—The right coronary artery leaves the aorta behind the right valve that guards the exit into this vessel from the left ventricle. From this point it runs along the right part of the coronary groove to the diaphragmatic surface of the heart, where it gives off a descending branch (*ramus descendens*), which traverses the right longitudinal sulcus.

A. coronaria sinistra.—The left coronary artery is much larger than the right, and leaves the aorta behind its left valve to pass backwards to the right of the pulmonary artery. Its circumflex branch (*ramus circumflexus*) runs along the coronary groove to the diaphragmatic surface, where it ends close to the termination of the right artery. Numerous branches ramify over the surface of the left ventricle, but the largest (*ramus descendens*) leaves the coronary artery very early and follows the left longitudinal groove. Another descending branch of smaller size leaves the coronary artery close to its termination, and is distributed over the wall of the ventricle.

Vv. cordis.—An examination of the coronary groove on a level with the pulmonary veins and the caudal vena cava will reveal a large venous trunk of no great length. This is the *coronary sinus* (*sinus coronarius*) in which the large vein of the heart (*v. cordis magna*) ends. By means of the sinus the bulk of the blood from the wall of the organ is transferred to the right atrium. In addition, there are numerous small veins that open directly into the atrium.

Dissection.—Now proceed to examine the interior of the heart, beginning with the right atrium. In order to open this cavity most advantageously, it is necessary to make two incisions. (1) Enter the knife at the termination of the caudal vena cava and carry it in a straight line to the point at which the cranial vena cava joins the heart. (2) From the middle of the first incision carry a second to the tip of the auricle of the atrium.

The Cavities of the Heart. *Atrium dextrum.*—As an examination of the exterior of the heart has shown, each atrium is divisible into a main part intimately connected with the other atrium and the ventricle of its own side, and a freer auricle (*auricula cordis*).

Like all the cavities of the heart, the right atrium has a smooth, glistening lining, the *endocardium*; but the wall of the auricle and the right wall of the main cavity are rendered uneven by the presence of reticulate muscular ridges known as the *musculi pectinati*. The ridges end at a prominent, semilunar crest, the *crista terminalis*, which corresponds in position to a shallow and often very imperfectly defined groove, the *sulcus terminalis*, on the exterior of the atrium.

The openings by which blood enters the atrium are as follows : (1) The opening of the caudal vena cava ; (2) the opening of the cranial vena cava ; (3) the opening of the coronary sinus ; (4) the openings of the small veins of the heart.

The caval openings occupy the opposite ends of the atrium. Between them is a semilunar ridge projecting from the wall of the cavity, and known as the *intervenous tubercle* (*tuberculum intervenosum*). The coronary sinus opens immediately ventral to the caudal caval opening, and between this and the orifice that leads from the atrium into the right ventricle. A variable fold of endocardium and subendocardial tissue, the *valve of the vena cava* (*valvula venæ cavæ*), exists between the mouth of the coronary sinus and the caval opening.

Blood passes from the atrium into the right ventricle by a large, rounded *atrio-ventricular orifice*, which occupies the whole of the floor of the main part of the atrium.

The septum between the right and left atria (*septum atriorum*) is not equally thick throughout. The thinnest part is at the bottom of a poorly defined depression, the *fossa ovalis*, which marks the position of an embryonic connection (*foramen ovale*) between the two cavities.

Dissection.—The right ventricle must now be opened. Make an incision through the wall of the ventricle parallel to, and a short distance from, the coronary sulcus. Care must be taken not to insert the knife too deeply, or the tricuspid valve may be injured. The incision should be carried well towards the commencement of the pulmonary artery. A second incision must begin where the first finished, *i.e.*, near the pulmonary artery, and should be carried parallel to, and a short distance from, the longitudinal groove as far as the right border of the heart.

Ventriculus dexter.—The cavity of the right ventricle has a triangular outline. The base of the triangle is formed by the right border of the heart, and its apex by that part of the ventricle which is known as the *conus arteriosus* from its conical shape and its communication with the pulmonary artery. The cavity of the ventricle does not reach the apex of the heart, but stops short on a level with the point at which the longitudinal groove of the exterior crosses the right border.

It will be observed that the septum between the two ventricles

(septum ventriculorum) is convex towards the right, thus causing the cavity of the right ventricle to present a crescentic outline were a transverse section to be made.

The whole of the interior of the wall of the ventricle is irregular owing to the presence of fleshy ridges (*trabeculæ carneæ*), least well marked in the *conus arteriosus*. Some of the *trabeculæ* are ridges simply; others are in the form of cords attached at their two ends. Three or more conical, muscular processes, known as the *musculi papillares*, have filamentous *tendinous* cords, (*chordæ tendineæ*) attached to their apices. One or more slender, and often branched, muscular cords pass across the cavity of the ventricle from the septum to the outer wall.

The opening (*ostium atrioventriculare dextrum*) from the atrium into the ventricle is guarded by the *tricuspid valve* (*valvula tricuspidalis*), composed of three triangular, membranous cusps. The bases of the cusps are attached to the margin of the atrio-ventricular orifice, and each cusp has *chordæ tendineæ* affixed to its margin and ventricular surface. Most usually smaller cusps, of similar form, intervene between the three major cusps.

The exit from the ventricle, *i.e.* the opening (*ostium pulmonale*) into the pulmonary artery, is provided with three pocket-shaped semilunar valves so arranged as to prevent the backward flow of blood from the artery into the ventricle, but offering no obstacle to the passage of blood from the ventricle into the artery.

Dissection.—Now proceed to examine the left side of the heart, beginning with the left atrium. To open this chamber it is only necessary to make one incision, beginning far back and cutting forwards to the extremity of the auricular appendage. The incision should be made at no great distance from the coronary sulcus, in order to avoid injury to the terminations of the pulmonary veins.

Atrium sinistrum.—In its outward characters the left atrium differs somewhat from the corresponding chamber on the right side of the heart. The auricle is more ventral in position, blunter at its tip, and more or less dentated along its border. In the interior of the cavity the wall is smooth, except in the auricle, in which part alone are there *musculi pectinati*. The number of openings from the pulmonary veins into the atrium is variable (three to five). The atrio-ventricular orifice (*ostium atrio-ventriculare sinistrum*) is oval in outline and somewhat smaller than the corresponding opening in the right chamber.

Dissection.—In order to open the left ventricle an incision should begin near the coronary sulcus and be carried parallel to one longitudinal groove, round the apex and up the other side parallel to the other longitudinal groove.

Ventriculus sinister.—The left ventricle differs from the right in its general shape. It is conical in conformity with the general

form of the ventricular part of the heart, and its apex is continued to the apex of the heart as a whole. Owing to the thickness of its wall, coupled with the fact that the inter-ventricular septum is concave towards the left, a transverse section of the left ventricle presents an oval or rounded outline.

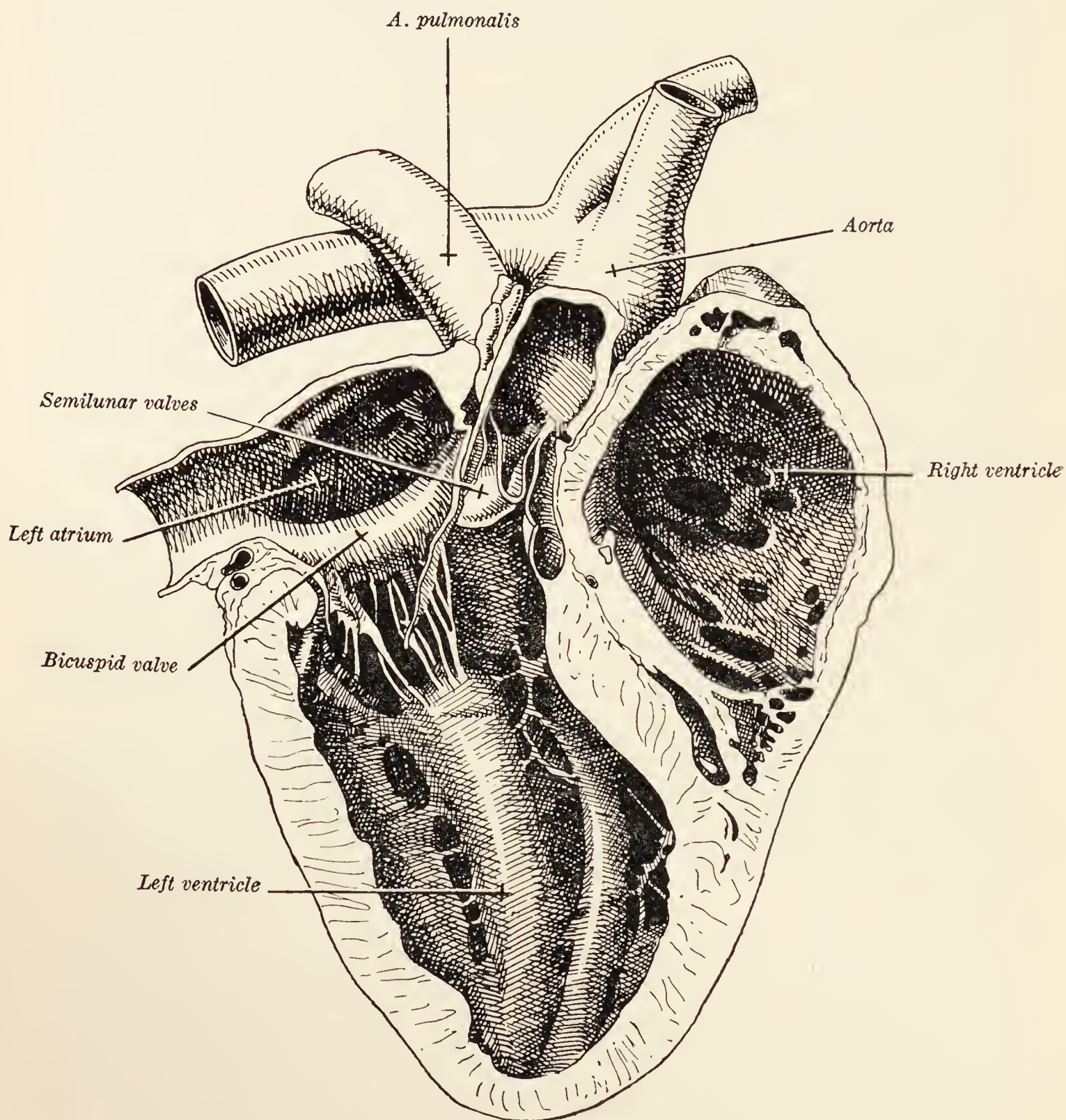

FIG. 25.—Longitudinal section of the heart. Left segment.

Usually the trabeculæ carneæ are less conspicuous than in the right ventricle; and the papillary muscles are larger and only two in number.

The atrio-ventricular opening is provided with a valve of two cusps (valvula bicuspidalis), each being larger and stronger than the segments of the tricuspid valve. As on the right side, there are generally smaller cusps intervening between the major segments.

The exit from the ventricles is by the aortic opening (ostium aorticum), around which are arranged three semilunar valves similar to those guarding the entrance to the pulmonary artery but stronger in structure. Their examination will be more easily effected at a later stage of the dissection.

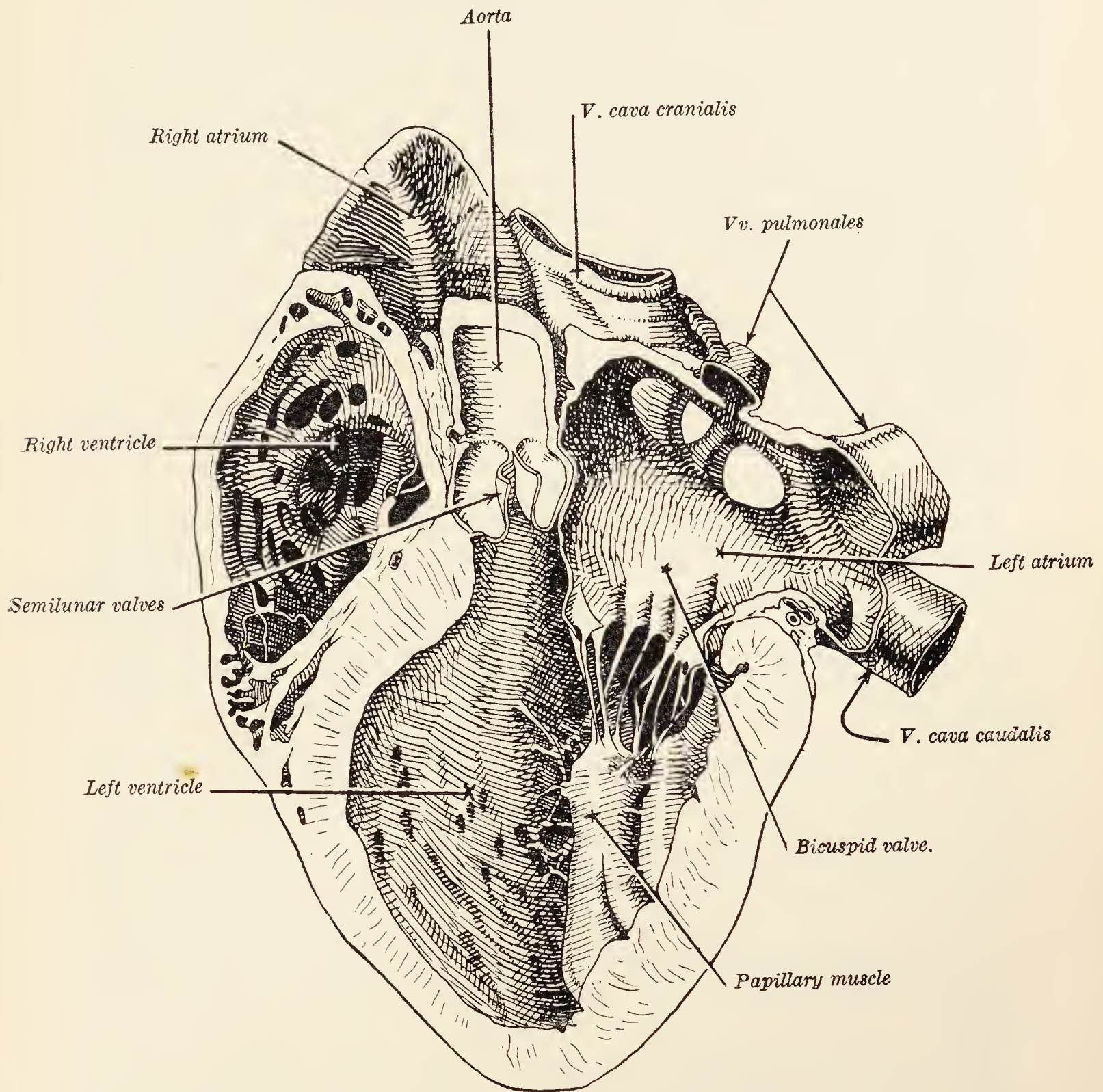

FIG. 26.—Longitudinal section of the heart. Right segment.

A. pulmonalis.—The pulmonary artery is the large vessel that leaves the conus arteriosus of the right ventricle. It lies at first between the auricles of the right and left atria, with the aorta on its right. After a short oblique course in a dorsal and caudal direction, the artery terminates by dividing into right and left branches that enter the right and left lungs respectively.

Aorta.—The aorta—the main artery of the body as a whole—leaves the left ventricle. The first part of the vessel forms an

arch, which is generally considered to be divisible into (1) the ascending aorta, and (2) the aortic arch proper. A strict division, however, is impracticable in the dog, and it is sufficient to say that the ascending aorta is that part from which the coronary arteries arise. The vessel is here slightly dilated into three *sinuses of the aorta* (*sinus aortæ*), corresponding in position to the semilunar valves at the aortic entrance.

The aortic arch has its convexity looking dorso-cranialwards and towards the left. From the convexity spring two vessels, the *brachio-cephalic* and *left subclavian* arteries. The concavity of the arch is closely related to the pulmonary artery, with which it is connected by a fibrous cord, the *ligamentum arteriosum* representing an embryonic communication between the two vessels.

Dorsally the aortic arch is related to the trachea and œsophagus. The left vagus, cardiac, and recurrent nerves cross the ventral surface of the arch near its termination.

The curve of the arch brings the artery into contact with the vertebral column, at which point the descending aorta (*aorta descendens*) may be held to begin.

Dissection.—The vessels leaving the aortic arch should be followed to the entrance to the chest. This is facilitated by cutting through the cartilages of the first pair of ribs where they join the bony segment of the rib. The first segment of the sternum, with the cartilages attached, may now be turned over towards the head. The cranial vena cava should also be cut across. In cleaning the arteries great care must be taken to preserve intact the numerous nerves—some of them small—that are related to the vessels.

A. brachiocephalica.—The brachio-cephalic artery is the larger of the two vessels arising from the aortic arch, and is the first to take origin therefrom. It leaves the arch about the median plane and passes towards the thoracic inlet immediately ventral to the trachea. The brachio-cephalic artery gives origin to the *left common carotid artery*, and shortly afterwards terminates by dividing into the *right subclavian* and *right common carotid* arteries.

A. carotis communis sinistra.—The left common carotid artery begins ventral to the trachea and travels to the thoracic entrance by running obliquely across the ventral face of the œsophagus.

A. subclavia dextra.—The right subclavian artery curves lateralwards to the cranial border of the first rib. Ventral to it are the right innominate vein, the right phrenic, and vagus and sympathetic nerves. The right recurrent nerve (a branch of the vagus) bends round the caudal border of the artery. The branches of the right subclavian artery are: (1) *Vertebral artery*; (2) *costo-cervical trunk*; (3) *omo-cervical trunk*; (4) *internal thoracic artery*; (5) *axillary artery*.

A. carotis communis dextra.—The right common carotid artery passes to the thoracic inlet by crossing the ventral surface of the trachea with a slight degree of obliquity.

A. subclavia sinistra.—The left subclavian artery leaves the aortic arch some little distance to the left of the point of origin of the brachio-cephalic artery, and at a more dorsal level. It gains the thoracic inlet by running along a groove formed by the œsophagus and the longus colli muscle. The left phrenic and vagus nerves lie ventral to the artery. Its branches are the same as those of the right subclavian artery.

(1) *A. vertebralis.*—The vertebral artery is of large size, and on the right side crosses the lateral surface of the trachea to disappear between the scalenus and longus colli muscles, and so reach the foramen in the transverse process of the sixth cervical vertebra. Its subsequent course through the foramina of the rest of the cervical vertebræ will be exposed at a later stage in the dissection. The left vertebral artery crosses the œsophagus instead of the trachea.

(2) *Truncus costocervicalis.*—The costo-cervical trunk is a large branch of the subclavian artery running towards the vertebral column within the first rib. Its branches are three in number, namely, the deep cervical and supreme intercostal arteries, and the transverse artery of the neck.

The *deep cervical artery* (a. cervicalis profunda) curves round the cranial border of the first rib dorsal to the attachment of the scalenus muscle.

The supreme intercostal and transverse arteries generally leave the costo-cervical trunk as a short common vessel. The *supreme intercostal artery* (a. intercostalis suprema) runs under the necks of the second and third ribs, and contributes the second, third, and possibly also the fourth intercostal arteries.

The *transverse artery of the neck* (a. transversa colli) pierces the vertebral extremity of the first intercostal space.

(3) *Truncus omocervicalis.*—The omo-cervical trunk, arising from the subclavian within the first rib, at once leaves the thorax and has been found in the triangular space at the root of the neck, where it divides into *ascending cervical* and *transverse scapular* arteries.

(4) *A. thoracica interna.*—The internal thoracic artery leaves the subclavian at the same level as the omo-cervical trunk, but from the opposite side of the artery. The whole of its course has now been exposed.

Dissection.—In order to examine the cardiac and pulmonary nerve-plexuses in their entirety, the aortic arch should be cut at its two ends. Then, if the ligamentum arteriosum be also cut, the arch can be turned forward, thus exposing the trachea, œsophagus, and left recurrent nerve.

Plexus cardiacus et plexus pulmonalis.—These two plexuses are intimately connected with one another. They are formed by intercommunicating branches from the sympathetic (ganglion thoracale primum), the vagus, and the recurrent nerves. More or less independent branches (rami bronchiales) leave the vagus about the level of the tracheal bifurcation and pass into the hilus of the lung as constituents of its root. Nerves from the cardiac plexus pierce the pericardium in the neighbourhood of the pulmonary artery and the aorta.

Dissection.—Remove the heart from the thorax. The vena azygos and the caudal vena cava will be the only vessels requiring division. The semilunar valves should be displayed by slitting open the commencement of the pulmonary artery and the aorta. In doing so the cut should be made between two cusps so as to avoid undue injury.

The Semilunar Valves (*Valvulæ semilunares*).—At the entrance to the aorta and pulmonary artery valves are disposed to prevent the regurgitation of blood from the vessel into the ventricle. Each valve is crescentic and pocket-like, with a convex attached border, and a free margin that projects into the lumen of the artery. In the middle of the free border a small, nodular, fibrous thickening (nodulus valvulæ semilunaris) can be demonstrated in the aortic valves, but is very small or entirely absent in the pulmonary valves. Behind each valve the wall of the artery is slightly dilated to form a sinus.

The three *aortic semilunar valves* (valvulæ semilunares aortæ)—right, left, and caudal in position—are stronger than the pulmonary valves, owing to the circumstance that they have to withstand a greater pressure of blood. From the sinuses behind two of the valves (right and left) openings into the coronary arteries will be readily discovered.

The three *pulmonary semilunar valves* (valvulæ semilunares arteriæ pulmonalis) are cranial, right and left in disposition. The sinuses behind them present no arterial orifices.

The Structure of the Heart.—By far the greater part of the thickness of the wall of the heart is composed of muscular tissue constituting the *myocardium*: much more abundant in the ventricles than in the atria. By careful dissection it is possible to show that the muscular fibres are disposed in indefinite layers, and run circularly and obliquely in direction.

At the junction of the ventricles and the atria are two fibrous rings, surrounding the atrio-ventricular orifices, and affording attachment to the bicuspid and tricuspid valves. Smaller rings of fibrous tissue surround the pulmonary and aortic orifices, and give attachment to the valves of these openings.

Covering the heart externally is the visceral portion of the serous pericardium, the *epicardium*, between which and the

myocardium is a greater or less amount of fat, particularly abundant in the grooves.

The interior of the heart is lined by a smooth, shining membrane, the *endocardium*, continuous with the lining of the blood-vessels and concerned in the formation of the valves.

Arrangement of the Cardiac Orifices.—If the atria be removed the relative position of the openings into and out of the ventricles will be disclosed. Most cranial and towards the left is the pulmonary opening. Immediately caudal to this and slightly to its right is the orifice leading into the aorta. The right and left atrio-ventricular openings are not on the same transverse level; the left opening being the more caudal.

Dissection.—Carefully clean the trachea, the bronchi, the œsophagus, and the vagus nerves. In doing so bronchial lymph-glands (lymphoglandulæ bronchiales) will be found in the neighbourhood of the termination of the trachea, more especially between the diverging bronchi.

The Trachea and Bronchi.—The trachea or tube by which air passes to and from the lungs begins in the neck, traverses the thoracic inlet and precardial mediastinum, and ends in the two bronchi immediately dorsal to the commencement of the aorta. Since the presence of the œsophagus causes it to incline slightly to the right, the thoracic part of the trachea is not exactly in the middle line except at its termination.

The main ventral relations of the trachea in the chest are the two innominate veins, the cranial vena cava, the right subclavian artery, the right and left common carotid arteries, the brachio-cephalic artery, and the aortic arch. Along the left ventral border runs the left recurrent nerve. To the left the trachea is related to the œsophagus, and to the right to the right phrenic and vagus nerves. Dorsally it is in contact with the longus colli muscle, except close to its bifurcation, where the œsophagus, inclining to the right, intervenes.

Of the bronchi, the right is the larger and is in contact with the vena azygos; the left bronchus is crossed dorsally by the œsophagus.

N. vagus.—The right and left vagus nerves, after descending the neck in intimate association with the right and left sympathetic nerve cords, enter the thorax between the innominate vein and subclavian artery of their own side. The close relationship of the vagus and sympathetic nerves ceases within the first rib or the first intercostal space.

In the precardial and cardial mediastina the two vagus nerves have different relations. The right nerve is at first lateral to the trachea. It then passes medial to the vena azygos and across the dorsal aspect of the root of the right lung, and thus

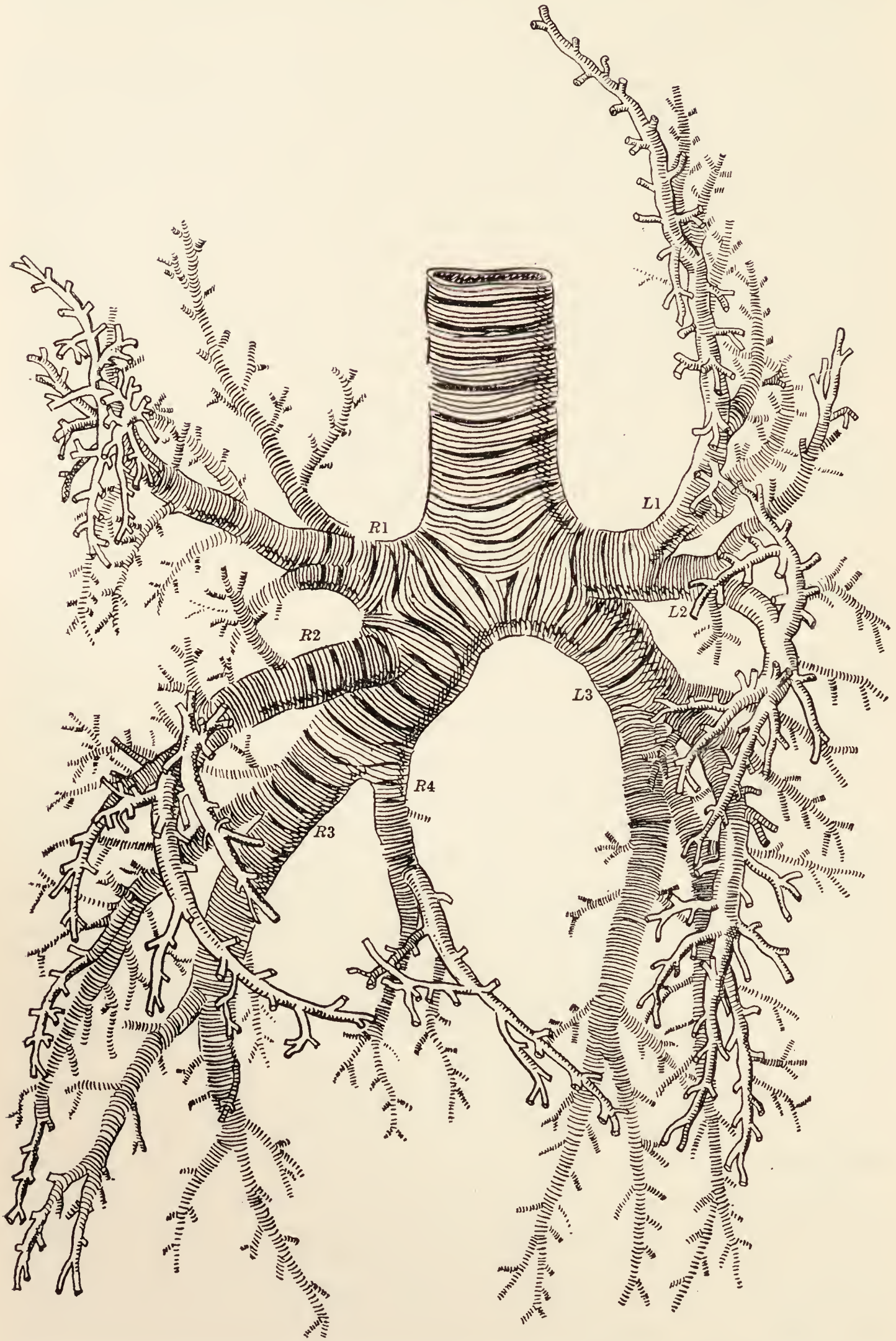

FIG. 27.—Bronchi and their branches, indicating to which lobes of the lung they are distributed. R. 1 (L. 1), right (left) apical lobe; R. 2 (L. 2), right (left) cardiac lobe; R. 3 (L. 3), right (left) diaphragmatic lobe; R. 4, intermediate lobe.

reaches the œsophagus. The left nerve arrives at the œsophagus by crossing the lateral face of the aorta obliquely and the dorsal aspect of the root of the left lung.

On the gullet each vagus nerve divides into a *dorsal* and a *ventral branch* (ramus dorsalis : ramus ventralis). The ventral branches of the right and left nerves unite just beyond the base of the heart, and form the *ventral œsophageal trunk* (truncus œsophageus ventralis). The dorsal branches similarly join to form the *dorsal œsophageal trunk* (truncus œsophageus dorsalis), but do not do so until they arrive close to the diaphragm. The two œsophageal nerve trunks leave the thorax by accompanying the œsophagus through the diaphragm.

The branches derived from each vagus nerve while within the chest are two cardiac nerves, a recurrent nerve for the larynx, bronchial branches for the lungs, and small branches for the trachea and œsophagus. *Bronchial branches* (rami bronchiales) leave the vagus just behind the aortic arch, and enter the lung along with the other constituents of the root.

It will be observed that the division of the right vagus occurs earlier than that of the left, with the consequence that most of the right bronchial rami are derived from the dorsal branch of the vagus. The left bronchial rami arise from the left vagus before its division.

N. recurrens.—The right recurrent nerve turns round either the beginning of the right subclavian or the termination of the brachio-cephalic artery, gains the side or the right ventral border of the trachea, and passes to the thoracic inlet dorsal to the right carotid artery. The left nerve winds round the aortic arch, and lies at first along the ventral border of the trachea. At the entrance to the chest it is placed in a groove formed by the trachea and œsophagus. *Pulmonary* and *cardiac branches* (rami pulmonales : rami cardiaci) arise from the recurrent nerves.

The Œsophagus.—The œsophagus enters the chest along with and to the left of the trachea. This relationship is maintained for some distance, but later the œsophagus, inclining to the right, crosses the left bronchus and so reaches the median plane. After this there is a very slight deviation again to the left. The aortic arch traverses the left face of the œsophagus, and the thoracic aorta runs for a short distance in the same relation, but gradually becomes dorsal. The gullet and the vagus nerves are intimately related the one to the other.

Dissection.—Cut across the œsophagus a short distance before it pierces the diaphragm, and turn the cut ends as far apart as possible. Some idea of the structure of the tube may be obtained from an examination of the cut surface.

A naked-eye examination of a transverse section of the œsophagus shows that, like other tubular parts of the alimentary system, its wall is constructed in layers. On the outside there is a loose areolar covering by which, in the thorax, the mediastinal pleura is attached to the tube. A considerable proportion of the thickness of the wall is formed of muscular tissue (*tunica muscularis*), red in colour in the fresh state and with fibres coursing in various directions. The interior of the œsophagus is lined by a thick, pale mucous membrane (*tunica mucosa*), thrown into longitudinal folds when the tube is not distended. The mucous membrane is attached to the muscular coat by loose submucous tissue (*tela submucosa*).

Dissection.—Now clean the thoracic aorta and the vena azygos, taking particular care not to destroy the narrow, thin-walled thoracic duct that lies between them.

Aorta.—The thoracic part of the aorta, as it continues the aortic arch onwards, is at first in contact with the longus colli muscle and decidedly to the left of the median plane; but gradually inclining to the right as the diaphragm is approached, it finally travels along the median plane of the body.

The œsophagus is at first to the right of the aorta, but later it becomes ventral in position. To the right also are the vena azygos and the thoracic duct. Dorsally in contact for the greater part of its course with the bodies of the thoracic vertebræ, the aorta is ventrally in successive relation to the root of the left lung, the pericardium, and the diaphragm.

The branches of that part of the aorta now under consideration are as follows: (1) Nine or ten *intercostal arteries* arising from its dorsal aspect; (2) two or three small *bronchial arteries* arising either directly from the aorta or from its first intercostal branch, and supplying the bronchial lymph-glands and the œsophagus; (3) two or three small *œsophageal arteries* leaving the ventral aspect of the vessel.

Ductus thoracicus.—The thoracic duct is the largest of the lymphatic vessels, and by means of it lymph from the whole body, with the exception of that from the right side of the thorax, the right thoracic limb, and the right side of the head and neck, gains the venous system. It begins in the abdomen between the lumbar parts of the diaphragm, as a dilatation known as the *cisterna chyli*; and enters the thorax on the right side of the aorta, between this vessel and the vena azygos.

Variable as is its thoracic course it may be said generally that, inclining slightly towards the left, the duct passes for some distance through the chest dorsal to the œsophagus. Afterwards

it crosses the œsophagus on the left, and finally opens into the left innominate vein.

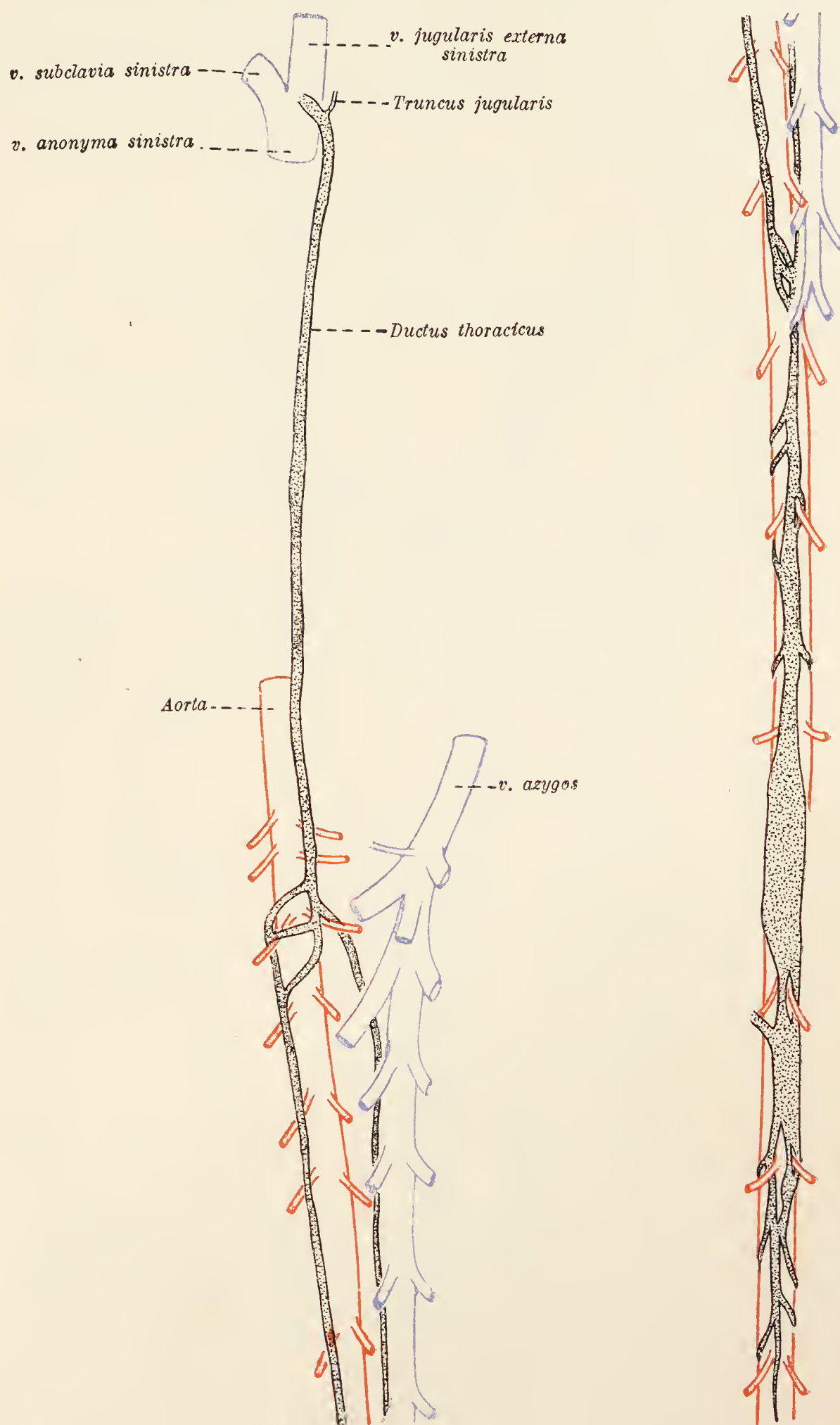

FIG. 28.—Diagram of the thoracic duct.

The duct is nearly always double for a greater or shorter part of its course, frequent intercommunications existing between the two vessels.

Pars thoracalis systemæ sympathici.—A large, elongated ganglion, the *first thoracic ganglion*¹ (ganglion thoracale primum), lies between the longus colli muscle, and the first intercostal muscle and the second rib. Communicating branches connect it with the last two cervical and the first three or four thoracic spinal

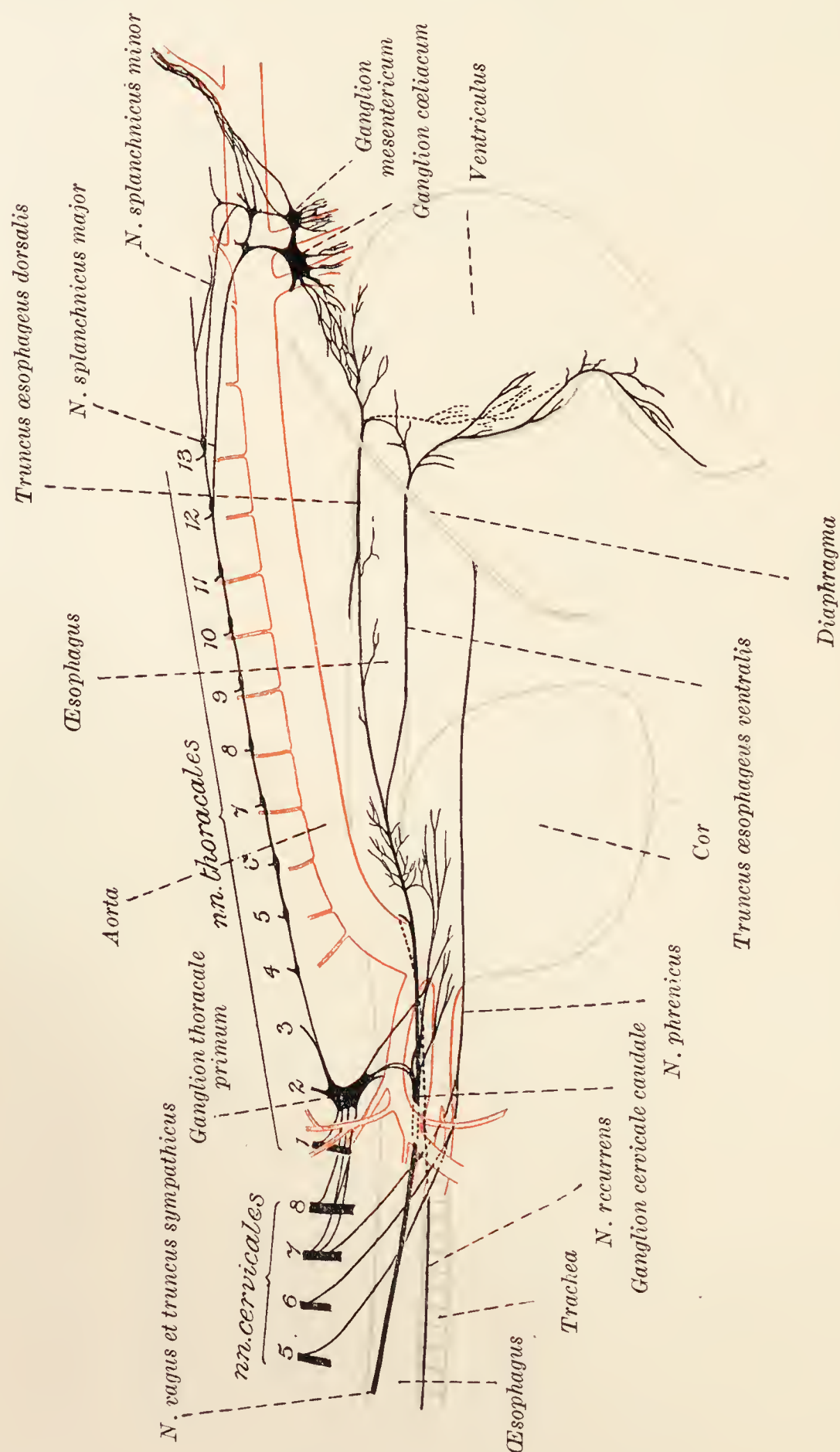

FIG. 29.—Diagram of part of the sympathetic nervous system.

nerves. A filament passing between the seventh cervical nerve and the ganglion arises in common with the nerve that supplies the thoracic part of the longus colli muscle. One or two cardiac rami leave the ganglion.

¹ This is frequently named the *stellate ganglion*.

Ventral to the first thoracic ganglion, a collection of nerve-cells—the *caudal cervical ganglion* (ganglion cervicale caudale)—

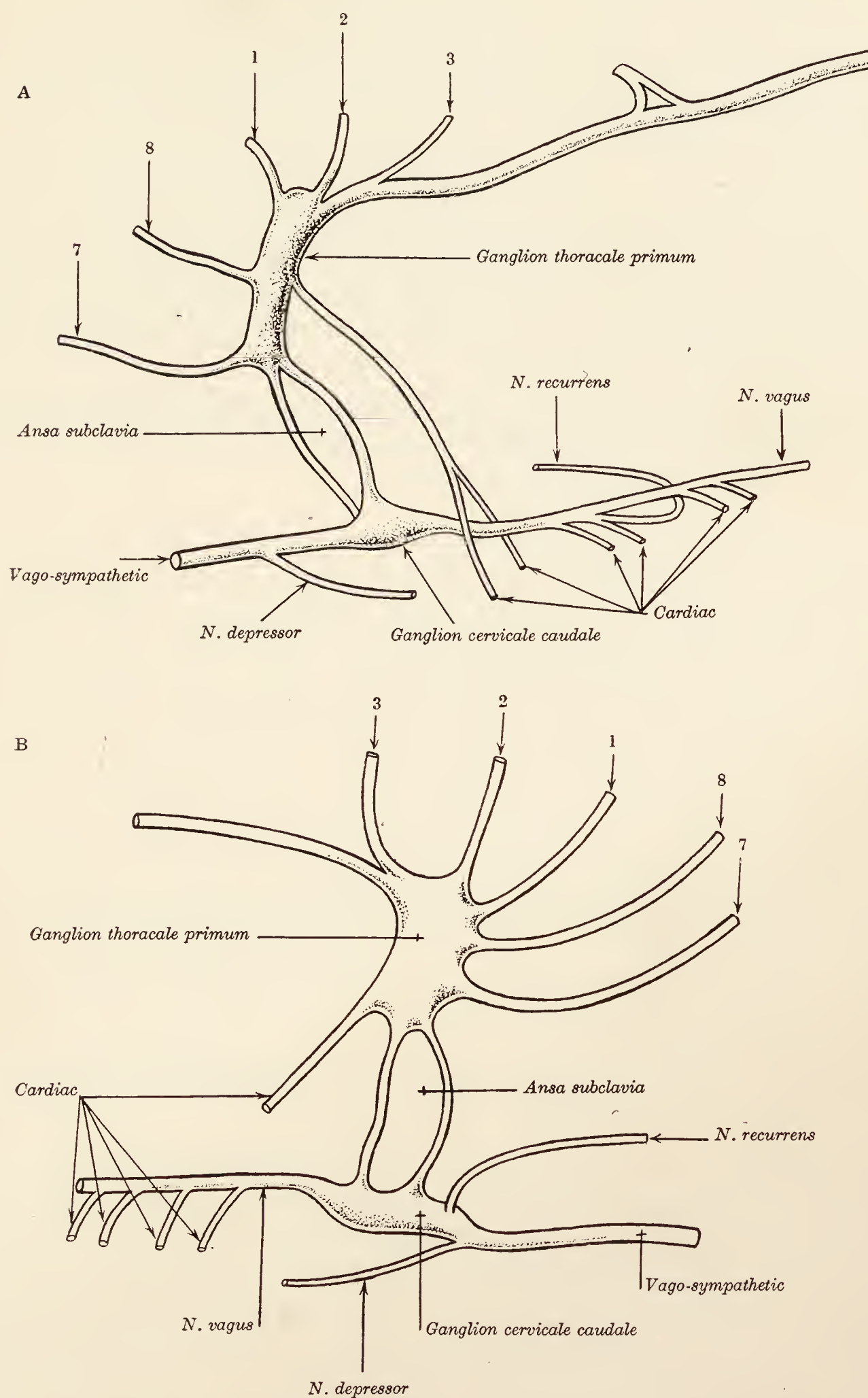

FIG. 30.—Diagram of the connections of the left (A) and right (B) caudal cervical and first thoracic ganglia.

occurs on the common cord formed by the vagus and the sympathetic trunk. A connection between the two ganglia is

established by the *ansa subclavia*, so named from the circumstance that it encircles the subclavian artery.

A nerve cord leaves the first thoracic ganglion and can be followed along the dorsal wall of the chest into the abdomen. At first the cord occupies a deep groove to the side of the longus colli muscle, but later it runs across the heads of the ribs and the intercostal vessels.

Ganglia on the cord, at first small but afterwards larger, begin at the fourth intercostal space, and continue, one at each intercostal space, throughout the rest of the thorax. Each ganglion is connected with the ventral primary branch of the corresponding spinal nerve by means of a communicating branch, the *ramus communicans*.

Dissection.—The wall of the thorax should now be examined from within. Strip the pleura and follow the intercostal vessels. The arrangement of the intercostal muscles may be again examined.

Aa. intercostales.—The intercostal arteries are twelve in number on each side of the body. Of these, the first two or three arise from the supreme intercostal artery: the rest are branches of the thoracic aorta. Each intercostal artery divides into a dorsal and a ventral branch. The *ramus dorsalis* is distributed to the muscles and skin of the back and to the spinal cord. The *ramus ventralis* runs along the caudal border of a rib (in the sulcus costalis), at first between the two intercostal muscles, and then between the internal intercostal muscle and the pleura in association with the corresponding vein and nerve, and ends by anastomosing with the intercostal or the musculo-phrenic branch of the internal thoracic artery. In its course along an interspace, several small branches leave the intercostal artery and cross the inner surface of the rib.

Vv. intercostales.—The intercostal veins are disposed after the manner of the arteries, but all except the first two or three terminate in the vena azygos.

V. azygos.—The vena azygos begins in the abdomen by the union of the first, or first and second lumbar veins. Entering the thorax to the right of the aorta, it passes along the vertebral bodies to the right of the median plane as far as the fifth or sixth thoracic vertebra. Finally, curving towards the heart, the vein opens into the cranial vena cava, or possibly into the right atrium itself. The vena azygos drains much the greater part of the wall of the thorax.

Nn. intercostales.—Running along the intercostal spaces caudal to the vessels, the intercostal nerves are derived from the ventral primary divisions of the thoracic spinal nerves. Each nerve supplies a lateral cutaneous branch, which was encountered about

midway between the vertebral column and the sternum when the thoracic wall was examined from the outside. The termination of each nerve as a ventral cutaneous ramus has also been displayed.

Dissection.—The liver may now be removed, *but before doing this* the arrangement of the peritoneum in association with it should be examined. In removing the liver preserve the vena cava as far as possible. The stomach and duodenum must not be removed until later.

Arrangement of the peritoneum in connection with the liver.—Like other abdominal organs, the liver is covered by visceral peritoneum, which gives its surface a smooth, shining appearance. The visceral peritoneum becomes continuous with the parietal peritoneum of the diaphragm by reflection along the vena cava, which lies in a deep groove (*fossa venæ cavæ*) on the diaphragmatic surface of the liver. Lateral to the vena cava on each side is a

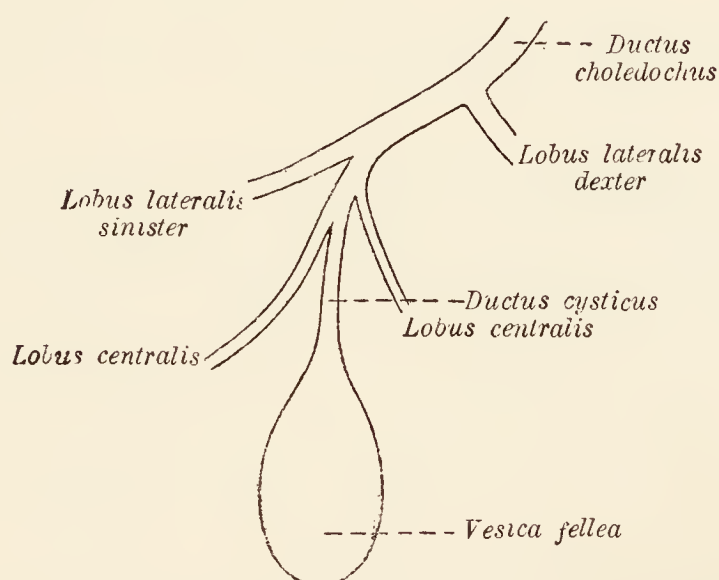

FIG. 31.—Diagram of the gall-bladder and its associated ducts. The names of the lobes of the liver are included to indicate the drainage-area of each hepatic duct.

double fold of peritoneum connecting the right and left lateral lobes to the diaphragm—the *right* and *left triangular ligaments*—and connected with the right ligament is an offshoot binding the caudate process to the right kidney.

On the visceral surface of the liver the peritoneum is reflected from the margins of the porta hepatis on to the lesser curvature of the stomach in the form of a thin membrane, the *lesser omentum*. A very small sagittal fold of peritoneum—the *falciform ligament*—occupies the umbilical notch, and contains the remains of the umbilical vein (*ligamentum teres hepatis*) in its free border. When the liver has been removed from the body, it should be subjected to a re-examination, the description given on p. 38 being re-read.

Gall-bladder, etc.—The *gall-bladder* (*vesica fellea*) is a pear-shaped sac lying in a deep depression on the visceral surface of the liver and usually in contact with the pyloric part of the

stomach. The broad *fundus* of the sac is close to the costal arch a short distance to the right of the median plane, and is generally visible when the abdomen is first opened. From the narrow *neck* of the bladder springs a short *cystic duct* (ductus cysticus), to which are joined *hepatic ducts* (ductus hepatici) from the central and left lateral lobes of the liver. The result of this union is the production of the *common bile-duct* (ductus choledochus) that opens into the duodenum. Usually the hepatic duct from the right lateral lobe joins the common bile-duct independently. The common bile-duct reaches the duodenum by running between the two peritoneal layers of the lesser omentum, where it is intimately related to the hepatic artery and the portal vein. Of the three vessels the duct is to the right, the artery to the left, and the vein intermediate and dorsal to the others. The three structures are immediately dorsal to the pylorus of the stomach.

Dissection.—Follow the œsophageal nerve trunks through the diaphragm into the abdomen.

Truncus œsophageus ventralis.—The formation of the ventral œsophageal trunk has been seen to result from the union of the ventral branches of the two vagus nerves. Following the œsophagus into the abdomen, the nerve divides into many small branches that form a plexus chiefly disposed over the cranial surface and cardia of the stomach. The larger filaments of the plexus follow the lesser curvature of the stomach to the pylorus. Some hepatic filaments reach the liver.

Truncus œsophageus dorsalis.—It has been observed that fusion of the dorsal branches of the vagus nerves produces the dorsal œsophageal nerve trunk. Like the ventral trunk, this enters the abdomen and forms a plexus. The fine filaments of the plexus lie mainly along the lesser curvature and caudal surface of the stomach ; and many of them are connected with the cœliac plexus.

The two great plexuses formed by the œsophageal trunks are connected with each other in the region of the cardia of the stomach.

Ganglia cœliaca.—The cœliac ganglia, right and left, are placed ventral to the aorta, between the origins of the cœliac and cranial mesenteric arteries. The right ganglion is the larger. Radiating from the ganglia are anastomosing filaments constituting the *cœliac plexus* (plexus cœliacus) with which gastric, hepatic, and splenic plexuses are associated.

Ganglion mesentericum craniale.—A ganglion of some size, connected by filaments with the much larger cœliac ganglion, should be found about the root of the cranial mesenteric artery. Numerous filaments from the mesenteric ganglion follow the

branches of the artery and form the *cranial mesenteric plexus* (plexus mesentericus cranialis).

Connected with both the cœliac and mesenteric ganglia is another small ganglion, or possibly more than one, related to the adrenal gland. Filaments from both the adrenal and mesenteric ganglia follow the renal artery to the kidney.

Dissection.—Remove the stomach and duodenum from the abdomen and examine their structure and the interior of their cavities. In the first place they should be moderately distended with water.

Structure of the Stomach.—Like the other parts of the alimentary tract within the abdomen, the wall of the stomach is composed of four layers: (1) An external serous tunic derived from the peritoneum; (2) a muscular tunic; (3) submucous tissue; and (4) a mucous membrane.

The serous covering is complete except along those narrow areas following the curvatures by which vessels and nerves gain access to or egress from the wall of the organ. The muscular tissue is disposed in three strata. When the serous membrane has been removed, longitudinal fibres, most numerous along the curvatures, are exposed. Over the surface of the right half of the sac the fibres are oblique rather than longitudinal.

If the superficial fibres are now removed with care, a stratum of circular fibres will be disclosed. The circular stratum is more or less complete over the whole stomach, but near the pylorus it is thicker than it is towards the right, and at the pylorus a double sphincter is formed. The two sphincters are separated on each side by a thin area in the middle of which is a large vein proceeding from the underlying submucous tissue. Around the vessel the fibres are disposed in loops: and between the two areas and along the greater curvature, longitudinal fibres connect the two sphincters.

The deepest fibres, oblique in direction, are best examined from within. To do this the stomach must be turned inside out, and the mucous membrane examined and removed. The mucous lining is in the form of a soft membrane, in the main similar to that of the intestine. It may be divided into three areas. A small *cardiac portion* at the œsophageal opening is somewhat pale and moderately smooth. The *fundus portion* lines the rest of the body of the stomach and is markedly rugose and dark red in colour. The *pyloric area* (in the pars pylorica) is smoother and paler. The three areas distinguishable by the naked eye correspond to the distribution of microscopic glands of different character.

Now remove the mucous membrane and observe the loose and highly vascular submucous tissue, beneath which is the third stratum of muscle. The deep, oblique muscular fibres are most

plentiful about the cardiac orifice, where they form an elongated horseshoe-like loop.

Interior of the Duodenum.—The duodenum should be opened by an incision along its greater curvature. The wall of

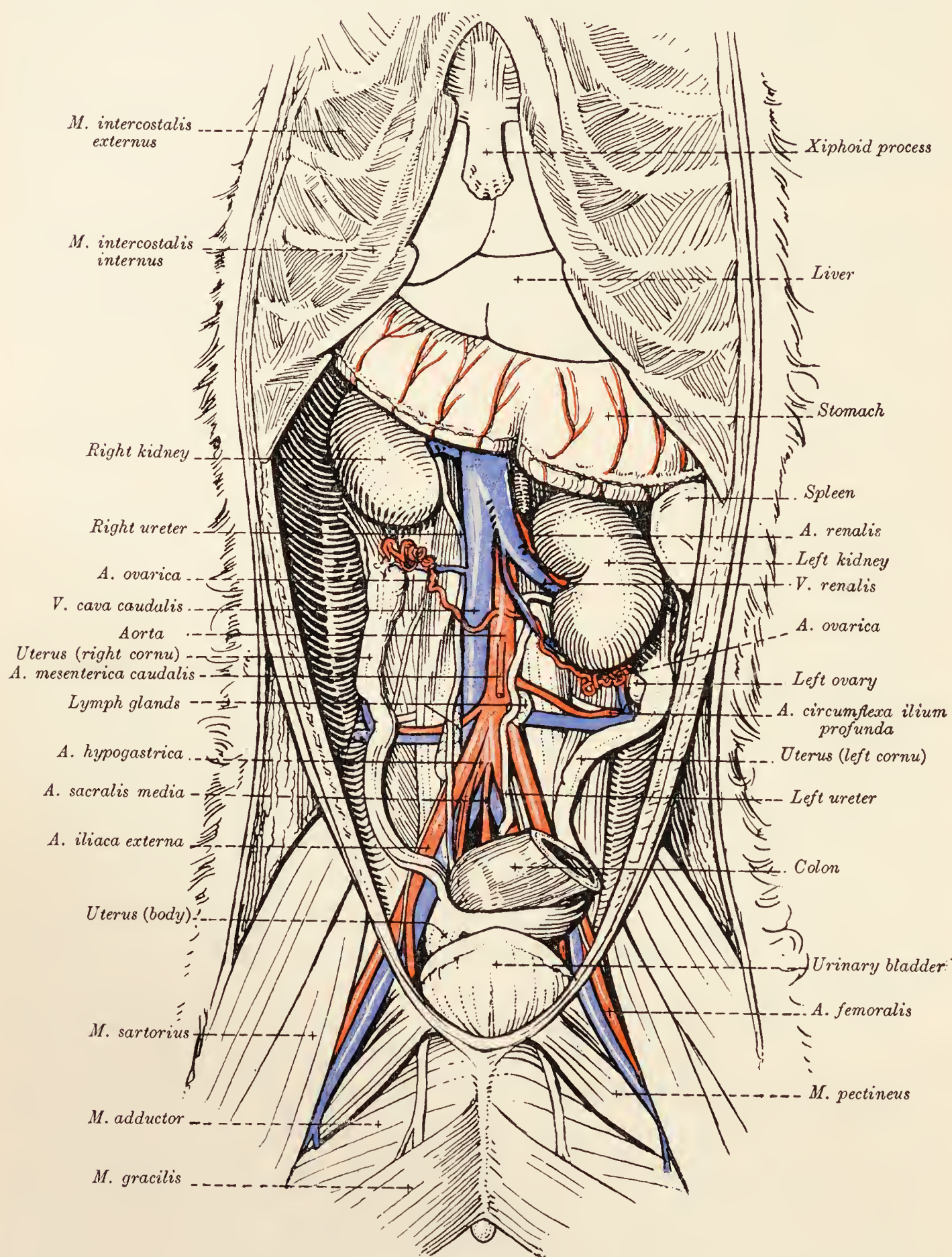

FIG. 32.—Dissection of the female abdomen.

the tube has a structure similar to that of the rest of the small intestine. The mucous membrane has a markedly velvety appearance due to the presence of innumerable delicate filiform *villi*, and is longitudinally folded. Pass a probe along the bile-duct and observe how obliquely it passes through the wall of the

duodenum to open on a broad blunt papilla surmounting one of the longitudinal folds. While within the substance of the duodenal wall, the duct is included between the longitudinal and circular layers of the muscular coat.

The opening of the ductus pancreaticus accessorius will also be found on the summit of a blunt papilla.

Dissection.—If the subject of dissection is a female those reproductive organs that are contained within the abdomen must now be examined.

The female reproductive organs consist of the two ovaries, each with a uterine tube by which the ovum travels to the uterus, the vagina, the vestibule, and the vulva and external genitals. Of these, the vagina, vestibule, and vulva, fall to be considered with the pelvis; but the other organs above named are contained in the abdomen.

The Uterus.—Part of the uterus is often visible as soon as the abdomen is opened and before the intestinal mass is disturbed. The organ consists of a single portion, the *body* (corpus uteri), in the form of a short tube placed between the bladder and the rectum, and two *cornua*. The pelvic end of the body, connected with the vagina, is known as the *neck* (cervix uteri); whereas the cranial end is the *fundus* (fundus uteri). From the fundus spring the two cornua, in the form of two slightly curved, diverging tubes that reach almost to the kidneys.

Suspending the uterus are two broad duplicatures of peritoneum—the *broad ligaments* (ligamenta lata uteri)—reflected from the sublumbar region to the dorsal borders of the cornua and the lateral borders of the body. The broad ligaments are divergent and bound a peritoneal cavity, the *recto-uterine excavation* (excavatio rectouterina), in which the terminal part of the colon is lodged. The ligaments, continued beyond the extremities of the uterine cornua, are associated with the uterine tubes and the ovaries. The terms *mesometrium*, *mesosalpinx*, and *mesovarium* are applied to the parts of the ligament connected with the uterus, tube, and ovary respectively. The lateral surface of each broad ligament bears a secondary peritoneal duplicature, in the free edge of which is a feeble fibrous cord, traceable into the inguinal canal, and known as the *round ligament of the uterus* (ligamentum teres uteri). If the round ligament is followed down the canal, it will be found to end in the region of the vulva by blending with the skin.

The Ovaries (*Ovaria*).—Since each ovary is completely enclosed within an *ovarian bursa* (bursa ovarica), its examination necessitates a certain amount of dissection. The mesovarium appears to continue the mesometrium to the end of the kidney. If the medial and ventral part of the membrane is examined, a

narrow and short slit-like opening, leading into the ovarian bursa, will be found. Bounding the opening there are two folds, the medial of which is traceable to the kidney. The lateral fold is attached to the convex border of the kidney and the last rib.

The ovarian bursa should be opened and the ovary exposed. Each ovary is a flattened, oval body, placed on a level with the third or fourth lumbar vertebra. Owing to the difference in the level of the two kidneys, the left ovary is often close to the kidney of its own side, but a space nearly always intervenes between the right ovary and the corresponding kidney. Connecting the ovary to the end of the uterine cornu is a ligamentous band, the *proper ligament of the ovary* (ligamentum ovarii proprium).

The Uterine Tube (*Tuba uterina*).—The uterine or Fallopian tube is nearly straight. Its wide ovarian end is funnel-shaped (infundibulum tubæ uterinæ) and opens into the peritoneal cavity by the *ostium abdominale tubæ*. The margin of the abdominal ostium is fringed by irregular processes, the *fimbriæ tubæ*. The narrow uterine extremity penetrates the wall at the end of the cornu of the uterus and communicates with the uterine cavity by the *ostium uterinum tubæ*.

The examination of the interior of the uterus had better be postponed until such time as the interior of the vagina can be exposed as well.

If the subject is a male, the distribution of the constituents of the spermatic cord from the abdominal ring of the inguinal canal should now be noted. The ductus deferens, enclosed in a fold of peritoneum, at once turns into the pelvis. The internal spermatic vessels proceed towards the vertebral column within a peritoneal fold that can be followed to the kidney.

The Kidneys (*Renes*).—The kidneys are placed against the dorsal wall of the abdomen and are embedded in loose areolar tissue generally containing a considerable quantity of fat. In clearing away the fat, care must be taken not to destroy the ureter and the adrenal gland.

Each kidney is bean-shaped and presents two surfaces, two borders, and two extremities. The dorsal surface is flattened and applied to the sublumbar muscles; whereas the ventral surface is markedly convex and covered by peritoneum. While the lateral border is continuously convex, the medial border is straighter and notched by the *hilus*, which leads into a cavity, the *renal sinus* (sinus renalis), that contains the renal pelvis. The extremities are rounded.

The two kidneys differ in position and relations. In position, the right organ is more cranial than the left; as may be indicated by saying that the cranial end of the left kidney is on a level with

the hilus of the right organ. The ventral surface of the right kidney is in contact with the liver, the pancreas, and the cæcum; while the corresponding surface of the left kidney is related to the descending colon. The dorsal surface of both organs is applied to the lumbar part of the diaphragm and the psoas

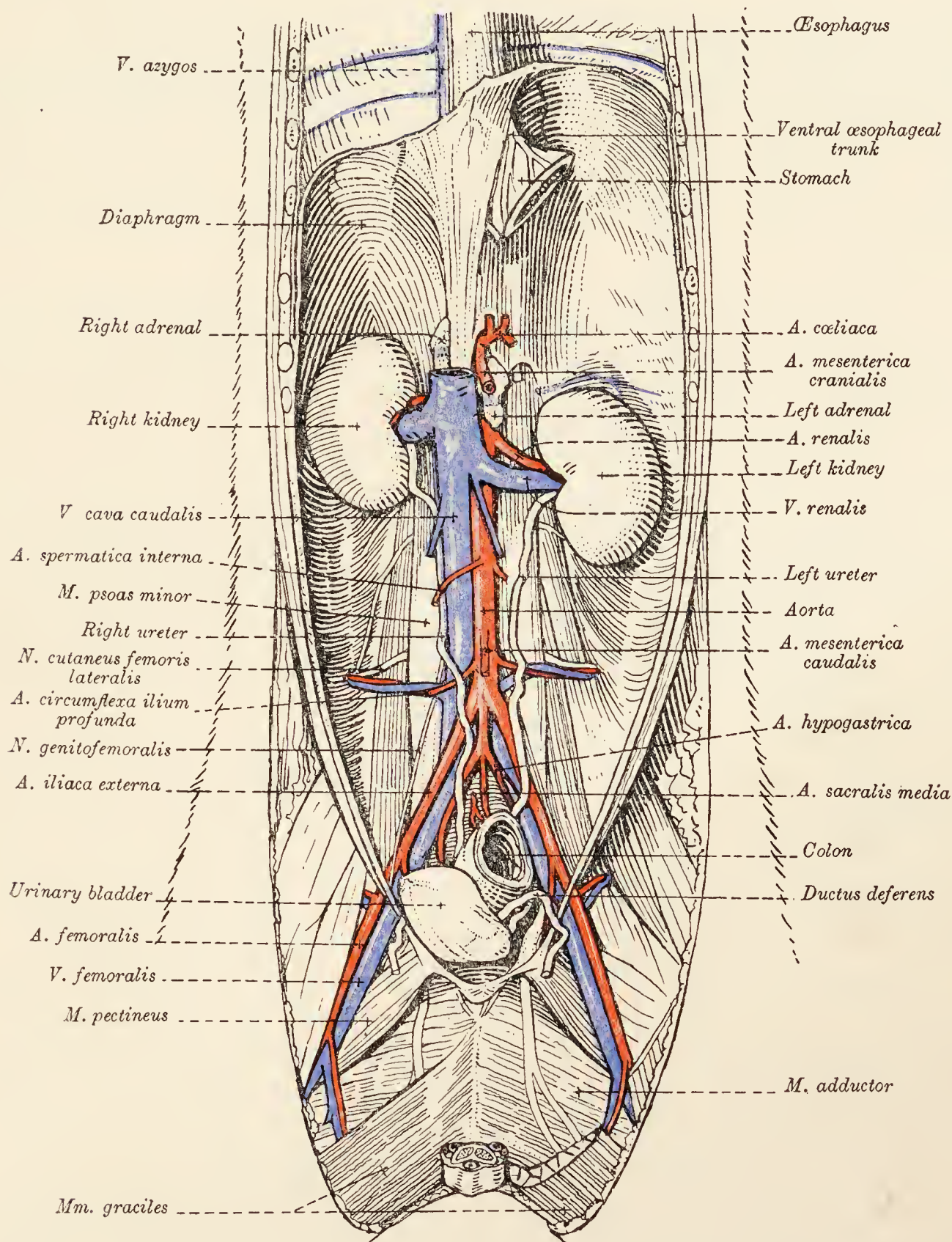

FIG. 33.—Dissection of the male abdomen.

muscles. The adrenal gland, the ureter, and the renal vessels are related to the medial border of both kidneys. The right kidney is within a short distance of or may even touch the vena cava; and the left is not far from the aorta.

The duodenum runs along the lateral border of the right kidney, and the spleen comes into contact with part of the

corresponding border of the left organ. Cranially the right kidney fits into a deep fossa formed by the right lateral lobe and the caudate process of the liver ; the left kidney is embraced by the dorsal end of the spleen.

In the male the caudal end of each kidney is related to the small intestine. In the female this end is connected with the ovary by the mesovarium.

The *renal hilus* (hilus renalis) affords entrance and exit for blood-vessels, nerves, lymphatics, and the ureter. Of the three main structures connected therewith, the renal artery is the most dorsal, the renal vein the most ventral, and the ureter between the two. The lymphatics and nerves are mainly dorsal to the vein.

Interior of the kidney.—The surface of the kidney is covered by a strong fibrous capsule, which can be readily stripped off except where it is continuous with the sheaths of the several structures entering the organ at the hilus.

A horizontal section should be made of one kidney, and a transverse section of the other. When this has been done, the two portions of kidney substance, cortical and medullary, are revealed. The cortical substance presents a granular appearance ; whereas the medullary substance is striated. In the boundary zone between the two, the cut ends of numerous large vessels should be noted.

The innermost part of the medullary substance is paler than the rest, and forms a curved ridge, the *common renal papilla* (papilla renalis communis) that runs longitudinally to the long axis of the kidney and projects into a cavity known as the *renal pelvis* (pelvis renalis). From each side of the common papilla proceed buttress-like, transverse and curved secondary ridges.

The renal pelvis is elongated and crescentic in conformity with the shape of the kidney as a whole. Each horn of the crescent is abruptly recurved to form a terminal recess (recessus terminalis), and in the middle of the crescent there is a funnel-shaped recessus medius leading into the ureter.

Ureter.—Immediately upon its exit from the hilus of the kidney, the ureter curves towards the pelvis and runs between the psoas muscles and the peritoneum. After crossing the ductus deferens in the male close to the pelvic inlet, or being associated with the broad ligament of the uterus in the female, the ureter ends by obliquely piercing the wall of the neck of the urinary bladder.

Adrenal Glands (*Glandulæ suprarenales*).—The adrenal or suprarenal glands are two irregularly triangular objects found in the neighbourhood of the hilus of the kidneys. The ventral surface of each is crossed by a deep groove in which the phrenico-abdominal vein is lodged. On section, the organs reveal a pale

cortical substance, and a darker, more vascular, and somewhat softer medullary substance.

Dissection.—With great care remove the fat that lies dorsal to the kidneys and about the aorta as it passes through the diaphragm. The greater and lesser splanchnic nerves are to be sought as they bend round the dorsal border of the diaphragm.

N. splanchnicus major.—The greater splanchnic nerve arises from the twelfth thoracic sympathetic ganglion, enters the abdomen

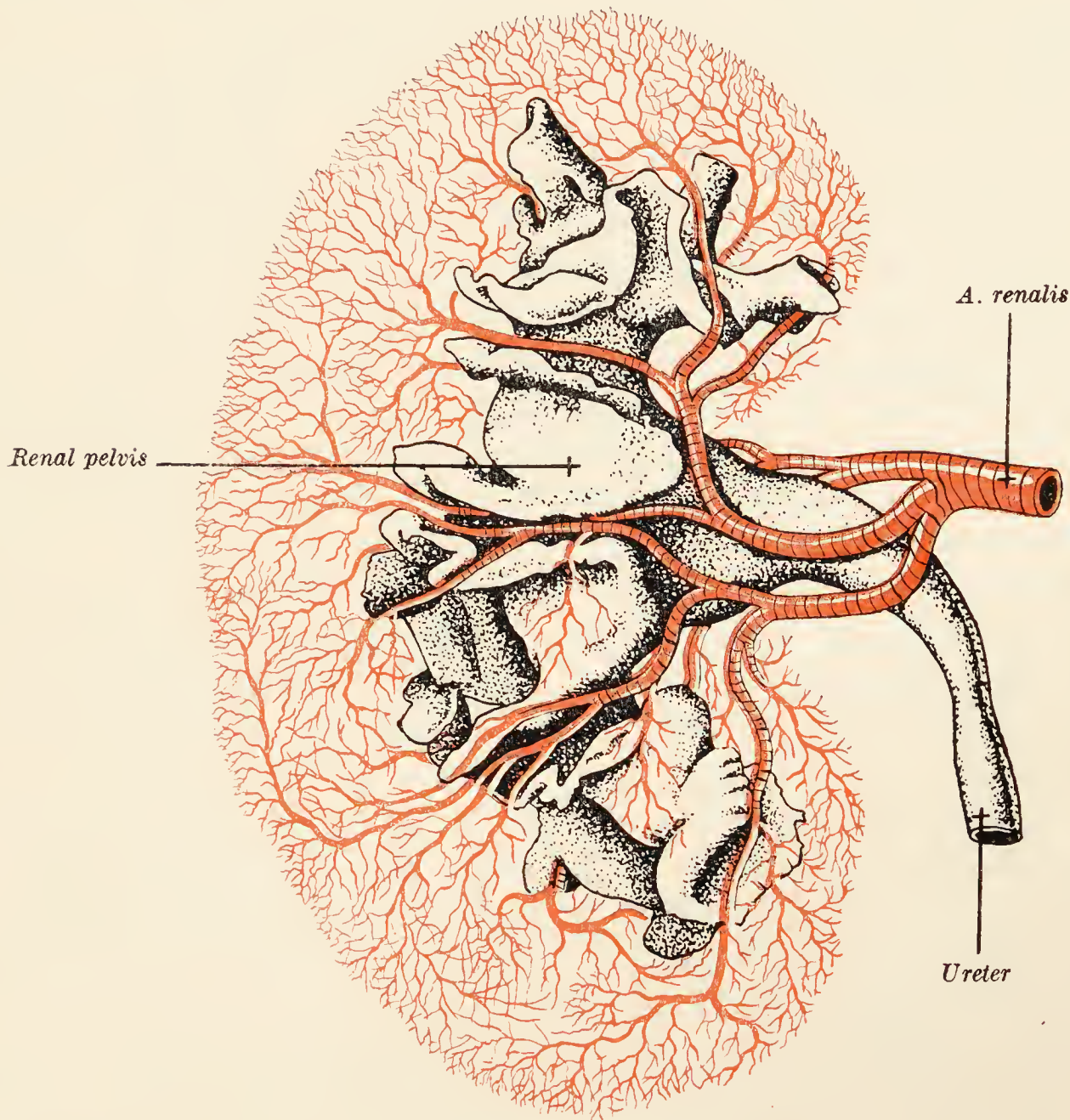

FIG. 34.—Renal artery and renal pelvis.

between the lumbar part of the diaphragm and the psoas minor muscle, and joins a small ganglion dorsal to the celiac ganglion.

N. splanchnicus minor.—The lesser splanchnic nerve may be double, or even treble. It leaves the last thoracic and first lumbar ganglia, and ends in a plexus about the adrenal gland.

The Diaphragm (*Diaphragma*).—The diaphragm forms a dome-shaped, muscular and tendinous partition between the cavities of the thorax and abdomen. Viewed from the abdominal side, it is concave in all directions, and a little more so on the

right than on the left. The partition, as a whole, has a marked slope in a ventral and cranial direction.

The diaphragm is described as consisting of a tendinous centre around which are grouped lumbar, costal, and sternal muscular portions.

Centrum tendineum.—The tendinous centre of the diaphragm of the dog is relatively small in extent and ventral in position. In outline it is somewhat heart-shaped with the base dorsal; and has a curved continuation from each side of the base running in a dorsal direction towards a tendinous area separating the lumbar and costal muscular parts of the diaphragm.

Pars lumbalis.—The lumbar part of the diaphragm consists of muscular fibres arising from two tendons. The right tendon, the thicker and stronger, is attached to the bodies of the third and fourth lumbar vertebræ. The thinner left tendon usually arises from the body of the third lumbar vertebra only, though it may have attachment to the fourth vertebra also.

Each tendon divides into a medial and a lateral portion. The medial divisions of the two tendons unite ventral to the aorta and thus form an arch over which this vessel passes. The two lateral divisions—slenderer than the medial—are attached to the transverse processes of the first lumbar vertebra. In this way three tendinous arches are produced, and from them right and left muscular fibres spring. These, when followed into the main part of the diaphragm, are found to decussate both dorsal and ventral to the opening by which the œsophagus gains the abdomen.

Pars costalis.—The costal part of the diaphragm arises from the ribs, from the eighth to the thirteenth, close to the point of union of their bony and cartilaginous segments. It is, therefore, evident that the diaphragm is not attached to the costal margin itself, but slightly within it.

Pars sternalis.—The sternal origin of the diaphragm is from the xiphoid process and the adjacent part of the sternum.

Openings in the diaphragm.—There are a number of openings in the diaphragm, but most of them are of small size and of little importance. Three, however, are of moment: (1) The *aortic hiatus* (hiatus aorticus) between the vertebral column and the middle of the three arches formed by the tendons of the *pars lumbalis*. Through this pass the aorta, the vena azygos, and the thoracic duct. (2) The *caval foramen* (foramen venæ cavæ) in the right part of the tendinous centre, for the passage of the caudal vena cava. (3) The *œsophageal hiatus* (hiatus œsophageus) between the right and left muscular fibres of the *pars lumbalis*. This transmits the œsophagus and the œsophageal trunks of the vagus nerves.

Aorta abdominalis.—The abdominal aorta continues the thoracic aorta from the aortic hiatus of the diaphragm to the seventh lumbar vertebra, where it ends by dividing into four large vessels, the two hypogastric and the two external iliac arteries.

The abdominal aorta is not precisely in the median plane, but inclines a little towards the left except at its termination. Lying to the right is the vena cava; and between the aorta on the one side, and the right lumbar origin of the diaphragm and the sublumbar muscles on the other, is the delicate-walled cisterna chyli in which the thoracic duct has its origin. The cisterna and the duct must be carefully preserved during the removal of the fibrous tissue and fat from around the aorta at its entrance into the abdomen.

To the left of the aorta are the left adrenal gland, the left kidney, and the left ureter; but the kidney and ureter are not usually in actual contact with the artery.

Ventrally the aorta is covered by a plexus of sympathetic nerves; while dorsally it is in contact with the tendinous origin of the diaphragm and psoas muscles.

The branches of the abdominal aorta may be divided into two groups, according as they are paired or single, as follows:—

| <i>Paired.</i> | <i>Single.</i> |
|--|----------------------------|
| Phrenic arteries. | Cœliac artery. |
| Phrenico-abdominal arteries. | Cranial mesenteric artery. |
| Renal arteries. | Caudal mesenteric artery. |
| Internal spermatic (testicular, in male ; ovarian, in female) arteries. | Middle sacral artery. |
| Lumbar arteries. | |
| Deep circumflex iliac arteries. | |
| Hypogastric arteries. | |
| External iliac arteries. | |

A. phrenica.—The phrenic artery usually arises with the phrenico-abdominal, and runs ventralwards, a little to the side of the hiatus œsophageus, to the tendinous centre of the diaphragm.

A. phrenicoabdominalis. — The phrenico-abdominal artery leaves the aorta beyond the origin of the cranial mesenteric artery, and runs across the psoas muscles, at the lateral margin of which it meets the cranial ilio-hypogastric nerve. The artery pierces the transverse abdominal muscle, and is mainly expended between this and the internal oblique muscle. Branches are contributed to the fat about the kidney, the adrenal gland, and the sublumbar muscles.

It will be observed that the phrenico-abdominal artery crosses the dorsal face of the adrenal gland, while the corresponding vein occupies a groove on the ventral surface of the gland.

A. renalis.—The renal artery is relatively large and soon disappears into the hilus of the kidney. The right and left arteries do not always leave the aorta at the same level. The right artery mostly arises before the left, and crosses the dorsal face of the caudal vena cava.

A. spermatica interna. — The internal spermatic artery (a. testicularis) is small and takes origin from the aorta at a variable point cranial to the caudal mesenteric artery. After an oblique course within a fold of peritoneum that also contains the corresponding vein, the artery enters the inguinal canal and there forms one of the constituents of the spermatic cord.

The corresponding vessel of the female (a. ovarica) supplies the ovary, the uterine tube, and the extremity of the uterine cornu.

Aa. lumbales.—The lumbar arteries arise in pairs from the dorsal side of the aorta. In all there are seven pairs, but the last springs from the hypogastric artery and not from the aorta direct. Each artery disappears almost at once under the psoas muscles, and therefore cannot be followed at present.

A. circumflexa ilium profunda.—The deep circumflex iliac artery leaves the aorta at a right angle. Having crossed the psoas muscles and come into company with the lateral cutaneous femoral nerve, the artery becomes subcutaneous in the region of the angle (coxal tuber) of the ilium. Its terminal branches are distributed superficially over the cranial aspect of the thigh and the adjacent part of the abdominal wall.

In cleaning the origin of the circumflex iliac artery, a group of lymph-glands will be observed lying along the side of the aorta.

Vena cava caudalis.—This large vein begins at the seventh lumbar vertebra slightly to the right of the median plane, where it is formed by the union of the two common iliac veins that drain the limbs and the pelvis. The vessel runs along the right side of the aorta for some distance; but the right lumbar part of the diaphragm ultimately separates the vein from the artery. The last part of the abdominal course of the vena cava is between the diaphragm and the liver. Thus the vein reaches the foramen venæ cavæ of the diaphragm, and, by it, enters the thorax.

The tributaries of the caudal vena cava are as follows: (1) *Common iliac veins* (vv. iliacæ communes); (2) six or seven *lumbar veins* (vv. lumbales); (3) *deep circumflex iliac veins* (vv. circumflexæ ilium profundæ); (4) *spermatic veins* (vv. spermaticæ)—the left often joins the renal vein of that side instead of opening into the vena cava directly; (5) *renal veins* (vv. renales); (6) *phrenico-abdominal veins* (vv. phrenicoabdominales); (7) *hepatic veins* (vv. hepaticæ); and (8) *phrenic veins* (vv. phrenicæ).

With the exception of the two last named, all these veins are satellites of the corresponding arteries. The *hepatic veins* are numerous ; two to four are large, and the rest are small. They join the vena cava as it runs along the diaphragmatic surface of the liver.

Vv. phrenicæ.—The dorsal part of the diaphragm is drained by phrenic tributaries of the phrenico-abdominal veins ; but a right and a left vein, in addition, open into the vena cava as it pierces the diaphragm.

Vena azygos.—Almost the whole of the vena azygos has been examined during the dissection of the thorax. It remains for the commencement of the vessel and its connection with the first and second lumbar veins to be looked for dorsal to the aorta close to the hiatus aorticus.

Ductus thoracicus.—The commencement of the thoracic duct in the *cisterna chyli* must also be examined at this stage of the dissection. The cistern is a mere dilatation of the duct and lies to the right of the aorta on a level with the origin of the renal arteries. It occupies a cleft bounded by the aorta to the left, and by the lumbar origin of the diaphragm and the lesser psoas muscle to the right. The caudal vena cava is ventral to the cistern. From the cistern the thoracic duct passes into the thorax to the right of the aorta.

M. psoas minor.—The lesser psoas—the most medial of a group of three muscles in the sublumbar region—arises from the bodies of the last two or three thoracic and the first three or four lumbar vertebræ. Its insertion is into the psoas tubercle of the hip bone.

M. iliopsoas.—The ilio-psoas muscle consists of two parts : namely, *m. psoas major* and *m. iliacus*. Of these the psoas major alone can be examined at present. Its origin is from the bodies of the last three or four lumbar vertebræ. Its insertion into the lesser trochanter of the femur will be dissected in connection with the thigh.

M. quadratus lumborum.—This muscle has an origin in common with the psoas minor from the last two or three thoracic vertebræ. It also arises by separate bundles from the last rib and the lumbar transverse processes. Its insertion is into the lumbar transverse processes, and into the ilium in the neighbourhood of the sacro-iliac articulation.

Dissection.—Some of the lumbar spinal nerves (seven in number) should now be examined. Certain derivatives of these are visible without further dissection. Between the psoas minor and quadratus lumborum muscles appear the ilio-hypogastric and ilio-inguinal nerves ; and between the psoas minor and ilio-psoas muscles the lateral cutaneous femoral nerve makes its exit from the sublumbar muscular mass. A small nerve, the genito-femoral,

runs obliquely across the surface of the psoas minor; and along the medial border of the same muscle the lumbar part of the ganglionated cord of the sympathetic nerve should be found.

After the foregoing nerves have been recognised, they should be followed to their several origins. This must be done by removing the psoas minor and psoas major muscles piecemeal.

N. iliohypogastricus cranialis : n. iliohypogastricus caudalis.—The cranial and caudal ilio-hypogastric nerves, the ventral branches of the first and second lumbar spinal nerves respectively, pierce the quadratus lumborum muscle and cross the aponeurotic origin of the transverse abdominal muscle to dip into the fleshy part. Here each divides into two branches as was discovered during the dissection of the wall of the abdomen.

N. ilioinguinalis.—The ilio-inguinal nerve is derived from the second lumbar nerve. After having pierced the quadratus lumborum muscle, it has a course similar to that of the preceding.

N. genitofemoralis.—The origin of the genito-femoral nerve is irregular. Usually it arises by two roots from the third and fourth lumbar nerves, and, running almost directly towards the pelvis, along the medial face of the psoas minor, comes into contact with the external iliac artery. Following the external pudendal vessels, its termination, as the *external spermatic nerve*, is in the skin of the inguinal region, penis, and scrotum in the male, and equivalent structures in the female.

N. cutaneus femoris lateralis.—The lateral cutaneous femoral nerve usually arises by roots from the third and fourth lumbar nerves. It either pierces the psoas minor, or appears between the two psoas muscles. After crossing the psoas major and quadratus lumborum, the nerve perforates the transverse muscle of the abdomen in company with the deep circumflex iliac vessels.

N. femoralis.—The femoral nerve is larger than the foregoing and is formed mainly by roots from the fifth and sixth lumbar nerves. The fourth nerve, however, assists. The femoral nerve passes through the psoas major, to which it supplies branches, and ends, as will be seen later, in the muscles in front of the thigh.

Dissection.—Follow the external iliac artery into the thigh. Examine the fat-laden fascia of the inner side of the thigh and note its continuity with the fascia of the abdomen.

A. iliaca externa.—The external iliac artery leaves the aorta on a level with the sixth lumbar vertebra. It runs obliquely across the tendon of the psoas minor and the ilio-psoas muscle, and ends on a level with the pecten of the pubis by becoming the femoral artery.

A short distance from its termination, the external iliac gives off the *pudendo-epigastric trunk* (truncus pudendoepigastricus), the common origin of three arteries, viz. the caudal epigastric,

external pudendal, and deep femoral. The first two belong to the abdominal wall. The deep femoral artery disappears almost at once under the pectineus muscle.

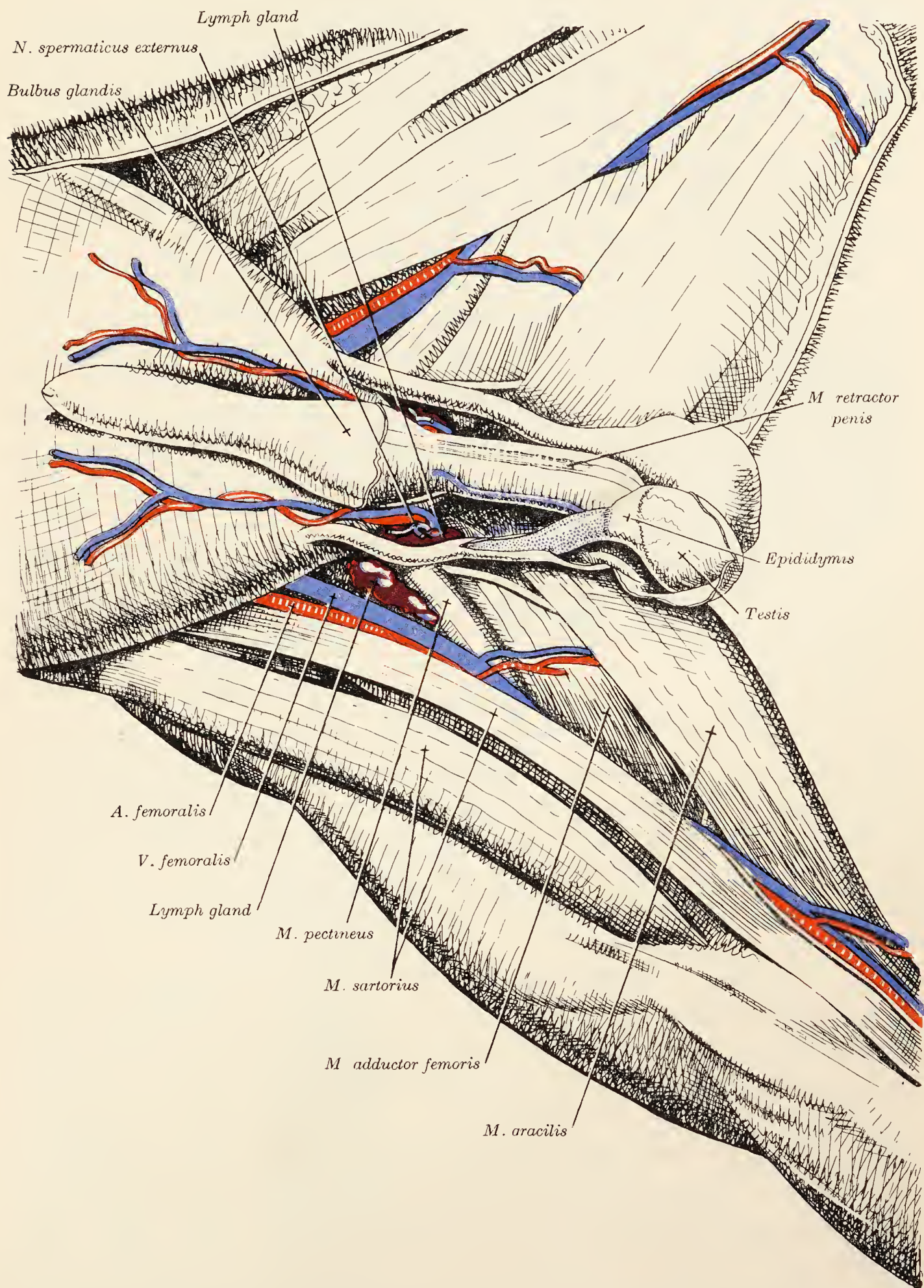

FIG. 35.—Dissection of the inguinal region and the medial aspect of the thigh.

V. iliaca externa.—The external iliac vein receives tributaries corresponding to the branches of the artery. It assists the hypogastric vein in the formation of the common iliac vein.

A. saphena : v. saphena magna : n. saphenus.—About the point at which the borders of the gracilis and sartorius muscles meet, three structures make their appearance. These are the saphenous artery, vein, and nerve ; and of them the nerve is most anterior and the vein most posterior. Running immediately underneath the fascia, they are continued from the thigh into the leg. A branch from each of the three structures passes across the medial aspect of the joint between the femur and the tibia to supply the skin in this region.

It will be noted that the saphena vein in the tibial region is represented by dorsal and plantar rami.

M. gracilis.—The anterior part of the gracilis muscle is very thin, but its posterior border is of considerable thickness. The origin of the muscle is mainly from the tendon of the adductor of the thigh and from the gracilis muscle of the opposite side. In addition a part arises from the symphysis and border of the ischium. Its insertion is to the anterior tibial crest by means of a broad, thin tendon blended with the tendons of the sartorius and semitendinosus muscles.

The main nerve of the gracilis (a branch of the obturator nerve) appears between the pectineus and adductor muscles, crosses the surface of the latter, and then enters the deep face of the gracilis.

M. sartorius.—The sartorius muscle lies anterior to the gracilis, and is clearly divided into two parts : (1) The anterior portion arises from the lateral angle of the ilium, and is inserted into the patella by a flattened tendon partly blended with the common insertion of the muscles of the front of the thigh ; (2) the posterior portion has origin from the ventral border of the ilium. Its tendon partly joins that of the gracilis, but is also partly attached to the medial surface of the tibia.

A. femoralis : v. femoralis.—The first part of the femoral artery lies in a triangular space, the *femoral triangle* (trigonum femorale), bounded by the sartorius and pectineus muscles and the inguinal ligament of Poupart. The branches that arise from this part of the artery are : (1) The *lateral circumflex artery* ; (2) the *anterior femoral artery* ; and (3) small *muscular branches*. The first and second branches may leave the femoral artery either separately or in common. In any case only their origin can be seen at present ; for, leaving the femoral artery just as it crosses the border of the ilio-psoas muscle, they immediately disappear under the posterior part of the sartorius.

Of the small muscular branches the largest arises close to the apex of the femoral triangle and is mainly concerned in the supply of the gracilis.

Dissection.—Reflect the gracilis and sartorius muscles by cutting across them about the middle of their length. In turning upwards the proximal

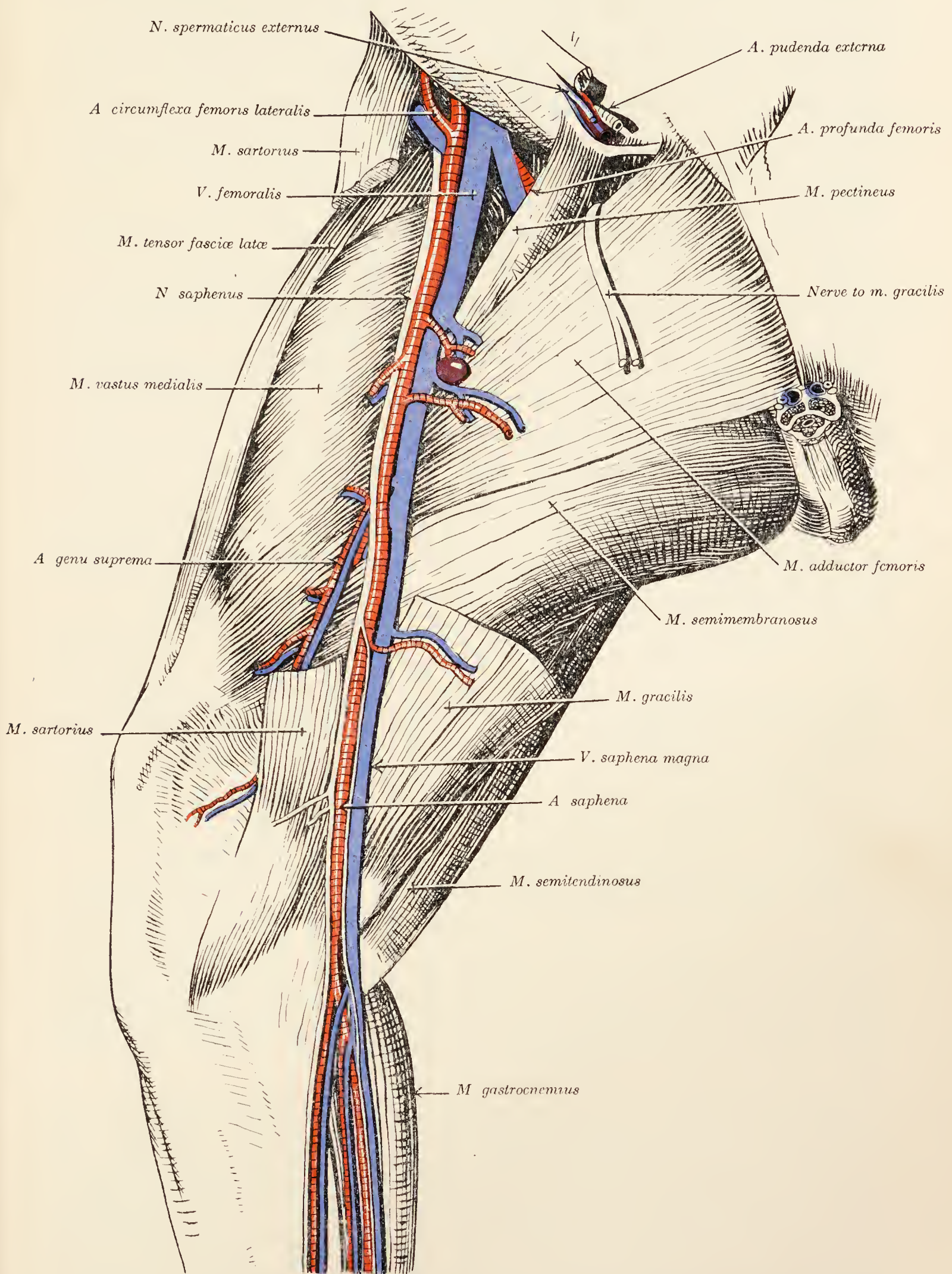

FIG. 36.—Dissection of the medial aspect of the thigh after removal of the gracilis and sartorius muscles.

part of the sartorius be careful to preserve the nerve to the muscle (ramus anterior of the femoral nerve) and the lateral circumflex artery.

The second part of the femoral artery begins at the apex of the femoral triangle and extends down the medial side of the thigh, under cover of the posterior portion of the sartorius, to disappear in the interval between the adductor and semimembranosus muscles. The artery lies in a passage or canal that is triangular in section. The medial wall of the canal is formed by the sartorius muscle; the cranio-lateral boundary is the medial vastus muscle, and the caudo-lateral wall is formed by the pectineus and adductor muscles.

Small *muscular branches* arise from this part of the femoral artery, as do also the *saphenous* and *articular arteries*.

The articular branch (*a. genu suprema*) of the femoral artery leaves the parent vessel as this disappears under the semimembranosus. It travels in a groove formed by the semimembranosus and medial vastus muscles, accompanied by a vein and a small branch of the saphenous nerve.

The last branch of the femoral artery—the *posterior femoral*—will be examined a little later.

The femoral vein lies along the medial and posterior side of the femoral artery, and receives tributaries that are satellites of the branches of the artery.

N. saphenus.—A branch of the femoral nerve, the saphenous nerve, runs posterior to the femoral artery in the first part of its course, crossing the artery medially on a level with the border of the semimembranosus muscle, about which point it contributes a twig to accompany the articular branch of the artery.

Certain muscles are now exposed. These, enumerating them in order and beginning with the most anterior, are: Medial vastus, pectineus, adductor, semimembranosus, and semitendinosus.

M. vastus medialis.—The medial vastus is one of a group¹ of three powerful muscles clothing the anterior surface of the femur. Its origin, which cannot be properly examined until the adductor muscle has been reflected, is from the femur close to its head and from the proximal third of the medial lip of the linea aspera. The insertion is into the patella in common with the other muscles of the same group.

M. pectineus.—The pectineus muscle is rather narrow and rounded, and lies immediately behind the medial vastus. Its origin is blended with the attachment of the abdominal muscles, and extends from the ilio-pectineal eminence to the symphysis of the pubis. The insertion of the muscle is by means of a thin tendon to the distal part of the medial lip of the linea aspera

¹ The group—known by the collective name of *m. quadriceps femoris*—should, according to its name, contain four members. Three of these, the rectus femoris, lateral vastus and medial vastus, are large and distinct; but the fourth, *m. vastus intermedius*, is seldom clearly demonstrable.

and, along with the semimembranosus, to the medial epicondyle of the femur.

M. adductor femoris.—The adductor of the femur is a powerful muscle placed posterior to the pectineus, and frequently divisible into two parts, of which the more cranial is much the smaller. Its more distal part is covered by the semimembranosus. The origin of the muscle is from the ventral surface of the pubis and ischium. It has a fleshy attachment to the whole of the linea aspera and a little of the popliteal plane of the femur; and a tendinous attachment, partly fused with the tendon of the pectineus, to the medial lip of the linea aspera.

M. semimembranosus.—The semimembranosus muscle is long and thick, and partly hidden by the adductor. Two parallel parts can be readily separated towards the insertion of the muscle.

Their common origin is from the medial part of the sciatic tuber. The anterior portion is inserted into the medial epicondyle of the femur and the sesamoid bone in that neighbourhood. The posterior part is inserted into the articular margin of the tibia.

M. semitendinosus.—This is a long and fleshy muscle lying behind and lateral to the semimembranosus, with an origin from the lateral part of the sciatic tuber, and an insertion, by a strong tendon, to the medial surface of the tibia and the anterior tibial crest in line with the insertion of the gracilis.

Dissection.—Cut across the semimembranosus muscle about its middle and reflect towards its origin and insertion. In turning upwards the proximal part look for the nerve to the muscle, as well as for that for the semitendinosus.

The distal part of the femoral artery will be exposed as it lies in a triangular channel formed by the vastus medialis, adductor, and semimembranosus muscles.

In the depths of the groove formed by the semitendinosus, adductor, and biceps muscles the sciatic nerve will be found. This divides unequally into the tibial and common peroneal nerves.

Now reflect the adductor and pectineus muscles by cutting them across not far from their origins. Thus will be revealed the branches of the obturator nerve supplying the adductor and pectineus, the deep femoral artery, the insertion of the ilio-psoas muscle, and the external obturator and quadratus femoris muscles.

A. profunda femoris.—As has previously been noted, the deep femoral artery arises from the pudendo-epigastric trunk, of which it is the largest branch. Immediately after its origin the artery pierces the tendinous aponeuroses of the abdominal wall and arrives between the ilio-psoas and pectineus muscles. From this point the vessel runs between the adductor and external obturator muscles. A branch passes through the obturator foramen, and others supply the various adjacent muscles.

N. obturatorius.—The obturator nerve comes out of the pelvis by the obturator foramen, and appears in the thigh by crossing the

anterior border of the external obturator muscle. It immediately divides into branches for gracilis, adductor, and pectineus muscles.

M. iliopsoas.—The insertion of the ilio-psoas muscle into the lesser trochanter of the femur is now exposed, and the origin of its iliac portion (m. iliacus) from the medial surface of the ilium and the tendon of psoas minor can be examined.

A. circumflexa femoris lateralis : a. femoris anterior.—The lateral circumflex and anterior femoral arteries may arise either together or separately from the femoral artery about the point at which this vessel crosses the ventral border of the ilio-psoas muscle. The lateral circumflex artery runs in a cranial and lateral direction between the sartorius medially and the rectus femoris and tensor fasciæ latae muscles laterally. It supplies these and the gluteal muscles. The anterior femoral artery is much larger than the preceding, and disappears almost at once between the rectus femoris and the medial vastus muscles.

N. femoralis.—After piercing the ilio-psoas and the tendons of the abdominal muscles, the femoral nerve enters the thigh between the femoral artery and the ilio-psoas muscle. At once the saphenous nerve and the nerve to the sartorius (ramus anterior) leave the main trunk. The former has been followed down the thigh in company with the saphenous artery. The nerve to the sartorius follows the lateral circumflex artery.

The femoral nerve accompanies the anterior femoral artery into the gap between the origins of the medial vastus and rectus femoris muscles, to which and to the lateral vastus it is distributed.

A. femoris posterior.—The posterior femoral artery, the last collateral branch of the femoral artery, takes origin on a level with the medial head of the gastrocnemius muscle. Branches from it supply the semitendinosus, biceps, gastrocnemius, and the neighbouring flexor muscles of the digits.

M. obturator externus.—The external obturator muscle covers the ventral aspect of the obturator foramen. Its origin is from the ventral surface of the pubis and ischium about the margin of the foramen. The fibres of the muscle converge laterally to be inserted into the trochanteric fossa.

M. quadratus femoris.—The quadrate femoral muscle is short and thick. Arising from the ventral surface of the sciatic tuber, it is inserted into the distal part of the trochanteric fossa on a level with the lesser trochanter.

Dissection.—Remove the skin and fascia from the gluteal and thigh regions. Observe the thickness of the fascia and the accumulation of fat connected therewith. When all the fat has been removed, an extensive sheet of fascia, covering the gluteal muscles and the anterior surface of the thigh, is revealed. Removal of the gluteal fascia is rendered tedious from the fact that its deep face affords origin to the gluteal muscles. The fascia of the thigh is known as the *fascia lata* and is intimately connected with the biceps and tensor fasciæ latae muscles.

M. tensor fasciæ latæ.—The tensor muscle of the broad fascia of the thigh is the most anterior of the group now exposed, and can be readily separated into two parts. Arising from the ventral border of the ilium and the middle gluteal muscle, its fibres radiate and give place to an aponeurosis that joins the superficial gluteal, biceps and quadriceps muscles, and thus obtains an attachment to the patella. In addition, some fibres are inserted into the inter-muscular septum between the biceps and lateral vastus muscles. Medial to the tensor fasciæ latæ is the lateral circumflex artery.

M. glutæus superficialis (maximus).—The most superficial member of the gluteal group of muscles is not sufficiently extensive to hide completely the middle gluteal upon which it rests. The origin of the muscle is from the transverse processes of the sacrum, the sacro-tuberous ligament, the first coccygeal vertebra, and the gluteal fascia. Its insertion is into the unobtrusive trochanter tertius of the femur. Some of its aponeurotic tendon blends with the tensor fasciæ latæ and the fascia over the lateral vastus and rectus femoris muscles.

M. biceps femoris.—The biceps muscle is thick and powerful, covering the greater part of the lateral aspect of the thigh. It arises by two heads. A large fleshy head springs from the sacro-tuberous ligament and the sciatic tuber. The second head, small and tendinous, also arises from the tuber, but medial to the first. The muscle is inserted into the patella, patellar ligament, anterior tibial crest, fascia lata, and fascia of the leg.

Dissection.—Reflect the superficial gluteal muscle so as to expose the middle gluteal completely.

N. cutaneus femoris posterior.—Leaving the pelvis in company with the caudal gluteal vessels, the posterior cutaneous femoral nerve runs parallel to the sacro-tuberous ligament as far as the border of the superficial gluteal muscle. Here it becomes superficial, and passes along the groove between the biceps and semitendinosus muscles to supply the skin over the back of the thigh. Large *perineal branches* (rami perineales) supply the region of the anus.

M. glutæus medius.—The middle gluteal muscle is strong and thick, and occupies the depressed gluteal surface of the ilium, from which and from the iliac crest it takes origin. Some fibres also arise from the tendon of origin of the shorter belly of the tensor fasciæ latæ. The muscle is inserted into the trochanter major of the femur.

Dissection.—Reflect the biceps muscle about the middle of its length. In doing so, observe a thin, narrow band of muscle crossing its deep face somewhat obliquely. This is the *m. abductor cruris posterior*, which has origin, by means of a feeble tendon, from the sacro-tuberous ligament. The distal part of this little muscle forms the apparent caudal border of the biceps, with which it finally blends.

Observe lymph-glands (lymphoglandulæ popliteæ) lying on the gastrocnemius between the abductor cruris posterior and the semitendinosus muscles.

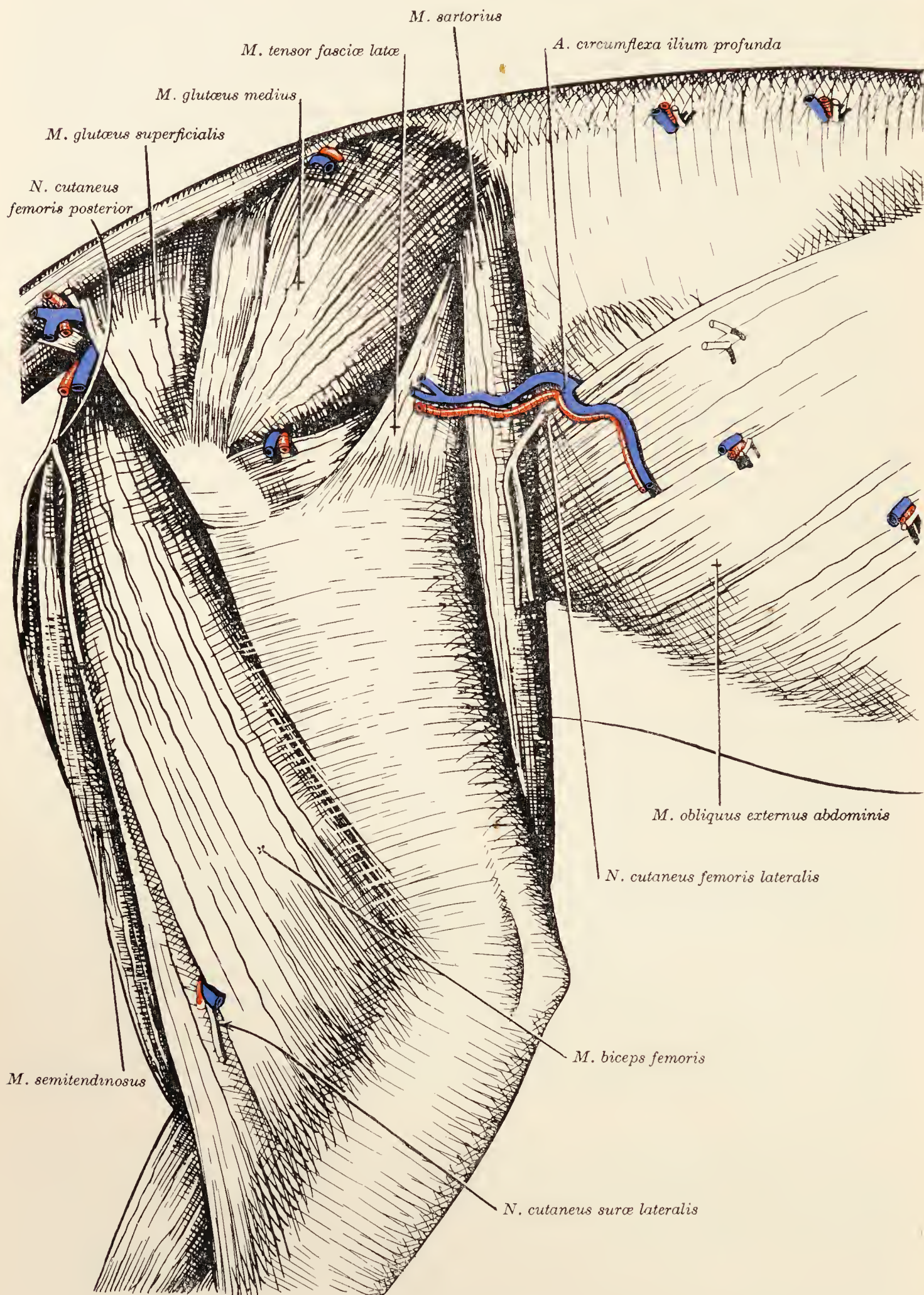

FIG. 37.—Superficial dissection of the gluteal region and lateral aspect of the thigh.

Under the biceps there is a strong intermuscular septum attached on the one hand to the linea aspera of the femur, and continuous on the other with the fascia lata of the thigh. This will require to be reflected so that the lateral vastus muscle may be clearly demonstrated.

In order to expose adequately the deep gluteal structures it is necessary to remove the greater part of the middle gluteal muscle. This must be done with great care.

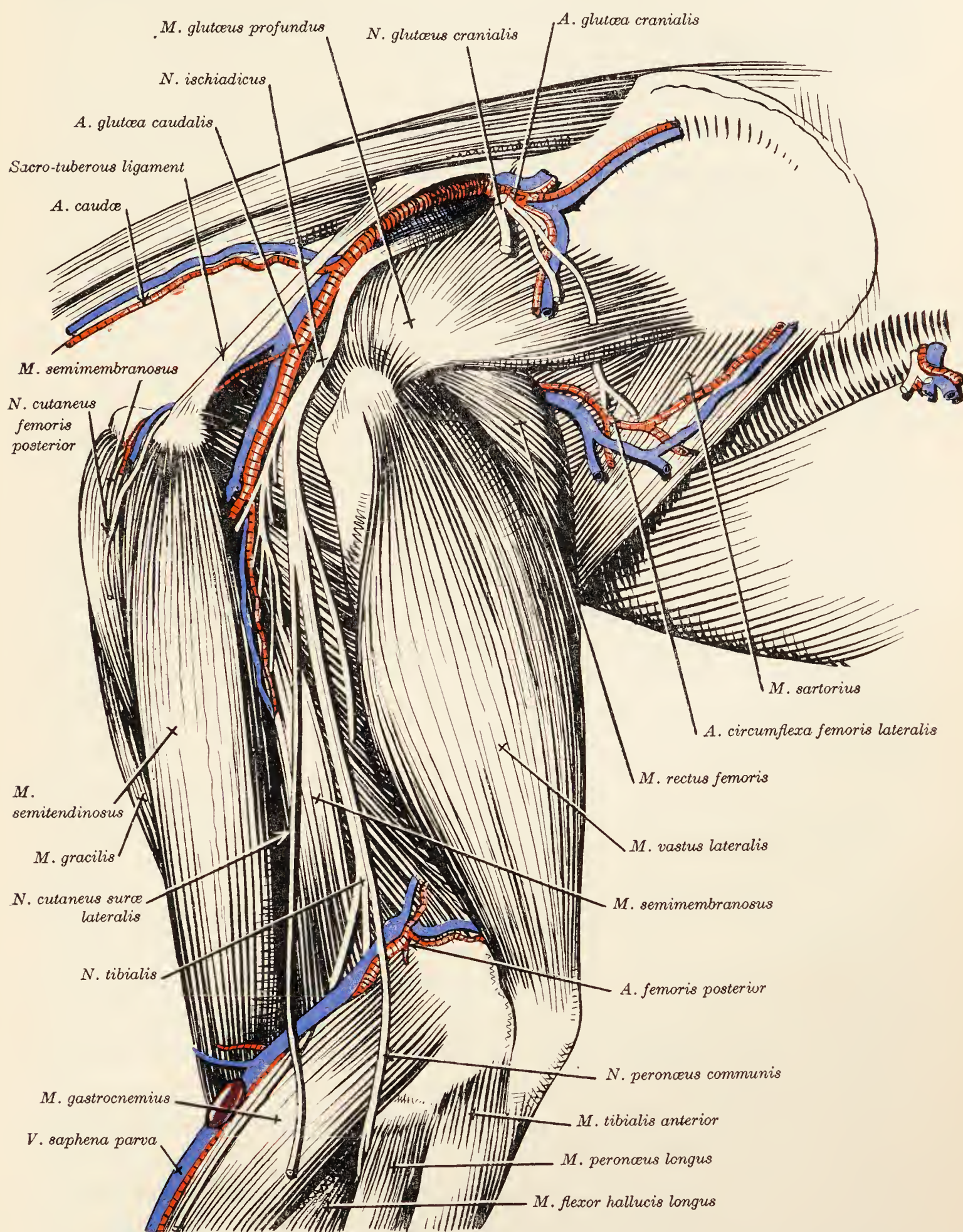

FIG. 38.—Deep dissection of the gluteal region and lateral aspect of the thigh.

M. glutæus profundus (minimus).—The deep gluteal muscle lies close upon the hip-joint. Its fibres arise from the sciatic spine and the adjacent part of the lateral surface of the ilium. The insertion of the muscle is into the trochanter major of the femur.

M. piriformis.—This muscle lies immediately behind the deep gluteal. Taking origin from the lateral border and the ventral surface of the sacrum and the sacro-tuberous ligament, its insertion is into the trochanter major close to, or blended with, the insertion of the middle gluteal muscle.

Mm. gemelli.—Though named in the plural there is really only one muscle, the origin of which is from the lateral face of the acetabular ramus of the ischium, and the insertion into the trochanteric fossa of the femur.

M. vastus lateralis.—The lateral vastus muscle is the most powerful member of the quadriceps group. It arises mainly from the anterior surface of the femur immediately distal to the greater trochanter. A small proportion of the muscle also arises from the lateral lip of the linea aspera. Joining the other members of the quadriceps group, the lateral vastus is inserted into the patella.

Dissection.—Reflect the piriformis in order to expose the full length of the sciatic nerve.

N. ischiadicus.—The sciatic nerve is formed by roots from the last two lumbar and the first and second sacral nerves. Leaving the pelvis by the greater sciatic foramen in company with the gluteal nerves and the caudal gluteal vessels, it reaches the region of the hip-joint where it turns into the thigh, and ends about the distal third of this segment of the limb by dividing into two branches of unequal size—the tibial and common peroneal nerves. The exact point of division of the nerve is very variable, being occasionally as early as the point at which the hip-joint is passed.

In its course the sciatic nerve lies in succession on the deep gluteal muscle, the tendon of the internal obturator, the gemelli, the quadratus femoris, the adductor and (possibly) the semi-membranosus muscles. It is covered by the piriformis, middle gluteal and biceps; and the abductor cruris posterior crosses it obliquely in the proximal third of the thigh. As it curves in the region of the hip-joint the nerve lies anterior to the caudal gluteal vessels.

The branches of the sciatic nerve are as follows: (1) A branch arising before the sciatic leaves the pelvis, and dividing into twigs for the piriformis, internal obturator, and gemelli muscles; (2) nerves to the biceps, semitendinosus, semimembranosus, and quadratus femoris muscles. These leave the sciatic in the form of a large common trunk, springing from the parent nerve on a level with the highest part of the trochanter major; (3) a small nerve to the posterior abductor muscle of the leg; (4) *lateral cutaneous nerve of the leg* (n. cutaneus suræ lateralis). The two last-named branches leave the sciatic about the same point, this varying from just beyond the trochanter major to about the

middle of the thigh. If the sciatic nerve divides unusually early, the nerves to the abductor and the cutaneous nerve are branches of the common peroneal nerve. The cutaneous nerve gains the leg by running between the semimembranosus, semitendinosus, and abductor muscles on the one side and the biceps muscle on the other.

N. glutæus cranialis.—The cranial gluteal nerve is formed by branches from the sixth and seventh lumbar nerves (possibly also from the first sacral). It leaves the pelvis by the greater sciatic foramen, passes between the piriformis and deep gluteal muscles, runs between the deep and middle gluteals, supplying both, and ends in the tensor fasciæ latæ, mainly in the longer, anterior part of this muscle.

N. glutæus caudalis.—This rises from the first and second sacral nerves. It accompanies the sciatic nerve on the medial face of the piriformis, where it divides into two branches to end in the superficial and middle gluteal muscles.

A. glutæa cranialis : a. glutæa caudalis.—Both the cranial and the caudal gluteal arteries are branches of the parietal ramus of the hypogastric artery. Beginning opposite the anterior border of the piriformis muscle, the cranial gluteal artery accompanies the nerve of the same name into the gluteal mass of muscles. Very much larger, and virtually the terminal branch of the parietal part of the hypogastric, the caudal gluteal artery accompanies the sciatic nerve to the region of the hip-joint, and ends in the biceps and semitendinosus muscles.

M. obturator internus.—The origin of the internal obturator muscle is within the pelvis, and, consequently, cannot be examined as yet. Its insertion into the trochanter fossa of the femur, however, should now be determined.

Dissection.—Reflect the deep gluteal muscle, and so expose the origin of the rectus femoris and capsularis muscles.

M. rectus femoris.—The rectus femoris muscle is the middle member of the quadriceps group, and clothes the anterior aspect of the femur. Its origin is from an eminence on the ilium close to the cranial lip of the acetabulum and its insertion is into the patella.

M. capsularis.—The capsular muscle is small and flat and lies on the lateral face of the capsule of the hip-joint.

Dissection.—Cut across the sciatic nerve on a level with the sacro-tuberous ligament, and the femoral vessels at the hip-joint. Remove the remains of those muscles that are attached in the close vicinity of the hip-joint, and clean the outer surface of the joint-capsule.

The Hip-Joint (*Articulatio coxæ*).—The *joint-capsule* (capsula articularis) of the hip-joint is in the form of a roomy, double-mouthed sac, one end of which is attached to the margin of

the acetabulum and the transverse ligament, and the other is fixed to the neck of the femur a little distance from the articular margin. The strongest part of the capsule is lateral and anterior.

Dissection.—Cut through the joint-capsule and examine its contents.

The joint is formed by the acetabulum and the head of the femur. The whole of the acetabulum is not articular, inasmuch as its medial half contains a depressed non-articular *fossa acetabuli*. Opposite the fossa the continuity of the cavity is broken by the *incisura acetabuli*. Surrounding the acetabular margin is a ring of fibro-cartilage, the *labrum glenoidale*, continued across the incisura acetabuli by a ligamentous bridge, the *transverse ligament* (ligamentum transversum acetabuli).

Passing from the fossa acetabuli to the non-articular and shallow fovea on the head of the femur is the strong *round ligament* (ligamentum teres). When this is divided by the dissector the limb will be separated from the body.

Dissection.—The examination of the limb should be continued by the dissection of the regions in front of the tibia and about the fibula. With this it is necessary to combine the dissection of the dorsum of the pes. Before proceeding to an examination of the deep fascia and muscles of the leg, it is well to follow the superficial structures of the metatarsus and digits. The removal of the skin must be conducted with great care.

Veins of the Dorsum of the Pes.—Two veins from each digit join to form three or four *common dorsal digital veins* (vv. digitales communes dorsales) that, in their turn, form the radicles of one large *dorsal metatarsal vein* (v. metatarsæa dorsalis superficialis). This single vessel crosses the flexor aspect of the tarsus, where it communicates with the dorsal ramus of the large saphenous vein, and becomes the chief radicle of the small saphenous vein.

The so-called *small saphenous vein* (v. saphena parva), larger than the v. saphena magna, receives the lateral plantar metatarsal vein, crosses the lateral face of the leg obliquely, disappears medial to the biceps muscle, and finally ends by joining either the femoral or the popliteal vein.

The medial side of the metatarsus and tarsus is drained into the large saphenous vein.

Arteries of the Dorsum of the Pes.—The arteries dorsal to the metatarsus and digits are derived from two sources, the saphenous and anterior tibial arteries.

The saphenous artery divides into plantar and dorsal branches. On the flexor aspect of the tarsus the dorsal branch furnishes the *first dorsal metatarsal artery* (a. metatarsæa dorsalis I) and the *second, third and fourth superficial dorsal metatarsal arteries* (aa. metatarsææ dorsales superficiales II, III et IV). The superficial arteries pass down the grooves formed by the metatarsal

bones, and, at the distal end of these, each divides into two *proper digital arteries* (aa. digitales propriæ dorsales).

The skin on the fibular side of the pes is supplied by a branch

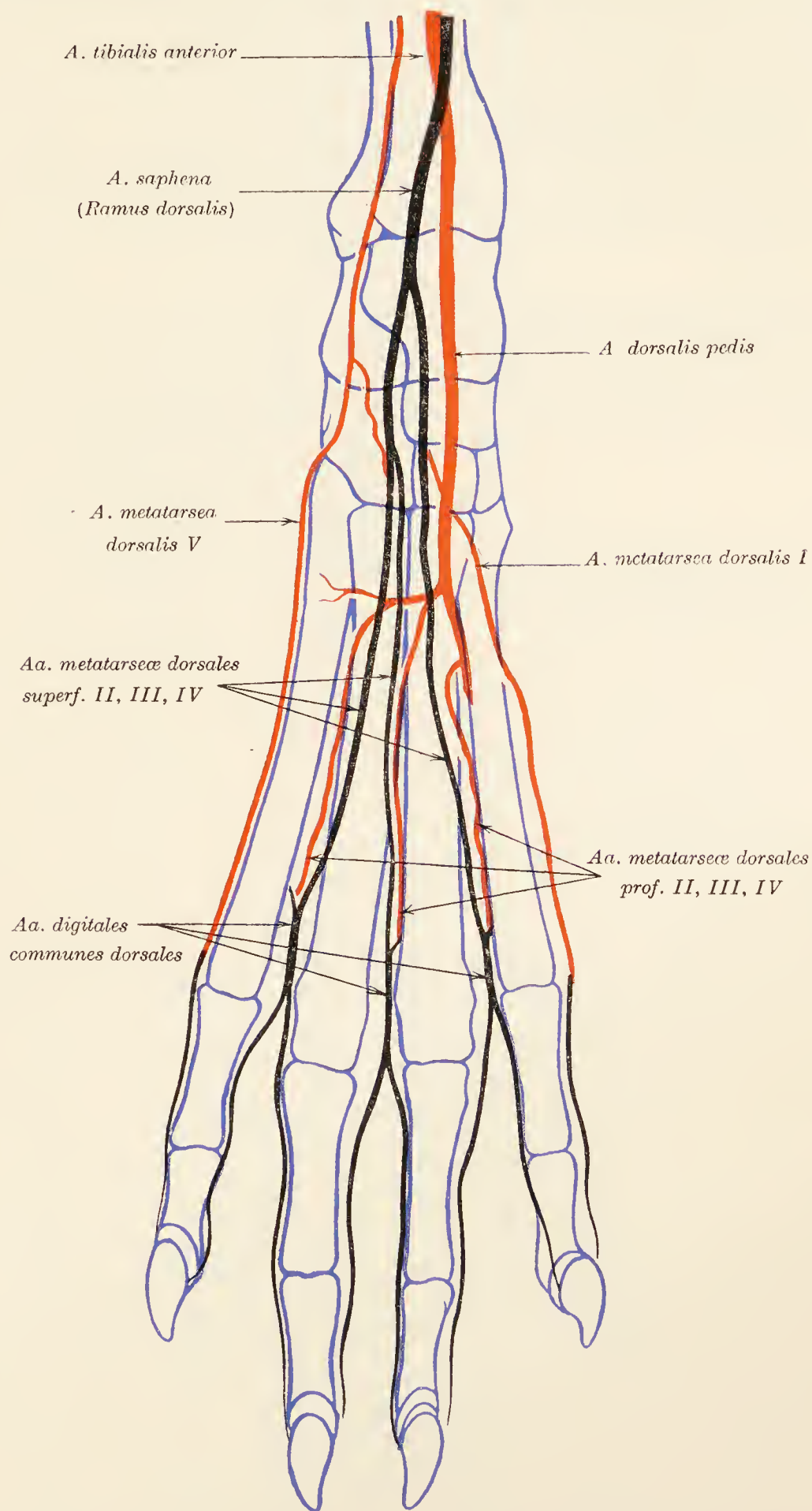

FIG. 39.—Diagram of the arteries of the dorsum of the pes.

of the anterior tibial artery. Consideration of this vessel should be deferred until later.

Nerves of the Dorsum of the Pes.—The nerves of the region are derived from the superficial and deep peroneal nerves. The *superficial peroneal nerve* (n. peronæus superficialis) appears by

piercing the deep fascia in the peroneal region a little above the tarsus. It supplies the *medial dorsal cutaneous nerve* (n. cutaneus dorsalis medialis) to the first digit, and then the

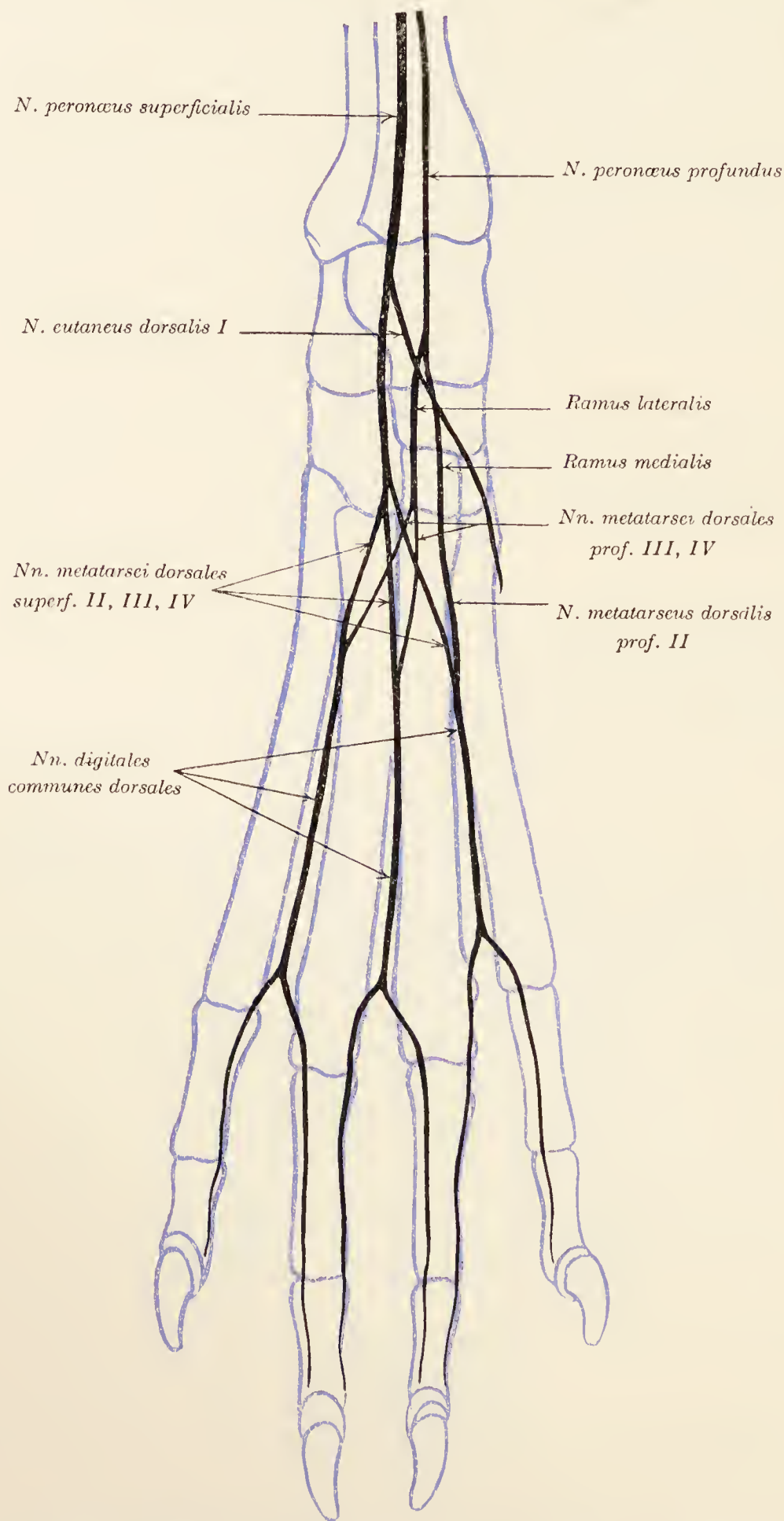

FIG. 40.—Diagram of the nerves of the dorsum of the pes.

second, third, and fourth superficial dorsal metatarsal nerves (nn. metatarsi dorsales superficiales II, III, et IV) that accompany the corresponding arteries.

N. peronæus profundus.—The *deep peroneal nerve* cannot be followed satisfactorily at the present stage of dissection, but

may be found medial to the tendons of the long extensor muscle at the distal end of the tibia. A large artery, the *a. dorsalis pedis*, runs medial to the nerve.

Fascia of the Leg and Tarsus.—The deep fascia on the lateral aspect of the leg is thick, especially in the proximal part of the region where it is connected with the aponeurotic tendon of the biceps muscle. Close to its attachment to the anterior border of the tibia, longitudinal fibres give strength to the fascia. Intermuscular septa are projected between the several muscles of the region.

In the distal third of the leg the tendons of the anterior tibial muscle and the long extensor of the digits are bound to the tibia by a band-like specialisation of the fascia (transverse ligament), one end of which is attached to the tibia, the other to the line of union of the two bones of the leg.

Two other bands occur in front of the tarsus. One binds down the tendon of the extensor digitorum longus. The other, at the same level, is provided with two compartments; one containing the tendons of the extensor digiti quinti and peronæus brevis, the other the tendon of the peronæus longus. Yet another band fixes the tendon of the peronæus longus muscle in the groove on the lateral malleolus.

The muscles in the region now being examined are seven in number, namely: *mm. tibialis anterior*, *extensor digitorum longus*, *peronæus longus*, *extensor digiti quinti*, *peronæus brevis*, *extensor hallucis longus*, and *extensor digitorum brevis*.

M. tibialis anterior.—The anterior tibial muscle lies in front of the tibia, and is the largest and most medial of the group of muscles in this region. Its origin is from the lateral condyle (a small origin) and the lateral surface of the anterior crest of the tibia. About the junction of the middle and distal thirds of the leg a rounded tendon begins, and, passing under a fascial band, crosses the tarsus obliquely to be inserted into the rudimentary first metatarsal bone (or the proximal end of the second metatarsal bone).

M. extensor digitorum longus.—The long extensor of the digits lies partly under cover of the anterior tibial muscle and partly lateral to it. It takes origin by means of a rounded tendon from a rough depression between the lateral condyle and the patellar surface of the femur. Running down a groove between the lateral condyle and the tuberosity of the tibia, the muscle lies on the surface of this bone. In the distal third of the leg the fleshy belly gives place to a strong round tendon, which, passing under a band of fascia, divides into four parts at the tarsus. These are finally inserted into the terminal phalanges of the digits. Each tendon becomes expanded over the metatarso-phalangeal joint. Here the most lateral tendon is joined by the

tendon of the extensor of the fifth digit ; the others by the tendons of the extensor digitorum brevis. The tendons are connected with the capsules of the metatarso-phalangeal and interphalangeal joints, and on a level with the first phalanx are joined by slips from the tendons of interosseous muscles.

M. peronæus longus.—Lateral to the foregoing, the long peroneal muscle has origin from the lateral collateral ligament, the lateral part of the proximal end of the tibia and the head of the fibula. Its tendon runs over the lateral malleolus, across the back of the tarsus in a groove on the cuboid bone, and is inserted into the base of the first or second metatarsal bone.

M. extensor digiti quinti.—This is a slender muscle partly buried between the long peroneal muscle and the deep flexor of the digits. Its origin is from the proximal half of the border of the fibula. A thin tendon passes down the leg in company with that of the long peroneal muscle, crosses under this tendon just beyond the lateral malleolus, and finally joins that slip from the common extensor of the digits which goes to the fifth digit.

M. peronæus brevis.—The short peroneal muscle arises from the distal half or two-thirds of the fibula, and is inserted into the base of the fifth metatarsal bone.

M. extensor digitorum brevis.—The short extensor of the digits is confined to the dorsum of the pes. Its three heads arise from the calcaneus and the anterior ligament of the tarsus. Of its three tendons, the most lateral goes to the fourth digit ; the middle one to the third and fourth digits ; and the medial tendon to the second and third digits. Their union with the tendons of the long extensor is blended with the tendons of the interosseous muscles.

M. extensor hallucis longus.—This is a very slender muscle arising from the lateral surface of the fibula about the junction of the proximal and middle thirds. It lies, at first, between the long extensor and the tibia, then between the anterior tibial and the long extensor muscles, and has a variable insertion. It may end on the rudimentary first metatarsal bone.

Dissection.—The dissection of the common peroneal nerve and its branches and the anterior tibial vessels will be facilitated by the reflection of the long peroneal muscle. The muscle should be cut across about the middle of its fleshy belly. To follow the deep peroneal nerve and the anterior tibial artery, it is necessary to reflect the short extensor muscle also.

N. peronæus communis.—The common peroneal nerve is the smaller of the two terminal branches of the sciatic. Beginning about the middle of the thigh, it crosses the gastrocnemius and deep flexor of the digit under cover of the biceps muscle. Disappearing between the long peroneal and deep flexor muscles,

it divides in the proximal half of the leg into deep and superficial branches.

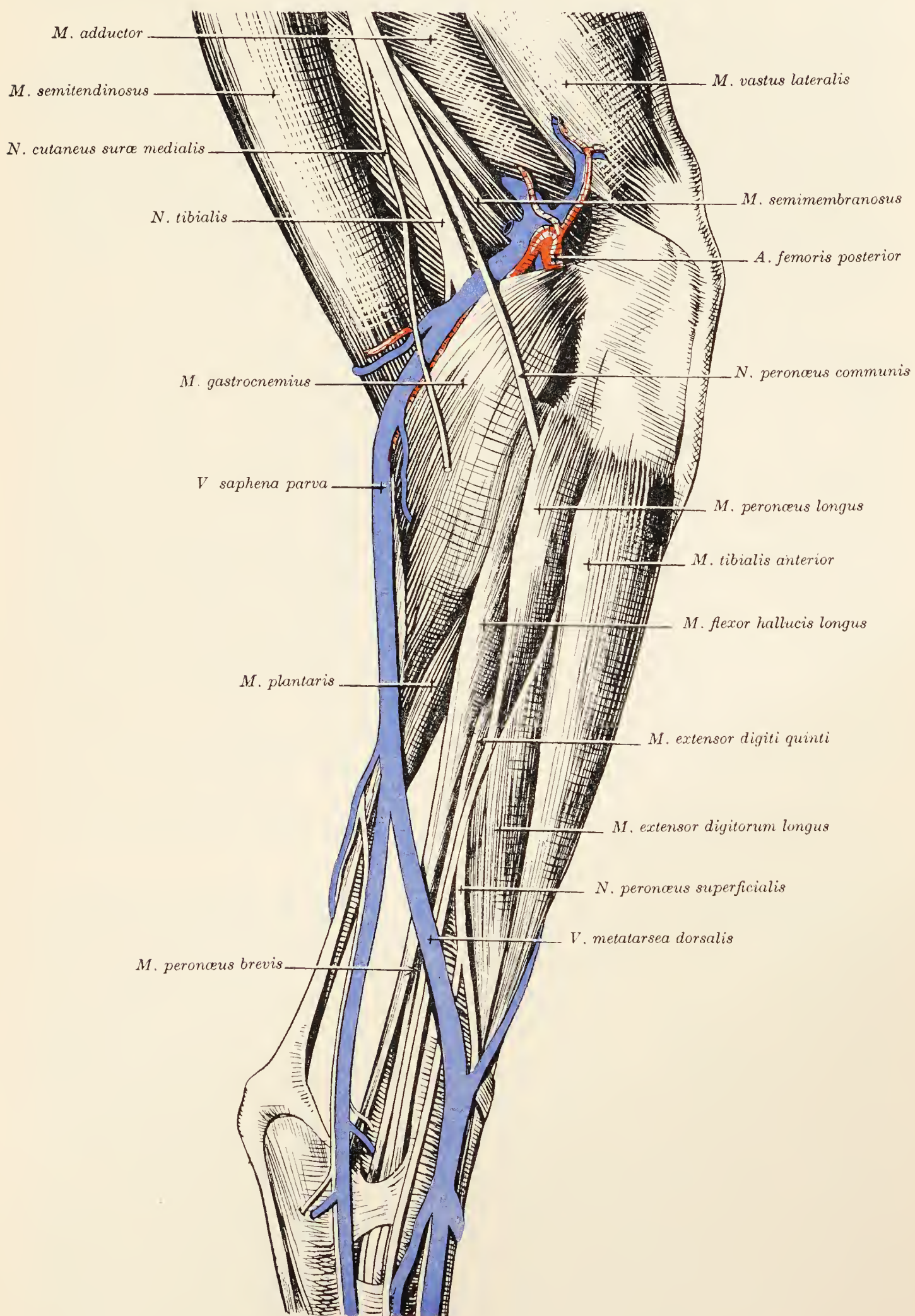

FIG. 41.—Dissection of the lateral aspect of the leg.

Before its division the common peroneal nerve supplies a branch to the long peroneal muscle.

N. peronæus superficialis.—The superficial branch of the common peroneal nerve is included for a time in the septum between the peronæus longus and the extensor digiti quinti muscles. Piercing the deep fascia over the lateral aspect of the leg some little distance proximal to the tarsus, it becomes subcutaneous, and has been followed over the dorsum of the pes where it supplies a dorsal cutaneous nerve of the first digit, and the second, third, and fourth superficial dorsal metatarsal nerves.

While still deep to the fascia of the leg, the superficial peroneal nerve furnishes branches to the extensor digitorum longus, peronæus brevis, and extensor digiti quinti muscles.

N. peronæus profundus.—From the point at which it leaves the common peroneal nerve, the deep peroneal runs obliquely between the peronæus longus on the one hand, and the extensor digiti quinti and deep flexor of the digit on the other. Thus the nerve comes into contact with the anterior tibial artery, alongside which and its continuation (a. dorsalis pedis) it runs very obliquely across the front of the tibia to the flexor aspect of the tarsus, where it terminates in a medial and a lateral branch. The medial branch follows the a. dorsalis pedis until that vessel disappears from the region, and then follows the groove between the second and third metatarsal bones to form the *n. metatarsæus dorsalis profundus II*. The lateral branch crosses the tarsus under cover of m. extensor digitorum brevis, which it supplies, and then furnishes the *nn. metatarsæi dorsales profundæ III et IV*.

While in the leg, the deep peroneal nerve contributes branches to the peronæus longus, extensor digitorum longus, tibialis anterior, and extensor hallucis longus muscles.

A. tibialis anterior.—The anterior tibial artery is practically the continuation of the popliteal artery. By piercing the interosseous membrane between the tibia and the fibula, the artery gains the lateral surface of the former bone, along which it runs, with some degree of obliquity, towards the tarsus. The peronæus longus, extensor digitorum longus, extensor hallucis longus, and tibialis anterior muscles cover the artery in succession. In addition to branches to the muscles of the leg, the anterior tibial furnishes the *fifth dorsal metatarsal artery* (a. metatarsæa dorsalis V).

Opposite the joint between the tibia and the talus, the anterior tibial artery changes its name to that of *dorsal artery of the pes* (a. dorsalis pedis), which crosses the flexor aspect of the tarsus, between the tendons of the anterior tibial and long extensor muscles, to disappear into the space between the bases of the second and third metatarsal bones. Before disappearing, the a. dorsalis pedis supplies the *second, third and fourth deep dorsal metatarsal arteries* (aa. metatarsæa dorsales profundæ II, III, et IV).

The superficial and deep dorsal metatarsal arteries join to form the *common dorsal digital arteries* (aa. digitales communes dorsales).

Dissection.—Attention should now be directed to the structures behind the tibia. The disposition and strength of the fascia over this part of the leg calls for remark. In the proximal third of the leg, where the calf muscles are covered by the hamstring muscles, the fascia is not notably strong; but in the distal half of the region it is thick, strong and tendinous, especially where it is associated with the tendons of the gastrocnemius and plantaris muscles. In front of these tendons there is a thick cord inserted into the calcaneus.

The small saphenous vein may be again examined and its termination noted. Examine the cutaneous nerves of the region.

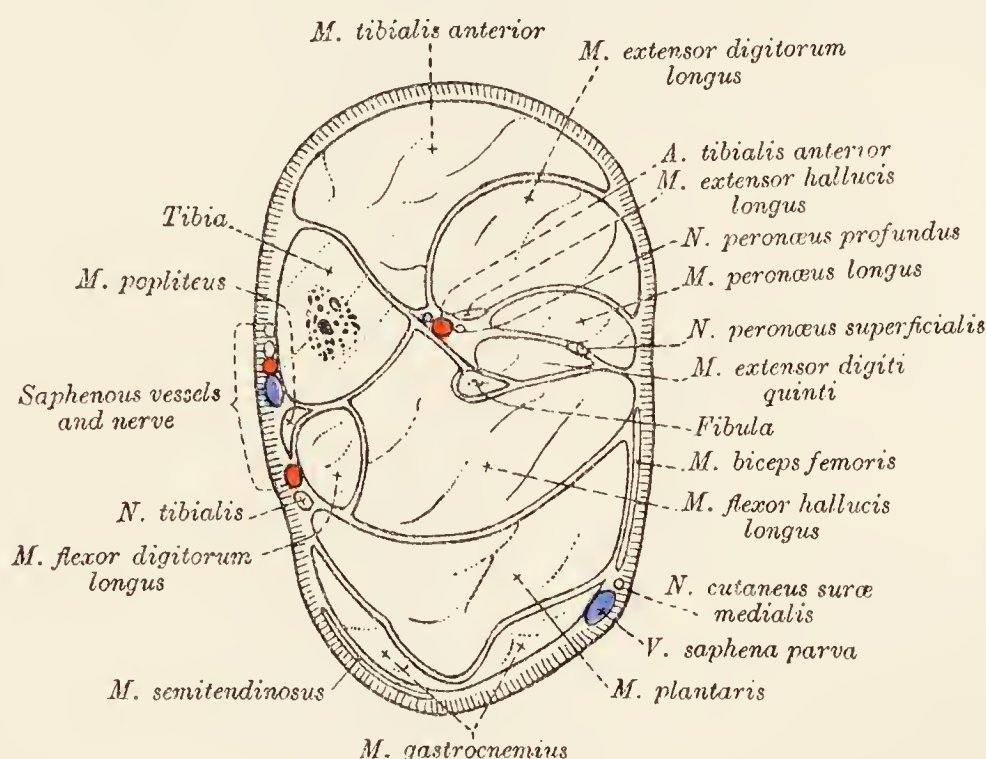

FIG. 42.—Transverse section across the middle of the leg.

The cutaneous nerves of the back of the leg are derived from the saphenous, peroneal, and tibial nerves. The saphenous nerve supplies the medial aspect of the leg and pes. The lateral cutaneous of the calf (n. cutaneus suræ lateralis) has been previously noted as arising either from the sciatic or from the peroneal nerve. It becomes superficial at the border of the biceps and supplies the skin of the posterior and lateral parts of the leg.

N. cutaneus suræ medialis.—The medial cutaneous nerve of the calf is a branch of the tibial nerve, and arises a little distance before this nerve sinks between the two heads of the gastrocnemius muscle. Crossing the surface of the gastrocnemius slightly obliquely along with a branch from the posterior femoral artery and the small saphenous vein, the nerve divides into two branches about the middle of the leg. These immediately pierce the deep fascia and become superficial. The posterior (plantar) branch runs lateral to the gastrocnemius tendon and supplies the skin about the tarsus. The anterior (dorsal) branch runs obliquely between the plantaris tendon and the deep flexor of the digits, is

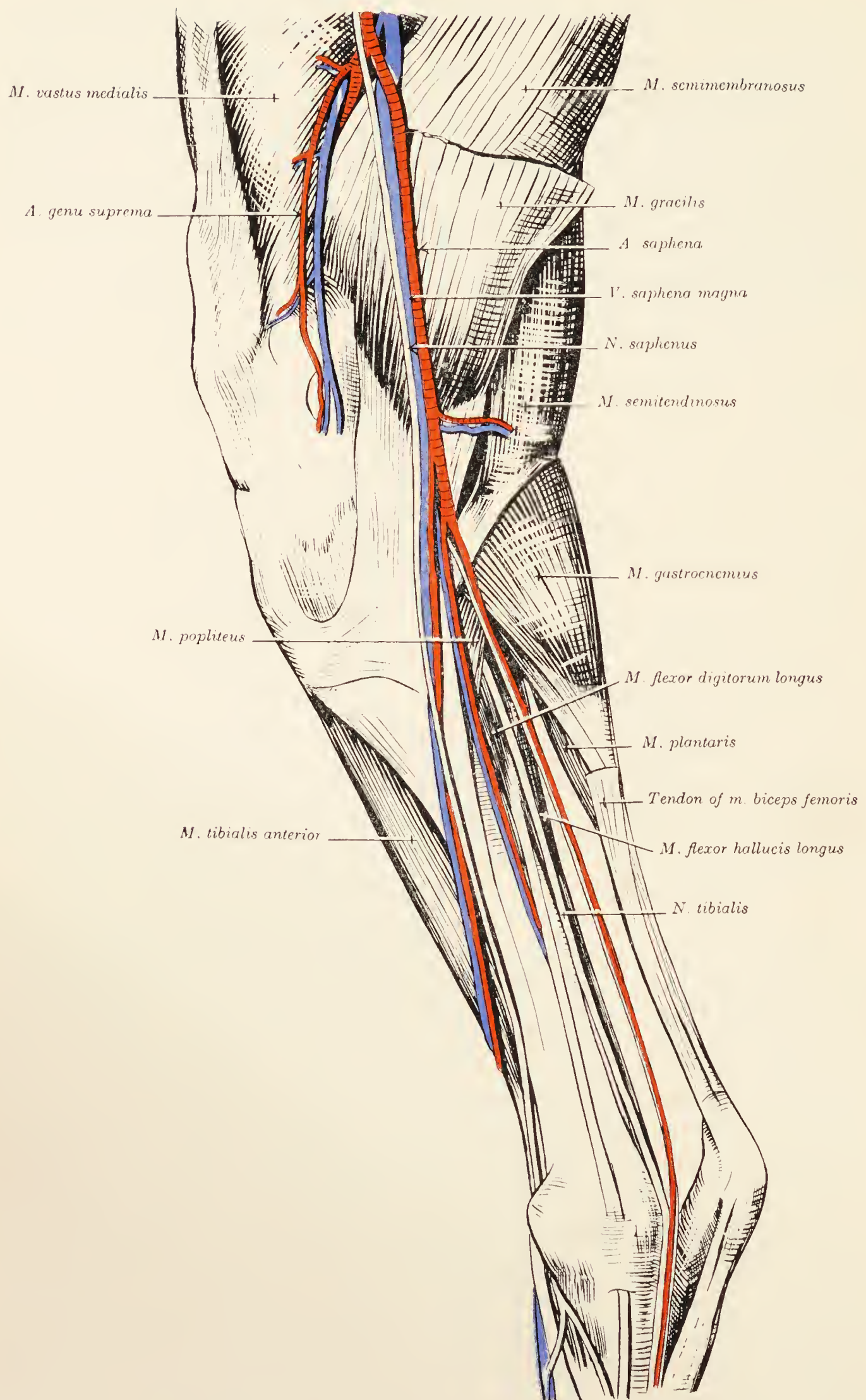

FIG. 43.—Dissection of the medial aspect of the leg.

connected with the tibial nerve, and ends in the skin of the distal part of the leg, the tarsus and the metatarsus.

A. saphena.—The origin of the saphenous artery from the femoral was noted in the dissection of the thigh. Crossing the surface of the gracilis and semitendinosus muscles subcutaneously, it arrives in the leg and immediately divides into anterior (dorsal) and posterior (plantar) branches. The dorsal branch passes down the leg in association with the large saphenous vein and has been examined in connection with the dorsum of the pes.

The plantar branch, much the larger, descends upon the deep flexors of the digit in a special compartment of the deep fascia which also contains the corresponding vein and the tibial nerve. A little proximal to the tarsus it supplies the *lateral tarsal artery* (a. tarsea lateralis) and is continued into the pes, where it will be followed subsequently.

M. gastrocnemius.—This powerful muscle arises by two heads. The lateral head takes origin from the lateral sesamoid and from the lateral border of the planum popliteum of the femur. The medial head arises from the medial sesamoid and the medial border of the planum popliteum.

The two heads soon join, and the common muscle thus formed gives place to a strong tendon (tendo calcaneus [Achillis]) about the middle of the leg. The insertion is into the tuber of the calcaneus.

Dissection.—Cut across the gastrocnemius muscle just where its two heads are about to join. The process of reflecting the lateral head is made a little difficult by its close connection with the underlying plantaris muscle.

M. plantaris.—The plantaris muscle arises in common with the lateral head of the gastrocnemius from the lateral sesamoid bone and the lateral lip of the planum popliteum. In the distal third of the leg the fleshy belly of the muscle is replaced by a strong tendon closely associated with that of the gastrocnemius. At first the plantaris tendon is the deeper of the two; but, by gradually passing across the medial border of the gastrocnemius tendon, it ultimately comes to be the more superficial.

Two slips attach the plantaris tendon to the side of the tuber calcanei, from which point there is an apparent direct continuation of the tendon into the pes. This appearance, however, depends upon a modification of the short flexor of the digits (m. flexor digitorum brevis), which will receive consideration later.

N. tibialis.—The larger of the two terminal branches of the sciatic, the tibial nerve accompanies the peroneal nerve for a little distance, and then enters the gap between the two heads of the gastrocnemius muscle. Following the border of the plantaris muscle underneath the medial head of the gastrocnemius, the nerve comes into relation with the posterior branch of the

saphenous artery ; and in the distal part of the leg is associated with the deep flexor of the digits, which it accompanies to the tarsus.

The branches of the tibial nerve are as follows : (1) *Medial cutaneous nerve of the calf* (n. cutaneus suræ medialis), which has already been examined ; (2) branches (rami musculares), large and numerous, for the supply of all the muscles behind the tibia ; (3) *medial plantar nerve* (n. plantaris medialis) ; (4) *lateral plantar nerve* (n. plantaris lateralis). The medial and lateral plantar nerves form the terminal branches of the tibial, and are distributed in the sole of the pes, where they will be examined at the proper time.

Dissection.—Reflect the plantaris muscle and expose the deep muscles of the leg. These are three in number. The most lateral really consists of two muscles—m. flexor hallucis longus and m. flexor digitorum longus—but will be more conveniently referred to as the deep flexor of the digits.

M. flexor digitorum profundus.—The deep flexor of the digits arises from the head of the fibula and the proximal half of the border of this bone, from the lateral condyle of the tibia, from the proximal part of the posterior surface of the tibia, and from the interosseous membrane. The tendon of the *m. flexor hallucis longus* begins about the junction of the middle and distal thirds of the leg and passes down the groove formed by the calcaneus. The much smaller tendon of the *m. flexor digitorum longus* is more medial and passes down the groove on the medial malleolus, in which it is bound by a fascial band.

M. tibialis posterior.—The posterior tibial muscle is very rudimentary. Arising from the head of the fibula under cover of the long flexor of the digits, its feeble tendon, following that of the long flexor, finally blends with the medial collateral ligament of the tarsus.

M. popliteus.—The popliteal muscle covers part of the flexor aspect of the articulation between the femur and tibia. Its origin is within the capsule of the joint from the lateral condyle of the femur. The fibres of the muscle spread out to find attachment to a triangular area on the proximal part of the posterior surface of the tibia.

A. poplitea.—The popliteal artery continues the femoral between the two heads of the gastrocnemius muscle, and insinuates itself between the popliteal muscle and the joint-capsule of the articulation between the femur and tibia. In order to follow the artery to its termination it is necessary to reflect the popliteal and long flexor muscles. This having been done, it will be found that the popliteal ends by dividing into the anterior and posterior tibial arteries. The latter is so small that, to all intents and

purposes, the anterior tibial is the direct continuation of the parent vessel.

The sole of the pes.—Before any dissection is performed, five areas of modified skin should be noted. These are in the form of distinct, callous, hairless projections; one of them, the largest, lies in the hollow of the digits. Its form is that of a heart with the apex distal. The four smaller callosities lie over the joints between the second and third phalanges of the second, third, fourth, and fifth digits.

The skin over the sole should now be removed and the structure and connections of the callosities determined. Each callosity consists of a fibro-fatty basis with which thick, horny, papillated skin is intimately connected. The callosities are joined to the sheaths of the flexor tendons by strong ligamentous bands. This is more particularly noticeable in connection with the large callosity, which also receives a bifurcating band from the tendon of the deep flexor muscle.

Muscles and tendons of the sole.—The muscles and tendons of this part of the pes are arranged in the following layers :

1st Layer.—M. flexor digitorum brevis, m. abductor digiti quinti.

2nd Layer.—Tendon of the m. flexor digitorum profundus, mm. lumbricales, m. quadratus plantæ.

3rd Layer.—M. adductor digiti quinti, m. adductor digiti secundi, mm. interossei.

4th Layer.—Tendon of m. peronæus longus.

In the dissection of the most superficial layer an examination must be made of the sheaths of the flexor tendons. The sheaths assist the bones of the digits in the formation of fibro-osseous tubes in which the flexor tendons are contained. The dorsal wall of the tube is formed by the metatarsal sesamoids and the phalanges; while the plantar wall of the tube is formed by sheaths that are attached to the margins of the above bones. The sheaths are not of uniform strength throughout. On a level with the sesamoid bones, and opposite the distal end of the first phalanx, a considerable accession of transverse fibres contributes great strength to them.

In removing the fascia from the surface of the short flexor of the digit, the medial plantar nerve, which runs along the medial border of the muscle, must not be injured.

M. flexor digitorum brevis.—This was mentioned in the dissection of the leg as forming the apparent continuation of the plantaris muscle into the sole. Almost the whole of its muscular tissue has been replaced by tendon. Continuous with the plantaris tendon at the tuber calcanei, the flattened band representing the muscle runs down the plantar aspect of the tarsus to the proximal

part of the metatarsus, where it divides into two branches, each branch again dividing about the middle of the metatarsus. Its initial part is intimately connected with the fascia in the region of the tarsus. The four terminal tendons enter the flexor sheaths, divide into two slips that form a ring through which the deep flexor tendon passes, and end by becoming attached to the proximal part of the second phalanges of the second to fifth digits.

M. abductor digiti quinti.—The abductor of the fifth digit is very rudimentary and somewhat variable. Two parts can be distinguished: (1) In the form of a tendinous band passing from the proximal part of the calcaneus to the base of the fifth metatarsal bone; (2) either with the same origin as the first part, or as an offshoot therefrom, as a feeble fleshy belly continued by a thin tendon to the first phalanx of the fifth digit.

Dissection.—Cut across the short flexor close to its commencement; sever its connections with the fascia and turn it downwards as far as possible. In performing this dissection care must be taken to preserve the two plantar nerves—terminal branches of the tibial—and the plantar branch of the saphenous artery.

M. flexor digitorum profundus.—The strong tendon of the m. flexor hallucis longus runs along the groove on the calcaneus where it is bound down by a strong annular band, and is joined by the much smaller tendon of the m. flexor digitorum longus, which has traversed a groove on the medial malleolus. The powerful deep flexor tendon so formed divides into four parts, one for each of the digits (second to fifth). Each tendon enters a flexor sheath, passes through the ring formed by a tendon of the short flexor, and is finally inserted into the terminal phalanx.

Mm. lumbricales.—Three feeble lumbrical muscles arise from the plantar surface of the deep flexor tendon. Their thin tendons are traceable to the proximal end of the first phalanx of the third, fourth, and fifth digits. Occasionally small tendinous slips may join one or more of the tendons of the short flexor of the digits.

M. quadratus plantæ.—The quadratus muscle is very small and thin, and arises from the distal extremity of the calcaneus and the lateral collateral ligament of the tarsus. Its fibres join the deep flexor tendon.

N. tibialis.—The tibial nerve follows the tendon of the m. flexor hallucis longus to a level with the joint between the tibia and the talus, where it divides into the medial and lateral plantar nerves.

The *medial plantar nerve* (n. plantaris medialis) is the smaller, and runs along the medial border of the m. flexor brevis to the middle of the metatarsus, where it ends in two branches. The more medial of the two is continued onwards as the *first common plantar digital nerve* (n. digiti plantaris communis I). The more

lateral branch crosses the plantar aspect of the short flexor muscle and divides into three *plantar metatarsal nerves* (nn. metatarsei plantares II, III, et IV) which join the common plantar digital nerves. The *lateral plantar nerve* (n. plantaris lateralis) is much larger. Placed between the superficial and deep flexor tendons, it disappears from view between the origins of the most lateral interosseous muscle and the adductor of the fifth digit. It cannot be followed satisfactorily until the deep muscles have been examined.

Dissection.—Reflect the deep flexor tendon.

M. adductor digiti quinti.—The adductor of the fifth digit arises by a flattened tendon from the plantar surface of the tarsus. Crossing the sole somewhat obliquely, it dips in between the interosseous muscles of the fourth and fifth digits, and is inserted into the fifth metatarsal bone and the first phalanx of the fifth digit.

M. adductor digiti secundi.—A smaller muscle than the preceding, its origin is between that of the adductor of the fifth digit and the interosseous muscle of the second digit. Running distalwards between the interosseous muscles of the second and the third digits, it is inserted into the first phalanx of the second digit.

Mm. interossei.—The interosseous muscles are four in number. Each takes origin from the tarsus and the proximal end of the metatarsal bones and divides into medial and lateral parts to be attached to the sesamoid bones.

Dissection.—Reflect the adductor muscles of the fifth and second digits and the interosseous muscle of the second digit. Follow the plantar ramus of the saphenous artery in the ligamentous tissue on the flexor aspect of the tarsus, and between the interosseous muscle of the second digit and the adductor digiti quinti, and finally down the plantar aspect of the metatarsus.

A. saphena (ramus plantaris).—After furnishing the lateral tarsal artery a short distance proximal to the tarsus, the plantar ramus of the saphenous artery gains the flexor aspect of the tarsus and there gives origin to the *medial* and *lateral plantar arteries* (a. plantaris medialis: a. plantaris lateralis). These follow the corresponding borders of the deep flexor tendon and join the perforating metatarsal artery in the formation of the *plantar arch* (arcus plantaris proximalis).

The plantar ramus continues down the metatarsus to end, at no great distance from the metatarso-phalangeal joints, by dividing into three *superficial plantar metatarsal arteries* (aa. metatarseæ plantares superficiales II, III et IV), which unite with three *deep plantar metatarsal arteries* (aa. metatarseæ plantares profundæ II, III et IV), from the plantar arch, and

branches from the deep dorsal metatarsal arteries. Four *plantar digital arteries* (aa. digitales plantares), of which the middle two are usually divisions of a common trunk, are derived from these anastomoses.

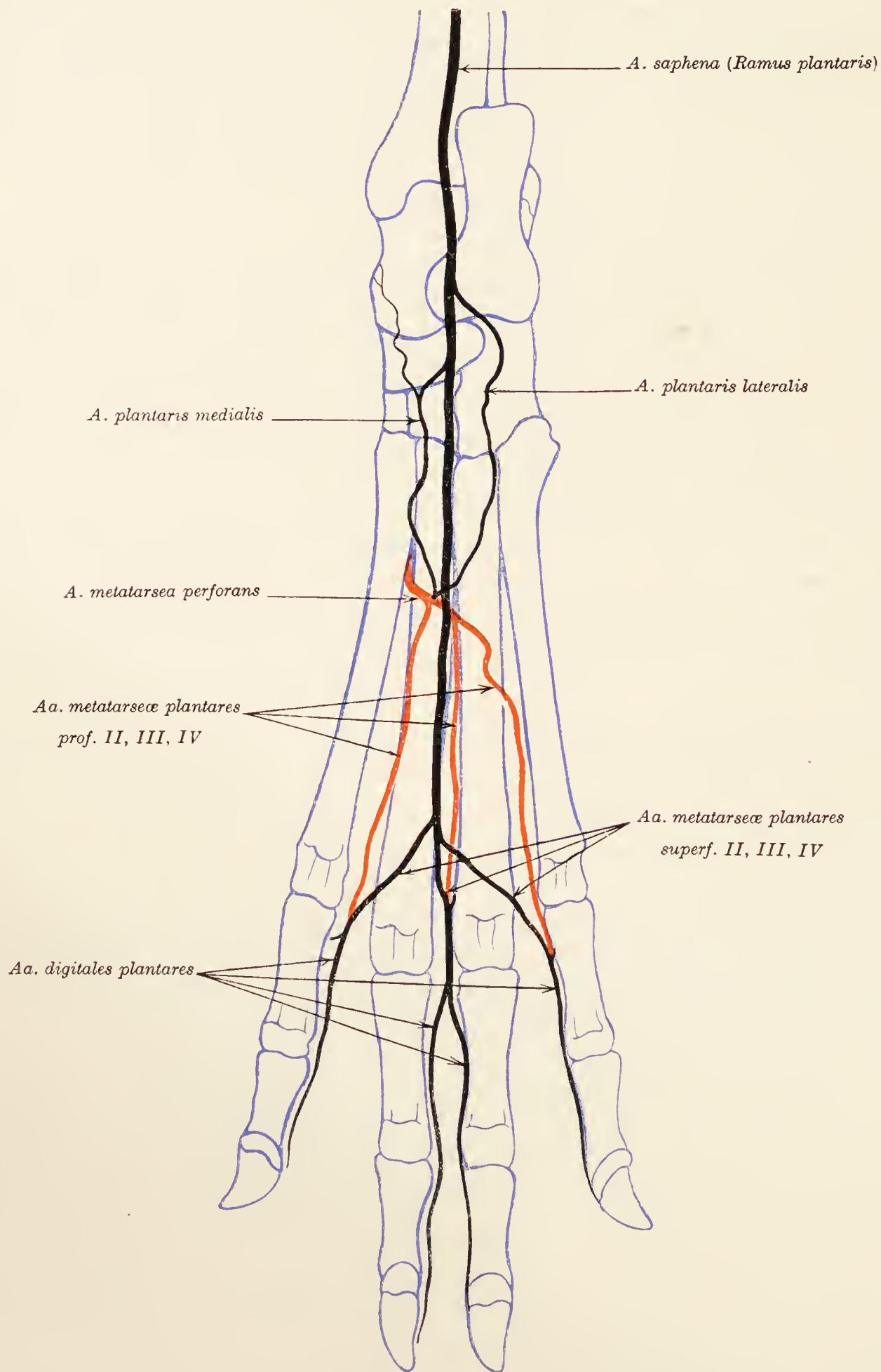

FIG. 44.—Diagram of the plantar arteries of the pes.

A. metatarsæ perforans.—During the examination of the dorsum of the pes, the continuation (as a. dorsalis pedis) of the anterior tibial artery was observed to disappear into the space between the second and third metatarsal bones. Here the vessel

changes its name to that of perforating metatarsal artery, which is now disclosed.

N. plantaris lateralis.—This, the larger of the two terminal branches of the tibial nerve, has been followed to its disappearance

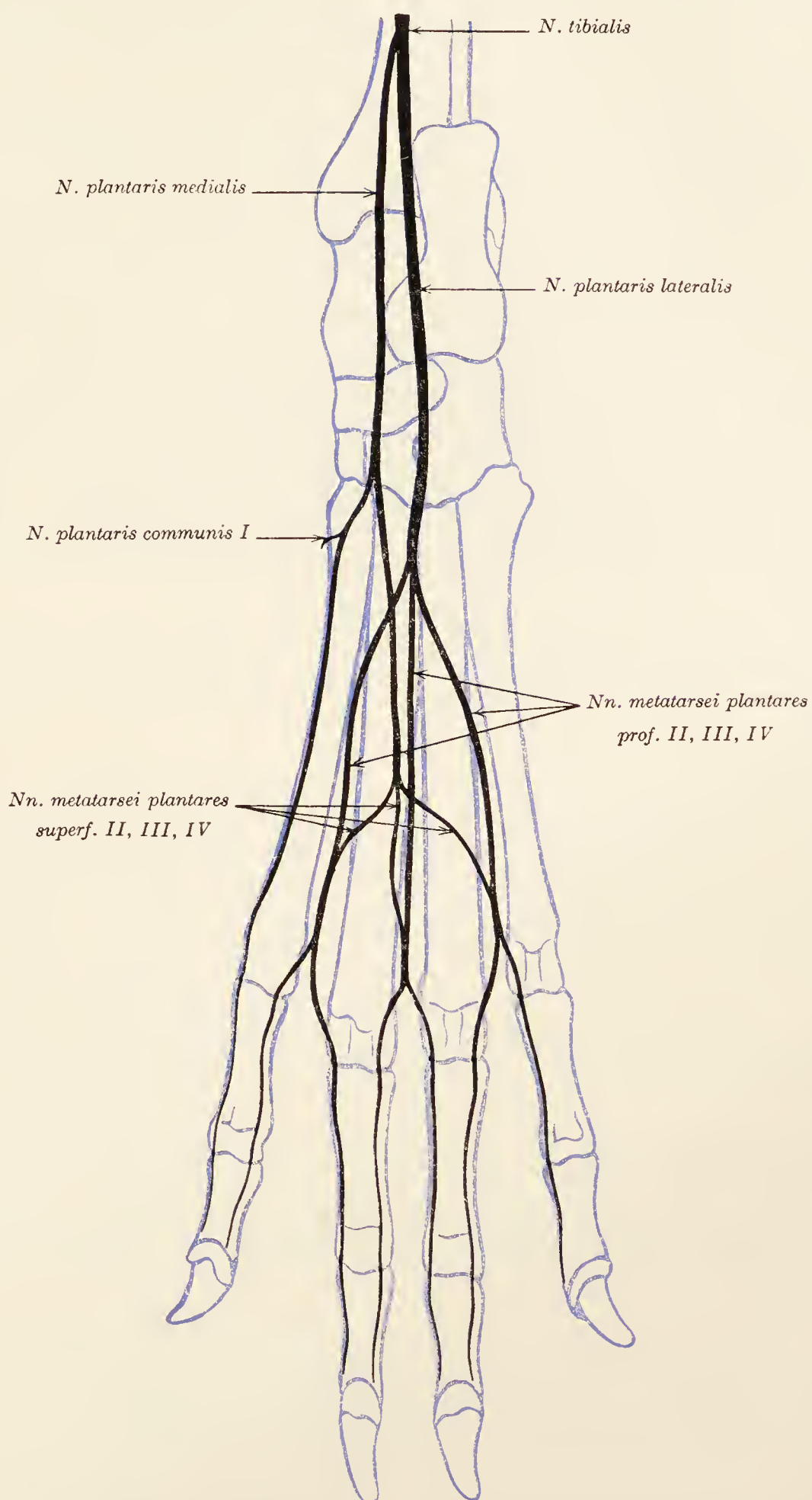

FIG. 45.—Diagram of the plantar nerves of the pes.

under the m. adductor digiti quinti. It will now be seen to end in several branches about the proximal third of the metatarsus. Some of these branches are distributed to the small muscles of the sole; three of them, the *second*, *third*, and *fourth*

common plantar digital nerves (nn. digitales communes plantares II, III, et IV), divide to form the *proper plantar digital nerves*.

M. peronæus longus.—The tendon of the long peroneal muscle has been followed as far as the lateral aspect of the tarsus. It can now be examined as it lies in the groove in the fourth tarsal (cuboid) bone and crosses the plantar aspect of the tarsus to its insertion into the rudimentary first metatarsal bone (or, in its absence, into the second bone). The tendon is enclosed in a strong fibrous sheath that must be opened.

The Femoro-patellar and Femoro-tibial articulations (*Articulatio genu*).—These articulations correspond to the knee-joint of man, and are actually three in number. Because, however, of their intimate relationship and the fact that they share a common joint-capsule, they are conveniently considered as one joint, formed by the condyles and patellar surface of the femur, the patella, and the articular surfaces at the proximal end of the tibia. Although the adaptation of the bony surfaces is very indifferent, the joint, in virtue of the character and number of its ligaments, is strong.

Dissection.—Clear away the remains of the muscles about the joint, but leave the tendons of origin of the popliteus muscle and the long extensor of the digits. Clean the surface of the joint-capsule and define the collateral ligaments.

The *joint-capsule*, it is convenient to consider, is divisible into two parts: (1) The anterior part is roomy and attached to the condyles and about the margin of the patellar surface of the femur and along the articular edge of the tibia. The patella itself may be regarded as a bony island in this part of the capsule. On each side of the patella the capsule is thickened; the thickenings being connected with cartilaginous extensions of the bone. (2) The posterior portion of the capsule is much less roomy, and is attached about the articular margins of the femur and tibia. Both parts of the joint-capsule are adherent to the edges of the cartilaginous menisci interposed between the femur and tibia, and are continuous with the collateral ligaments of the joint.

It will be observed that the origins of the popliteus muscle and long extensor of the digits are within the capsule.

The *patellar ligament* (ligamentum patellæ) is a strong flattened band extending from the patella to the tuberosity of the tibia. A pad of fat is interposed between the ligament and the joint-capsule, and a small synovial bursa intervenes between the ligament and the smooth proximal part of the tibial tuberosity.

The patellar ligament is, strictly speaking, the tendon of insertion of the quadriceps muscle of the thigh, and the patella is a sesamoid bone developed therein.

The *medial collateral ligament* (ligamentum collaterale tibiale) extends from the condyle of the femur to just beyond the condyle of the tibia. In passing, the ligament is attached to the margin of the medial meniscus. The *lateral collateral ligament* (ligamentum collaterale fibulare) passes from the lateral condyle of the femur to the head of the fibula.

Dissection.—Open the joint by making a transverse incision through the capsule immediately proximal to the patella and a longitudinal incision along each side of this bone. The patella with the patellar ligament may then be turned downwards. Observe the synovial fringes in the interior of the joint, and the cartilaginous extensions of the patella.

Dissect away the posterior part of the capsule and examine the cruciate ligaments and the menisci of cartilage between the femur and the tibia.

The *anterior cruciate ligament* (ligamentum cruciatum anterius) passes obliquely from the anterior intercondyloid fossa of the tibia to the medial face of the lateral condyle of the femur. Not quite so strong as the anterior, the *posterior cruciate ligament* (ligamentum cruciatum posterius) runs from the popliteal notch of the tibia to the lateral surface of the medial condyle of the femur.

The poor adaptation of the femoral and tibial articular surfaces is partly compensated by the presence of two crescentic, cartilaginous pads, the *lateral* and *medial menisci* (meniscus lateralis : meniscus medialis), of which the lateral is somewhat the larger. The convex edge of each meniscus is thick ; whereas the concave edge, directed towards the intercondyloid eminence of the tibia, is thin. The convex border of the lateral meniscus is crossed obliquely by a groove for the reception of the tendon of origin of the popliteus muscle.

The proximal (femoral) surface of each meniscus is concave for the reception of a condyle of the femur, while the distal (tibial) surface is flattened.

Each meniscus is attached in front by ligamentous tissue to the anterior intercondyloid fossa of the tibia, and in addition there is a *transverse ligament* (lig. transversum genu) running from one meniscus to the other across the tibial attachment of the anterior cruciate ligament.

Behind, the medial meniscus is attached to the posterior intercondyloid fossa of the tibia. The lateral meniscus has two posterior attachments ; one to the tibia just beyond the articular margin and lateral to the popliteal notch ; the other by a strong band that crosses the posterior cruciate ligament obliquely to end on the medial condyle of the femur.

Dissection.—Now proceed to the examination of the joints between the tibia and fibula. All remains of the muscles will require to be cleaned away.

There are two joints between the tibia and the fibula: a proximal *tibio-fibular articulation* (articulatio tibiofibularis), and a distal *tibio-fibular syndesmosis* (syndesmosis tibiofibularis). Between these joints the *interosseous membrane of the leg* (membrana interossea cruris) unites the two bones. Very commonly the distal third or more of the tibia and fibula are joined together by bone.

The tibio-fibular articulation is surrounded by a *joint-capsule*.

The tibio-fibular syndesmosis is very strong and provided with an anterior and a posterior ligament that bind the malleolus of the fibula to the distal end of the tibia.

Dissection.—Remove all tendons, annular fascial bands, and muscles from the tarsus, metatarsus, and digits.

The Joints of the Pes (*Articulationes pedis*).—The *talo-crural joint* (articulatio talocruralis), formed by the two bones of the leg and the talus, is strong and provided with conspicuous ligaments. A *joint-capsule* is attached to the articular margins of the tibia, fibula, and talus. The *deltoid ligament* (ligamentum deltoideum) arises from the medial malleolus, and, by diverging bundles, passes to the central bone (scaphoid), talus, and sustentaculum tali of the calcaneus. Laterally there are three ligaments running from the end of the fibula to the talus and calcaneus. The *posterior talo-fibular ligament* (ligamentum talofibulare posterius), the most proximal of the three, joins the lateral aspect of the trochlea of the talus. The *calcaneo-fibular ligament* (ligamentum calcaneo-fibulare) is the strongest and best defined member of the group, and finds attachment to the lateral surface of the calcaneus. The *anterior talo-fibular ligament* (ligamentum talofibulare anterius) is very rudimentary and attached to the neck of the talus.

Ligaments connected with the talus.—A number of ligaments, some of them feeble, hold the talus in position. A *posterior ligament* is rudimentary and placed at the most proximal point of contact of the talus and calcaneus. A very feeble *lateral ligament* unites the lateral surfaces of the two bones. A *medial ligament*, much stronger than the preceding, is partly covered by the deltoid ligament. It runs from the tubercle on the medial surface of the talus to the sustentaculum tali. A *dorsal tarsal ligament* joins the neck of the talus to the fourth tarsal (cuboid) and third metatarsal bones. A small *anterior ligament* lies in the depths of the groove between the talus and calcaneus.

Dissection.—Remove the talus. This is rendered difficult from the presence of a strong interosseous ligament.

The talo-calcanean *interosseous ligament* passes between the two bones, and is attached to the grooves between their articular facets.

Ligaments connected with the other tarsal bones.—Removal of the talus exposes both surfaces of the strong ligament that passes from the sustentaculum tali to the central bone (scaphoid) on the plantar aspect of the joint. Part of the cavity in which the head of the talus rests is formed by this ligament. A powerful ligament runs from the plantar surface of the calcaneus to the tubercle on the fourth tarsal bone and on to the tubercle at the proximal end of the fifth metatarsal bone. Partly under cover of, and much shorter than, the preceding is a band that joins the calcaneus to the fourth tarsal bone only.

A short dorsal ligament joins the fourth and central on the dorsal aspect of the joint between the two bones. The central and third tarsal bones are united by a small dorsal ligament, and a much stronger plantar ligament joins the central and first tarsal bones. The latter is continued to the first and second metatarsal bones.

Dissection.—Remove the calcaneus and the plantar ligaments connected therewith.

The dissection exposes a short ligament uniting the plantar aspects of the central and fourth tarsal bones.

The metatarsal bones are connected with the distal row of tarsal bones by dorsal, plantar, and interosseous ligaments. The dorsal ligaments are flattened bands of no great strength. The interosseous ligaments should be examined along with the interosseous tarsal ligaments.

Dissection.—Separate the remaining bones of the tarsus in order to demonstrate the interosseous ligaments.

One of the interosseous ligaments—the talo-calcanean—has already been studied. Others will now be found joining the central to the fourth, and the bones of the distal row to their neighbours.

Intermetatarsal joints.—Weak *dorsal* and *plantar ligaments* unite the bases of the metatarsal bones. The rigidity of the intermetatarsal joints depends upon strong *interosseous ligaments*.

Metatarso-phalangeal joints.—Each metatarso-phalangeal joint is formed by four bones; namely, the metatarsal bone, the first phalanx, and two sesamoid bones. The joint is enclosed by a *capsule* connected with the extensor tendons in front. On each side of the joint is a *collateral ligament* that joins the head of the metatarsal bone to the first phalanx and one of the sesamoid bones.

The sesamoid bones are firmly united to each other by a strong interosseous ligament, and are further attached to the proximal part of the first phalanx by ligaments on each side of the joint as well as on its plantar aspect.

Joints of the digits.—The joints between the first and second, and second and third phalanges are provided with capsules and collateral ligaments. In addition, the joint between the second and third phalanges has two *dorsal ligaments*, which spring from the sides of the proximal end of the second phalanx and are attached to the proximal part of the third phalanx.

Pelvis.—The pelvis is a cavity bounded by the sacrum and the two hip bones, and differing in its contents dependent upon the sex. It is convenient to suppose that the subject being dissected is a male. The contents of the female pelvis will be considered later.

The contents of the male pelvis may be tabulated as follows :—

| | | |
|-------------------------------------|---|--|
| Viscera . . . | { | Rectum. |
| | | Possibly a very small part of the prostate. |
| | | The pelvic part of the urethra. |
| | | Deferent ducts (terminal part). |
| Blood-vessels . . . | { | Hypogastric vessels and their branches. |
| | | Middle sacral vessels. |
| Lymph-glands and lymphatic vessels. | | |
| Nerves . . . | { | Pudendal nerve. |
| | | Obturator nerve. |
| | | Sacral plexus and its branches. |
| | | Pelvic part of the sympathetic nervous system. |

Before any dissection is effected, it is well to examine, as far as possible, the general disposition of the viscera and the arrangement of the peritoneum in the pelvis.

At the inlet to the cavity the urinary bladder and part of the colon will be encountered. The urinary bladder is pear-shaped with its narrow end directed towards the pelvis. When entirely empty the bladder is small in size and firm to the touch. When distended with urine it projects for a variable distance towards the umbilicus, and may be pushed more or less to one side by the neighbouring intestines.

The peritoneal covering of the bladder is reflected from the organ in the form of three sheets. One of these (*plica umbilicalis media*) is ventral in position, triangular in form, extensive and thin. The other two are lateral in position (*plicæ umbilicales laterales*) and are also triangular.

The two deferent ducts in their course from the abdominal ring of the inguinal canal lie dorsal to the neck, or narrow pelvic end, of the bladder. Each duct is contained in a fold of peritoneum, and the two ducts are united dorsal to the bladder by a triangular peritoneal fold with a free cranial base. Close to its termination each duct is crossed laterally by the ureter.

The peritoneal investment is more extensive on the dorsal aspect of the bladder—where it is reflected on to the termination of the colon—than it is ventral to this organ. The peritoneal pouch dorsal to the bladder is known as the *excavatio rectovesicalis*. About the pelvic inlet the peritoneum usually covers an accumulation of fat, on the removal of which the prostate is exposed.

Dissection.—Clean the muscles away from one hip bone. Liberate the root of the penis from the ischium. Cut along the symphysis of the ischia and pubes, and snip through the ilium immediately cranial to the acetabulum. This will isolate a piece of bone consisting of ischium, pubis, and part of the ilium. Remove this carefully. In doing so it will be necessary to cut through the origins of the levator ani, coccygeus and ischio-urethral muscles. Stumps of these should be left attached to the bone for examination at the proper time. Now clean the lateral surface of the pelvic organs, preserving the vessels and nerves and observing the arrangement of the peritoneum.

M. coccygeus.—The coccygeus is the most lateral member of a group of muscles contained within the pelvis. From their origin from the margin and medial aspect of the sciatic spine, the fibres of the muscle run towards the tail, diverging somewhat as they go, and are inserted into the transverse processes of the coccygeal vertebræ from the second to the fifth.

The Rectum (*Intestinum rectum*).—The last part of the large intestine is a short and approximately straight tube continuing the colon through the pelvis and terminating at the anus. Externally the tube is even, and shows the course of longitudinal muscle fibres. Suspended from the mid-dorsal line by a narrow mesentery (mesorectum) continuous with the mesocolon, the rectum has its dorsal surface covered by peritoneum to a point slightly behind the level of the acetabulum. The line of peritoneal reflection slopes obliquely across the lateral face of the tube in such a manner that the ventral surface has scarcely any peritoneal investment.

The terminal opening of the intestine, the *anus*, is surrounded by thick skin provided with a somewhat scanty supply of short fine hairs. Leading to the anus is the *pars analis recti*, the lining of which has been described as divisible into three zones: (1) The *zona cutanea* is continuous with the skin outside the anus, and shows on each side a small opening leading into a sac, from a hazel-nut to a walnut in size, known as the *para-anal sinus* (sinus par analis). The sinus lies between the external sphincter muscle of the anus and the longitudinal muscle of the rectum, and has a lining membrane furnished with glands that produce a thickish, strong-smelling secretion. (2) A narrow and indefinite *zona intermedia* separates the cutaneous zone from (3) the *zona columnaris*, in which there are folds of mucous membrane mainly longitudinal in direction.

M. levator ani.—The levator muscle of the anus of the dog is relatively broad but thin. Triangular in form, it lies over the lateral face of the rectum. Since it is medial to the coccygeus muscle, this has to be turned aside in order that the full extent of the levator may be exposed. The levator ani arises from the symphysis of the ischia and pubes, from the anterior border of the pubis, and from the medial surface of the ilium. Some of its fibres blend with the sphincter ani, and some end on the third and fourth vertebræ of the tail.

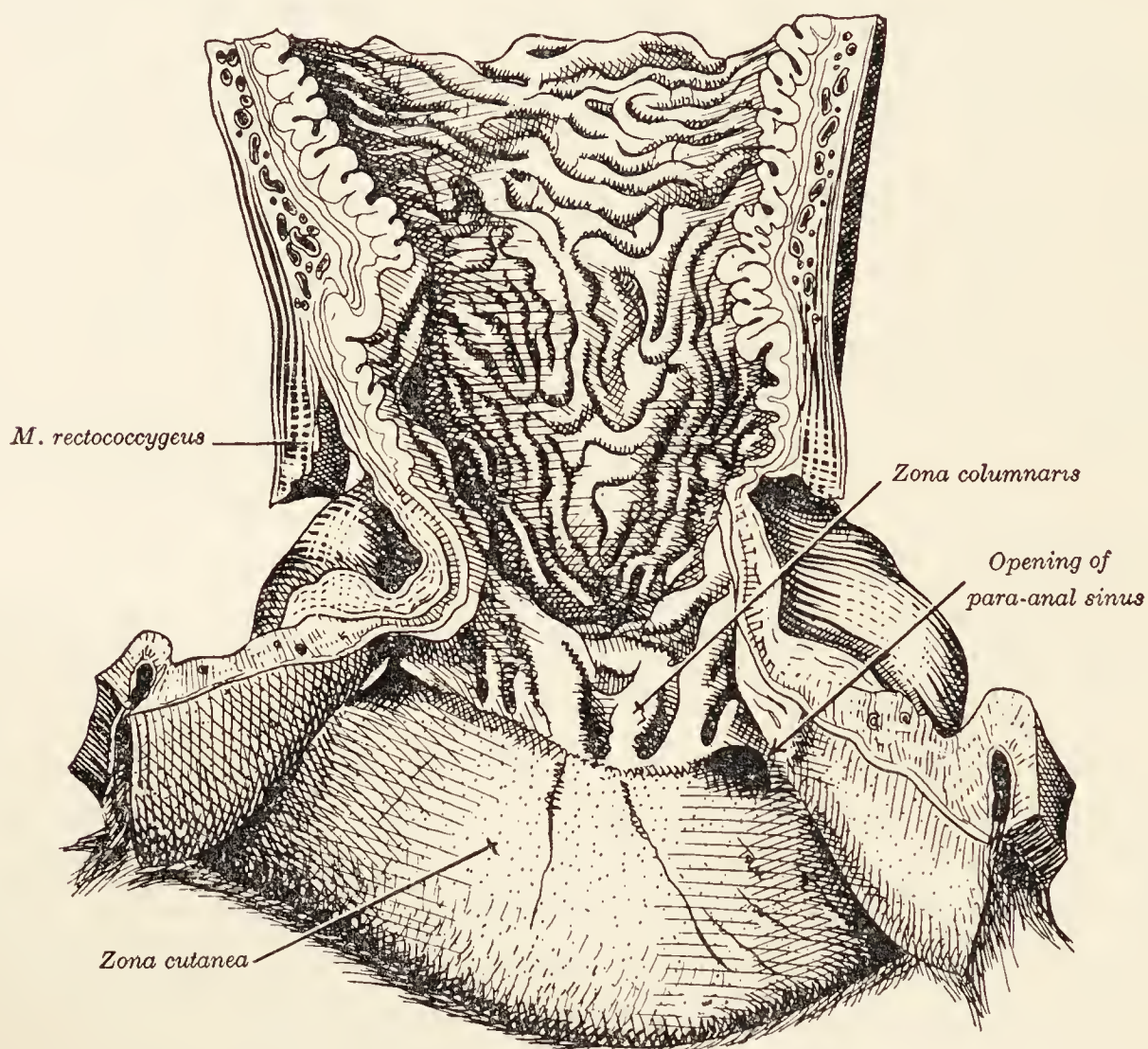

FIG. 46.—Interior of the anal part of the rectum.

The levator ani and coccygeus muscles of the two sides of the body together form a kind of pelvic diaphragm, pierced by the alimentary and urogenital canals.

M. sphincter ani externus.—The external sphincter surrounds the anus as a ring. Dorsally it is connected with the aponeurosis of the tail, while ventrally some of its fibres are attached to the bulbus urethræ.

M. sphincter ani internus.—The internal sphincter muscle is merely a thickening of the circular muscle of the rectum.

It should be noted here that the longitudinal muscular fibres of the rectum send a well-defined band (*m. rectococcygeus*) to the ventral aspect of the fifth coccygeal vertebra.

A pale band of muscular fibres, separated from its fellow

by the middle coccygeal vessels, arises from the bodies of the first and second (and possibly also the third) coccygeal vertebræ. Some of the fibres end, under cover of the sphincter ani, on the paranal sinus; while others are continued ventral to the anus to become the retractor muscle of the penis.

The Urinary Bladder (*Vesica urinaria*).—Although not a pelvic organ in the dog, it is convenient, because of its connections, to study the urinary bladder here rather than with the abdominal viscera. An ovoid sac with a strong muscular wall, the bladder is divided, for descriptive purposes, into a main portion or *body* (*corpus vesicæ*); a blunt cranial end, the *vertex* (*vertex vesicæ*); and a narrow pelvic extremity, the *neck* (*collum vesicæ*), continuous with the urethra.

Ventrally the bladder lies on the abdominal wall, the great omentum sometimes intervening. Dorsally it is in contact partly with the colon, partly with coils of the small intestine. Dorsal to the neck are the deferent ducts. On each side the bladder is in relation to the small intestine and the ureter.

Naturally the relations of the vertex of the bladder depend materially upon the amount of distension of the viscus. When the sac is moderately full it may touch the ileum. At all times the vertex is in contact with some part of the small intestine.

Dissection.—Open the bladder by making an incision along the mid-ventral line from the vertex to the neck.

The interior of the urinary bladder is lined by a mucous membrane of distinctly rugose character; but towards the neck the rugæ are usually less prominent than over the rest of the interior.

In the dorsal part of the neck the openings of the ureters will be found on slight elevations of the mucous membrane, and if a probe be passed along a ureter, its oblique passage through the wall of the bladder can be demonstrated. The term *trigone of the bladder* (*trigonum vesicæ*) is applied to that triangular area the angles of which are denoted by the openings of the ureters and urethra. Feeble ridges of mucous membrane mark the lateral boundaries of the trigone and converge towards the opening into the urethra where they join the urethral crest.

Structure of the bladder.—From a naked-eye examination it is evident that the wall of the urinary bladder is composed of the four layers customarily found in connection with hollow viscera of a like nature. A serous coat is derived from the peritoneum and covers all but very limited areas of the surface. A muscular tunic contains fibres running in different directions and arranged in rather ill-defined strata. The superficial stratum contains fibres mainly longitudinally disposed. A middle stratum

has circular, and a deep stratum oblique and longitudinal fibres. Oblique and circular fibres form a sphincter at the neck of the bladder.

A submucous tela unites the lining mucous membrane to the muscular tunic.

The Prostate (*Prostata*).—The prostate is a rounded, lobulated, yellowish mass that, for surgical reasons, it is important to note completely surrounds the neck of the bladder and the first part of the urethra. It is imperfectly divided into two lateral lobes by a shallow median longitudinal groove, and its surface is thinly covered by longitudinal muscular fibres continued from the

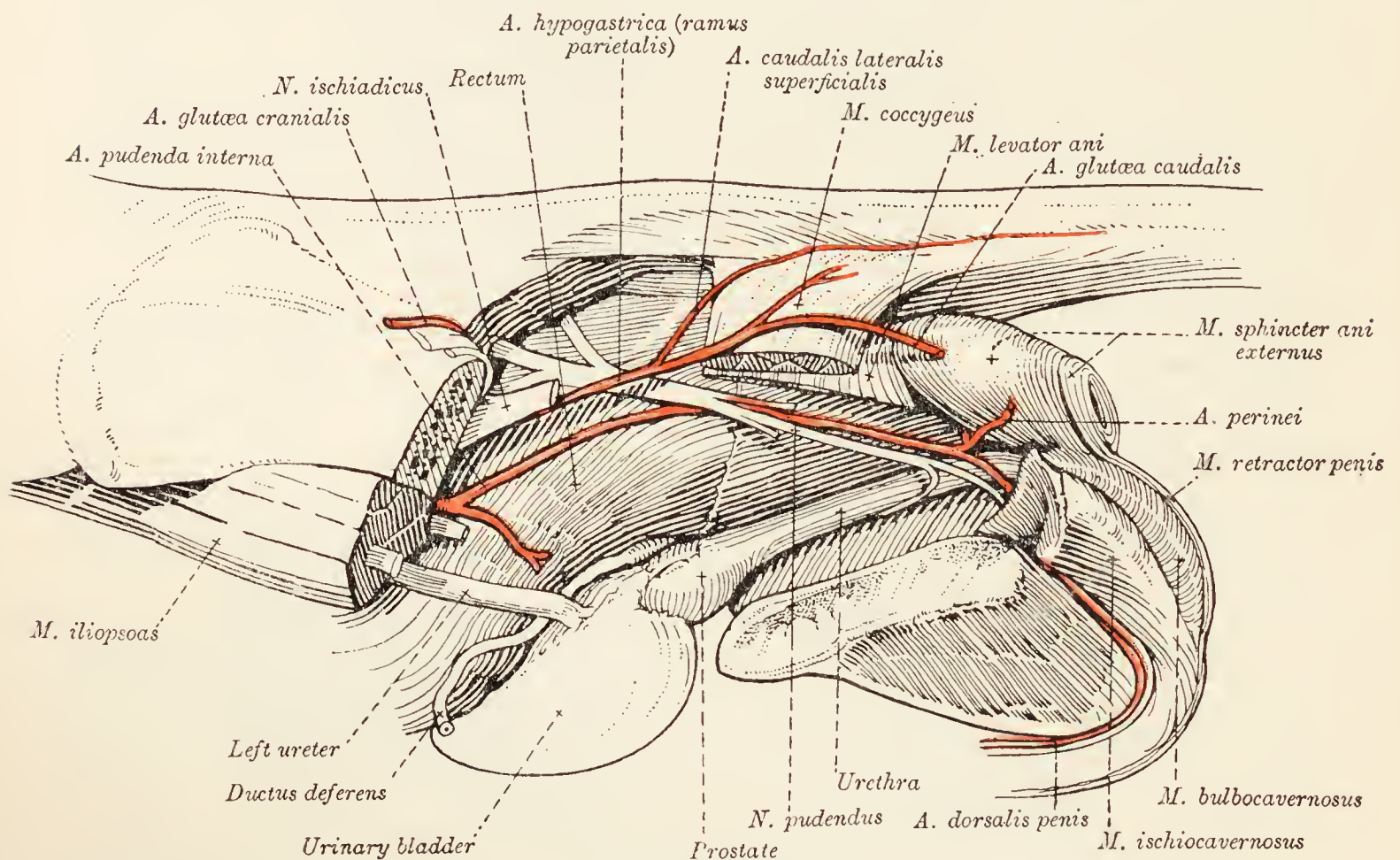

FIG. 47.—Dissection of the male pelvis.

bladder. Usually only a very small portion of the organ lies within the confines of the pelvis.

The two deferent ducts insinuate themselves close together between the prostate and the neck of the bladder.

The Urethra.—The male urethra is a tube concerned in the transmission of both urine and semen, and extends from the neck of the bladder to the free end of the penis. In the female it is much shorter and purely urinary in function.

The tube is divisible into a pelvic part (*pars pelvina*), extending to the neighbourhood of the sciatic arch, and an extra-pelvic or penile part. The first portion of the pelvic part is further distinguished as the *pars prostatica*, from the circumstance that it is surrounded by the prostate. The penile part (*pars cavernosa*) has already been examined in connection with the penis.

The pelvic part runs along the middle line immediately dorsal to the symphysis of the pelvis and ventral to the rectum. It is surrounded by the *urethral muscle* (m. urethralis) which consists, for the most part, of circular fibres. As the root of the penis is approached, however, longitudinal fibres are added, more particularly on the ventral aspect of the tube. A branch of the pudendal nerve destined for the prostate will be found passing along its ventral face.

If the urethra be opened by continuing the mid-ventral incision of the bladder backwards to the sciatic arch, it will be evident that the lumen of the prostatic part is narrower than the rest. On the dorsal wall of the prostatic part an elongated ridge, the *crista urethralis* and its highest point, the *colliculus seminalis*, will be noted; and on each side of the ridge the opening of the ductus deferens and the numerous openings of the ducts of the prostate should be found. The prostatic utricle (utriculus prostaticus)—the homologue of the uterus and vagina of the female—is very rudimentary in the dog, and it is usually impossible to find its opening into the urethra.

M. ischiocavernosus.—The ischio-cavernosus muscle is short and broad, and covers the crus penis. Its fibres arise from the dorsal aspect of the medial angle of the sciatic tuber, and are spread out over the expanded portion of the corpus cavernosum penis.

M. bulbocavernosus.—The bulbo-cavernosus muscle of the dog is well developed and consists mainly of transverse fibres covering the bulbus urethræ.

M. retractor penis.—The long, pale retractor of the penis runs along the urethral surface of the penis towards the glans. Though, at first glance, it seems to be continuous with the most posterior part of the sphincter ani, dissection will reveal its connection with muscular bands that have already been found to arise from the first and second coccygeal vertebræ.

M. ischiourethralis.—The ischio-urethral muscle is small, and springs from the dorsal aspect of the medial angle of the sciatic tuber. The fibres of the muscle pass to the symphysis of the ischium and are inserted into a fibrous ring through which pass the dorsal veins of the penis.¹

M. urethralis.—As has already been mentioned, the pelvic portion of the urethra is surrounded by a circular muscle, which can now be demonstrated as continuous with the bulbo-cavernosus muscle.

A. hypogastrica.—One of the terminal branches of the abdominal aorta, the hypogastric artery pursues an oblique caudo-lateral course across the brim of the pelvis. Between it and the

¹ This muscle is consequently sometimes named *m. compressor venæ dorsalis penis*.

middle sacral artery is a group of lymph-glands. Scarcely has the hypogastric artery reached the pelvic cavity than it divides into two parts, which may be called, from their distribution, the one visceral, the other parietal.

The artery crosses the ventral aspect of the common iliac vein obliquely. The ilio-psoas muscle lies lateral to it, and ventrally it is separated from the terminal part of the colon by peritoneum only.

A. pudenda interna.—The visceral part (*pars visceralis*) of the hypogastric artery consists solely of the internal pudendal artery, which travels at first alongside the rectum—from which it is separated by peritoneum—then across the lateral face of the coccygeus and levator ani muscles within the sciatic spine to bend round the sciatic arch, and, finally, to be continued as the dorsal artery of the penis.

The following are the branches of the internal pudendal artery: (1) The *umbilical artery* (*a. umbilicalis*); (2) the *caudal hæmorrhoidal artery* (*a. hæmorrhoidalis caudalis*) for the supply of the rectum and the region of the anus; (3) the *perineal artery* (*a. perinei*), a small branch ending in the perineum; (4) arteries to the penis: (*a*) the *dorsal artery of the penis* (*a. dorsalis penis*) follows the dorsal vein and nerve along the dorsum of the penis to the glans; (*b*) the *deep artery of the penis* (*a. profunda penis*) enters the corpus cavernosum penis; (*c*) the *artery of the urethral bulb* (*a. bulbi urethræ*)—the largest of the three—sinks into the corpus cavernosum urethræ.

The umbilical artery may arise from the main trunk of the hypogastric instead of from its *pars visceralis*. Whatever its origin, it proceeds towards the neck of the bladder in the lateral peritoneal fold connected with this viscus, and supplies the *cranial vesical artery* (*a. vesicalis cranialis*) to the bladder and prostate. A small branch, the *a. deferentialis*, follows the deferent duct for some distance.

The parietal part (*pars parietalis*) of the hypogastric artery is larger than the visceral division of this vessel, and passes along the wall of the pelvis at a more dorsal level. Crossing first the medial face of the ilium and then the medial face of the piriformis and superficial gluteal muscles, it ends as the caudal gluteal artery previously examined in connection with the other deep gluteal structures.

The vessels arising from the parietal part of the hypogastric artery are the following: (1) The *ilio-lumbar artery* (*a. ilio-lumbalis*) arises close to the origin of the *pars parietalis*, or even from the main stem of the hypogastric artery itself, and is expended in the psoas minor, ilio-psoas, sartorius, tensor fasciæ latae and middle gluteal muscles; (2) arising at the

anterior border of the piriformis muscle, the *cranial gluteal artery* (a. glutæa cranialis) passes into the gluteal region along with the sciatic nerve; (3) branches (rami musculares) are contributed to the internal obturator, levator ani, coccygeus and piriformis muscles; (4) the *superficial lateral artery of the tail* (a. caudæ lateralis superficialis) passes into the tail, where it lies under the skin in the groove between the dorsal and ventral sacro-coccygeal muscles; and (5) the *caudal gluteal artery* (a. glutæa caudalis), virtually the continuation of this part of the hypogastric.

V. hypogastrica.—The hypogastric vein differs from the artery of the same name in not having distinct parietal and visceral parts. It has two main tributaries, viz. the caudal gluteal vein and a common vessel formed by the union of veins from the penis (dorsal and deep), the perineal vein, and the caudal hæmorrhoidal vein.

The hypogastric vein thus formed lies lateral to, and between, the parietal and visceral parts of the artery. Its collateral tributaries are the cranial gluteal (often double), cranial vesical and ilio-lumbar veins corresponding to the arteries with the same names.

N. pudendus.—The pudendal nerve is formed by roots from the first, second, and third sacral nerves. These join medial to the hypogastric vessels, and the nerve so produced accompanies the visceral part of the artery (internal pudendal artery). There is a close connection between the pudendal and posterior cutaneous femoral nerves.

From the pudendal nerve the following branches take origin: (1) A branch running vertically in a ventral direction from the parent nerve close to its commencement, and supplying the urethra, prostate, and urinary bladder; (2) *middle hæmorrhoidal nerve* (n. hæmorrhoidalis medius); (3) *perineal nerve* (n. perinei); (4) *dorsal nerve of the penis* (n. dorsalis penis). The three last mentioned follow the arteries of the same name. From the dorsal nerve of the penis springs a twig, already noted, that follows the ventral face of the pelvic urethra to the prostate.

Dissection.—Remove the pelvic organs. Cut open the rectum longitudinally and observe the transverse folds of mucous membrane, which become longitudinal as the anus is approached. The lumen of the tube will be noted as greater than that of the colon. Cut open the para-anal sinus.

Clear away the fat from the pelvic wall that is yet intact. By removal of the levator ani muscle, the internal obturator muscle will be exposed.

Determine the constitution and branches of the lumbo-sacral plexus.

M. obturator internus.—The internal obturator muscle is thin, and lies on the inner face of the ventral wall of the pelvis over the obturator foramen. Its origin is from the pubis and ischium

where they form the margin of the foramen. The muscular fibres converge to a flat tendon that lies upon the gemelli muscles and is attached to the femur within the trochanteric fossa. A synovial bursa lies between the tendon and the lesser sciatic notch of the ischium.

Nn. lumbales : nn. sacrales.—The ventral branches of seven lumbar and three sacral spinal nerves form a plexus that is simple at the beginning of the lumbar region, but becomes increasingly complicated towards the sacral region. The constitution of the nerves arising from the lumbo-sacral plexus (plexus lumbosacralis) may be summarised in this place.

N. iliohypogastricus cranialis is formed by the first lumbar nerve.

N. iliohypogastricus caudalis is derived from the second lumbar nerve (with occasionally a slender contribution from the third).

N. ilioinguinalis consists mainly of fibres derived from the third lumbar nerve, but has sometimes a reinforcement from the second lumbar.

N. genitofemoralis generally contains fibres from the third and fourth lumbar nerves, but sometimes those from the fourth are absent.

N. cutaneus femoris lateralis is mainly formed by the fourth lumbar nerve, but it also receives a branch from the third.

N. femoralis is constituted by the union of roots from the fourth, fifth and sixth lumbar nerves.

N. obturatorius results from the conjunction of three roots : namely, from the fourth, fifth, and sixth lumbar nerves.

N. ischiadicus is formed by the fusion of large roots from the sixth and seventh lumbar nerves, and smaller roots from the first and second sacral nerves.

N. glutæus cranialis receives its fibres from the sixth and seventh lumbar and first sacral nerves.

N. glutæus caudalis contains fibres contributed by the first and second sacral nerves.

N. pudendus has roots from the first, second, and third sacral nerves.

N. cutaneus femoris posterior is formed by fibres from the seventh lumbar and first sacral nerves, with a possible addition from the sixth lumbar.

N. hæmorrhoidalis caudalis is composed of fibres derived from the first, second, and third sacral nerves.

With the exception of the obturator and caudal hæmorrhoidal nerves, all the above have already been examined.

N. obturatorius.—The obturator nerve is of considerable size, and is formed by roots that join medial to the ilio-psoas muscle.

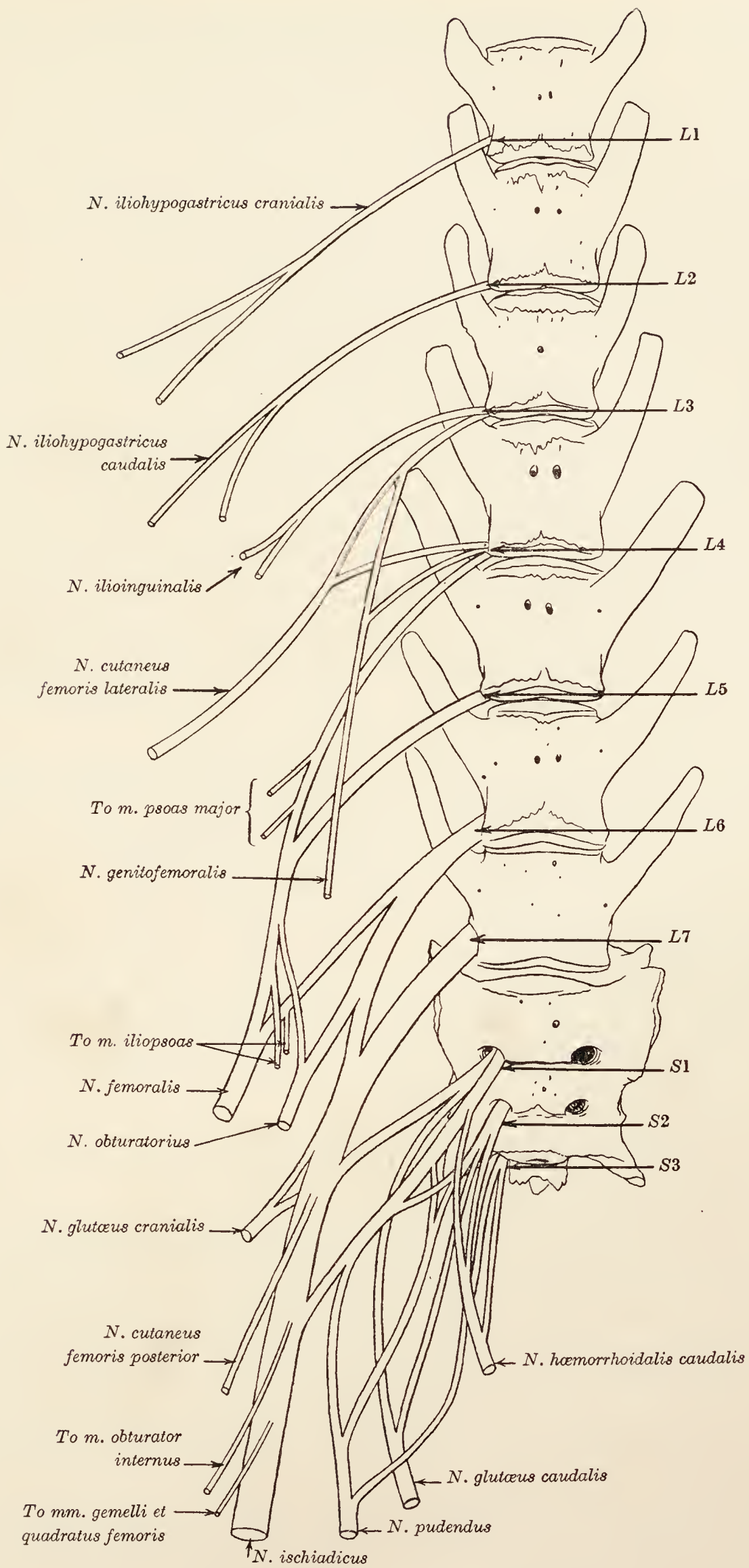

FIG. 48.—Diagram of the lumbo-sacral plexus.

The nerve crosses the medial surface of the ilium and enters the obturator foramen by insinuating itself between the pubis and the internal obturator muscle. While traversing the foramen it furnishes branches to the external obturator muscle. Entering the thigh, the obturator nerve lies between the pectineus and adductor muscles.

N. hæmorrhoidalis caudalis.—The caudal hæmorrhoidal nerve supplies branches to the bladder and rectum.

A. sacralis media.—The middle sacral artery arises from the end of the aorta in the angle formed by the two hypogastric arteries, and runs along the mid-ventral line of the sacrum into the tail.

Abdominal and Pelvic Part of the Sympathetic System.—The sympathetic nerve-cord, continued from the thorax into the abdomen and onwards into the pelvis, links together a chain of seven lumbar ganglia that will be found deep down in the narrow chink between the two psoas minor muscles. The ganglia have the usual communications with the spinal nerves, and filaments arising from them take part in the formation of an aortic plexus.

The various plexuses and ganglia in connection with the abdominal viscera have already been examined.

After the formation of the seventh lumbar ganglion, the cord becomes markedly thinner. The sacral part is feebly developed and runs along the ventral surface of the sacrum immediately dorso-lateral to the middle sacral artery and vein. One or two small ganglia are present.

The Female Pelvis.—The examination of the female pelvis follows the same lines as those laid down for the pelvis of the male. The first thing to be done is to make a general examination of the disposition of the pelvic organs so far as is possible before any dissection is carried out.

The pelvic inlet is occupied by the urinary bladder, the vagina, and a part of the colon.

As in the male, the peritoneum is reflected from the ventral and lateral aspects of the urinary bladder to the abdominal wall in the form of three membranous sheets. In the female, the peritoneum associated with the bladder does not extend into the pelvis but is reflected ventrally and laterally on to the abdominal wall about the brim of the pelvic inlet. From the dorsal side of the neck of the bladder peritoneum is continued to the vagina.

The vagina occupies a position dorsal to the bladder and ventral to the termination of the colon. Lateral folds of peritoneum—continuations of the broad ligament of the uterus—connect the vagina with the wall of the cavity. Dorsally the peritoneum is carried back for some distance into a pouch (the recto-uterine

excavation) that intervenes between the vagina and the colon, and in which the colon hangs by a short mesentery.

Dissection.—Proceed as in the dissection of the male pelvis.

The Rectum.—The description as given for the male rectum applies also to the female. Ventrally, the rectum is related to the vagina and vestibule.

The levator ani, and external and internal sphincter muscles, as well as the longitudinal muscular fibres of the rectum, have the same general disposition as in the male.

The Urinary Bladder.—The description of the bladder as given in connection with the male pelvis applies here, with the difference that there are no deferent ducts or prostate related with the neck, and the dorsal surface is in contact with the vagina. The presence of longitudinal muscular fibres continued from the neck of the bladder to the wall of the vestibule should be noted.

Dissection.—Open the bladder and urethra by making an incision along the mid-ventral line.

The Urethra.—The female urethra is much shorter than the corresponding canal of the male, and is purely urinary in function. Ventral to the vagina in position, it opens into the vestibule just beyond the margin of the ischium.

Female Genital Organs.—The reproductive organs of the female consist of the two ovaries with their associated uterine tubes, the uterus, the vagina, the vestibule, and the external genital parts. Of these, the ovaries, uterine tubes, and uterus are abdominal in position. The ovaries and uterine tubes have been described earlier.

The *uterus* consists of two long, tubular, divergent *cornua* (*cornua uteri*) and a short *body* (*corpus uteri*). The *cornua* are suspended in the sublumbar region by duplicatures of peritoneum known as the *broad ligaments* of the uterus (*ligamenta lata uteri*), and are connected with the cranial end, or *fundus uteri*, of the body. The pelvic extremity of the body is called the *neck* (*cervix uteri*) and is in continuity with the vagina.

If the *cornua* are opened by a longitudinal incision, the longitudinally folded character of the mucous membrane lining the interior will be revealed. The cavity of the body of the uterus is small, and the part joining the vagina is much constricted to form the *canal of the cervix* (*canalis cervicis uteri*). The canal opens, on the one hand, into the body of the uterus by means of the *internal orifice* of the uterus (*orificium internum uteri*); while, on the other hand, it communicates with the vaginal cavity by the *external orifice* of the uterus (*orificium externum uteri*).

The *vagina* is a long tube extending from the neck of the uterus to just beyond the margin of the ischium, where it is continuous with the vestibule.

The interior should be exposed by making a longitudinal incision in the mid-ventral line. When this has been done, there will be no difficulty in determining the extent of the vagina, for its conspicuous longitudinal folds of mucous membrane cease abruptly at the junction of the vagina and the vestibule.

The projection of the *vaginal portion* (portio vaginalis) of the cervix of the uterus into the vaginal cavity should be noticed.

The *vestibule* (vestibulum vaginæ) is a short tube with a comparatively smooth interior. Just about the point of junction

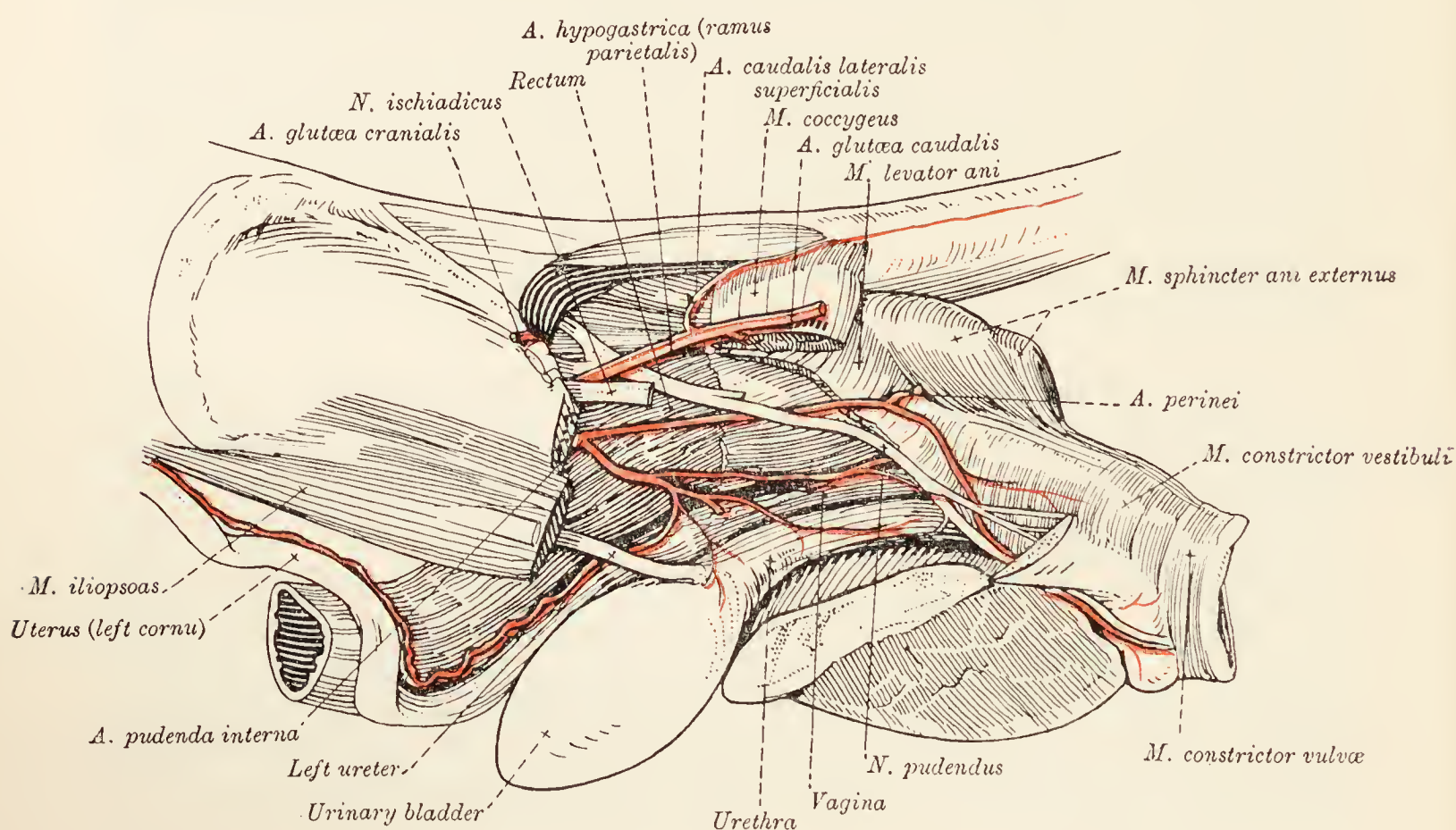

FIG. 49.—Dissection of the female pelvis.

of the vagina and vestibule, the ventral wall of the latter is pierced by the *external opening of the urethra* (orificium urethræ externum).

The external opening of the genital canal or *vulva* is in the form of a vertical slit with a blunt dorsal and a sharp ventral commissure. The margins of the opening are formed by prominent, rounded *labia pudendi*.

Immediately within the ventral commissure is the *clitoris*, the homologue of the male penis, but with the difference that it contains no part of the urethra. The glans of the clitoris is lodged in a large *fossa clitoridis*.

A constrictor muscle (m. constrictor vestibuli) surrounds the vestibule and is joined by a band of fibres continuous with most of the deeper (more anterior) part of the sphincter ani. A much weaker constrictor of the vulva (m. constrictor vulvæ) is similarly

connected with some of the fibres of the posterior part of the anal sphincter. The two constrictors correspond to the bulbo-cavernous muscle of the male.

Removal of the constrictor muscles exposes, on each side, an elongated mass of erectile tissue, the *vestibular bulb* (bulbus vestibuli). The two bulbs are united dorsally, and ventrally are connected with the erectile body of the clitoris (corpus cavernosum clitoridis). The vestibular bulbs correspond to the bulb of the urethra of the male, and each is supplied by a large terminal branch of the internal pudendal artery.

A. hypogastrica.—The hypogastric artery has the same origin and the same general disposition as has the corresponding vessel of the male. Naturally, however, there are certain differences dependent upon the differences in the organs of the two sexes.

From the visceral part (the internal pudendal artery) springs a large branch from which the uterine and the cranial and caudal vesical arteries arise. The *uterine artery* (a. uterina) follows the body and cornua of the uterus and anastomoses with the ovarian artery. The *cranial vesical artery* (a. vesicalis cranialis) supplies the bladder mainly, but in addition sends twigs to the vagina. The *caudal vesical artery* (a. vesicalis caudalis) is mainly concerned in the nourishment of the vagina and the vestibule. A caudal hæmorrhoidal artery is furnished for the rectum, and terminal branches are concerned in the supply of blood to the vestibule, vulva, and clitoris.

The parietal part of the hypogastric artery comports itself as in the male.

The rest of the dissection of the female pelvis proceeds on the lines given for the male.

Dissection.—Remove the skin from the side of the neck, shoulder, and trunk. Preserve the cutaneous nerves, the largest of which are derived from the second, third, and fourth cervical spinal nerves.

M. cutaneus.—On the removal of the skin from the neck, thorax, and abdomen, a muscular sheet, the cutaneous muscle is revealed. This is divisible into two parts: (1) the cutaneous muscle of the face and neck, and (2) the cutaneous muscle of the thorax and abdomen.

(1) *M. cutaneus faciei et colli.*—In the neck the cutaneous muscle is arranged in two strata, the deeper of which consists of transverse fibres and extends from the manubrium sterni to the larynx. The superficial stratum contains fibres that run obliquely ventrally and towards the head, and is continued to the face. In the face itself there is a third, still deeper layer confined to the region of the chin, where it forms the *submental muscle*.

(2) *M. cutaneus abdominis et pectoris*.—Covering the whole of the lateral aspect of the abdomen and thorax behind the scapula is an extensive sheet of fibres running cranio-ventrally and converging upon the axilla, where a tendon connects the cutaneous with the deep pectoral muscle.

Two muscles, the brachio-cephalic and the sterno-cephalic, more or less blended, together form a muscular sheet of no great thickness covering the lateral and ventral aspects of the neck.

M. brachiocephalicus.—The brachio-cephalic muscle is divisible into two parts, cleido-cervical and cleido-mastoid, joined together in the region of the shoulder-joint and continued to the arm as a single muscle. The place of union of the two parts is marked by a transverse tendinous line, with which the vestige of the clavicle is associated.

The *cleido-cervical muscle* is attached to the occipital bone and the cranial half of the ligamentum nuchæ.

The *cleido-mastoid muscle*, covered by the sterno-cephalic muscle, is connected with the mastoid part of the temporal bone.

It will be noted that the cleido-cervical and sterno-cephalic muscles in the lateral and dorsal parts of the neck are in the same plane and practically parts of a continuous thin muscular sheet; whereas the cleido-mastoid muscle is much thicker and in a deeper plane.

The common (posterior) part of the brachio-cephalic muscle is inserted into the crista tuberculi majoris of the humerus.

M. sternocephalicus.—The sterno-cephalic muscle arises from the manubrium of the sternum, and is inserted into the mastoid part of the temporal bone.

N. cervicalis secundus.—The ventral branch of the second cervical nerve becomes superficial between the sterno-cephalic and cleido-mastoid muscles near the wing of the atlas, and immediately divides into two branches. (1) The *great auricular nerve* (n. auricularis magnus) crosses the surface of the sterno-cephalic muscle on its way to the parotid region and the ear. (2) The *cutaneous nerve of the neck* (n. cutaneus colli) ramifies over the region of the larynx and sends a branch into the space between the two halves of the mandible. It is connected with the ramus colli of the seventh cerebral nerve.

M. trapezius.—The trapezius muscle forms a thin irregularly triangular sheet over the scapular region, and consists of two parts—cervical and thoracic.

The *cervical trapezius* arises from the ligamentum nuchæ caudal to the attachment of the cleido-cervical muscle. It is also attached to the spinous processes of the first two, three or four thoracic vertebræ. The fibres of the muscle run in a caudal and ventral direction to be inserted into the spine of the scapula.

The *thoracic trapezius* consists of fibres that run in a cranial and ventral direction. Their origin is from the spinous processes of the thoracic vertebræ from the third or fourth to

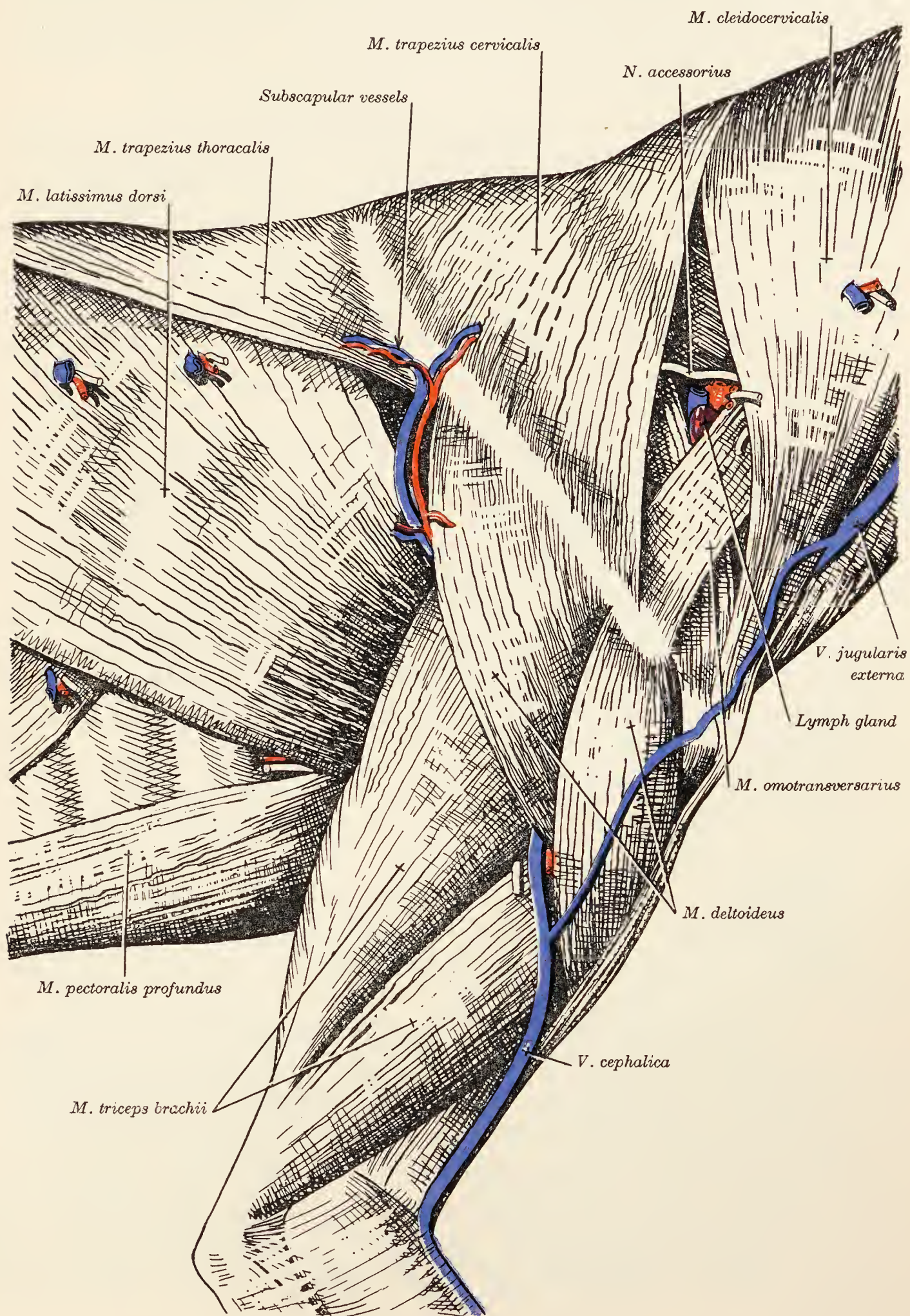

FIG. 50.—Superficial dissection of the shoulder and arm.

the ninth or tenth, and also from the lumbo-dorsal fascia. The insertion of the muscle is to the dorsal third or so of the spine of the scapula.

Dissection.—Cut through the trapezius and cleido-cervical muscles close to their dorsal attachments, and turn them downwards. In doing so, note the presence of lymph-glands (*lymphoglandulæ cervicales profundæ*) between the two muscles and under cover of the cleido-cervical and omo-transverse muscles. In the same neighbourhood, the superficial cervical branches of the transverse scapular vessels and the accessory nerve are to be found. The muscles exposed are the three rhomboids, the omo-transverse and the latissimus dorsi.

M. rhomboideus cervicalis.—The cervical rhomboid takes origin from the ligamentum nuchæ as far towards the head as a level with the second or third cervical vertebra, and from the spinous processes of the first two or three thoracic vertebræ. It is inserted into the medial face of the cranial angle of the scapula.

M. rhomboideus capitis.—This might reasonably be described as a part of the cervical rhomboid, since the two blend towards a common insertion. The muscle consists of a thin strip arising from the occipital bone.

M. rhomboideus thoracalis.—The thoracic rhomboid is a very much shorter and feebler muscle than the cervical rhomboid. It arises from the spinous processes of the fourth to the sixth or seventh thoracic vertebræ, and is attached to the scapula immediately caudal to the insertion of the cervical rhomboid.

M. omotransversarius.—The omo-transverse is a band-like muscle running from the wing of the atlas to the distal part of the spine of the scapula and the fascia over the deltoid.

M. latissimus dorsi.—The latissimus dorsi muscle has already been partly exposed in the dissection of the ventral aspect of the thorax and the axilla, and its insertion into the crista tuberculi minoris of the humerus has been examined. At the present stage of the dissection the origin of the muscle by a tendinous expanse from the lumbo-dorsal fascia, by means of which it is connected with the last seven thoracic and all the lumbar vertebræ, is to be examined. It will be found further that there is a fleshy origin from the last two ribs.

N. accessorius.—The accessory or eleventh cerebral nerve passes towards the shoulder ventral to the wing of the atlas, under cover of the brachio-cephalic muscle and between this and the omo-transverse. It then lies between the cervical part of the trapezius and the cervical part of the ventral serratus and supra-spinous muscles, and finally disappears into the substance of the thoracic part of the trapezius. While passing down the neck the accessory is connected with cervical nerves from the second to the fifth.

Dissection.—Reflect the omo-transverse muscle.

M. serratus ventralis.—During the dissection of the wall of the chest the thoracic part of the ventral serratus muscle was examined. The cervical portion of the muscle, arising from the

transverse processes of the third, fourth, fifth, sixth, and seventh cervical vertebræ, is now exposed.

M. scalenus.—The attachment of the scalenus muscle to the last four or five cervical transverse processes may also now be examined.

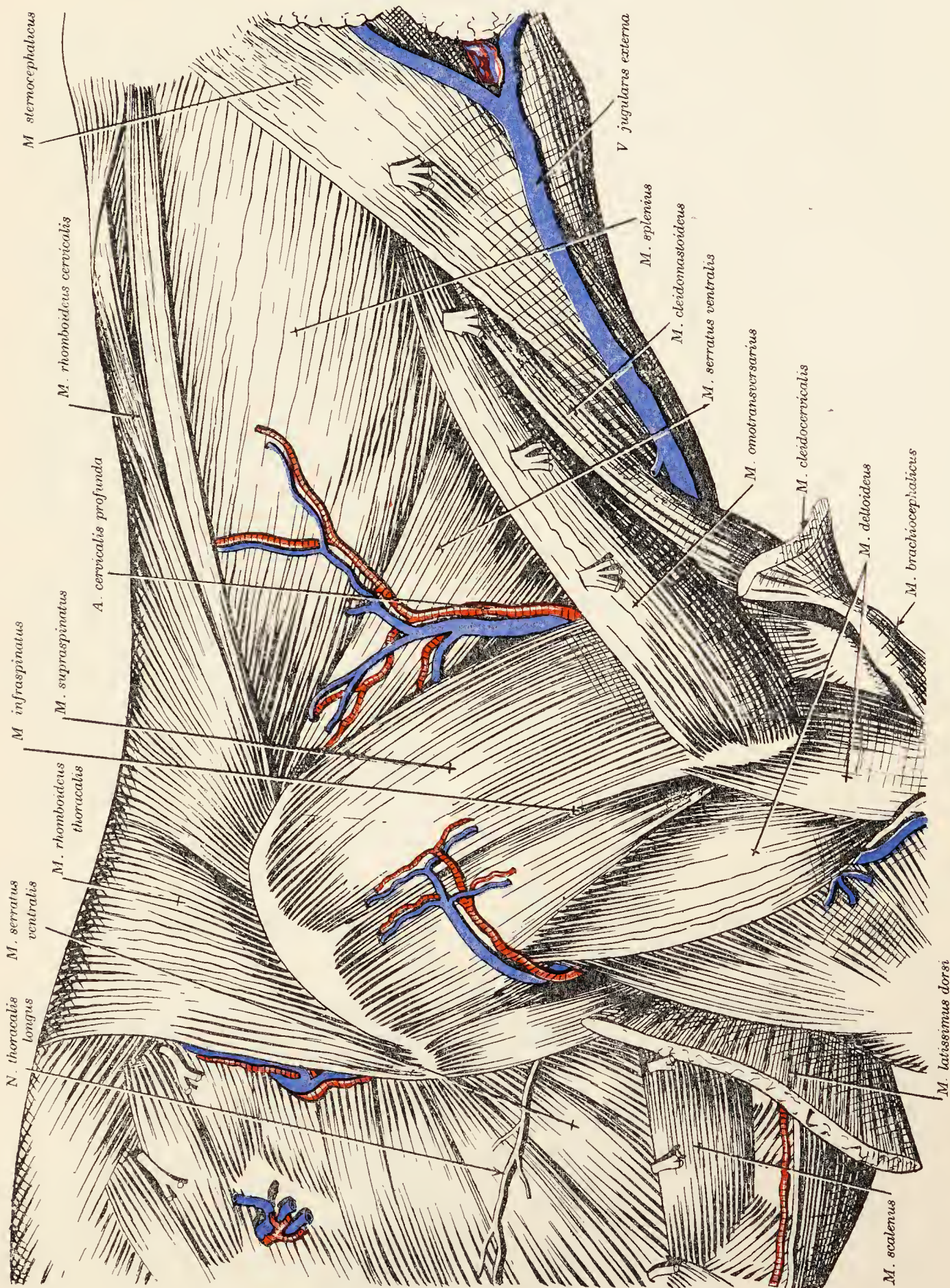

FIG. 51.—Dissection of the shoulder and neck.

Dissection.—After noting the presence of a small communicating vein from the cephalic to the jugular on the surface of the brachio-cephalic muscle, the limb may be removed by cutting through the brachio-cephalic, rhomboid, latissimus dorsi, and ventral serratus muscles. The muscles, nerves, and vessels on the deep face of the scapula and arm should then be cleaned.

M. subscapularis.—The subscapular muscle is broad and fan-shaped and occupies the whole of the subscapular fossa of the scapula. Its fibres are separated into five or more portions by tendinous bands that converge towards the shoulder-joint. The origin of the muscle is from the subscapular fossa, and its insertion is into the tuberculum minus of the humerus.

M. teres major.—A powerful muscle placed immediately behind the foregoing, the origin of the teres major is from the caudal border of the scapula, the angle separating the caudal and vertebral borders of this bone, and the subscapular muscle. The insertion of the muscle is in common with that of the latissimus dorsi to the crista tuberculi minoris of the humerus.

M. biceps brachii.—The biceps muscle runs parallel and medial to the humerus. Arising from the coracoid process of the scapula, the strong tendon of origin is bound down in the inter-tubercular sulcus of the humerus by a transverse band of fascia and is surrounded by a synovial prolongation from the shoulder-joint.

The tendon of insertion of the biceps is double. The stronger part is attached to the tuberosity of the ulna; the weaker to the tuberosity of the radius.

M. coracobrachialis.—This is a small muscle lying in a depression bounded by the subscapular, teres major, and biceps muscles. It arises from the coracoid process by a long, narrow, flattened tendon that crosses the insertion of the subscapular muscle; and its insertion is into the crista tuberculi minoris, lateral to the common tendon of the teres major and latissimus dorsi muscles.

M. tensor fasciæ antibrachii.—The thin tensor of the fascia of the forearm lies mainly lateral to the latissimus dorsi from which it takes origin.

The fibres of the muscle end on the olecranon of the ulna and in the fascia of the forearm.

M. triceps brachii.—The triangular gap between the scapula, humerus, and olecranon of the ulna is occupied by the powerful triceps muscle. Two of the heads—caput longum and caput mediale—can be dissected at this stage. The rest of the muscle must be left until the lateral aspect of the arm is examined.

Caput longum.—The cleaning of the long head is facilitated by the reflection of the tensor fasciæ antibrachii. This head of the triceps is a thick, triangular muscle, springing from the distal two-thirds of the caudal border of the scapula, and ending in a strong tendon inserted into the olecranon.

Caput mediale.—Superficially the medial head of the triceps appears as an elongated muscle between the long head and the biceps, but a considerable amount of the muscle is hidden beneath the long head. Its origin is by two fleshy bands, one from the

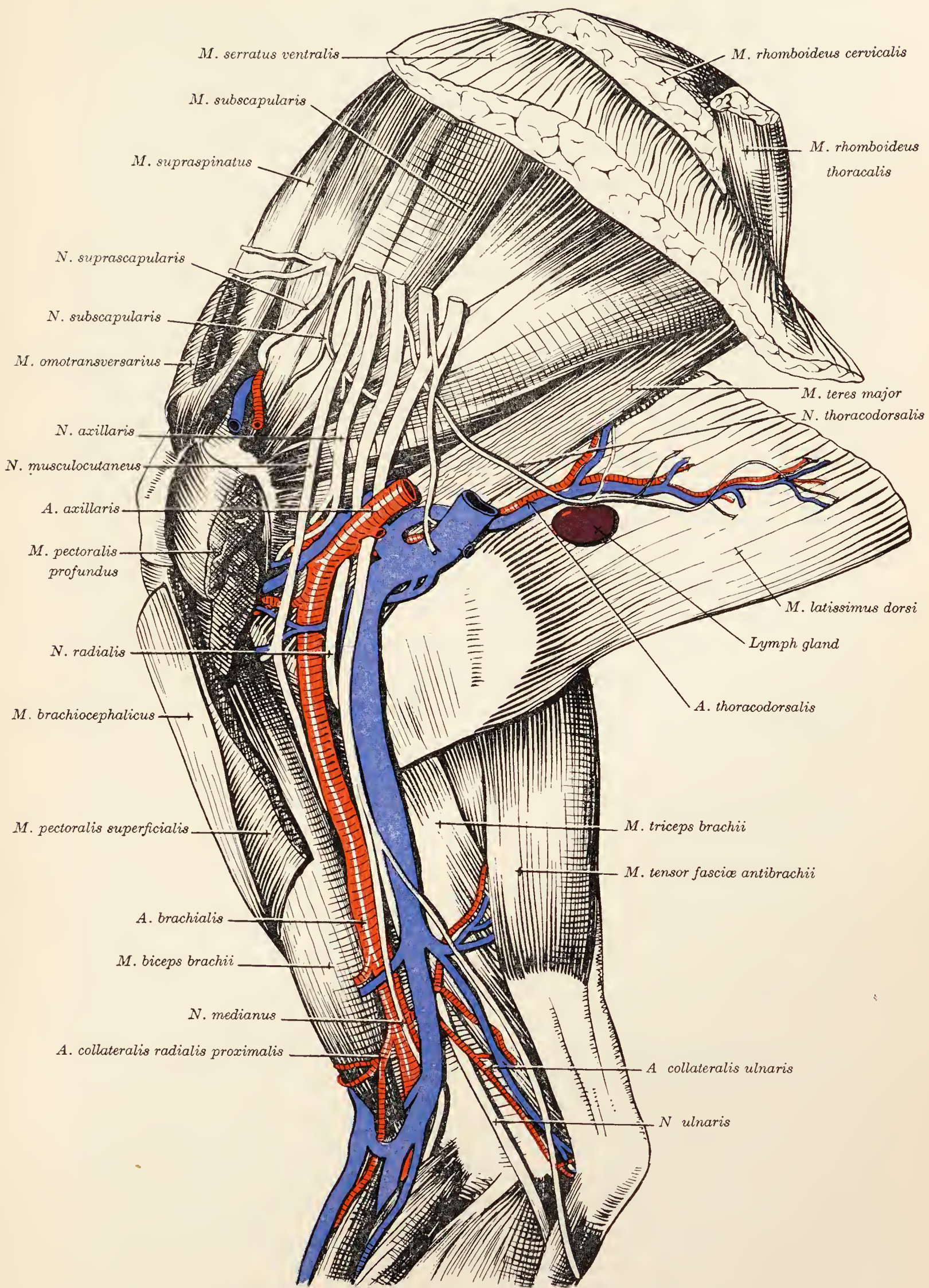

FIG. 52.—Dissection of the medial aspect of the shoulder and arm.

crista tuberculi minoris and the other (often designated *caput accessorium*) from the neck of the humerus. A common tendon attaches the long and medial heads to the olecranon of the ulna, a synovial bursa intervening between the tendon and the bone.

N. suprascapularis.—The large suprascapular nerve disappears into the interval between the anterior border of the subscapularis muscle and the supraspinatus. After crossing the cranial border of the scapula, it contributes branches to the supraspinous, infraspinous, teres minor, and deltoid muscles.

Nn. subscapulares.—The subscapular nerves are small in size and three or four in number. They terminate in the subscapular and teres major muscles.

N. axillaris.—The axillary nerve is of large size, and enters the triangular space circumscribed by the subscapular, teres major, and coraco-brachial muscles. Then, passing between the long and medial heads of the triceps, it reaches the lateral aspect of the shoulder. Its branches supply the deltoid, teres major and teres minor muscles,¹ and furnish a cutaneous nerve (*n. cutaneus brachii lateralis*).

N. musculocutaneus.—The musculo-cutaneous nerve passes distalwards between the axillary artery and the coraco-brachial muscle, and then accompanies the brachial artery, lying anterior to the vessel. The terminal part of the nerve runs between the radius and the biceps. Branches are given to the biceps, coraco-brachial, and brachial muscles.

In the distal third of the arm a communicating branch joins the median nerve, and a short distance distal to this the *n. cutaneus antibrachii lateralis* arises.

N. medianus.—At its origin the median nerve is closely connected with the ulnar and radial nerves. All three accompany the axillary and brachial arteries as far as the origin of the deep artery of the arm where the radial nerve leaves the other two. The median and ulnar continue onwards in company with each other and the brachial artery as far as about the junction of the middle and distal thirds of the arm, where the ulnar parts company with the median nerve and the artery. The median nerve accompanies the artery into the forearm.

N. radialis.—The radial is usually the largest nerve from the brachial plexus. As previously stated, it accompanies the median and ulnar nerves for some distance. At the distal border of the teres major the nerve sinks into the interval between the long and medial heads of the triceps.

N. ulnaris.—The ulnar is as large as, or possibly larger than, the median nerve, by the side of which it runs as far as beyond the middle of the arm. Coursing, from this point, along the face

¹ Branches are commonly contributed to the subscapular muscle also.

of the medial head of the triceps, it passes into the forearm under cover of the antibrachial fascia.

In the distal third of the arm the ulnar nerve contributes a *volar cutaneous branch* (ramus cutaneus volaris), which reaches the forearm by first running obliquely between the medial head of the triceps and the tensor of the antibrachial fascia, and then across the medial face of the olecranon of the ulna.

A. axillaris.—The mode of origin and some of the branches of the axillary artery have been examined during the dissection of the axilla. The further course of the artery is first across the medial aspect of the shoulder-joint, and then over the coracobrachial muscle and the tendon of insertion of the teres major. On a level with the distal border of the last-named muscle the axillary artery becomes the brachial.

The only branch of the axillary that belongs properly to the limb is the subscapular artery.

A. subscapularis.—The subscapular artery is the largest branch of the axillary; indeed it is larger than the continuation of the parent trunk, a circumstance that may lead to the misconception that the axillary artery terminates at this point by bifurcation.

The subscapular artery passes along the caudal border of the scapula between the subscapular and teres major muscles and on the medial face of the origin of the long head of the triceps. The full course of the vessel cannot be followed without reflection of the teres major.

The following vessels are branches of the subscapular artery:

(1) Branches (rami musculares) to the subscapular, teres major, trapezius, deltoid, supraspinous, and brachio-cephalic muscles.

(2) *A. circumflexa humeri anterior.*—In many cases the anterior circumflex humeral artery arises directly from the axillary. Crossing the surface of the coraco-brachial (or teres major) muscle, the artery divides into two twigs, of which one disappears into the biceps muscle. The other travels towards the shoulder-joint, and finally anastomoses with the posterior circumflex artery.

(3) *A. circumflexa humeri posterior.*—The posterior circumflex humeral artery accompanies the axillary nerve round the back of the proximal part of the humerus. In the dissection of the lateral aspect of the shoulder it will be found under the deltoid muscle.

(4) *A. thoracodorsalis.*—Arising close to the commencement of the subscapular artery, the thoraco-dorsal artery crosses the medial face of the teres major—to which it gives a branch or branches—and ends in the latissimus dorsi and cutaneous muscles and in the skin.

(5) *A. circumflexa scapulæ.*—The circumflex scapular artery is a small vessel that pierces the origin of the long head of the

triceps and ramifies in the infraspinous muscle. From it springs the nutrient artery of the scapula.

A. brachialis.—From its origin at the distal border of the teres major, the brachial artery runs distalwards in a groove formed by the biceps and the medial head of the triceps. Crossing the flexor aspect of the elbow-joint, it enters the forearm in company with the median nerve, and becomes the median artery. The musculo-cutaneous nerve follows the anterior, and the median nerve the posterior, border of the artery.

The following branches leave the brachial artery while it is still in the arm :

(1) *A. profunda brachii.*—The deep artery of the arm leaves the brachial close to its origin, and, accompanied by the radial nerve, enters the chink between the long and medial heads of the triceps.

(2) *Ramus muscularis.*—A branch to the biceps leaves the brachial in the distal third of the arm.

(3) *A. collateralis ulnaris (proximalis).*—The ulnar collateral artery takes origin from the posterior border of the brachial almost opposite the artery to the biceps. Crossing the face of the medial head of the triceps in company with the volar cutaneous ramus of the ulnar nerve, it is expended in the region of the elbow-joint and the ulnar aspect of the proximal half of the forearm.

(4) *A. collateralis radialis proximalis.*—The proximal radial collateral artery arises from the brachial about the same level as the origin of the ulnar collateral, but from the anterior border of the parent vessel. After passing in succession over the communicating branch from the musculo-cutaneous to the median nerve, the medial face of the biceps, and the flexor aspect of the elbow, it reaches the forearm.

(5) *A. collateralis radialis distalis.*—The distal radial collateral artery leaves the brachial artery close to the elbow-joint. Running lateralwards, almost at right angles to the parent vessel, it lies between the biceps and the brachialis muscles on the one hand and the humerus on the other. The artery thus comes into relationship with the deep ramus of the radial nerve, which it accompanies into the forearm.

Dissection.—Proceed to the examination of the outer aspect of the shoulder and arm. Remove the remains of the trapezius and omo-transverse muscles. Observe the termination of the subscapular artery and the commencement of its companion vein. The artery appears at the posterior border of the scapula in the interval bounded by the teres major, infraspinous, and long head of triceps muscles. Crossing the infraspinous muscle and the aponeurotic origin of the deltoid, it ends in the trapezius.

M. supraspinatus.—The supraspinous muscle fills the whole of the supraspinous fossa of the scapula from which it takes origin. In addition, some of its fibres arise from the subscapular muscle.

Its insertion is into the greater tubercle of the humerus and into the insertion of the deep pectoral muscle.

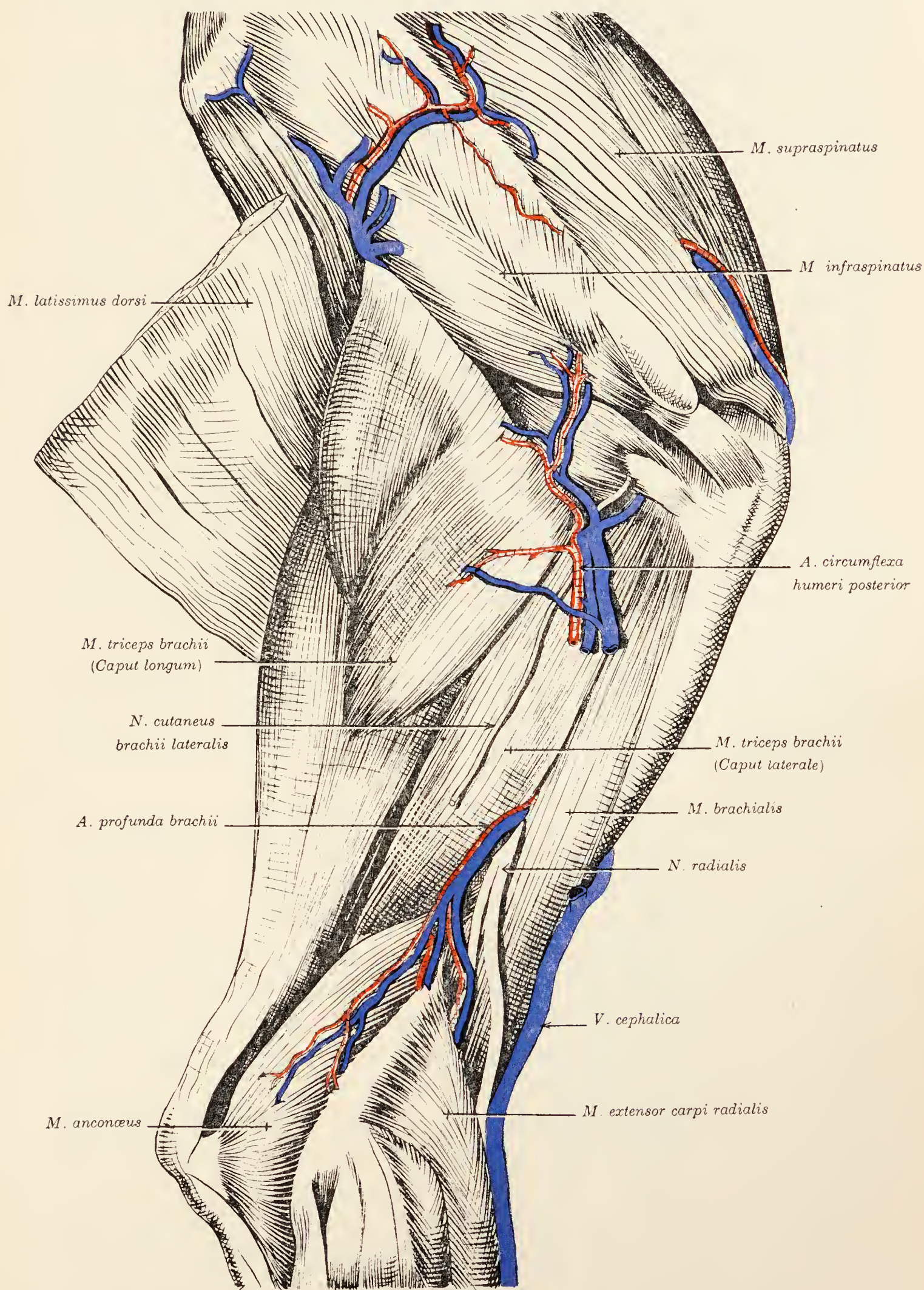

FIG. 53.—Dissection of the lateral aspect of the shoulder and arm.

M. deltoideus.—Irregularly triangular in outline and placed in the angle formed by the spine of the scapula and the humerus,

the deltoid muscle can be divided into two portions : (1) arising from the spine of the scapula by aponeurosis ; (2) taking origin from the acromion. The two parts blend into a common insertion to the deltoid tuberosity of the humerus.

V. cephalica.—As will be found at a later stage of the dissection, the cephalic vein, a superficial vessel, begins in the region of the carpus, travels up the forearm and reaches the flexor aspect of the elbow-joint, where it is connected with the brachial vein by a vessel of some size that crosses the biceps muscle near its tendon of insertion. From this point the cephalic vein pursues a short course in the groove formed by the brachiocephalic and brachialis muscles and then divides into two rami. One of these, continuing the line of the original vein, ends by joining the external jugular vein. The other, often the larger, follows the border of the deltoid and disappears between the lateral and long heads of the triceps muscle to join the subscapular vein.

V. brachialis.—The brachial vein, the continuation of the median vein of the forearm, follows the brachial artery to the distal border of the teres major muscle, where it receives the deep humeral and becomes the axillary vein. It receives collateral radial and ulnar veins as tributaries.

Dissection.—Reflect both parts of the deltoid muscle. This will expose the infraspinous and teres minor muscles, the origin of the lateral head of the triceps and the termination of the axillary nerve. The last named appears, along with the posterior circumflex vessels, from a triangular space bounded by the long and lateral heads of the triceps and the teres minor.

M. infraspinatus.—The infraspinous muscle occupies the fossa of the same name. Its origin is from the whole extent of the fossa and in addition from the aponeurotic origin of the deltoid and from the long head of the triceps. On the lateral aspect of the shoulder-joint the muscle gives place to a flattened tendon, which is attached to a ridge on the lateral face of the tuberculum majus after having played over a smooth area covered by cartilage, a synovial membrane further reducing the friction. Demonstrate this arrangement by cutting the tendon across close to its commencement, and turning back the two ends. This has the further advantage of showing a greater amount of the teres minor muscle.

M. teres minor.—The narrow, and somewhat rounded, teres minor lies along the posterior border of the infraspinous muscle. Its origin is from the distal third of the caudal border of the scapula and particularly from a rough elevation close to the glenoidal margin. The insertion is to the crista tuberculi majoris between the attachment of the infraspinous tendon and the origin of the lateral head of the triceps.

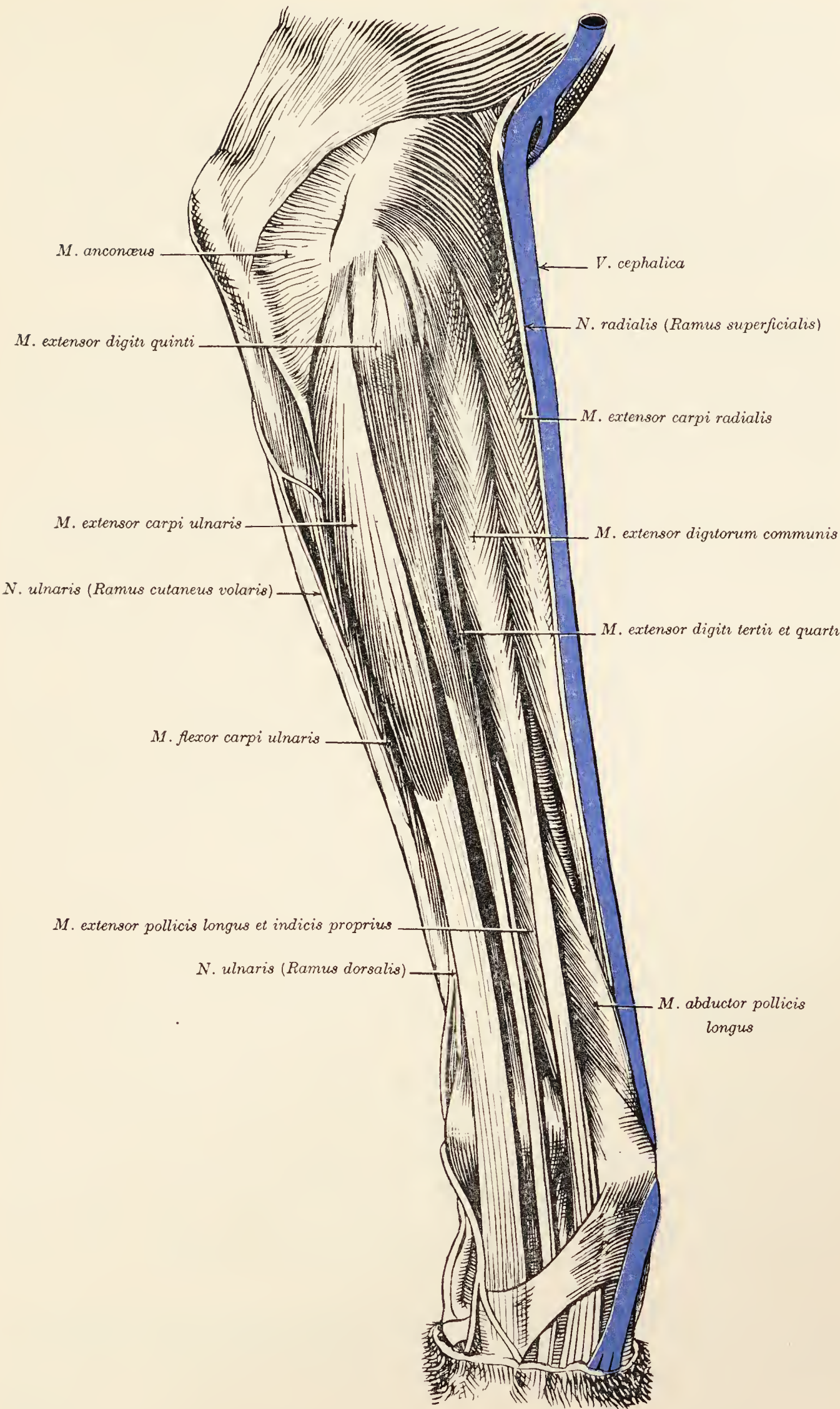

FIG. 54.—Dissection of the lateral aspect of the forearm.

M. triceps brachii.—Two heads—caput longum and caput mediale—of the triceps have already been examined. It will be noticed that the long head is included in both the medial and lateral aspects of the arm.

Caput laterale.—The lateral head arises from the crista tuberculi majoris of the humerus under cover of the insertion of the deltoid. The main insertion of the head is into the olecranon of the ulna in common with the rest of the triceps. In addition there is a connection with the fascia of the forearm.

Dissection.—Reflect the lateral head of the triceps. This will allow of an examination of the lateral part of the medial head, which has origin close to the head of the humerus. The brachial and anconeus muscles and the radial nerve are also exposed. A branch of the deep artery of the arm accompanies the nerve and follows it into the forearm.

M. brachialis.—The brachial muscle has its origin immediately medial to the insertion of the teres minor and the origin of the lateral head of the triceps. Running along the humerus in a spiral manner, the muscle crosses the flexor aspect of the elbow-joint and ends in two tendons that join the two tendons of the biceps. Thus it obtains insertion into both radius and ulna.

M. anconæus.—The anconeus is a small muscle lying between the olecranon and the humerus. Its chief origin is from the lateral epicondyle; but some fibres come from the lateral collateral ligament of the joint. Its insertion is into the lateral face of the olecranon of the ulna. Some of the fibres, moreover, are inserted into the capsule of the elbow-joint.

N. radialis.—In the dissection of the medial aspect of the arm the radial nerve was observed to pass between the long and medial heads of the triceps. More of its course may now be examined. The nerve will be found at first between the two portions of the medial head of the triceps; then between the medial head and the brachial muscle; and, lastly, between the lateral head and the brachial muscle. Here it divides into deep and superficial branches, both of which proceed into the forearm.

The *superficial branch* (ramus superficialis) of the radial nerve is subcutaneous and accompanies the cephalic vein: the *deep branch* (ramus profundus) follows the brachial muscle.

Dissection.—Remove the skin from the forearm and the dorsum of the manus. In the superficial fascia blood-vessels and nerves should be discovered.

V. cephalica.—The cephalic vein is the chief vessel responsible for the drainage of the volar aspect of the metacarpus and digits. On the volar face of the carpus it is connected with the *superficial volar venous arch* (arcus venosus volaris superficialis). Thence it

crosses the medial border of the forearm obliquely to gain a relation to the extensor carpi radialis (or the brachio-radial muscle, if this is present), which it follows to the flexor aspect of the elbow-joint. Its subsequent course in the arm has already been examined.

V. cephalica accessoria.—The accessory cephalic vein begins in the union of three dorsal metacarpal veins and joins the cephalic vein about the junction of the middle and distal thirds of the forearm.

A. collateralis radialis proximalis.—The proximal radial collateral artery, a branch of the brachial, enters the forearm by crossing the surface of the biceps muscle. A division into two branches takes place. The more lateral and the larger of the two passes into the metacarpus and terminates as three *superficial dorsal metacarpal arteries* (aa. metacarpeæ dorsales superficiales II, III, et IV) that lie in the grooves between the second and third, third and fourth, and fourth and fifth metacarpal bones.

N. cutaneus antibrachii lateralis.—The lateral cutaneous nerve, a branch of the musculo-cutaneous, enters the foramen between the biceps and brachialis muscles, and then follows the median vein.

N. radialis (ramus superficialis).—About the level of the elbow the superficial branch of the radial nerve divides into medial and lateral branches. The *medial branch*, the smaller of the two, accompanies the communicating vein from the median to the radial vein and ends as the *dorsal nerves of the first and second digits* (nn. dorsales digitorum I et II). The *lateral branch* crosses the extensor aspect of the carpus and terminates as the *second, third, and fourth common dorsal digital nerves* (nn. digitales dorsales communes II, III, et IV).

Deep Fascia.—The deep fascia of the forearm is strong and thick. It forms a sheath for all the muscles and passes between them as intermuscular septa. At the borders of the limb it is attached to the radius and ulna, and at the distal end of the radius forms the *dorsal carpal ligament* (ligamentum carpi dorsale) by which the tendons of the extensor muscles are retained in place.

Dissection.—The deep fascia must be removed in order to allow of the examination of the anterior and lateral regions of the forearm and the dorsum of the manus. The dorsal ligament, however, must be left in position for the present.

It is convenient to note here that the dorsal ligament has bony attachments at five places. The result is that four passages in which tendons are lodged are produced. The

arrangement of the tendons may be summarised in the following manner :—

| ULNAR. | | | | | RADIAL. |
|--------|--------------------------------------|--|--|-----------------------------|------------------------------|
| | M. extensor digiti quinti. | | M. extensor digitorum communis. | | |
| | M. extensor digiti tertii et quarti. | | M. extensor pollicis longus et indicis proprius. | | |
| | | | | M. extensor carpi radialis. | |
| | | | | | M. abductor pollicis longus. |

The muscles in front and on the lateral aspect of the forearm are arranged in two layers, superficial and deep. The superficial layer contains the mm. brachioradialis, extensor carpi radialis, extensor digitorum communis, extensor digiti tertii et quarti, extensor digiti quinti, and extensor carpi ulnaris—in this order from the radial to the ulnar border of the forearm.

M. brachioradialis.—The brachio-radial muscle is very often exceedingly rudimentary or even absent, and lies immediately under the skin superficial to the radial extensor.

The origin of the muscle is from the proximal part of the ridge above the lateral epicondyle of the humerus, and its insertion is into the medial border of the radius.

M. extensor carpi radialis.—This, the most bulky muscle in front of the forearm, has origin partly from the lateral epicondyle of the humerus, but mainly from the ridge proximal to this eminence. The fleshy belly of the muscle lies lateral to the brachialis and is imperfectly divided into two layers. The superficial layer gives place to a flattened tendon that is inserted into the base of the second metacarpal bone (m. extensor carpi radialis longus). The deep part of the muscle, larger and longer than the preceding, is succeeded by a strong tendon that terminates at the base of the third metacarpal bone (m. extensor carpi radialis brevis). The two tendons are crossed obliquely in the distal third of the radius by the abductor pollicis longus.

M. extensor digitorum communis.—The common extensor muscle of the digits is lateral to the foregoing, with which it is intimately connected at its origin from the lateral epicondyle of the humerus and from the septum between the muscles. Four tendons leave the tapering end of the muscle, play through a groove at the distal end of the radius, and spread out on the

dorsum of the manus. The tendons are finally inserted into the terminal phalanges of the second, third, fourth, and fifth digits.

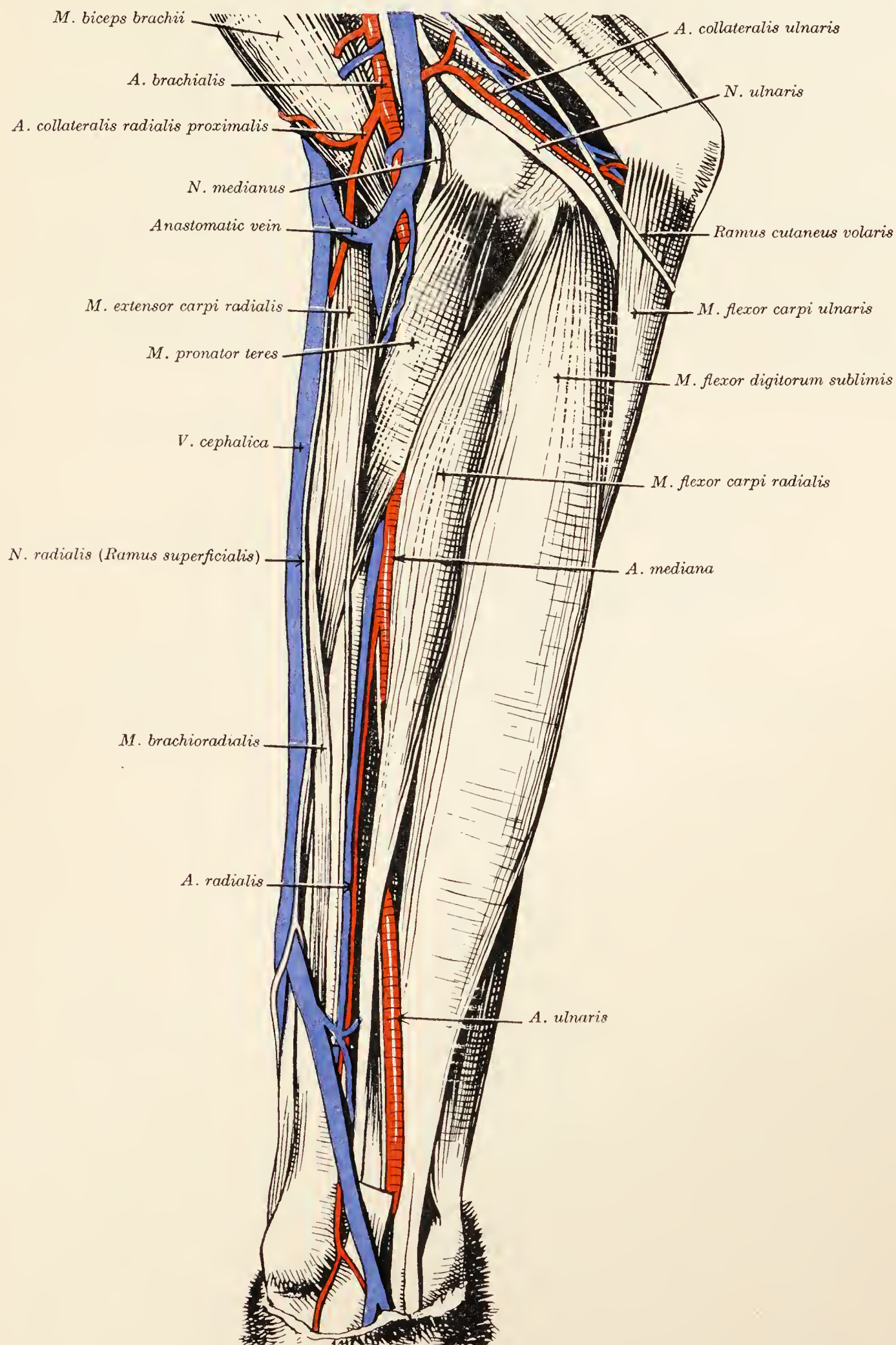

FIG. 55.—Dissection of the medial aspect of the forearm.

Each tendon expands over the metacarpo-phalangeal articulation, with the capsule of which it is closely connected, and has

a sesamoid bone over the proximal interphalangeal joint. In the neighbourhood of the joint between the metacarpal bone and the first phalanx, each tendon is joined by the tendon of one

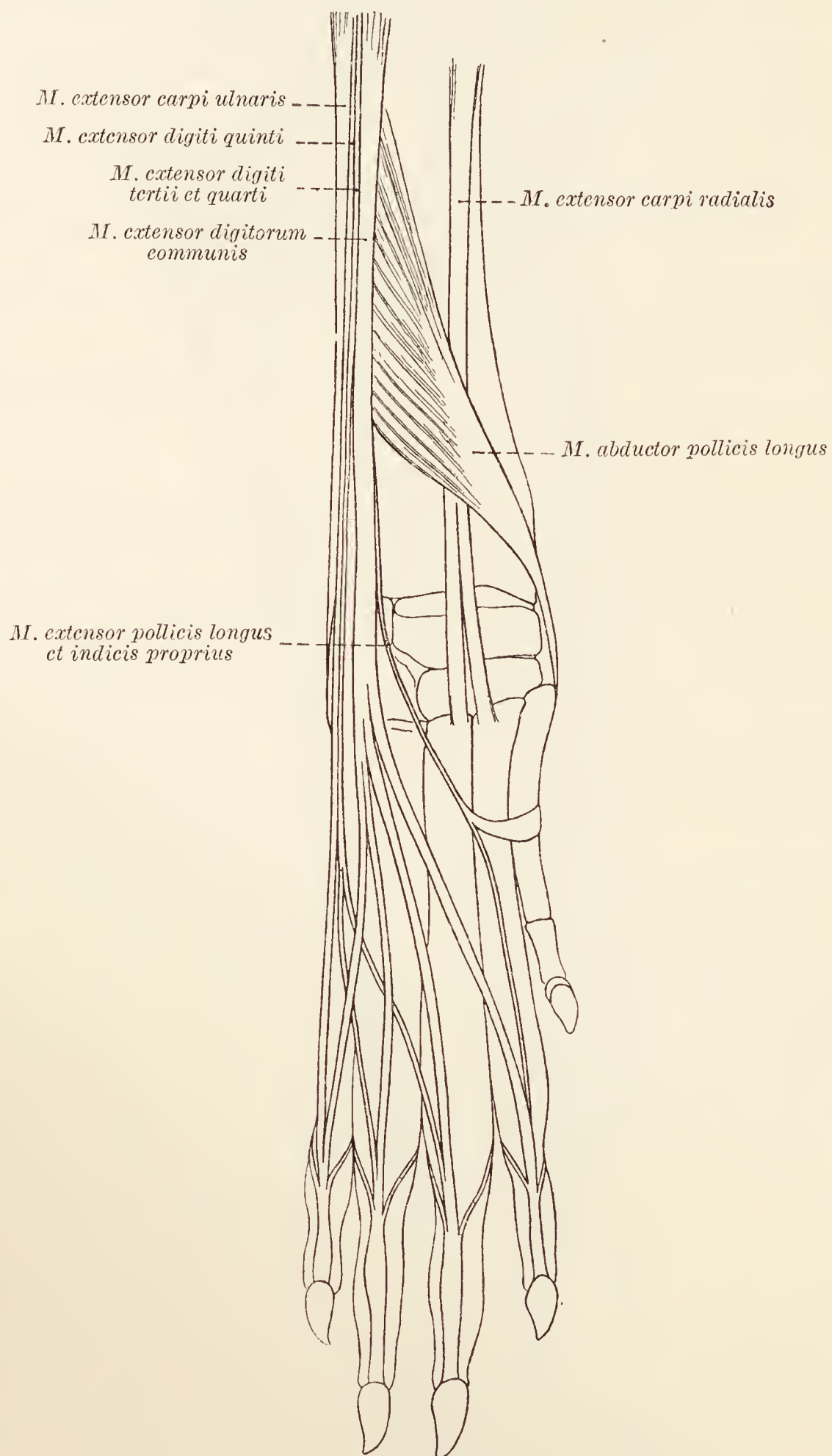

FIG. 56.—Tendons of the dorsum of the manus.

of the smaller extensors of the digit—extensor pollicis longus et indicis proprius, extensor digiti tertii et quarti, and extensor digiti quinti; and at the distal end of the first phalanx, each

tendon is further joined by the slender tendon of an interosseus muscle. The smaller extensor and interosseous tendons may blend before they unite with a common extensor tendon.

M. extensor digiti tertii et quarti: m. extensor digiti quinti.—These two extensors of the digits arise as a common muscle from the lateral epicondyle of the humerus and the lateral collateral ligament of the elbow-joint. In the proximal third of the forearm, the common mass divides into two fleshy bellies, of which that of the extensor of the third and fourth digits is the longer. The tendon in which the longer belly terminates divides as the carpus into two parts, which join those tendons of the common extensor destined for the third and fourth digits. The very much stronger tendon of the extensor of the fifth digit,

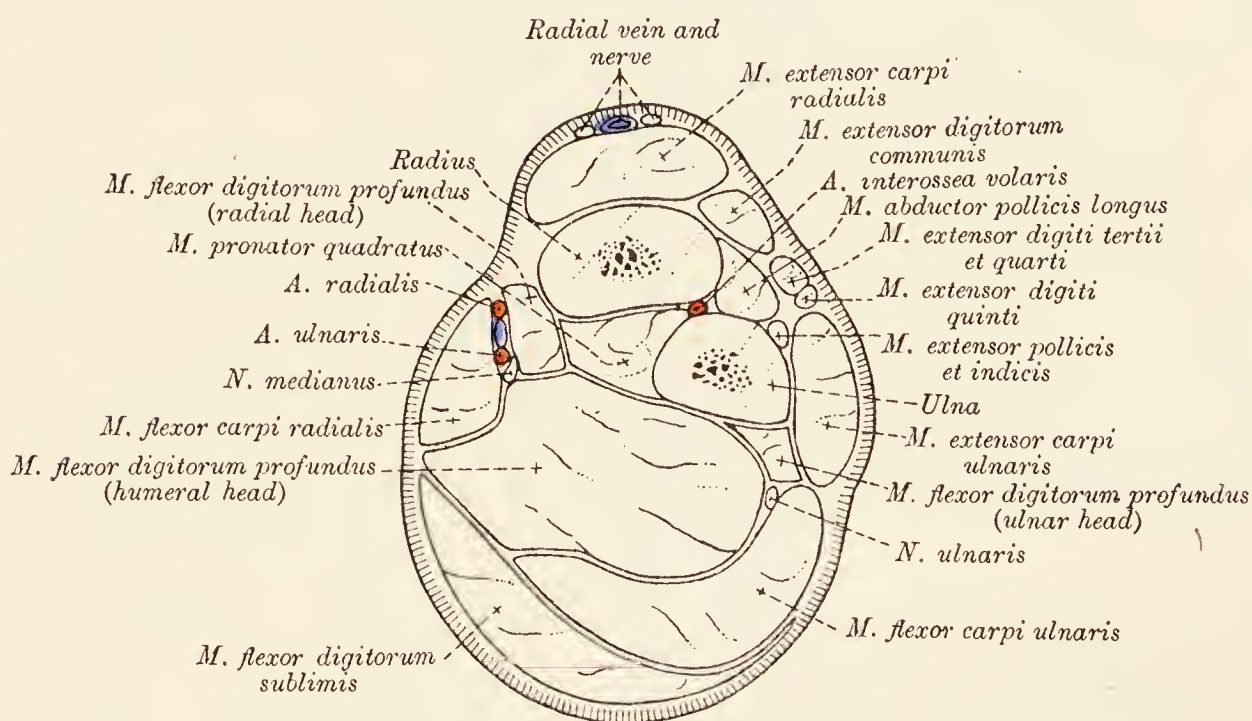

FIG. 57.—Transverse section across the middle of the forearm.

in like manner, joins the common extensor slip belonging to that digit.

M. extensor carpi ulnaris.—The ulnar extensor of the carpus forms the extreme ulnar border of the forearm. A flattened and partly tendinous belly takes origin from the lateral epicondyle of the humerus, where it is closely associated with the anconeus. The strong flattened tendon of the muscle is inserted into the base of the fifth metacarpal bone. An additional connection of the tendon is with the dorsal ligament of the carpus and with a broad band of fascia crossing the accessory bone of the carpus. Between the band and the bone there is a synovial bursa. It should be noted that, unlike the tendons of the other extensors, that of the ulnar extensor is not enclosed in a synovial sheath at the carpus.

The deep layer of muscles in front of the forearm includes the mm. extensor pollicis longus et indicis proprius, abductor pollicis longus, and supinator. The two first mentioned can be

completely exposed by cutting that part of the dorsal ligament which binds down the tendons of the common extensor muscle of the digits. To expose the supinator muscle, it is necessary

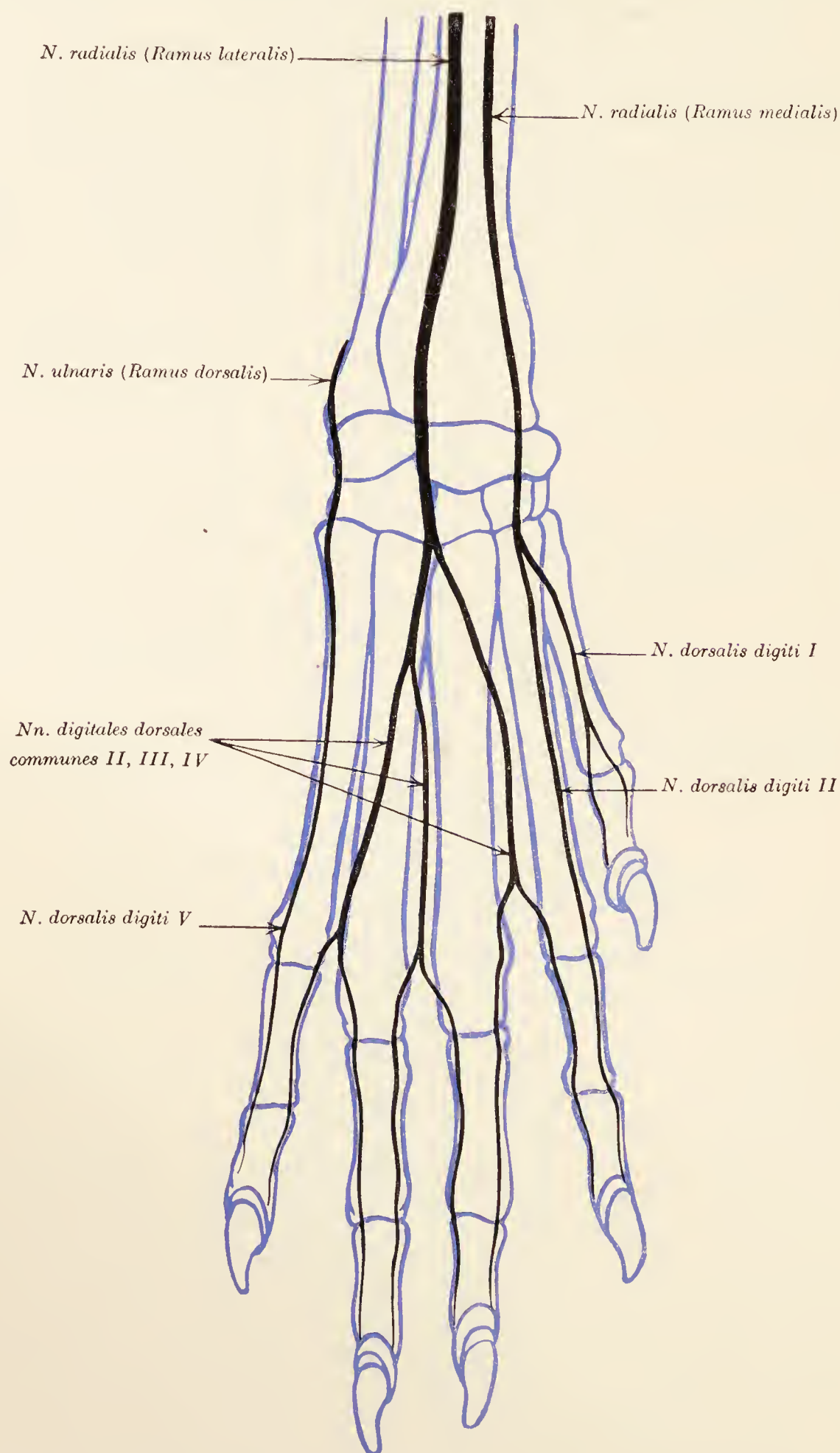

FIG. 58.—Diagram of the nerves of the dorsum of the manus.

to reflect the radial extensor of the carpus and the common extensor of the digits.

M. extensor pollicis longus et indicis proprius.—The extensor of the first and second digits is a small muscle lying under cover

of the common extensor, with an origin from the middle third of the lateral border of the ulna. The small tendon of the muscle passes down that groove of the radius in which the common extensor tendon lies. In the metacarpal region it divides into two parts: one (inconstant) joins the first digit (*m. extensor pollicis longus*); the other fuses with that slip of the common extensor which goes to the second digit (*m. extensor indicis proprius*).

M. abductor pollicis longus.—The abductor of the first digit is distinctly semi-penniform. Its origin, partly under cover of the foregoing muscle, is from the middle two-fourths or more of the adjacent borders of the radius and ulna and the intervening interosseous membrane. The tendon runs along the medial border of the muscle, crosses obliquely over the tendon of the radial extensor, and ends on the base of the first metacarpal bone. A sesamoid bone is associated with the tendon at its insertion.

M. supinator.—The supinator muscle is small, flat, and irregularly triangular, and lies on the proximal fourth of the radius. Arising from the lateral epicondyle of the humerus and the lateral collateral ligament of the elbow-joint in association with the common origin of the extensors of the third, fourth, and fifth digits, the muscle is inserted into the anterior surface and medial border of the radius partly under the insertion of the pronator teres muscle.

N. radialis (ramus profundus).—In the dissection of the arm it was seen that the radial nerve divided into deep and superficial branches. The deep ramus crosses the flexor aspect of the elbow-joint under cover of the radial extensor and supinator muscles. Inclining laterally, it then passes between the radius and the extensors of the third, fourth, and fifth digits to end in the ulnar extensor of the carpus.

Dissection.—Before removing the skin from the volar aspect of the manus, observe the presence of callosities similar in position and form to the five eminences encountered in the pelvic limb. In addition there is a sixth callosity present in a line with, but immediately distal to, the prominence caused by the accessory bone. When the callosities have been examined the skin should be removed and the character and connections of the fascia noted.

Fascia.—The fascia at the back of the forearm may be separated into two layers. The more superficial of the two is the looser, and is continuous with the fascia of the arm. The deeper and denser layer is more limited to the forearm itself. It forms a tough investment for the muscles of the region, and sends septa between the individual members of the group. The fascia is especially strong and tendinous in character close to the carpus, where a band of it passes under the transverse ligament (from the carpus to the tendon of the superficial flexor of

the digits) and is partly attached to the medial border of the carpus and partly continued to the dorsal aspect of the manus. Over the projecting extremity of the accessory bone it forms a transverse

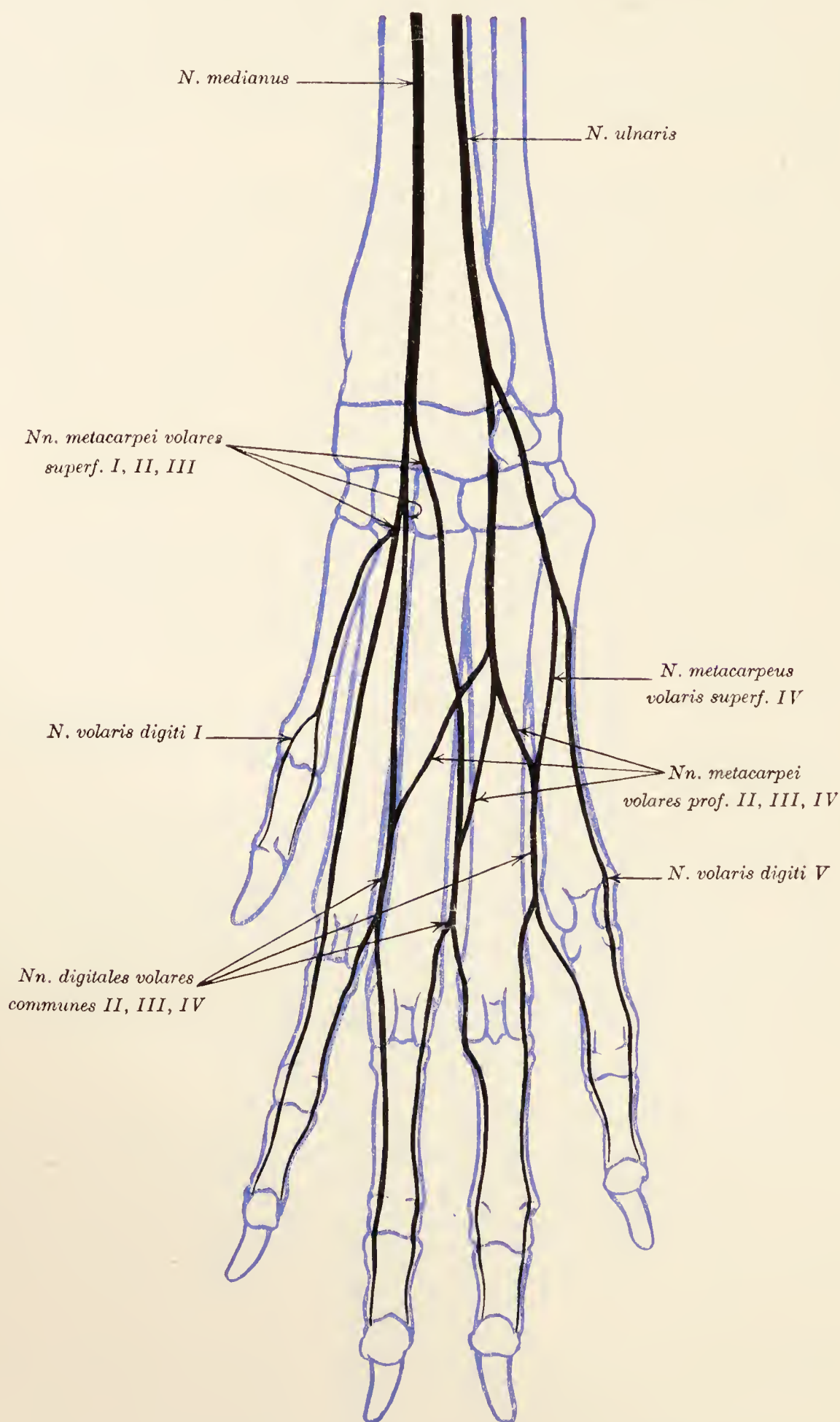

FIG. 59.—Diagram of the volar nerves of the manus.

band associated with the tendon of the ulnar extensor. Between the fascia and the bone there is a synovial membrane, already mentioned.

The fascia of the volar aspect of the manus is connected

intimately with the various callosities and with the annular bands of the flexor tendons.

As in front, so at the back of the forearm the muscles are arranged in two layers. The superficial layer contains four muscles that, enumerated from within outwards, are as follows : Mm. pronator teres, flexor carpi radialis, flexor digitorum sublimis, and flexor carpi ulnaris. Strictly speaking, however, the ulnar flexor has only one of its heads, and that the smaller, in the superficial layer. The humeral head of the muscle really forms an intermediate layer, and is to be sought underneath the superficial flexor of the digits.

M. pronator teres.—The round pronator is medial to the elbow-joint, and, with the supinator muscle, circumscribes a triangular space the base of which is proximal. In the triangle are found the insertions of the brachial and biceps muscles, the median and radial (deep ramus) nerves, and the brachial vessels.

The pronator teres muscle has origin from the medial epicondyle of the humerus, and is inserted about the middle of the medial border of the radius superficial to the attachment of the supinator.

M. flexor carpi radialis.—The radial flexor of the carpus is a relatively small muscle arising from the medial epicondyle of the humerus between the pronator teres and the flexor digitorum profundus. About the middle of the forearm the fleshy belly is succeeded by a thin rounded tendon that, after crossing the flexor aspect of the carpus, divides into two parts to be inserted into the bases of the second and third metacarpal bones. A reinforcing band leaves the middle of the medial border of the radius and joins the tendon.

M. flexor digitorum sublimis.—The superficial flexor of the digits is a large flattened muscle separated from the foregoing by a narrow strip of the deep flexor. Its origin is from the medial humeral epicondyle. In the distal part of the forearm its strong tendon passes over the flexor aspect of the carpus just medial to the accessory bone and divides into four parts, each of which, after splitting for the passage of a deep flexor tendon, finds insertion into the second phalanx of a digit.

At the carpus three strong fibrous bands join the superficial flexor tendon. The first passes from the medial border of the carpus ; the second is derived from the accessory bone ; and the third from the sesamoid connected with the tendon of the abductor pollicis longus.

The flexor tendons are contained in flexor sheaths comparable to those of the pes.

Slips to the callosities of the digits leave the tendons on a level with the metacarpo-phalangeal joint. Close to the carpus a separate tendinous and feebly muscular slip branches off from the

lateral border of the flexor tendon of the fifth digit and ends in a transverse thickening of the flexor sheath opposite the metacarpophalangeal joint.

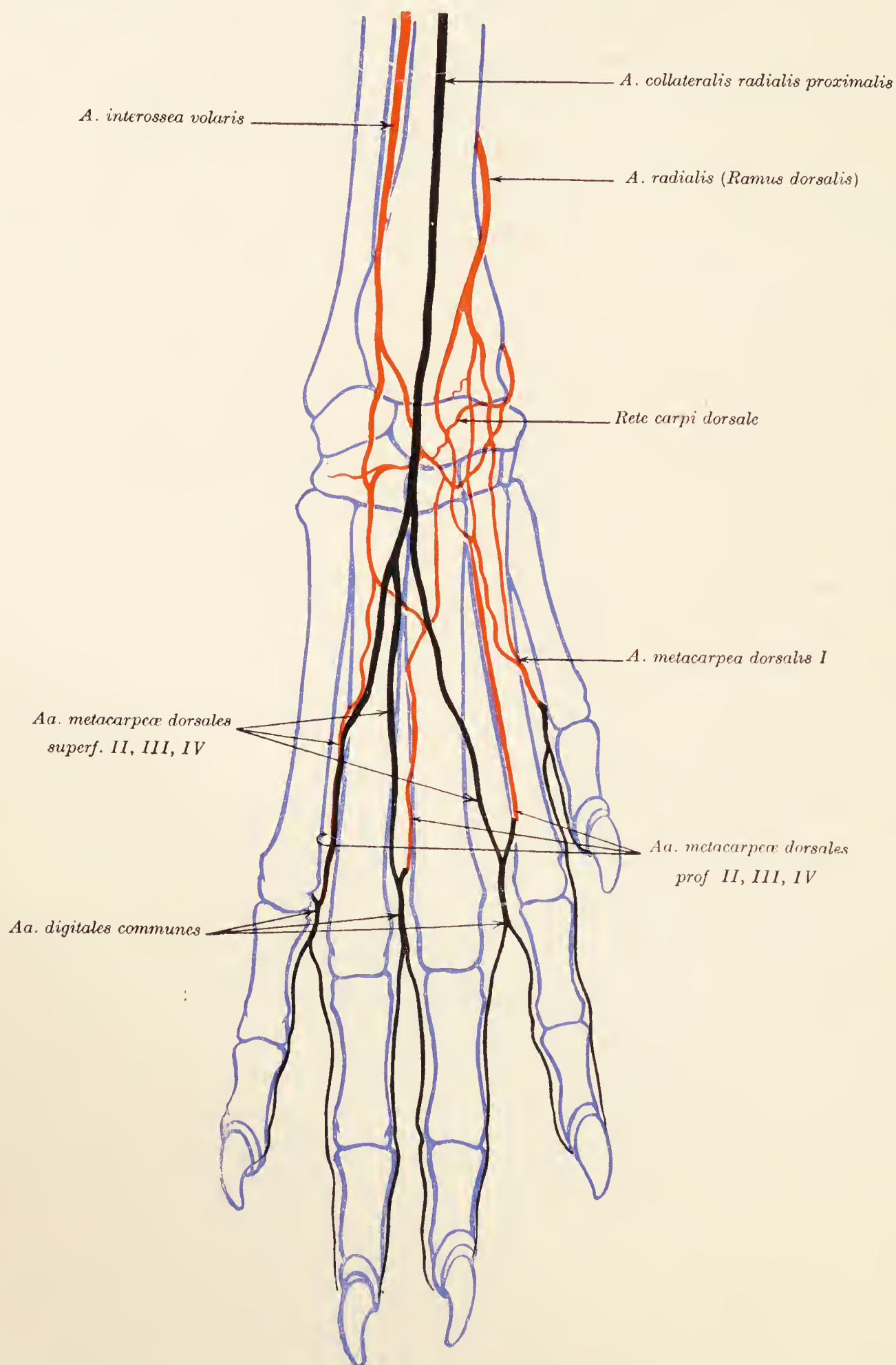

FIG. 60.—Diagram of the dorsal arteries of the manus.

M. flexor carpi ulnaris.—This really consists of two separate muscles. The more superficial and the weaker head (*caput ulnare*) arises from the olecranon and is inserted into the accessory bone by a thin flattened tendon that begins about the middle of the

forearm. The deep, strong humeral head (*caput humerale*) lies mainly under cover of the *flexor digitorum sublimis*. It arises from the medial epicondyle of the humerus, and is inserted into the accessory bone of the carpus by a very short, strong tendon.

The humeral head is anterior to the ulnar at its origin; but the ulnar head passes obliquely across the lateral surface of the humeral head, with the result that the small ulnar tendon is inserted in front of the stout humeral tendon. At their insertion a small synovial bursa intervenes between the two tendons.

The deep layer of muscles consists of *mm. flexor digitorum profundus* and *pronator quadratus*.

Dissection.—In order that the deep flexor tendons may be followed, it is necessary to cut across the superficial flexor about the end of its fleshy belly. Liberate the tendon from its accessory slips derived from the carpus, and turn it downwards. At the carpus the superficial and deep flexor tendons are separated by a strong transverse band passing from the accessory bone to the medial border of the carpus. This must be divided. Reflect the two heads of the *flexor carpi ulnaris*.

M. flexor digitorum profundus.—The deep flexor of the digits has three independent fleshy bellies. The largest, the humeral head, arises from the medial epicondyle of the humerus. The ulnar head—second in point of size—has origin from the proximal half of the ulna. The radial head is slender and springs from the middle two-fourths of the medial border of the radius. The tendons of the three heads join together a short distance proximal to the carpus. The common tendon passes down the flexor aspect of the carpus, and divides into four parts, each inserted into the terminal phalanx of a digit.

A very small, variable muscular slip, sometimes difficult of demonstration, leaves the humeral head of the deep flexor in the distal third of the forearm and has been considered as homologous with the *m. palmaris longus* of man. Its very thin tendon soon divides into two parts that accompany the common tendon of the deep flexor into the palm, and terminate at the metacarpophalangeal joint by uniting with the superficial flexor tendons of the third and fourth digits.

M. pronator quadratus.—The quadrate pronator muscle consists of transverse fibres crossing from the radius to the ulna and filling the interosseous space except at its ends.

N. medianus.—The median nerve enters the forearm by passing between the pronator teres and the proximal end of the radius. It follows the humeral head of the deep flexor, and is related superficially to the *flexor carpi radialis*. In the distal half of the forearm the nerve occupies a groove formed by the humeral and radial heads of the deep flexor. Finally, crossing the flexor

aspect of the carpus, between the tendons of the superficial and deep flexors, it ends as the *superficial volar metacarpal nerves* (nn. metacarpei volares superficiales I, II, et III) of the first, second, and third digits.

The following arise from the median nerve: (1) A branch is contributed to the pronator teres just before the median passes under this muscle. (2) Under the pronator teres a large nerve arises for the supply of the radial flexor of the carpus, the superficial flexor of the digits, and the humeral head of the deep flexor. (3) A small branch accompanies the common interosseous artery for a short distance, and terminates in the pronator quadratus and the radial head of the deep flexor of the digits. (4) A small branch supplies the muscular slip which has been thought homologous with the m. palmaris longus of man.

N. ulnaris.—The ulnar nerve gains the forearm by traversing the interval between the two heads of the flexor carpi ulnaris. It then travels towards the carpus on the deep flexor of the digits (humeral head) and under cover of the humeral head of the ulnar flexor of the carpus. Its volar ramus gains the metacarpus by crossing the medial aspect of the accessory bone, and ends by dividing into a superficial and a deep branch.

The distribution of the ulnar nerve is as follows: (1) A volar cutaneous ramus, already examined. (2) As it is entering the forearm it gives off a bunch of branches to the flexor carpi ulnaris and the humeral and ulnar heads of the deep flexor of the digits. (3) A *dorsal ramus* arises in the proximal third of the forearm, becomes superficial on the ulnar border of the limb just proximal to the carpus, runs along the lateral border of the carpus and metacarpus, and ends as a *dorsal nerve of the fifth digit* (n. dorsalis digiti V). (4) The continuation of the ulnar nerve beyond the origin of the dorsal ramus is usually regarded as its *volar ramus*. This divides into deep and superficial branches. The *deep branch* (ramus profundus) disappears from view almost at once and must, therefore, be followed later. The superficial branch (ramus superficialis) passes along the lateral border of the flexor tendons and divides into two parts. One of these furnishes a *volar nerve of the fifth digit* (n. volaris digiti V); the other, a *superficial volar metacarpal nerve* (n. metacarpeus volaris superficialis IV), joins a division of the ramus profundus.

A. mediana.—The brachial artery proceeds from the arm into the forearm by following the median nerve under the pronator teres, and so becomes the median artery. About the junction of the proximal and middle thirds of the forearm the median terminates by dividing into two vessels of unequal size—the *radial* and *ulnar arteries*.

The collateral branches of the median artery are (1) articular to the elbow-joint; (2) muscular to the flexors; and (3) the *common interosseous artery* (a. interossea communis).

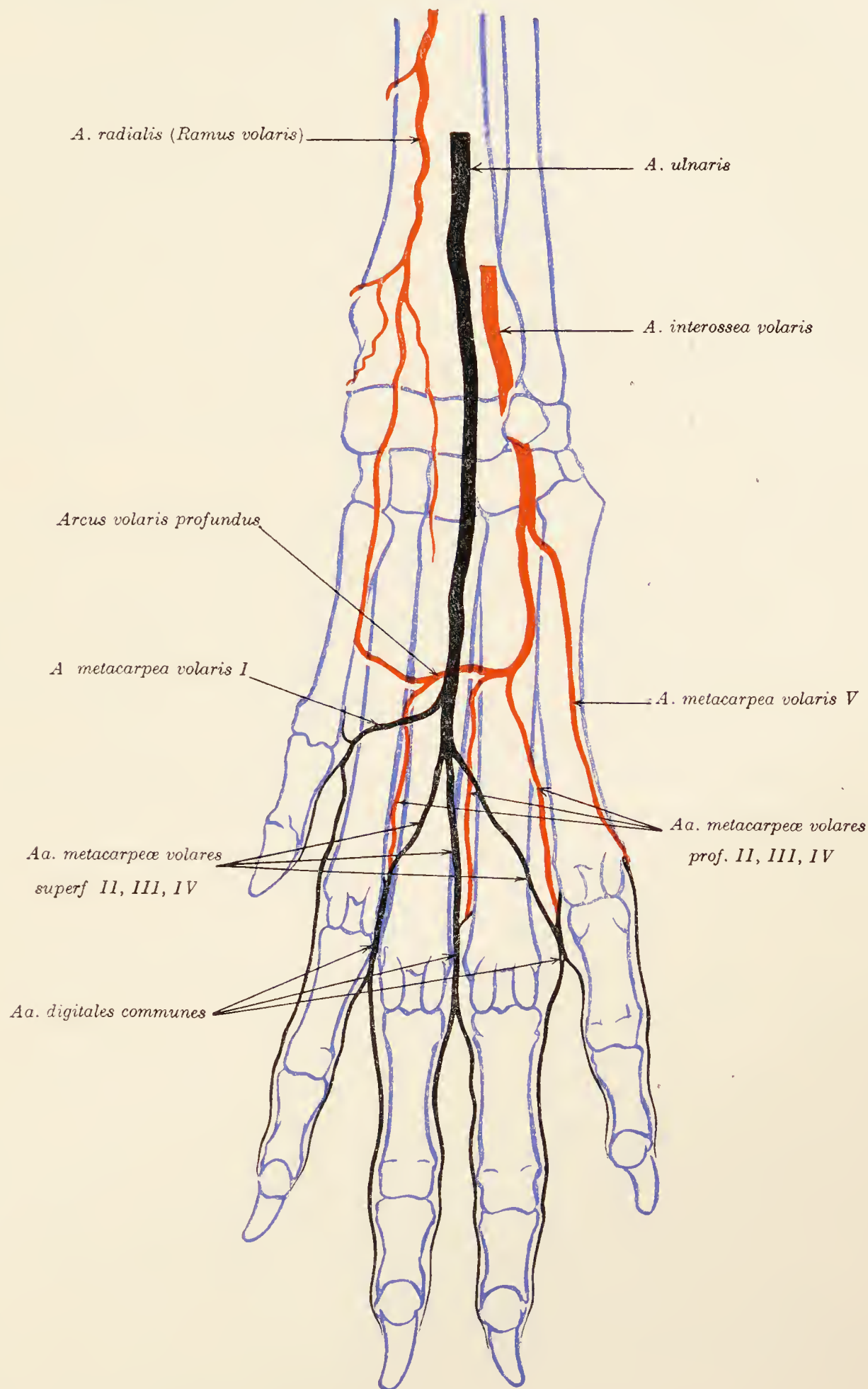

FIG. 61.—Diagram of the volar arteries of the manus.

The common interosseous artery leaves the median a short distance distal to the elbow-joint and soon divides into a dorsal and a volar branch. The *dorsal interosseous artery* (a. interossea dorsalis) at once pierces the interosseous membrane between the

radius and the ulna, and thus gains the dorsal aspect of the forearm. Here it is continued distalwards between the extensor carpi ulnaris and the extensor digiti quinti towards the carpus, where it assists the proximal radial collateral artery and the radial artery in the formation of the *rete carpi dorsale*.

The *volar interosseous artery* (a. interossea volaris) is much larger than the dorsal artery of the same name, and follows the interosseous space under cover of the pronator quadratus muscle. Just above the carpus a moderately large branch is contributed to the rete carpi dorsale. In the region of the carpus the artery comes into relation with the ulnar nerve, and medial to the accessory bone it contributes a superficial branch (a. metacarpea volaris V), which runs along the fifth digit. The continuation of the artery sinks into the deeper structures and will be followed later as the main contributor to the *deep volar arch* (arcus volaris profundus).

A. radialis.—The radial artery is much the smaller of the two terminal branches of the median. Following first the radial head of the deep flexor and then the medial border of the radius, it terminates just proximal to the carpus by dividing into a dorsal and a volar branch. The former assists in the formation of the rete carpi dorsale; and the latter, the larger, is concerned in the production of the deep volar arch.

A. ulnaris.—The ulnar artery is so much larger than the radial that it might be regarded as the direct continuation of the median. It follows the median nerve along the medial border of the deep flexor, and crosses the flexor aspect of the carpus into the metacarpus between the superficial and deep flexor tendons. Just above the carpus there is a slender communication between the ulnar and radial arteries. In the metacarpus the ulnar artery contributes a *volar metacarpal artery* to the first digit (a. metacarpea volaris I); and then ends about the middle of the metacarpus by dividing into superficial volar metacarpals for the second, third, and fourth digits (aa. metacarpeæ volares superficiales II, III, et IV). Each artery is joined by a deep volar metacarpal artery, and then divides at the end of the metacarpus into two branches for the adjacent borders of neighbouring digits (aa. digitales volares propriæ).

Mm. lumbricales.—Three slender lumbrical muscles arise from the volar aspect of the deep flexor tendon and lie between the tendinous slips belonging to second, third, fourth, and fifth digits. The middle muscle of the three is the best developed. Their fine tendons are inserted into the radial side of the proximal end of the first phalanx of the third, fourth, and fifth digits.

Dissection.—Cut across the deep flexor tendon on a level with the carpus. This will allow of the dissection of the deep muscles, etc., of the palm.

Mm. interossei.—There are four fleshy and moderately large interosseous muscles lying over the second, third, fourth, and fifth metacarpal bones and in the grooves between them. They arise from the volar aspect of the distal row of the carpus and from the proximal end of the metacarpal bones. Each muscle divides into medial and lateral parts and is inserted into a pair of sesamoid bones. In addition tendinous cords are continued to a common extensor tendon.

Short Muscles of the First Digit.—Three small, short muscles are connected with the first digit. The most medial, *m. abductor pollicis brevis et opponens pollicis*, is rudimentary and arises from the band that leaves the sesamoid bone at the medial side of the carpus to join the tendon of the superficial flexor. The abductor and opponens muscle is inserted into the distal part of the first metacarpal bone and the proximal phalanx of the first digit. *M. flexor pollicis brevis* is better developed than the foregoing (lateral to which it lies) and arises from the volar aspect of the carpus. It is inserted into the proximal phalanx of the first digit. The third short muscle of the pollex, *m. adductor pollicis*, is the largest of the three. Its origin is from the volar surface of the carpus between the foregoing and the interosseous muscle of the second digit, and its insertion is into the lateral face of the proximal phalanx of the first digit.

M. adductor digiti secundi.—The adductor muscle of the second digit is thin and narrow. Lying along the lateral border of the interosseous muscle of the second digit, it has origin from the volar face of the carpus, and is inserted into the first phalanx of the second digit.

Short Muscles of the Fifth Digit.—Four short muscles are connected with the fifth digit. One of these, the interosseous, has already been described.

M. adductor digiti quinti arises from the flexor aspect of the carpus close to the origin of the adductor of the second digit. Crossing the interosseous muscles of the third and fourth digits obliquely, it gains the first phalanx of the fifth digit by sinking between the fourth and fifth interosseous muscles.

M. abductor digiti quinti.—The abductor is the largest of the three muscles now under consideration. It lies immediately under the skin on the lateral border of the carpus. The relatively thick fleshy belly arises from the accessory bone and gives place to a thin tendon at the proximal part of the metacarpus. The insertion of the abductor is into the lateral aspect of the base of the first phalanx of the fifth digit, and into the lateral sesamoid bone.

M. flexor digiti quinti brevis.—The short flexor lies medial to the abductor, and has origin from the strong ligamentous band

that joins the accessory bone to the third and fourth metacarpals. Its slender tendon joins that of the abductor.

Dissection.—The deep vessels and nerves of the palm must now be examined. The continuation of the ulnar artery runs under the transverse ligamentous band that passes from the accessory carpal to the third and fourth metacarpal bones, and then under the short flexor of the fifth digit. To follow it, it is necessary to reflect the adductors of the second and fifth digits as well as the interosseous muscle of the second digit. This dissection will also expose the continuation of the ulnar nerve.

Arcus volaris profundus.—The deep volar arch is formed under the short muscles of the digits in the proximal third of the metacarpus, by the union of the volar interosseous artery and the volar branch of the radial artery. The radial artery gains the arch by passing under the short muscles of the first digit.

From the arch arise the *deep volar metacarpal arteries* (aa. metacarpeæ volares profundæ II, III, et IV) that run distalwards between the second and third, third and fourth, and fourth and fifth metacarpal bones. The third artery is the largest and most superficial.

At the distal end of the metacarpus the deep volar metacarpal arteries are connected with the superficial arteries of the same name.

N. ulnaris (ramus profundus).—The deep branch of the volar ramus of the ulnar nerve follows the ulnar artery into the palm and is there related to the deep volar arch. Filaments are supplied to the deep muscles of the palm, and three *deep volar metacarpal nerves* (nn. metacarpei volares profundi II, III, et IV) are furnished. Union of the deep volar metacarpal nerves and the superficial nerves of the same name (branches of the median) result in the formation of three *common volar digital nerves* (nn. digitales volares communes II, III, et IV), which terminate by division into proper volar digital nerves.

Dissection.—It now remains to examine the various joints of the limb. Remove the muscles and the remains of fascia, etc., and begin the dissection of the articulations with the shoulder-joint.

The Shoulder-Joint (*Articulatio humeri*).—The necessity for many or powerful ligaments in connection with the shoulder-joint is obviated by the numerous strong muscles closely surrounding the articulation. Indeed there is only a *joint-capsule* (capsula articularis) attached to the margin of the glenoid cavity of the scapula and to the head of the humerus. Strengthening bands leave the base of the coracoid process of the scapula and proceed to the tuberculum majus and tuberculum minus of the humerus. It will be noted that a membranous ligament stretches from the acromion to the capsule.

The capsule should be opened in order to allow investigation

of the extension of its synovial lining down the intertubercular sulcus in connection with the biceps tendon of origin.

The Elbow-Joint (*Articulatio cubiti*).—The term “elbow-joint,” strictly speaking, includes three joints: the humero-radial articulation (*articulatio humeroradialis*), the humero-ulnar articulation (*articulatio humeroulnaris*), and the proximal radio-ulnar articulation (*articulatio radioulnaris proximalis*).

The *joint-capsule* (*capsula articularis*), surrounding all three components of the joint, is strong in front where it is associated with the annular ligament of the radius, but weak and roomy behind where it is supported by the triceps and anconeus muscles.

The *medial collateral ligament* (*ligamentum collaterale mediale*) springs from the medial epicondyle of the humerus and divides into two parts. One limb is attached to the border of the radius, while the other is connected with both radius and ulna.

The *lateral collateral ligament* (*ligamentum collaterale laterale*) leaves the lateral epicondyle of the humerus, and also divides into two portions. One of these, the shorter and the stronger, ends on the lateral part of the head of the radius and blends with the annular ligament. The other, longer, weaker, and more diffuse, joins the border of the ulna.

The *annular ligament of the radius* (*ligamentum annulare radii*) is essentially a thickening of the joint-capsule on the flexor aspect of the articulation. Attached to the lateral part of the head of the radius and the lateral collateral ligament, it crosses over to unite with the tendons of insertion of the brachial and biceps muscles by which it is fixed to the ulna. From the middle of the ligament an offshoot, firmly adherent to the capsule, proceeds in a proximal direction to the humerus.

The *interosseous membrane* (*membrana interossea antibrachii*) consists of short fibres passing between the two bones of the forearm.

The Distal Radio-ulnar Joint (*Articulatio radioulnaris distalis*).—The joint between the distal ends of the radius and the ulna is enclosed in a joint-capsule that consists mainly of ligamentous bands on the dorsal and volar aspects of the joint.

The Carpal Articulations (*Articulationes carpeæ*).—The carpal joint is a complex collection of articulations that are divisible as follows:—(1) The *radiocarpal joint* (*articulatio radiocarpea*), (2) the *intercarpal joint* (*articulatio intercarpea*) between the two rows of carpal bones, (3) *interosseous articulations* (*articulationes interosseæ*) between the members of the same row of bones, and (4) the *carpometacarpal joint* (*articulatio carpometacarpea*).

A *joint-capsule* encloses the radiocarpal joint, passing from the distal end of the radius to the bones of the proximal row. The

dorsal part of the capsule is thin and membranous, while the volar part is thick and strong. In association with the volar part, moreover, there are two definite bands. One runs from the radius to the combined radial and intermediate bones, while the other, very oblique in direction, unites the ulna to the same carpal bone. Small bundles of fibres also end on the accessory bone.

A not very well-defined *lateral collateral ligament* joins the ulna to the ulnar bone of the carpus. A few fibres may be continued to the fifth metacarpal bone.

A much better marked *medial collateral ligament* passes from the styloid process of the radius to the tubercle on the radial-intermediate bone.

The accessory bone is held in position by five bands that connect it with (1) the ulna ; (2) the radial-intermediate ; (3) the ulnar ; (4) the fifth metacarpal bone ; and (5) the third and fourth metacarpal bones.

The individual bones of the carpus are joined together by dorsal, volar, and interosseous intercarpal ligaments.

The *dorsal ligaments* are six in number. One joins the two bones of the proximal row, and three unite the members of the distal row of bones. Of the remaining two, one runs from the ulnar to the fourth ; the other from the radial-intermediate to the second carpal bone.

The *volar ligaments* are also six and have the same connections as the dorsal ligaments, except that the more medial of the two joining the two rows of bones passes from the radial-intermediate to the second and third carpal bones.

The *interosseous ligaments* are concerned with the union of the different members of the same row of bones ; that is, there are no interosseous ligaments running from one row to the other.

The four members of the distal row of carpal bones are joined to the bases of the five metacarpal bones by dorsal and volar ligaments.

The remaining articulations of the manus are similar to the corresponding joints of the pes.

Dissection.—Clean the dorsal part of the chest-wall and the lumbar region. Note the cutaneous branches of the intercostal nerves and the vessels accompanying them.

The two dorsal serratus muscles demand first attention.

M. serratus dorsalis cranialis.—The cranial dorsal serratus muscle springs by a broad, thin aponeurosis from the ligamentum nuchæ and the spinous processes of the first six or seven thoracic vertebræ. The fibres run in a ventral and caudal direction to be inserted by digitations into the ribs from the second or third to the ninth or tenth.

M. serratus dorsalis caudalis.—The caudal dorsal serratus muscle arises from the lumbo-dorsal fascia. Its fibres have the same direction as those of the internal oblique muscle of the abdomen, with which it appears to be continuous. The insertion of the muscle is into the last three or four ribs.

Dissection.—Reflect the dorsal serratus muscles.

A powerful muscular mass lies in the groove formed by the transverse and spinous processes of the lumbar vertebræ. On a level with the last rib the mass divides into three muscles: iliocostalis, longissimus dorsi, and spinalis dorsi et cervicis.¹

M. iliocostalis.—The ilio-costal muscle leaves the common mass about the last rib, and has attachments by independent tendons to the ribs about their angles and the transverse processes of the last two or more cervical vertebræ. Each tendon passes over one or two ribs before finding insertion. Slips from all the ribs except the first four or five join the muscle as it runs along the wall of the chest.

M. longissimus dorsi.—The fibres of this powerful muscle arise from the ventral surface and crest of the ilium, and are attached to the transverse processes of the lumbar, thoracic, and last cervical vertebræ, to the spinous processes of the lumbar and thoracic vertebræ, and to the ribs.

M. spinalis (et semispinalis) dorsi et cervicis cannot be completely examined at the present time.

Dissection.—Remove the longissimus dorsi muscle. In doing so, observe the muscular branches of the dorsal rami of the intercostal and lumbar arteries.

M. multifidus.—A series of small muscles, larger in the lumbar than in the thoracic region, arise from the sacrum and the articular and transverse processes of the lumbar and thoracic vertebræ, and are inserted into the spinous processes of these vertebræ. Each muscle passes over one spinous process before its insertion.

M. submultifidus.—In the thoracic region it is customary to find yet shorter muscles underneath the multifidus. The bundles of the submultifidus muscle pass from the transverse process of a vertebra to the spinous process of the one immediately preceding it.

Mm. intertransversarii: Mm. interspinales.—Bands of muscular fibres pass between the transverse and spinous processes of the vertebræ.

Mm. levatores costarum.—The levators of the ribs are a series of small muscles arising from the transverse processes of the thoracic vertebræ. The fibres of each muscle run in a caudal and

¹ The comprehensive title *m. sacrospinalis* is often applied to the ilio-costal and the “longissimus” and “spinalis” muscles of the trunk and neck taken together.

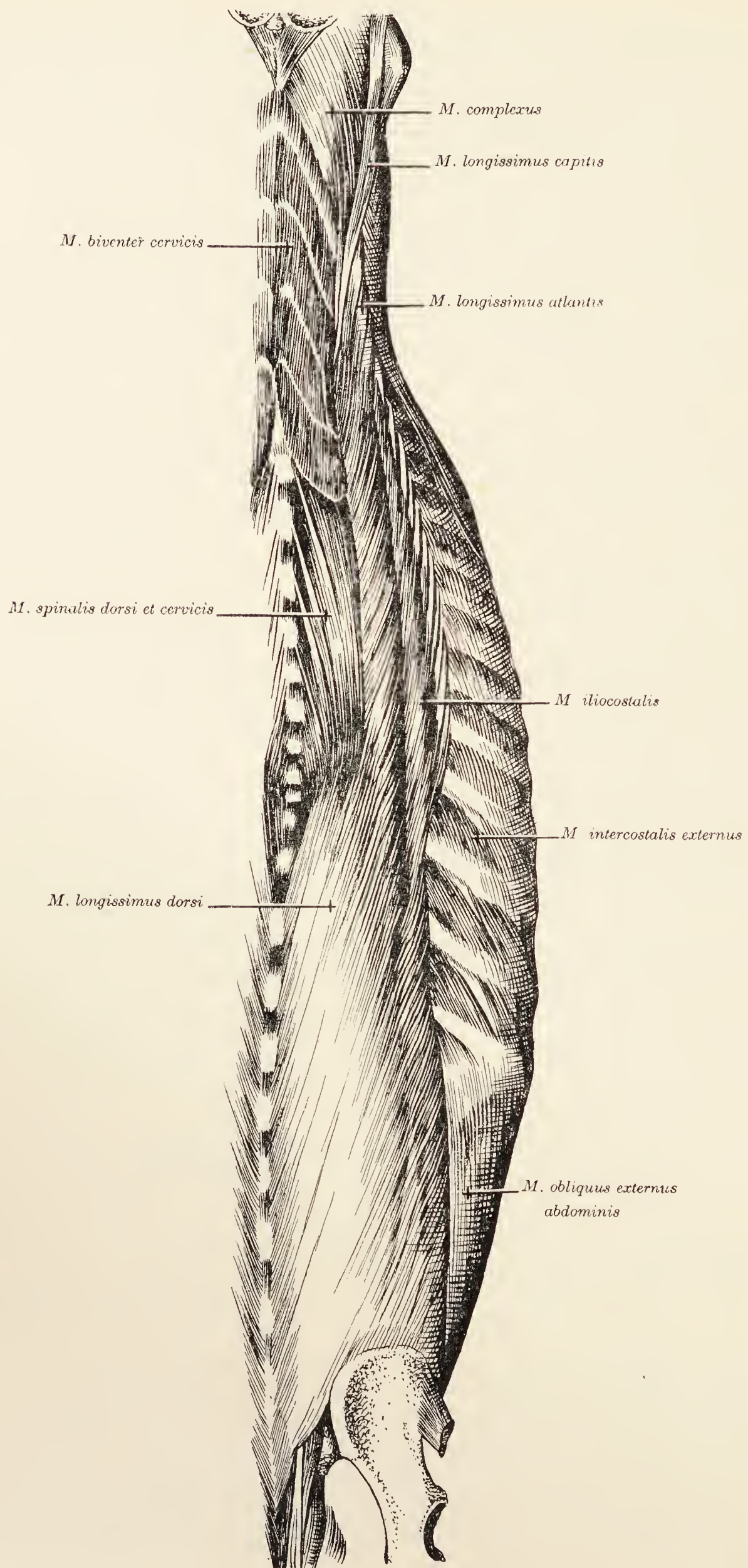

FIG. 62.—The muscles of the back.

ventral direction to be inserted into the cranial border of the rib succeeding the vertebra from which they have taken origin.

Dissection.—The muscles and nerves of the tail should now be cleaned and examined.

Mm. sacrococcygei dorsales.—The dorsal sacro-coccygeal muscles are two in number, a medial and a lateral. The medial muscle arises from the spinous processes of the lumbar, sacral, and first coccygeal vertebræ, and is inserted into the dorsal surface of the coccygeal vertebræ.

The lateral muscle springs from the articular processes of the last three lumbar and all the sacral vertebræ, and from the transverse process of the first coccygeal vertebra. Rounded tendons pass over several vertebræ and are inserted into the dorsal aspect of all the bones of the tail.

M. sacrococcygeus accessorius.—The accessory sacro-coccygeal muscle may possibly represent the intertransverse muscles of other regions. It is a rounded muscle lateral in position to the preceding and with origin from the dorsal border of the ilium, the lateral border of the sacrum, and the transverse process of the first coccygeal vertebra. The insertion is into the side of the tail vertebræ.

M. coccygeus.—The coccygeal muscle has already been examined.

Mm. sacrococcygei ventrales.—As on the dorsal, so on the ventral aspect of the tail, there are medial and lateral muscles.

The lateral ventral sacro-coccygeal muscle arises from the ventral face of the last lumbar vertebra, the sacrum, and the transverse processes of coccygeal vertebræ. By long tendons the muscle is inserted into the ventral surface of the bones of the tail.

The medial muscle springs from the ventral surface of the first and succeeding coccygeal vertebræ, and is inserted into the corresponding aspect of the tail vertebræ.

Nn. coccygei.—There are usually five pairs of coccygeal nerves, the dorsal and ventral branches of which unite to form two nerves on each side of the tail. These run along the coccygeal vertebræ under cover of the sacro-coccygeal muscles.

Dissection.—Reflect the skin from the ventral aspect of the neck and the mandibular region. Secure the previously detached manubrium of the sternum and the first costal cartilage, so as to keep the ventral cervical muscles on the stretch. Then clean the external jugular vein on that side from which the limb has been removed.

V. jugularis externa.—The external jugular, much larger than the internal vessel of the same name, is the main vein of the neck. Formed at the posterior border of the submaxillary gland

by the union of the external and internal maxillary veins, the external jugular crosses the surface of the sterno-cephalic muscle to assist the subclavian in the formation of the innominate vein.

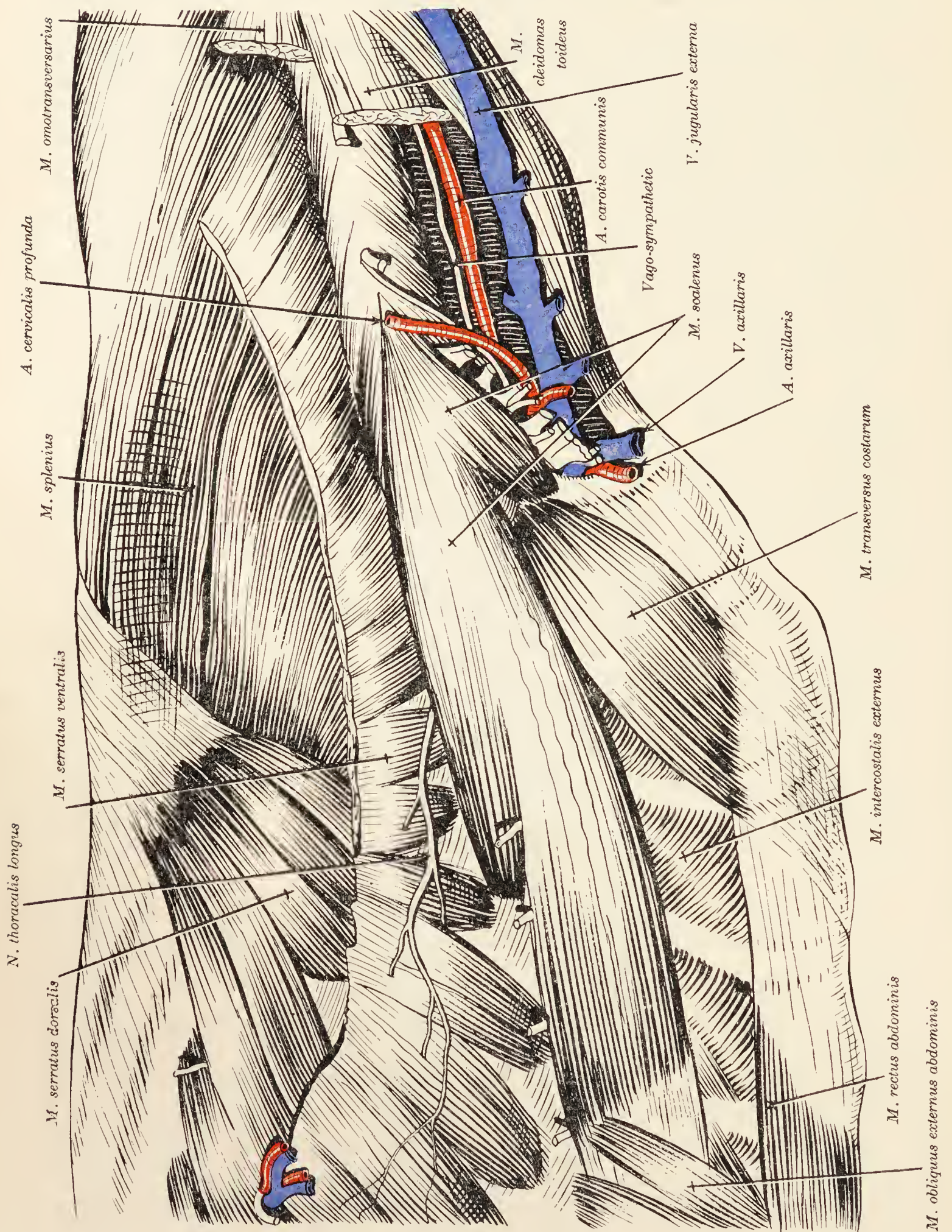

FIG. 63.—Dissection of the junction of the thorax and neck.

The following tributaries join the jugular at different points in its course: (1) Small veins from the skin; (2) a large and a small communicating branch from the cephalic vein of the arm; (3) the companion vein of the ascending cervical artery;

(4) the companion vein of the transverse scapular artery. Very commonly the two last named unite to form an omo-cervical trunk that, in its turn, joins the jugular.

V. maxillaris externa.—The external maxillary vein drains the blood from the face, the tongue, and the mandibular region. The main root is formed by the common facial vein, which will be found in the groove between the masseter and digastric muscles. About the ventral border of the submaxillary gland the facial vein receives the common trunk formed by the union of the lingual and sublingual veins, and then changes its name to that of external maxillary vein.

The lingual vein appears in the angle formed by the borders of the mylohyoid and digastric muscles, and is joined by a transverse vessel that passes across from one lingual vein to the other on a level with the body of the hyoid bone.

A group of lymph-glands (lymphoglandulæ submaxillares) are present about the point of junction of the facial vein and the common trunk of the lingual and sublingual veins.

V. maxillaris interna.—The internal maxillary vein is formed under cover of the parotid gland, and is only visible, at the present stage of the dissection, as it runs along the posterior border of the submaxillary gland to unite with the external maxillary vein.

Dissection.—Cut across the sterno-cephalic muscle a little distance from its sternal attachment and turn it aside. This will permit the demonstration of the common carotid artery, the internal jugular vein, the vagus, recurrent and sympathetic nerves, and certain muscles.

M. sternohyoideus.—The sterno-hyoid muscles of opposite sides of the neck lie in contact with each other in the middle line. Each takes origin from the manubrium of the sternum and is inserted into the body of the hyoid bone.

M. sternothyreoideus.—In the region of the sternum the sterno-thyroid muscle is almost completely covered by the preceding, but owing to a divergence of the two sterno-thyroid muscles they are exposed more and more in their course to the larynx.

The sterno-thyroid muscle has origin from the manubrium of the sternum and from the first costal cartilage, and is inserted into the posterior border of the thyroid cartilage about its middle.

It should be noted that, a short distance from their origins, the above muscles are crossed transversely by a tendinous intersection; and that at this line the two muscles of the same side of the neck are intimately connected with each other.

The nerve supply of the sterno-hyoid and sterno-thyroid muscles is largely from the ventral division of the first cervical nerve; but with this the descending branch of the hypoglossal nerve is blended. The composite nerve will be found running along the lateral border of the muscles.

V. jugularis interna.—The internal jugular vein is a vessel of small and variable size lying, in the main, lateral to the common carotid artery. Not only does the size of the vein vary in different individuals, but the two vessels of the same animal are not necessarily of the same calibre. The origin of the internal jugular is formed by the union of the occipital and inferior cerebral veins.

Accompanying the common carotid artery, the vein is close to the trachea on the right side of the neck, and to the œsophagus

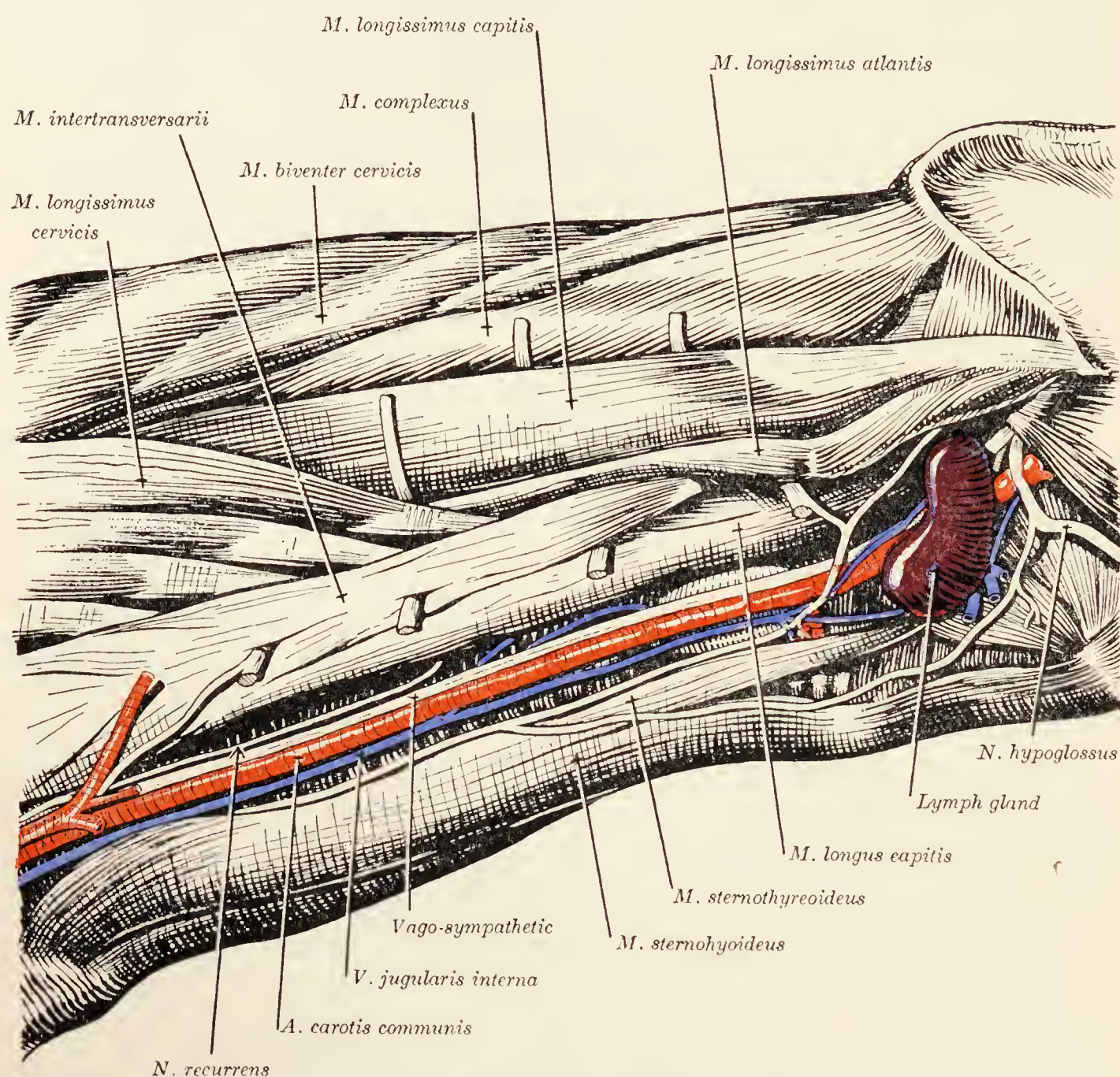

FIG. 64.—Dissection of the neck.

on the left. It ends by joining either the innominate vein or the external jugular of its own side. The internal jugular receives the cranial and caudal thyroid, muscular, tracheal, and œsophageal veins.

A. carotis communis.—The two common carotid arteries leave the brachio-cephalic at no very great distance from each other. The right artery runs obliquely across the ventral surface of the trachea, and then along the lateral face of this tube. The left artery has a similar relation to the trachea about the thoracic inlet, but in the neck is in contact with the œsophagus. Each

artery is in relation dorso-laterally with the combined trunk of the vagus and sympathetic nerves.

On a level with the wing of the atlas the common carotid divides into external and internal carotid and occipital arteries. The collateral branches of the artery are : (1) The *caudal thyroid artery*¹ (a. thyreoidea caudalis), a small vessel arising at the entrance to the chest and accompanying the recurrent nerve up the neck to assist in supplying blood to the thyroid gland ; (2) the *cranial thyroid artery* (a. thyreoidea cranialis), an artery of some size supplying the thyroid gland and contributing the *ascending pharyngeal artery* (a. pharyngea ascendens), *muscular* (rami musculares) and *glandular* (rami glandulares to the sub-maxillary gland) branches ; and (3) the *laryngeal artery* (a. laryngea), a small vessel ramifying in the larynx.

N. vagus et truncus sympathicus.—The thick nerve cord lying dorsal and lateral to the common carotid artery is formed on a level with the wing of the atlas by the union of the vagus nerve and the cervical trunk of the sympathetic. These are bound together by strong connective tissue.

N. recurrens.—The recurrent nerve, a branch of the vagus already encountered in the chest, follows the lateral border of the dorsal surface of the trachea and ends in the larynx (n. laryngeus caudalis). In the neck the nerve supplies branches to the trachea and œsophagus.

M. mylohyoideus.—Lying in the space between the two halves of the mandible, the mylo-hyoid is a flat, broad, thin muscle composed of transverse fibres arising from the mylohyoid line close to the alveolar border of the mandible. The fibres join a raphe in the middle line, as well as the symphysis of the mandible and the body of the hyoid bone.

Dissection.—Turn the manubrium of the sternum, with the muscles attached thereto, as far as possible towards the head, and so expose the trachea and œsophagus.

Trachea.—The trachea is an almost cylindrical tube extending from the larynx to a point opposite the fourth rib, where it divides into two bronchi. The lumen of the tube is not quite uniform on account of a certain amount of narrowing from the larynx to the thoracic entrance. Nor is the trachea absolutely in the middle line since there is some degree of inclination towards the right. At its commencement it is in contact dorsally with the œsophagus, but later this relation is exchanged for one with the longus colli muscle.

¹ Neither the occurrence nor the origin of this artery is constant. If present, it may arise from the brachio-cephalic, the left subclavian, or the ascending cervical artery.

Ventrally it is related to the sterno-cephalic muscle near the sternum, and to the sterno-hyoid and sterno-thyroid muscles throughout its whole cervical extent.

The skeleton of the trachea consists of a variable number (thirty-five to forty) of incomplete rings of cartilage (cartilagine tracheales) joined together by membranous annular ligaments (ligamenta annularia). The first tracheal cartilage is joined to the cricoid cartilage of the larynx by the crico-tracheal ligament (ligamentum cricotracheale) in series with the annular ligaments. The interruption in the continuity of each ring is placed at

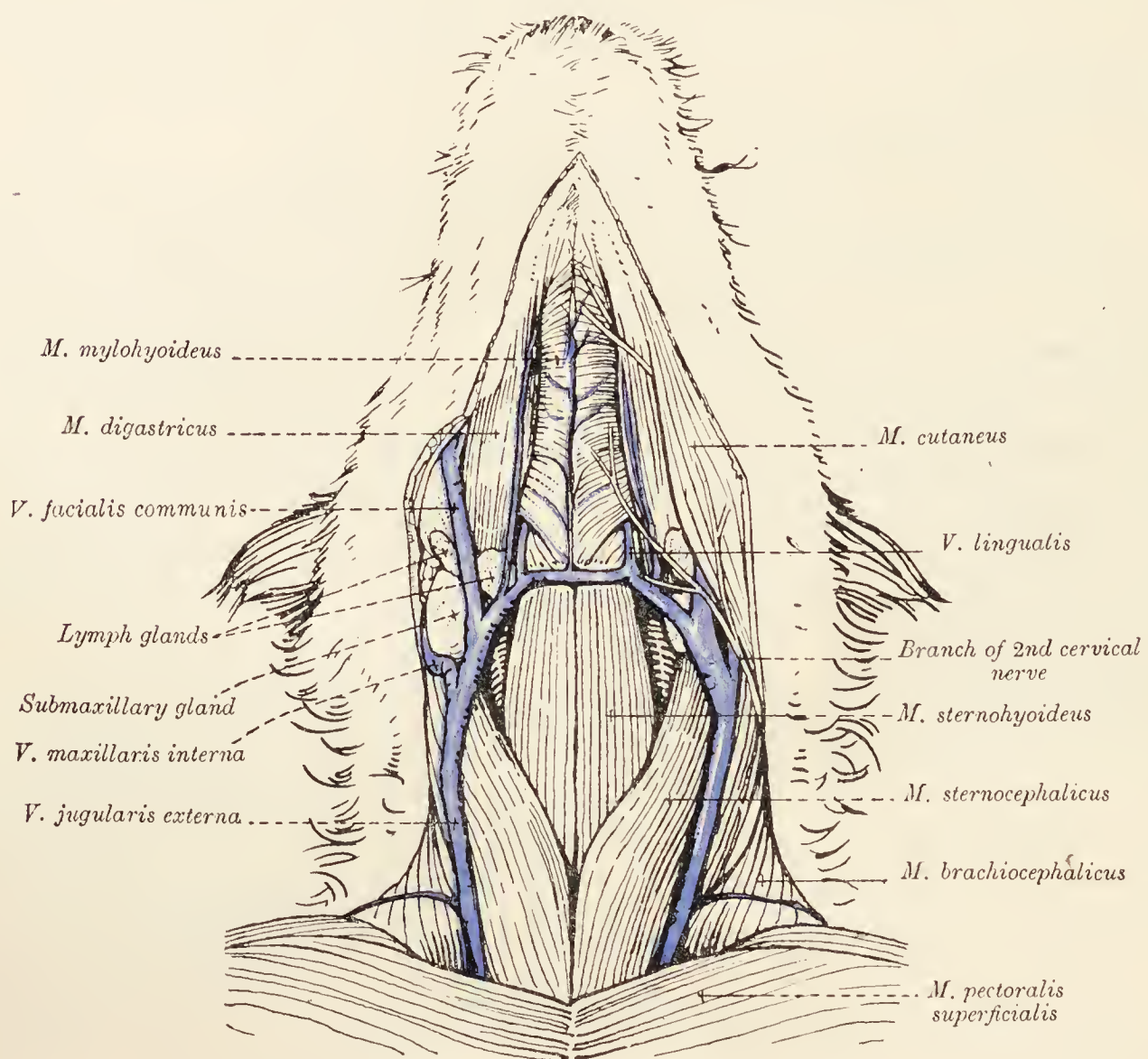

FIG. 65.—Dissection of the ventral aspect of the neck.

the dorsal part of the tube, where transverse muscular fibres occur. The interior of the trachea is lined by a mucous membrane.

The Œsophagus.—The œsophagus is that part of the alimentary canal which intervenes between the pharynx and the stomach. For descriptive purposes it is divided into cervical, thoracic, and abdominal parts (pars cervicalis: pars thoracalis: pars abdominalis). In the earlier dissections the thoracic and abdominal parts have been exposed and examined.

The cervical part is at first in the median plane and immediately dorsal to the trachea, but an inclination towards the left soon

becomes noticeable. At the entrance to the chest the œsophagus may be at a level even slightly ventral to that of the trachea.

The Thyroid Gland (*Glandula thyreoidea*).—One of the endocrine organs, the thyroid consists of two *lobes* (right and left) connected ventral to the trachea by an *isthmus* of variable dimensions. Frequently the isthmus is absent; but when present, it connects the more caudal part of the two lateral lobes. Each lobe is elongated, with narrow extremities, and lies on the lateral face of the trachea immediately behind the larynx (over six or seven tracheal rings). The lateral surface of each lobe is covered

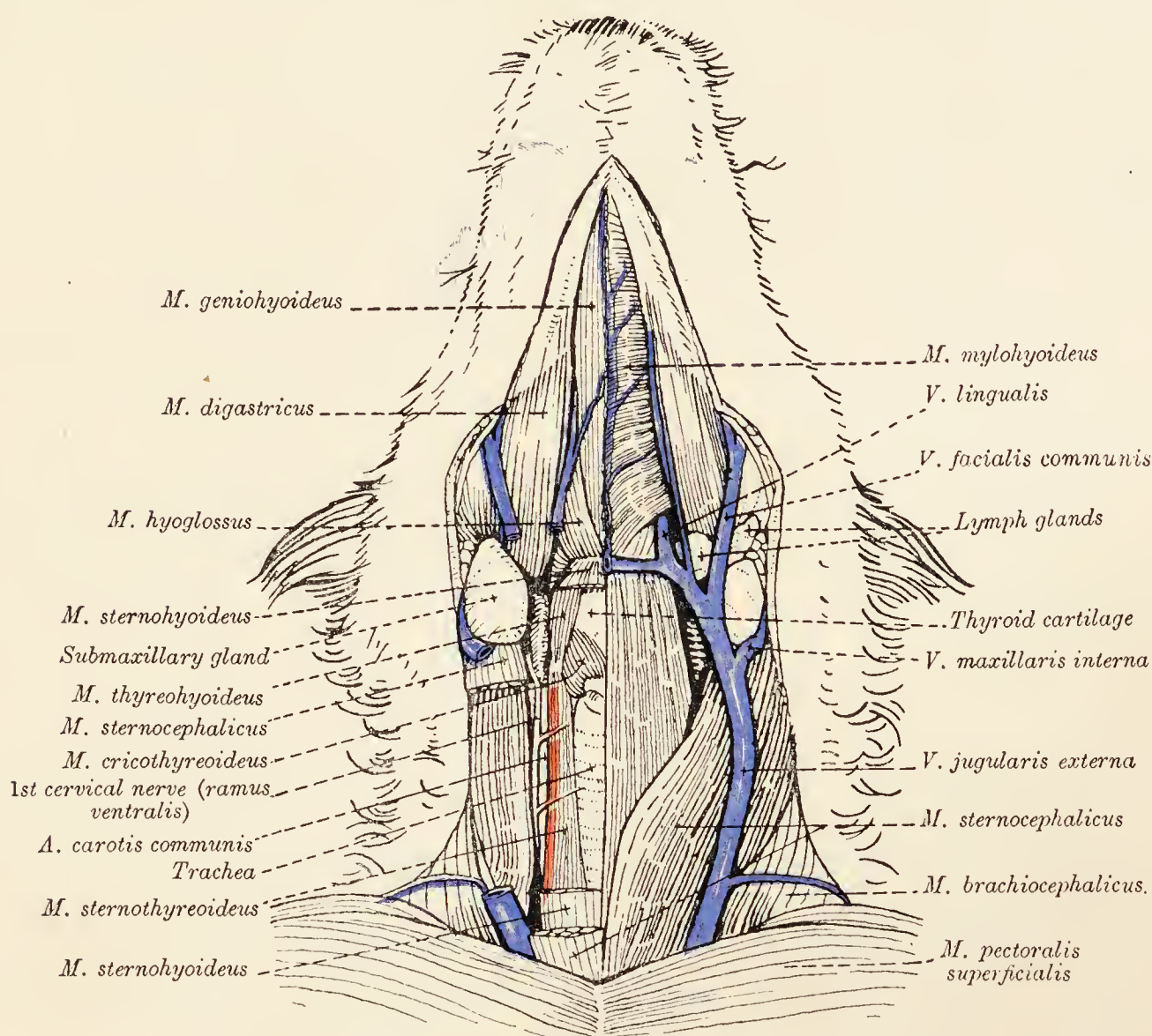

FIG. 66.—Dissection of the ventral aspect of the neck.

by the sterno-cephalic muscle, and its ventral border is in contact with the sterno-thyroid muscle.

In association with the thyroid gland are the *parathyroids*. These are small, rounded bodies, from a large pinhead to a millet-seed in size, one or two of which may be found about the anterior end and one or two on the deep face of the lobe of the thyroid.

Dissection.—Remove the skin from the ear and the parotid region. Clean the auricular nerves, vessels, and muscles.

The External Ear (*Auris externa*).—Before beginning the dissection of the muscles of the external ear, it is necessary

to have some knowledge of the cartilages to which they are attached.

The Cartilages of the Ear.—These are three in number—conchal, scutular, and annular. The *conchal cartilage* (cartilago auriculæ) is the largest, and forms the projecting, conspicuous part of the ear. Its form varies greatly with the breed of the dog ; but, generally speaking, it may be said to have a funnel-like or trumpet-shaped outline. The wide free part of the cartilage has two borders—anterior and posterior—meeting at the tip of the ear. In the lower half of the anterior border there is an irregular projection, the *spina helcis*, below which the border divides into the two *crura helcis*. At the lateral part of the narrow, basal portion of the cartilage is a curved, plate-like projection, the *tragus* ; and immediately behind this an irregular process, the *antitragus*. Below the tragus, and separated from it by a deep notch, is the definitely tubular and most proximal part of the conchal cartilage.

The *scutular cartilage* is in the form of a plate of irregular outline, and lies on the temporal muscle in front of the base of the conchal cartilage.

The *annular cartilage*, as its name implies, is ring-like in form. It is adherent to the margin of the external acoustic meatus of the temporal bone, and overlapped by the tubular proximal portion of the conchal cartilage.

The Muscles of the Ear.

M. scutularis.—Medial and anterior to the base of the ear is a thin sheet of muscle, the scutular muscle, divisible into two portions : (1) the *m. frontoscutularis*, springing from the zygomatic process of the frontal bone and from the orbital band ; and (2) the *m. interscutularis*, thinner than the preceding and continuous with the corresponding muscle of the other ear. The insertion of the scutular muscle is into the scutular cartilage.

Mm. auriculares anteriores.—These are three in number. The uppermost (most dorsal) continues the fronto-scutularis from the scutular cartilage to a fold of skin at the base of the anterior border of the conchal cartilage. The middle muscle of the group is very short, and connects the scutular and conchal cartilages. The lowest (most ventral) muscle has a broad tendinous origin from the fronto-scutularis, sometimes also from the zygomatic muscle, and is inserted into the antitragus.

M. auricularis inferior.—The inferior auricular muscle is narrow and long, and lies over the parotid and submaxillary glands. Arising from the fascia over the region of the larynx, its insertion is into the conchal cartilage close to that of the lowest anterior auricular muscle.

Mm. auriculares posteriores.—Three muscles fall within this group. One of them is the long levator; the others are the long and short abductors. The *long levator* rises from the mid-dorsal line of the neck, and is inserted into both conchal and scutular cartilages. The long levator is posterior to the interscutular muscle and in the same plane, and the two muscles are more or less continuous.

Dissection.—Reflect the scutular and long levator muscles.

Mm. auriculares superiores.—The superior group of muscles contains a short and a middle levator. The *short levator* arises from the scutular cartilage and passes to the conchal cartilage. The *middle levator* lies under cover of the interscutular and long levator muscles, and takes origin from the sagittal crest. The muscle divides into two parts, and its fibres are partly inserted into the conchal and partly into the scutular cartilage.

The *long abductor* muscle arises from the ligamentum nuchæ, and is inserted into the lateral aspect of the conchal cartilage.

Dissection.—Reflect the middle levator and long abductor muscles.

The *short abductor* takes origin from the occipital bone, and passes to the medial side of the base of the conchal cartilage.

Mm. auriculares profundi.—The deep auricular muscles consist of two rotators—long and short—placed underneath the scutular cartilage and running from this to the conchal cartilage.

M. tragicus.—The tragicus muscle is divided into two parts—lateral and medial. The lateral springs from the border of the mandible between the condyloid and angular processes, and the medial joins the tragus to the base of the conchal cartilage.

M. helix joins helix and antitragus.

M. transversus auriculæ is a band of fibres lying on the conchal cartilage close to the insertion of the long levator.

M. antitragicus consists of a few fibres placed immediately posterior to the attachment of the inferior auricular muscle, and runs from the tragus to the antitragus.

The Arteries of the Ear.

A. auricularis posterior.—The main artery of the external ear is the posterior auricular, a branch of the external carotid. Commencing on a level with the hyoid bone, this artery runs underneath the parotid gland to the base of the ear, and is distributed to the posterior and medial portions of the ear.

A. auricularis anterior.—The anterior auricular artery is a branch of the superficial temporal from which it is derived on a level with the zygoma. The vessel ramifies over the anterior and medial parts of the external ear.

The Nerves of the Ear

N. auricularis posterior.—The posterior auricular nerve leaves the seventh cerebral nerve under the parotid gland and divides into branches that follow those of the posterior auricular artery.

N. auricularis internus.—Also a branch of the seventh cerebral nerve, the internal auricular pierces the deep lateral part of the conchal cartilage in the interior of which it is distributed.

The auriculo-palpebral nerve supplies the anterior part of the ear. The great auricular nerve from the second cervical (already examined) is distributed over the lateral and posterior part of the ear; and occipital nerves from the first and second cervical pierce the long levator muscle close to its insertion into the scutular cartilage to spread out over the medial surface.

M. occipitalis.—Although not belonging to the ear, the occipital muscle may be examined at this stage of the dissection. The muscle is a narrow, thin band running longitudinally from the nuchal line of the occipital bone and the sagittal crest of the parietal into the fascia that is blended with the periosteum of the frontal bone.

The muscles of the dorsal part of the neck must now be examined.

M. splenius.—The splenius muscle is triangular, with its apex behind and its base at the occipital bone. The origin of the muscle extends as far back as the fifth or sixth thoracic spinous process, and is continued along the middle dorsal line throughout the cervical region. At first the origin is aponeurotic, but from the first or second thoracic spinous process forwards it is fleshy. The insertion of the muscle is into the occipital bone and mastoid part of the temporal bone.

About the level of the atlas the fibres of the splenius are closely connected with the tendon of the longissimus capitis muscle.

M. longissimus cervicis.—This muscle is immediately ventral to the splenius, and intimately connected with the longissimus dorsi. With an origin from the transverse processes of the first five or six thoracic vertebræ, its insertion is into the transverse processes of the last four or five cervical vertebræ.

Dissection.—Reflect the splenius by cutting through the entire length of its origin. Preserve the branches of the cervical nerves. Then reflect the longissimus cervicis by a transverse incision about the middle of the muscle.

M. longissimus capitis. M. longissimus atlantis.—These two muscles are readily separated, but are better considered together. The *longissimus capitis* muscle arises from the transverse processes of three or four thoracic vertebræ and from the last three or four cervical articular processes. By union with the splenius the

muscle obtains an insertion into the mastoid part of the temporal bone.

The *longissimus atlantis* is a very much smaller muscle than

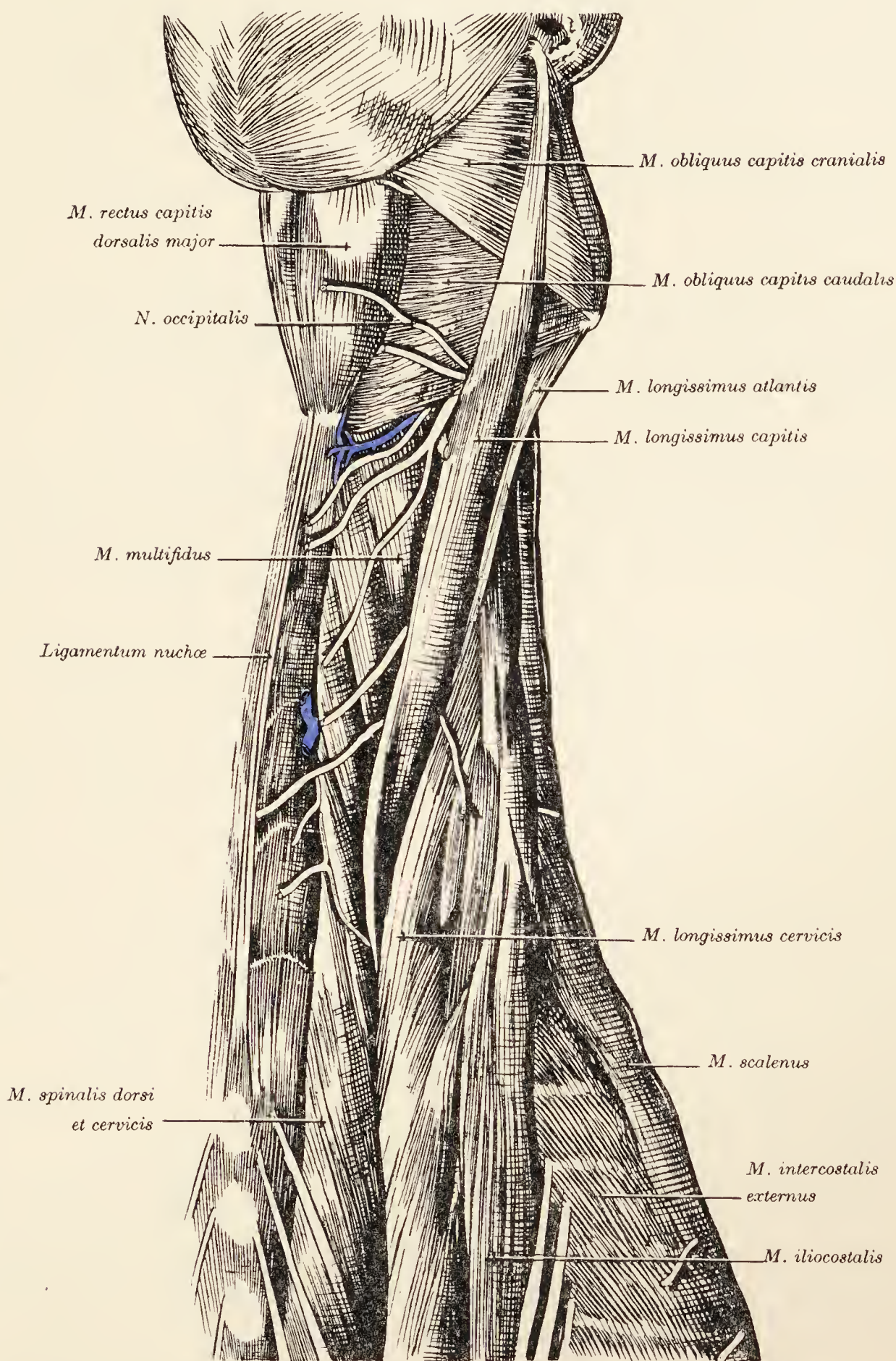

FIG. 67.—The deep muscles of the neck.

the preceding, and passes from the third, fourth, fifth, and sixth cervical articular processes to the wing of the atlas.

M. semispinalis capitis.—Dorsal and medial to the preceding in position, the semispinalis muscle of the head consists of two parts—*m. biventer cervicis* and *m. complexus*. The former is

readily distinguished by the presence of four oblique tendinous intersections. This muscle arises from the spinous processes of the second to the fourth or fifth, and from the transverse processes of the fourth, fifth, and sixth thoracic vertebræ, as well as from the ligamentum nuchæ. The complexus muscle has its origin from the transverse processes of the first two or three thoracic vertebræ, and from the articular processes of the last five cervical vertebræ.

The two parts of the semispinalis muscle may or may not join about the level of the atlas. In any case they are inserted into the occipital bone.

Dissection.—Cut across the complexus muscle on a level with the joint between the atlas and the epistropheus. Free the biventer cervicis muscle from its origin and turn it towards the head. In reflecting these two muscles the large dorsal primary divisions of the cervical nerves will be observed between the complexus and multifidus muscles.

M. spinalis (et semispinalis) dorsi et cervicis.—This muscle, as has previously been noted, is continuous with the longissimus dorsi. It receives a bundle of fibres from the first thoracic vertebra, and is attached to the articular and spinous processes of the last six cervical vertebræ.

M. multifidus cervicis.—The multifidus of the neck is a continuation of the already examined multifidus muscle of the back, but is much better developed. It consists of four or five bundles that run from the articular processes of the last four or five cervical vertebræ to the spinous processes of the second, third, fourth, and fifth vertebræ of the neck.

The dorsal divisions of the cervical nerves appear at the lateral border of the muscle and lie on its superficial surface.

Mm. intertransversarii.—The intertransverse muscles of the neck are double, with the ventral primary divisions of the cervical nerves passing between their dorsal and ventral portions.

Mm. interspinales.—Small muscles occupy the intervals between the spinous processes of the cervical vertebræ.

Ligamentum nuchæ.—The ligament of the nape of the neck is in the form of a flattened, elastic cord extending from the spinous process of the epistropheus to the tip of the spinous process of the first thoracic vertebra, where it is continuous with the supraspinal ligament.

In the half next to the epistropheus there is no difficulty in showing that the ligament consists of separable right and left cords ; but towards the thoracic attachment separation is not easy.

Immediately behind the occipital bone there is a group of muscles, the straight and oblique muscles of the head, that connect the atlas and epistropheus to the skull. With these are associated two occipital nerves and branches of the occipital vessels.

M. rectus capitis dorsalis major.—The larger dorsal straight muscle of the head is flat and in contact with its fellow of the opposite side. With an origin from the spinous process and possibly also from the adjacent part of the caudal articular process of the epistropheus, its insertion is into the occipital bone immediately ventral to the insertion of the semispinalis capitis.

A separable part of the muscle (m. rectus capitis dorsalis medius) arises from the anterior extremity of the spinous process of the second cervical vertebra.

Dissection.—Reflect the rectus capitis dorsalis major muscle.

M. rectus capitis dorsalis minor.—This is a small muscle passing from the anterior border of the dorsal arch of the atlas to the occipital bone.

M. obliquus capitis caudalis.—Of the two oblique muscles of the head the more caudal is the larger. A powerful muscle springing from the whole of the spinous process of the epistropheus, its fibres run obliquely forwards and outwards to be inserted into the wing of the atlas.

M. obliquus capitis cranialis.—Smaller than the preceding, this muscle arises from the anterior and lateral border of the wing of the atlas, runs obliquely forwards and inwards, and is inserted into the mastoid process of the temporal bone.

Nn. occipitales.—Of two nerves associated with the occipital region, one, the larger, is derived from the second cervical, and runs for a distance in a dorsal direction between the complexus and the caudal oblique muscle of the head. Turning forwards, it pierces the biventer muscle to gain the deep face of the long levator of the ear. It has already been observed to pierce the latter muscle close to the scutular cartilage.

The smaller of the two occipital nerves is a branch of the first cervical. It appears between the cranial and caudal oblique muscles of the head, pierces the biventer muscle and accompanies the larger occipital nerve.

Dissection.—Reflect the longissimus capitis and longissimus atlantis muscles. Remove the caudal oblique muscle of the head and the intertransverse muscles in order to show the vertebral vessels and the main trunk of the second cervical nerve.

A. vertebralis.—The vertebral artery is a branch of the subclavian. After leaving the chest, the artery enters the interval between the longus colli and scalenus muscles and gains the transverse foramen of the sixth cervical vertebra. After traversing the foramina in the transverse processes of the cervical vertebræ from the sixth to the first, a union is effected under the wing of the atlas with a branch of the occipital artery.

The dissection of the face should begin with an examination of the external parts of the eye.

The Eyelids (*Palpebræ*).—The eyelids, using the term in the more usual sense, are two in number: upper (*palpebra superior*) and lower (*palpebra inferior*); but to these must be added a much less obvious third eyelid (*palpebra tertia*). The upper and lower eyelids may be described as membranous curtains arranged for the protection of the eye. The upper lid is the larger and the more movable, and is provided with a special muscle, the *m. levator palpebræ superioris*, by which it is raised. Each lid has an outer surface (*facies anterior palpebræ*) covered with hair-bearing skin, and an inner surface (*facies posterior palpebræ*) applied to the eyeball and rendered smooth by the *conjunctiva*, a membrane continued from the lid on to the front of the eyeball.

The free borders of the lids bound the *palpebral fissure* (*rima palpebrarum*), which is in the form of a narrow slit when the lids are closed, but assumes an elliptical outline when the eye is opened. Well-developed eyelashes (*cilia*) are present on the free border of the upper eyelid, and more especially in its lateral half. The lower lid, on the contrary, lacks definite eyelashes. The two lids are joined at the lateral and medial *commissures* (*commissuræ palpebrarum lateralis et medialis*). The angles bounded by the commissures are both acute, and in the neighbourhood of the medial commissure the eyelids circumscribe a space, the *lacus lacrimalis*, in which is a rounded body, the *lachrymal caruncle* (*caruncula lacrimalis*). On the margins of the lids near the medial commissure are the small *puncta lacrimalia*, upper and lower, leading into the *lachrymal ducts* (*ductus lacrimales*), by which the tears are drained from the eye.

Each eyelid contains a framework of fibrous tissue, the *tarsus*, much better developed in the upper than in the lower lid. A sphincter muscle (*m. orbicularis oculi*) is associated with the eyelids, and can be exposed by the removal of the skin over them. In addition, the upper lid and the region of the eyebrow contain muscular fibres that corrugate the eyebrow (*m. corrugator supercilii*), and the thin malar muscle (*m. malaris*) is connected with the lower lid.

The third eyelid consists of a pigmented semilunar fold of conjunctiva, the *membrana nictitans*, easily demonstrated near the medial commissure, and a piece of cartilage (*cartilago palpebræ tertiæ*), which will be examined along with the other contents of the orbit.

Before the skin is removed from the face a preliminary examination should be made of the lips.

The two *lips* (labia oris) are not alike. In all dogs the upper is the better developed and the more mobile, and overhangs the lower. In some breeds the overlapping is considerable. The upper lip, moreover, carries a small central area devoid of hairs, and is marked in the middle line by a deep, vertical groove, the *philtrum*. In some breeds there is also a notch of varying depth indenting its free edge in the middle line. Behind the level of the canine tooth the free margin of the lower lip is usually sharp and dentated. Both lips are provided with strong tactile hairs.

Dissection.—Remove the skin from the face and proceed to examine the underlying muscles. The nerves and vessels of the face must be carefully preserved.

M. zygomaticus.—A narrow, band-like muscle arising from the scutular cartilage of the ear, the zygomatic crosses the face obliquely and is inserted at the angle of the mouth.

M. risorius.—The risorius muscle is merely that portion of the cutaneous muscle of the face which lies in the region of the angle of the mouth and is inserted close to the termination of the zygomatic muscle.

M. quadratus labii superioris.—Covering the side of the nose, the quadrate muscle is divisible into three parts: (1) *M. nasolabialis*, with fibres arising from the maxillary and frontal bones, in the neighbourhood of the medial commissure of the eye, and from the frontal fascia, to end in the substance of the upper lip; (2) *m. malaris*, thin and connected with the foregoing at its origin, where it blends also with the orbicular muscle of the eye, and confused with the buccinator muscle at its insertion; (3) *m. levator labii superioris proprius*, with an origin from the maxillary bone in the region of the infraorbital foramen, and an insertion, by a number of small tendons, about the nostril and into the upper lip.

M. caninus.—Below the proper levator of the upper lip in position, the canine muscle arises from the maxilla below and in front of the infraorbital foramen and is inserted into the upper lip.

M. buccinator.—The buccinator muscle consists of two strata: (1) The superficial stratum extends from the level of the border of the masseter muscle to the commissure of the lips. It consists of fibres, arranged in a pennate manner, arising from the maxilla and the mandible about the level of the second and third cheek teeth, and converging on a longitudinal raphe. (2) The deeper layer is composed chiefly of longitudinal fibres that arise from the maxillary tuber.

M. orbicularis oris.—A poorly-developed sphincter muscle is contained within the substance of the lips.

Mm. incisivi.—The upper and lower incisive muscles are best

demonstrated by removing the mucous membrane from the inside of the lips. In dissecting the upper incisive muscle of each side a large branch of the infraorbital nerve is exposed.

The muscles consist of bundles of fibres passing into the lips from the incisive bone and the mandible on a level with the second and third incisor and the canine teeth.

M. masseter.—The masseter muscle is powerful and lies over the mandible ventral to the zygomatic arch. A complete examination should be postponed.

The Parotid Gland (*Glandula parotis*).—The parotid gland of the dog is relatively small. Irregularly triangular in outline, with a base notched and embracing the ear and an apex overlying the submaxillary gland, it is lodged in a depression bounded by the base of the external ear, the masseter muscle and the wing of the atlas. The lateral surface of the gland is covered by the cutaneous and inferior auricular muscles ; while its deep or medial surface covers the facial nerve, the internal maxillary vein, the base of the external ear, part of the digastric muscle, and part of the submaxillary gland. The auricular vein runs along its posterior border.

Beginning at the anterior border and close to the apex of the gland, and formed by the union of a number of smaller ducts, the *parotid duct* (ductus parotideus) crosses the surface of the masseter muscle, pierces the cheek, and opens into the mouth on a level with the third maxillary premolar tooth.

N. facialis.—The facial, or seventh cerebral nerve attains a superficial position by emerging between the border of the mandible and the parotid gland. The following are its superficial branches : (1) The *auriculo-palpebral nerve* (n. auriculopalpebralis), which divides into a temporal ramus (ramus temporalis), supplying the front part of the ear, and a zygomatic ramus (ramus zygomaticus). The latter crosses the zygomatic arch, furnishes twigs to both eyelids, and ends on the side of the nose, where it arrives by curving round the medial side of the eye. (2) The *dorsal buccal nerve* (n. buccalis dorsalis) crosses the surface of the masseter muscle and ends in the upper lip ; while (3) the *ventral buccal nerve* (n. buccalis ventralis) follows the ventral border of the muscle and ends in the lower lip. A considerable amount of intercommunication takes place between branches of the two buccal nerves. (4) The smallest superficial branch of the facial nerve—the *cervical branch* (ramus colli)—pierces the parotid gland and joins the cutaneous cervical nerve from the second spinal nerve.

N. trigeminus.—The trigeminal, or fifth cerebral nerve, has not long left the brain before it divides into three parts—the ophthalmic, maxillary, and mandibular nerves—all of which

supply branches that should be sought at this stage of the dissection.

N. ophthalmicus.—Two branches of the ophthalmic nerve become superficial about the eye: (1) The *frontal nerve* (n. frontalis) leaves the orbit by bending round the orbital band—a fibrous cord stretching from the zygomatic to the frontal bone—and is expended in the upper eyelid and its neighbourhood, where it assists in the formation of the anterior auricular plexus; (2) the *infratrochlear nerve* (n. infratrochlearis) appears medial to the eye.

N. maxillaris.—The maxillary nerve furnishes four branches—two small and two large—to the face: (1) The *lacrimal nerve* (n. lacrimalis) leaves the orbit lateral to the point of exit of the frontal nerve, and plays a part in the formation of the anterior auricular plexus; (2) the *zygomatic nerve* (n. zygomaticus) is quite small, emerges from the orbit close to the lateral commissure of the eyelids and ends mainly in the lower eyelid; (3) the two large *infraorbital nerves* (nn. infraorbitales) leave the foramen of that name and spread out in the substance of the upper lip and nose. They will receive further attention at a later stage.

N. mandibularis.—The mandibular nerve contributes three branches to the face: (1) The *auriculo-temporal nerve*¹ (n. auriculo-temporalis) bends round the border of the mandible and divides into auricular, temporal and malar branches; (2) the *mental nerve* (n. mentalis) leaves the foramen of the same name and supplies the lower lip; (3) the *buccinator nerve* (n. buccinatorius) becomes visible at the anterior border of the masseter muscle and ends in the cheek and lower lip, some of its branches joining the plexus formed by the buccal nerves derived from the seventh cerebral nerve.

A. facialis.—The facial artery will be found in a groove bounded by the masseter and digastric muscles. Its branches are the *inferior labial artery* (a. labialis inferior), the *angular artery of the mouth* (a. angularis oris), and the *superior labial artery* (a. labialis superior), which ramify in the parts indicated by their names.

A. infraorbitalis.—The infraorbital artery leaves the homonymous foramen along with the large nerves of the same name, and terminates in *dorsal nasal* (a. dorsalis nasi) and *lateral nasal* (a. lateralis nasi) branches.

A. transversa faciei.—The transverse facial artery, a branch of the superficial temporal, is usually a very small vessel and crosses the surface of the masseter muscle.

V. facialis communis: v. maxillaris externa.—The common facial results from the union of the superficial facial and reflex veins. The former begins at the junction of the dorsal nasal

¹ Sometimes called the *superficial temporal*.

and angular vein of the eye, receives the lateral nasal, malar and superior labial vessels, and has a communication with the superficial temporal vein.

The reflex vein (sometimes called the deep facial) drains the region of the orbit and the pterygo-palatine fossa, and joins the superficial facial at the anterior border of the masseter muscle.

The common facial vein lies along the inferior border of the masseter muscle and, near its origin, is joined by a common trunk formed by inferior labial and buccinator veins. At the lower border of the submaxillary gland the common facial unites with a vein produced by the union of the lingual and sublingual veins and a vessel that drains the larynx and pharynx. Thus the external maxillary vein is formed.

Dissection.—The parotid gland must now be removed with great care. When this has been done, the origin of those branches of the facial nerve that have recently been examined in the dissection of the face will be exposed.

M. masseter.—The powerful masseter muscle completely fills the considerable depression ventral to the zygomatic arch. Very tendinous in structure, its origin is from the whole of the ventral border and the immediately adjacent medial surface of the zygomatic processes of the zygomatic and temporal bones. On account of a difference in the direction of its fibres at different depths, the muscle may be divided into three imperfectly separated strata. The most superficial fibres run backwards and downwards; the middle stratum has practically vertical fibres; and in the deepest stratum the direction of the fibres is downwards and forwards.

The masseter muscle is inserted into the whole of the fossa on the lateral surface of the mandible, the ridges bounding the fossa, the angular process, and a ridge continued in an anterior direction from this process.

In the dissection of the masseter muscle care must be exercised to preserve its nerve of supply—the masseteric nerve (n. massetericus)—a branch of the mandibular, which reaches the muscle by way of the mandibular notch, and is most easily found between the middle and deep strata of the muscle.

Dissection.—The temporal muscle is covered by a strong temporal fascia attached to the margins of the temporal fossa, and particularly thick at its attachment to the zygomatic arch. Make an incision along the border of the arch, and turn the fascia upwards. In doing this, some fibres of the muscle that arise from the deep face of the fascia will have to be divided. The fascia should be removed completely. The superficial temporal vessels will be exposed in the process.

With bone forceps snip through the zygomatic arch close to the mandibular articulation, and, at its other end as close as possible to the orbit. The piece of bone, with the remains of the masseter muscle attached thereto, must be removed.

M. temporalis.—The powerful temporal muscle, mixed with much tendinous tissue, arises from the whole of the temporal fossa, which it fills completely. In addition to the bony origin, some fibres spring from the orbital band and the temporal fascia.

The insertion of the muscle into the coronoid process of the mandible is rendered somewhat indefinite by confusion with the masseter.

A. temporalis superficialis.—The superficial temporal artery is one of the two terminal branches of the external carotid. Crossing the posterior end of the zygomatic process of the temporal bone, it pierces the temporal fascia and runs towards the frontal bone approximately parallel to the zygomatic arch and in close relationship with the temporal muscle. Terminal twigs supply the frontal region and both eyelids.

The collateral branches of the artery are as follows: (1) *Transverse facial artery* (a. transversa faciei), a small vessel already encountered on the surface of the masseter muscle; (2) *anterior auricular artery* (a. auricularis anterior), leaving the parent vessel as this crosses the zygomatic arch, and terminating in the muscles and skin over the medial and anterior parts of the external ear; (3) in addition, there are small branches that end in the parotid gland, the masseter and other muscles, and the skin.

V. temporalis superficialis.—The superficial temporal vein is arranged in conformity with the artery.

Dissection.—The following dissection must be performed on *one side of the head only*. With a saw or bone-forceps separate the coronoid process from the rest of the mandible, and then cut through the bone on a level with the first premolar tooth. Liberate the insertion of the digastric muscle from the bone, and carefully pass the knife through the muscles, etc., attached to the medial surface of the mandible, keeping the edge of the knife as close to the bone as possible. Disarticulate the mandibular joint, bearing in mind the close relationship that exists between the joint and the internal maxillary artery. Remove the piece of mandible the foregoing operations have isolated.

This dissection involves the partial destruction of the pterygoid muscles and the inferior alveolar vessels and nerve; but the dissector will have an opportunity later of examining these on the other side of the head.

Note the presence of the mylo-hyoid nerve—a branch of the mandibular nerve—and the sublingual vessels.

Now turn the mylo-hyoid muscle downwards as far as possible.

The Submaxillary Gland (*Glandula submaxillaris*).—The submaxillary gland is a rounded, yellowish object, placed between the digastric muscle and the wing of the atlas on a level slightly deeper than that of the parotid gland. While being the least distinctly lobulated of all the salivary glands, the submaxillary, in consequence of a strong fibrous capsule, is the most definite in form.

In contact with the lateral surface of the gland are the narrow, ventral end of the parotid, the inferior auricular and cutaneous

muscles, the ramus colli of the facial nerve, and the cutaneous nerve from the second cervical. This surface, moreover, is not infrequently traversed by a shallow groove in which the internal maxillary vein is lodged. The medial surface is moulded upon the sterno-cephalic and digastric muscles.

The *submaxillary duct* (ductus submaxillaris) leaves the medial surface of the gland and crosses the digastric muscle under cover of the sublingual gland. Then, accompanying the larger sublingual duct over the stylo-glossal muscle, it finally opens into the mouth on a poorly marked elevation—the *sublingual caruncle* (caruncula sublingualis)—by the side of the frænulum of the tongue.

The Sublingual Gland (*Glandula sublingualis*).—The sublingual gland is elongated, narrow, reddish in hue, and stretches from the submaxillary gland, with which it is in intimate contact, to about the level of the third premolar tooth. Two parts are readily distinguished: (1) a larger, thicker posterior portion; and (2) a much smaller, thin, and narrow anterior part.

The posterior portion (gl. sublingualis monostomatica) lies between the digastric, pterygoid, and masseter muscles and a part of the mandible. Its duct (ductus sublingualis major) runs along the surface of the stylo-glossal muscle, in company with and somewhat dorsal to the submaxillary duct, in common with which it opens into the mouth.

The feebly developed anterior portion of the sublingual gland (gl. sublingualis polystomatica) lies between the mylo-hyoid muscle and the mucous membrane of the mouth, and is occasionally slightly overlapped by the posterior portion, from which it can only be distinguished by its somewhat paler colour. The lingual nerve crosses the lateral surface of this part of the sublingual gland obliquely. There are several (eight to twelve) smaller sublingual ducts (ductus sublinguales minores).

Dissection.—Remove the submaxillary and sublingual glands and clean the muscles, vessels, and nerves on the side of the tongue, pharynx, and larynx.

M. digastricus.—Inasmuch as this muscle has only one fleshy belly in the dog, the name “digastric” is apt to mislead. The strong muscle arises from the jugular process of the occipital bone, and is inserted into the medial surface and ventral border of the mandible.

M. stylohyoideus.—A thin and narrow fleshy slip crosses the surface of the digastric muscle. This is the stylo-hyoid muscle, which has an attenuated tendinous origin from the region of the union of the hyoid with the temporal bone, and an insertion into the body of the hyoid bone.

M. styloglossus.—Long and flat in form, the stylo-glossal muscle lies medial to the digastric muscle and along the side of the tongue. Arising from the great cornu of the hyoid bone, its fibres are lost in the substance of the tongue.

M. genioglossus.—The right and left genio-glossal muscles are in contact with each other in the median plane of the head. The ventral border of each muscle extends from the symphysis of the mandible to the body of the hyoid bone, and from it the fibres radiate into the substance of the tongue. A better opportunity for examining the hyoid attachment will be afforded at a later stage of the dissection.

M. hyoglossus.—The hyo-glossal muscle is flat, and lies on the side of the base of the tongue, lateral to the genio-glossal and genio-hyoid muscles. Arising from the lateral surface of the thyroid cornu and the end of the body of the hyoid bone, its fibres run upwards and towards the tip of the tongue, medial to those of the stylo-glossal muscle.

M. geniohyoideus.—The genio-hyoid muscle has its origin in the neighbourhood of the symphysis of the mandible, and its fibres run longitudinally to the body of the hyoid bone, into which they are inserted.

M. thyreohyoideus.—The thyro-hyoid muscle springs from the thyroid cornu of the hyoid bone and is inserted to an oblique line on the lateral surface of the lamina of the thyroid cartilage.

N. lingualis.—Since it is the largest branch, the lingual may be regarded as one of the terminals of the mandibular nerve. Its fibres reach the mucous membrane of the tongue by crossing the pterygoid muscles in the first place, and then the stylo-glossal muscle, the submaxillary and major sublingual ducts, and the anterior portion of the sublingual gland. Laterally the nerve is covered by the mylo-hyoid muscle.

N. facialis.—The facial nerve leaves the facial canal by the stylo-mastoid foramen and follows the upper border of the digastric muscle to the border of the ramus of the mandible. The origins of three branches must now be determined; namely, the posterior and internal auricular nerves, the distribution of which has already been ascertained, and the *digastric nerve* (n. (ramus) digastricus) that supplies the like-named muscle.

Another branch of the facial nerve, the *chorda tympani*, must also be noted. Arising within the temporal bone, this small nerve emerges by the petro-tympanic fissure, crosses the internal maxillary artery before this vessel enters the alar canal, and joins the lingual nerve on the lateral face of the internal pterygoid muscle.

N. hypoglossus.—After leaving the cranium by the hypoglossal foramen, the hypoglossal or twelfth cerebral nerve is connected

for a distance with the accessory nerve. Medial to the origin of the digastric muscle, it crosses the external carotid artery laterally and comes into contact with the lingual artery. The nerve and the artery travel together as far as the border of the hyo-glossal muscle, where they part company for a time ; the nerve continuing lateral to the muscle, the artery disappearing medial to it. Having passed the muscle, the two structures (as well as the lingual vein)

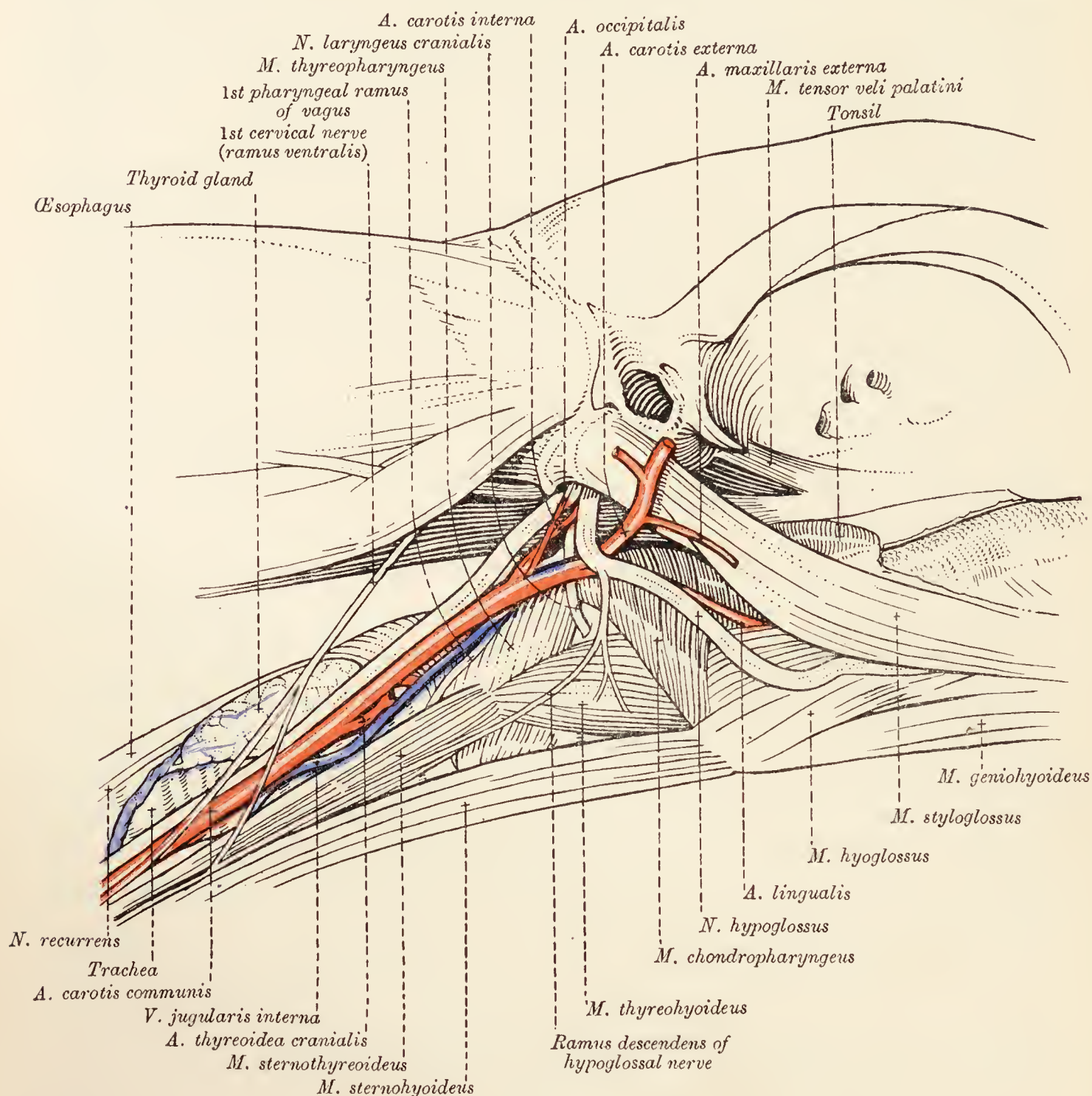

FIG. 68.—Dissection of the region of the pharynx and larynx.

once again come together and travel side by side towards the tip of the tongue.

The following are the branches of the hypoglossal nerve : (1) Filaments connecting the nerve with the pharyngeal plexus, the cranial cervical sympathetic ganglion, and the first pharyngeal branch and ganglion nodosum of the vagus ; (2) a descending branch (ramus descendens) leaving the parent nerve immediately it has crossed the external carotid artery, to run obliquely over the pharynx and larynx and join the ventral branch of the first

cervical nerve. Filaments are contributed to the thyro-hyoid, sterno-hyoid, and sterno-thyroid muscles ; (3) terminal branches of the hypoglossal nerve supply all the muscles of the tongue.

A. carotis communis.—The common carotid artery terminates on a level with the thyroid cartilage by dividing into three vessels of unequal size, namely, the occipital, the internal carotid, and external carotid arteries. The occipital and internal carotid

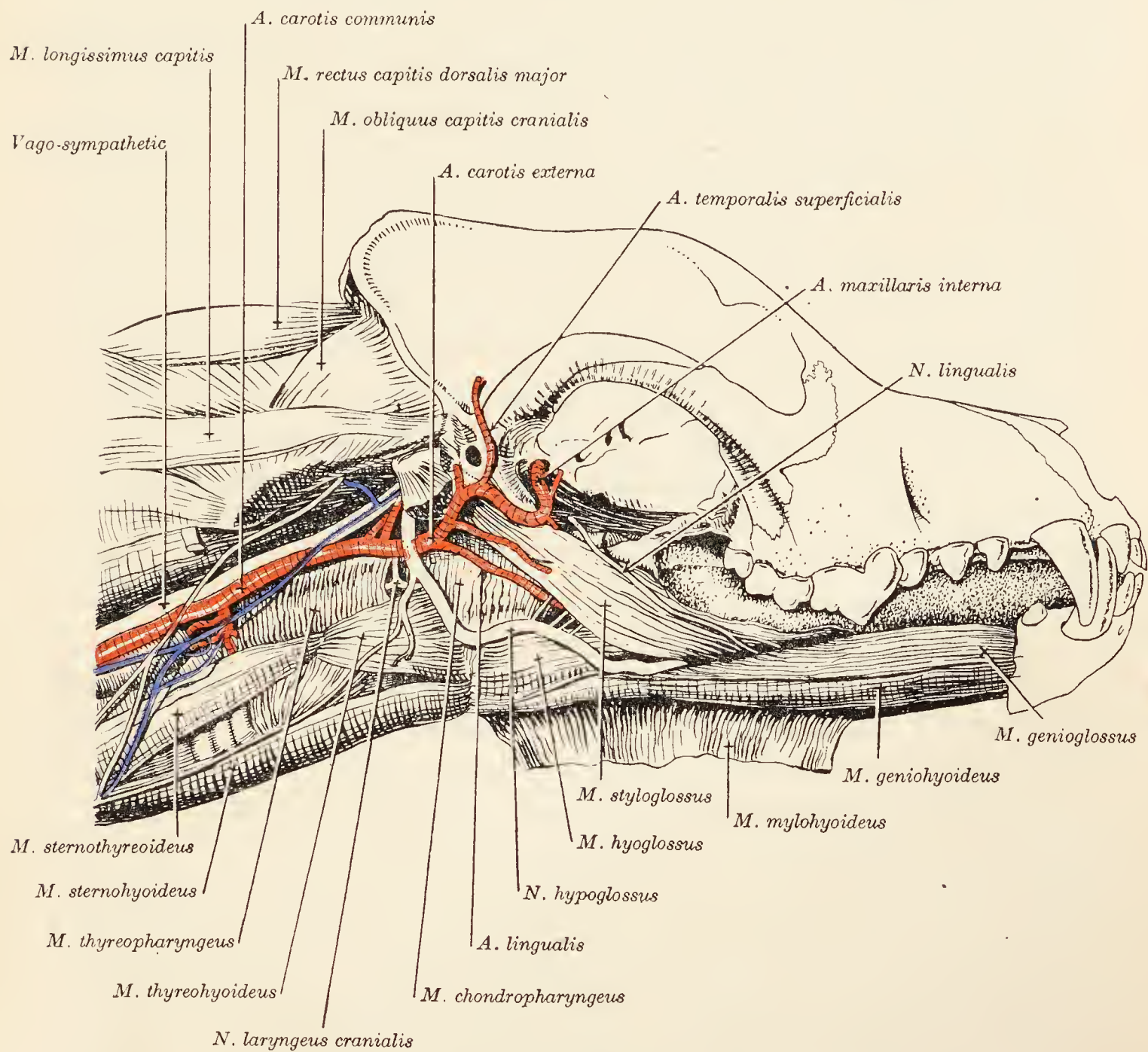

FIG. 69.—Lateral aspect of the pharynx and tongue.

arteries are much smaller than the external carotid, which, from its size and the direction it takes during the first part of its course, appears to be the direct continuation of the common carotid.

A. carotis externa.—The external carotid artery continues the direction of the common carotid for a short distance along the side of the pharynx, and then forms a curve round the medial and anterior surfaces of the digastric, and between this and the styloglossal muscle. The curve brings the artery to a more superficial plane, and it ends just behind the post-glenoid process of the temporal bone by dividing into the superficial temporal and

internal maxillary arteries. At no great distance from its origin, the external carotid artery is crossed laterally by the hypoglossal nerve. Its collateral branches are the lingual, external maxillary, and posterior auricular arteries.

A. lingualis.—The lingual artery leaves the external carotid about the posterior border of the digastric muscle and pursues a course towards the side of the tongue, being accompanied by the hypoglossal nerve as far as the border of the hyo-glossal muscle. After crossing the medial face of this muscle, it enters the tongue in company with its satellite vein and the hypoglossal nerve. In order that the full course of the artery may be satisfactorily demonstrated, it is well to reflect the hyo-glossal muscle. The terminal branches of the artery are lost in the substance of the tongue. One collateral branch—the *hyoid branch* (*ramus hyoideus*)—should be noted as arising where the lingual artery crosses the hyoid bone, and terminating in the basal part of the tongue. The largest twig of the hyoid branch follows the genio-hyoid muscle towards the tip of the tongue.

It will be observed that the lingual vein ceases to accompany the artery about the posterior border of the hyo-glossal muscle, and becomes superficial to be joined by the sublingual vein in the formation of a common trunk that constitutes one of the roots of the external maxillary vein.

A. maxillaris externa.—As the external carotid artery crosses the hyoid bone, and as it lies between the digastric and stylo-glossal muscles, it gives origin to the external maxillary artery. Travelling along the dorsal and medial border of the digastric muscle, this vessel reaches the groove between the masseter and digastric muscles at the ventral border of the mandible, and here becomes the facial artery, the course of which has already been traced.

The collateral branches of the external maxillary artery are : (1) Arteries to the submaxillary and sublingual salivary glands ; (2) branches to the digastric, stylo-glossal, and pterygoid muscles ; (3) the *sublingual artery* (a. *sublingualis*), which follows the border of the digastric muscle, and then runs between the mylo-hyoid muscle and the mandible, contributing a *submental artery* (a. *submentalis*) to the chin.

A. auricularis posterior (magna).—The great or posterior auricular artery leaves the external carotid close to the origin of the digastric muscle and between this muscle and the hyoid bone. The artery, as its name implies, is distributed over the posterior part of the ear, which it reaches by bending round the digastric muscle and running upwards under cover of the parotid gland.

The following branches should be observed : (1) One or more small vessels spread out over the sterno-cephalic and cleido-mastoid muscles and supply the parotid and submaxillary glands ; (2) a

branch of small size—the *stylo-mastoid artery* (a. stylomastoidea)—enters the stylo-mastoid foramen of the temporal bone ; (3) an anterior auricular branch supplies the front of the ear and anastomoses with the anterior auricular artery.

A. maxillaris interna.—From the circumstance that it passes through the alar canal of the sphenoid bone, the internal maxillary artery may be divided into two parts, namely, (1) a part before the canal is entered, and (2) a part after the canal has been traversed. The first portion of the artery is now exposed, and will be observed to take a curved course towards the median plane of the head, and in a forward direction, below the mandibular articulation.

From the first part of the internal maxillary artery three important vessels arise : (1) The *inferior alveolar artery* (a. alveolaris inferior) crosses the external pterygoid muscle and enters the mandibular foramen. Within the bone this artery contributes twigs to the teeth, and the *mental artery* (a. mentalis), which leaves the bone by the mental foramen and assists in the supply of blood to the lower lip ; (2) the *posterior deep temporal artery* (a. temporalis profunda posterior)—frequently double—leaves the internal maxillary about the same place as does the inferior alveolar, and curves round the front of the mandibular joint to reach the temporal fossa, where it is expended in the muscles therein contained. One of its branches accompanies the masseteric nerve through the mandibular notch ; (3) just before the internal maxillary enters the alar canal it gives origin to the *middle meningeal artery* (a. meningeal media), which at once enters the cranium by the oval foramen.

V. maxillaris interna.—The internal maxillary vein, which begins immediately behind and below the mandibular joint, is produced as the result of the union of the deep temporal, meningeal, pterygoid, dorsal lingual, and inferior alveolar veins. Its tributaries are the superior cerebral, superficial temporal, transverse facial, masseteric, and posterior (great) auricular veins. The superior cerebral vein drains the transverse sinus of the cranial dura mater and traverses the temporal meatus to gain the exterior of the cranium.

Sometimes the internal maxillary vein receives also a vessel formed by the union of the occipital and inferior cerebral veins, which, in this case, do not constitute the radicles of the internal jugular.

N. temporalis profundus.—The deep temporal nerve, a branch of the mandibular, accompanies the deep temporal artery into the temporal muscle.

Dissection.—Remove the remains of the digastric and pterygoid muscles. Sever the stylo-glossal muscle a short distance from its origin, and turn it down as far as possible. Cut through the great cornu of the hyoid bone

about its middle, and disarticulate its lower portion. Then carefully clean the structures lying in the neighbourhood of the base of the skull and the pharynx. The structures to be examined are a number of small muscles, the beginning of the extra-cranial course of the last four cerebral nerves, the ventral branch of the first spinal nerve, a part of the sympathetic nervous system, the occipital and internal carotid arteries, and the first part of the internal jugular vein.

M. tensor veli palatini.—The tensor muscle of the soft palate lies medial to the pterygoid muscles. Arising from the muscular process of the temporal bone, it becomes tendinous on the lateral face of the pterygoid and bends round the free border of this bone to end in the soft palate.

M. levator veli palatini.—The levator of the soft palate arises in common with the tensor and crosses the medial surface of the pterygo-pharyngeal muscle.

M. pterygopharyngeus.—The pterygo-pharyngeal muscle has its origin from the hamulus of the pterygoid bone, from which it passes backwards to reach the raphe of the pharynx.

M. palatopharyngeus.—Partly blended with the foregoing, the fibres of the palato-pharyngeal muscle stretch from the free border of the palatine bone to the pharynx.

M. jugulohyoideus.—If sufficient care be exercised, the very small jugulo-hyoid muscle may be discovered crossing the narrow interval between the jugular process of the occipital bone and the cartilaginous connection of the hyoid and temporal bones.

M. stylopharyngeus.—The stylo-pharyngeal muscle arises from the posterior part of the great cornu of the hyoid bone, and terminates, under cover of the hyo-pharyngeal muscle, in the wall of the pharynx.

M. chondropharyngeus.¹—The chondro-pharyngeal muscle arises from the thyroid cornu and possibly also from the adjacent part of the lesser cornu of the hyoid bone, and ends in the wall of the pharynx.

M. ceratopharyngeus.¹—This lies underneath the preceding, and is in the form of a narrow band that arises from the lesser hyoid cornu.

M. thyreopharyngeus.—The thyro-pharyngeal muscle passes from the oblique line on the lamina of the thyroid cartilage to the raphe of the pharynx.

M. cricopharyngeus.—Disposed in the same manner as the foregoing, the crico-pharyngeal muscle arises on the lateral surface of the cricoid cartilage.

M. ceratohyoideus.—To display the cerato-hyoid muscle properly it is necessary to reflect the chondro-pharyngeal

¹ These two muscles are sometimes described together under the common name of *m. hyopharyngeus*.

muscle. When this has been done a mass of muscular fibres will be found attached to the whole length of the thyroid and lesser cornua and the adjacent part of the middle cornu of the hyoid.

N. glossopharyngeus.—The glosso-pharyngeal or ninth cerebral nerve leaves the cranium by the jugular foramen and soon divides into two branches: (1) The *lingual branch* (ramus lingualis) is much the larger, and, crossing the lateral surface of the stylo-pharyngeal muscle, passes between the stylo-glossal, stylo-pharyngeal, and chondro-pharyngeal muscles to reach the mucous membrane of the tongue; (2) the *pharyngeal branch* (ramus pharyngeus) is joined by a twig from the first pharyngeal branch of the vagus nerve.

N. vagus.—The vagus or tenth cerebral nerve comes out of the cranium by the jugular foramen in company with the glosso-pharyngeal and accessory nerves. Two ganglia augment the volume of the nerve at different points. The *jugular ganglion* (ganglion jugulare) is formed on the nerve while it is within the jugular foramen; and the *nodose ganglion* (ganglion nodosum) when it has become free from the cranium. The latter ganglion is long and fusiform, and lies alongside the cranial cervical sympathetic ganglion. It will be found on the surface of the ventral straight muscle of the head, and has the occipital and internal carotid arteries on its lateral surface.

The vagus nerve enters the neck by running beneath the wing of the atlas, and, immediately beyond the nodose ganglion, is joined by the sympathetic nerve-cord. The combined nerve has already been examined during the dissection of the neck.

The following branches leave the portion of the vagus nerve that is now under examination: (1) A small *auricular branch* (ramus auricularis) leaves either the jugular ganglion or its immediate neighbourhood and enters the facial canal of the temporal bone. (2) Two *pharyngeal branches* (rami pharyngei): (*a*) the first arises from the vagus between the jugular and the nodose ganglia, and, traversing the side of the pharynx, crosses the cranial laryngeal nerve medially to end in the crico-thyroid muscle of the larynx. Close to its origin it contributes a twig to the second pharyngeal ramus. Communications are also established with the pharyngeal ramus of the glosso-pharyngeal nerve, and with the hypoglossal and cranial laryngeal nerves. (*b*) The second ramus takes its main origin from the nodose ganglion, and is reinforced as just stated. The ramus passes over the surface of the thyro- and crico-pharyngeal muscles—to which it supplies twigs—is connected with the recurrent nerve and supplies the thyroid gland. (3) The *cranial laryngeal nerve* (n. laryngeus cranialis) arises from the nodose ganglion, crosses the thyro-pharyngeal muscle and disappears into an interval between the

chondro-pharyngeal, thyro-pharyngeal, and thyro-hyoid muscles. The termination of the nerve in the mucous membrane of the larynx, and its connection with the recurrent nerve, will be revealed during the dissection of the larynx. Branches from it pass to the adjacent sympathetic ganglion, to the first pharyngeal branch of the vagus, and to the chondro- and cerato-pharyngeal muscles.

N. accessorius.—Like the two preceding nerves, the accessory or eleventh cerebral nerve makes its exit from the cranium by the jugular foramen. The nerve crosses the surface of the ventral straight muscle of the head and then, after supplying the sterno-cephalic muscle, reaches the side of the neck, where it has already received attention. Branches connect it with the nodose ganglion of the vagus and the adjacent sympathetic ganglion.

N. cervicalis primus.—At the present stage of the dissection it is convenient to examine the ventral branch of the first spinal nerve, which runs alongside the vagus and accessory nerves for a short distance. It is connected with the sympathetic and vagus nerves, and also with the descending branch of the hypoglossal nerve; and ends in the sterno-hyoid and sterno-thyroid muscles.

Ganglion cervicale craniale.—The more cranial ganglion of the cervical part of the sympathetic nervous system lies by the side of the nodose ganglion of the vagus nerve, where it is crossed by the occipital artery. The ganglion is elongated, fusiform, and greyish in colour, and from its caudal extremity proceeds a nerve-cord that soon becomes almost inseparably joined to the vagus.

A. occipitalis.—One of the two smaller terminal branches of the external carotid that arise about the posterior border of the digastric muscle, the occipital artery crosses the internal carotid artery, the cranial laryngeal nerve, the nodose ganglion, and the cranial cervical sympathetic ganglion to reach the surface of the ventral straight muscle of the head. Here it is crossed in its turn by the hypoglossal nerve.

In order to follow the further course of the artery, it is necessary to remove the remains of those muscles attached to the occipital bone that were dissected in connection with the neck.

In the neighbourhood of the jugular process of the occipital bone the artery makes a curve that brings it to a level with the lateral border of the process. This the vessel follows underneath the posterior straight muscles of the head, thus arriving at a groove between the two nuchal lines of the occipital bone.

During its course the occipital artery contributes several branches: (1) Numerous small twigs leave it close to its origin and are expended in the wall of the pharynx and the surrounding muscles; (2) at a point before the occipital artery curves round the jugular process, the *condyloid artery* (a.

condyloidea) takes origin. This vessel divides into several branches, some of which end in the anterior straight muscles of the head. One enters the jugular foramen, while another—which may be regarded as the main continuation of the parent artery—enters the condyloid foramen; (3) while in the groove between the two nuchal lines of the occipital bone, the occipital artery gives origin to the *posterior meningeal artery* (a. meningea posterior), which at once enters the cranium by a neighbouring foramen; (4) the *cerebro-spinal artery* (a. cerebrospinalis) enters the vertebral canal by the intervertebral foramen of the atlas, and, joining a branch from the vertebral, forms the basilar artery of the brain.

A. carotis interna.—Like the occipital, the internal carotid artery is small. From an origin immediately behind that of the occipital artery, the internal carotid runs upwards and forwards medial to the occipital artery and the hypoglossal nerve and lateral to the cranial laryngeal nerve and the nodose ganglion. After crossing the ventral straight muscle of the head, the artery enters the carotid canal and so gains the interior of the cranium.

V. jugularis interna.—In the region of the basilar part of the occipital bone, the internal jugular vein is formed by the union of the inferior cerebral, the occipital, and a number of small veins. By crossing the side of the pharynx the vein gains the ventral border of the common carotid artery and so travels down the neck.

In those cases where the inferior cerebral and occipital veins join the internal maxillary, the internal jugular begins in a union of the laryngeal and thyroid veins.

Dissection.—Make a longitudinal incision close to the middle line through the wall of the pharynx and the soft palate.

The Soft Palate (*Palatum molle*).—In the dog the soft palate forms a long and broad movable partition between the mouth and the pharynx. One border is attached to the margin of the bony palate; while the other, which forms the dorsal boundary of the isthmus faucium (the opening from the mouth into the pharynx), is free, and in a state of rest, in contact with the epiglottis of the larynx. Of the two surfaces, the dorsal is continuous with the floor of the nasal cavity and is slightly convex. The ventral surface, which continues the hard palate, is correspondingly concave.

Prolongations of the mucous membrane of the soft palate pass to the tongue and the pharynx in the form of folds known as the *glosso-palatine* and *pharyngo-palatine arches* (arcus glossopalatinus: arcus pharyngopalatinus). The pharyngo-palatine arch really consists of two diverging folds, the more dorsal of which is the

better developed and ends on the dorsal wall of the pharynx. The other fold of the arch passes to the epiglottis.

Between the glosso-palatine and pharyngo-palatine arches is a deep depression, the *tonsillar sinus* (sinus tonsillaris), bounded by prominent folds of mucous membrane, and containing the *palatine tonsil* (tonsilla palatina), an elongated eminence composed mainly of lymphoid tissue. Immediately dorsal to the tonsillar sinus there is a shallow *supratonsillar fossa* (fossa supratonsillaris).

Structurally the soft palate may be described as composed of four layers: (1) Mucous membrane continuous with that of the hard palate; (2) a layer of *palatine glands*, thickest towards the free border of the palate; (3) an aponeurotic and muscular layer containing the pharyngo-palatine muscles and the muscles of the uvula; (4) mucous membrane continuous with that of the nasal cavity. Naturally the mucous membrane on the two surfaces is continuous round the free border of the palate. The pharyngo-palatine muscle has already been examined.

M. uvulæ.—The muscle of the uvula is a rounded strip running from the margin of the palatine bone to the free edge of the soft palate. The muscles of the two sides are close to each other and usually blended at their termination.

The Mouth (*Cavum oris*).—The mouth is the initial part of the alimentary canal and extends from the lips to the isthmus faucium, by which it communicates with the pharynx. Its cavity comprises two parts: (1) a *vestibule* (vestibulum oris) and (2) a *mouth cavity proper* (cavum oris proprium).

The vestibule is the narrow space between the lips and the cheeks on the one hand and the teeth and the gums on the other. The mucous membrane reflected from the lips and cheeks to the incisive, maxillary and mandibular bones forms its upper and lower boundaries. In front and on each side the vestibule communicates with the exterior by an elongated fissure-like opening (rima oris) between the lips. Communication between the mouth cavity proper and the vestibule is effected by irregular openings between the teeth of the opposed jaws and behind the last cheek-tooth. Into the vestibule, on each side, open the ducts of the parotid and buccal glands.

The mouth cavity proper is contained within the dental arches, by which, and the gums connected therewith, it is bounded in front and on each side. Behind, it communicates with the cavity of the pharynx through the *isthmus faucium*. The roof of the cavity is formed by the hard and soft palates, while the floor is formed by the tongue and the mucous membrane extending therefrom to the mandible. Into this part of the mouth open the ducts of the submaxillary and sublingual glands.

The Lips.—A preliminary inspection of the lips has already been made. A more thorough examination of them is now possible.

Each lip contains four layers : (1) The outer surface is covered with skin provided with hair except over a small, triangular, median area of the upper lip. The hairs are of two kinds. The most numerous are variable in length—depending upon the breed—and relatively fine. Longer and stronger tactile hairs (sinus-hairs) are fairly abundant on the upper lip, but more scanty on the lower ; (2) a muscular layer composes the greater part of the thickness of each lip, and consists of a sphincter muscle (m. orbicularis oris) and the terminations of such other muscles as converge upon the oral fissure ; (3) small collections of *labial glands* constitute an imperfect third layer ; (4) the inside of each lip is clothed by mucous membrane continuous with that lining the rest of the mouth cavity. In the median plane the mucous membrane is raised into a small fold, the *frænulum of the lip* (frænulum labii). Skin and mucous membrane meet at the margin of the lips.

The Cheeks (*Buccæ*).—The cheeks, which form the lateral boundary of the mouth cavity, have the same general structure as the lips. The *buccal glands* are arranged in two groups—an upper and a lower. The former group is considerable in volume and disposed below the orbit, where it will be examined at a later period. The lower glands, less voluminous and more diffuse, extend along the cheek in a line with the alveolar border of the mandible, and are continuous with the glands of the lower lip.

Each cheek is pierced by the parotid duct, which opens into the mouth on the summit of a low elevation, the *salivary papilla* (papilla salivalis), about the level of the third maxillary cheek-tooth. The ducts of the buccal glands also open on the surface of the mucous membrane.

The Teeth (*Dentes*).—A tooth consists of a *crown* (corona dentis) visible above the gum, a *neck* (collum dentis) embraced by the gum, and a *root* or *roots* (radix [radices] dentis) embedded in the bony *tooth cavity* (alveolus dentalis). The crown of the tooth has a chewing surface (facies masticatoria), a surface covered by the lips or cheek (facies labialis, facies buccalis), and a surface looking towards the tongue (facies lingualis). Generally a tooth touches its neighbour by a surface of contact (facies contactus). All except old teeth contain a cavity (cavum dentis) entered by an opening at the apex of the root (foramen apicis dentis) and containing the tooth pulp (pulpa dentis).

With the naked eye it is possible to distinguish three tissues forming a tooth. *Dentine* (substantia eburnea) constitutes the

greater part of the structure. *Enamel* (substantia adamantina) forms a porcelain-like white cap covering the crown ; and *cement* (substantia ossea), a bone-like tissue, covers the roots and possibly also parts of the crown.

Teeth are classified from before to behind as *incisors* (dentes

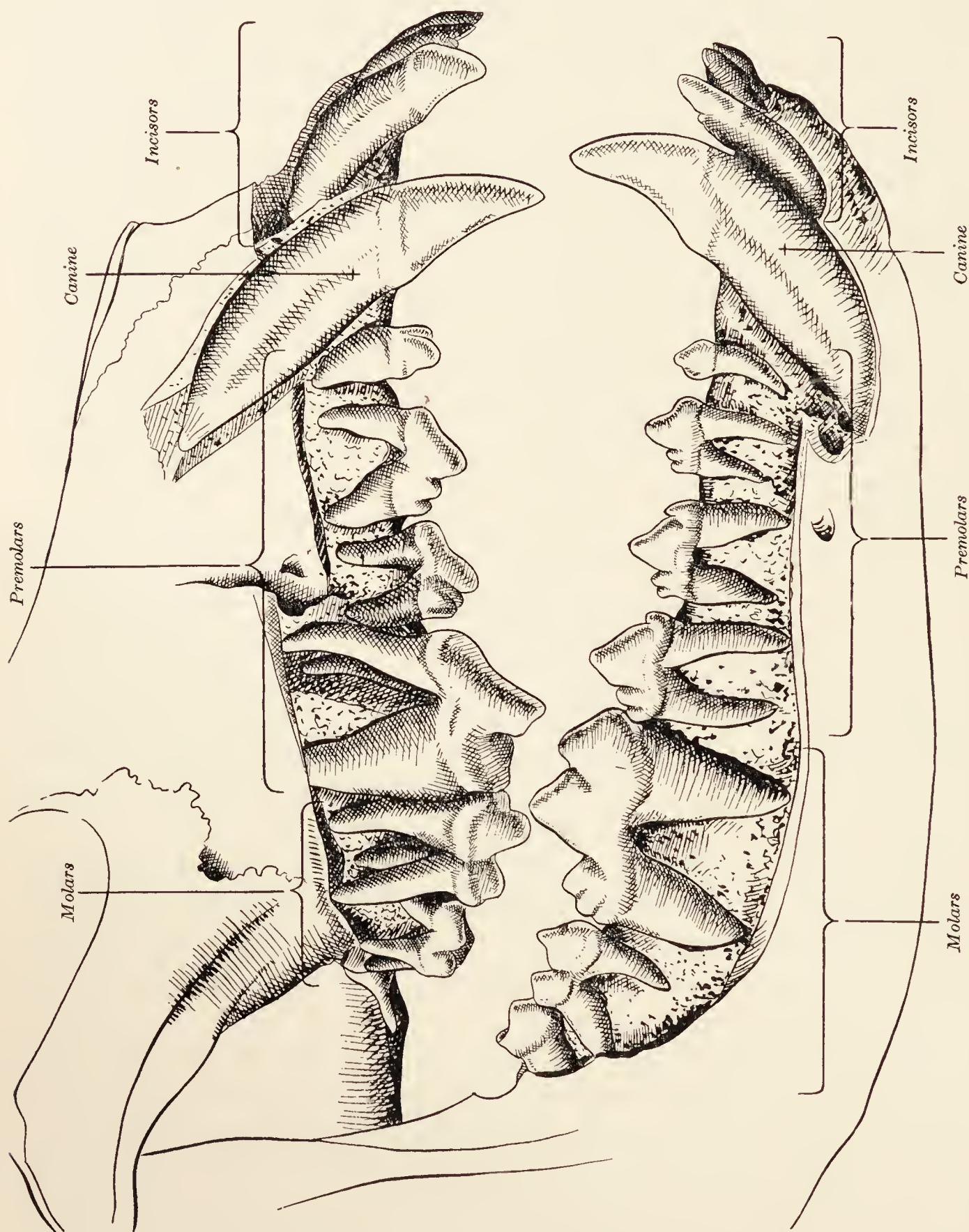

FIG. 70.—The permanent teeth.

incisivi), *canines* (denti canini), *premolars* (dentes præmolares), and *molars* (dentes molares). When complete, the dentition of the adult dog comprises forty-two permanent teeth (dentes permanentes), of which twelve are incisors, four canines, sixteen premolars, and ten molars. The permanent dental formula of the dog is $\frac{3^{14}_2}{3^{14}_3}$, from which it is evident that the upper and lower rows of teeth are not numerically equal. Each maxilla

carries only two molars, whereas each half of the mandible has three.

The incisor teeth are placed close together and increase in size from the first to the third. The mandibular teeth are smaller than those in the incisive bones. The crown of each incisor presents three unequal projections, and on the lingual surface there is a curved ridge, the *cingulum*, close to the neck.

The canine teeth are large, with conical, curved crowns. A cingulum is present, as it is on all the teeth. The upper tooth is separated by a gap from the third incisor, and a similar interval separates the lower canine from the first premolar. These gaps receive the opposed tooth when the mouth is closed.

The premolar teeth increase in size from the first to the last. The first is small and has only one root. The second and third in the maxilla, and the second, third, and fourth in the mandible have two roots. The last premolar in the maxilla is much larger than the others and has three roots. It is distinguished by the name of *sectorial* or *carnassial* tooth.

The two molar teeth in the maxilla have broad, irregularly triangular and tubercular chewing surfaces, and each has three roots. The second tooth is much the smaller.

The first mandibular molar is much larger than its neighbours and forms the sectorial tooth of the lower row. Its crown is similar to that of the last upper premolar. The second and third mandibular molars have tubercular chewing surfaces, and the third is smaller than the second. The first and second molars have two roots, but the last has only one.

The Hard Palate (*Palatum durum*).—The hard palate consists of a dense mucous membrane, with a very vascular deep layer, attached to the periosteum of the palatine, maxillary, and incisive bones. An indifferently marked median, longitudinal raphe, which ends in front at a four-sided *incisor papilla* (*papilla incisiva*), divides the surface into two lateral halves. Each half is raised into some nine or ten curved *transverse palatine folds* (*plicæ palatinæ transversæ*), each with its convexity turned forwards. The whole surface is covered with small, low, blunt papillæ.

The Tongue (*Lingua*).—The tongue is an organ concerned in mastication, deglutition and taste, and consists mainly of a mass of muscular tissue partially covered with mucous membrane.

Continuity of the mucous membrane on the inner surface of the mandible with that over the tongue results in a degree of fixation of the main part of this organ. In the anterior part of the mouth, however, the disposition of the membrane permits of a much greater amount of freedom. In its anterior half the tongue is very decidedly flattened, but posteriorly it is so thickened that a transverse section presents a triangular outline. The

broadest part of the organ is within a short distance of the anterior extremity—roughly on a level with the first maxillary premolar tooth. The main mass of the tongue is known as the *body* (*corpus linguæ*); the *tip* (*apex linguæ*) is the blunt free extremity; and the *root* (*radix linguæ*) is that part which is attached to the hyoid bone and the mandible.

The term *dorsum linguæ* is applied to that surface of the tongue which, when the organ is at rest, is in contact with the hard and soft palates. It is bounded on each side by the lateral border of the tongue, which, for the most part, is acute and thin, particularly in the region of the tip of the organ. The dorsum is divided longitudinally into two lateral halves by a groove (*sulcus medianus linguæ*), shallow towards the tip, but becoming much deeper as it proceeds backwards. The whole of the dorsum is thickly studded with elevations of the mucous membrane, the *lingual papillæ* (*papillæ linguales*), of which five kinds can be distinguished, namely, filiform, conical, fungiform, vallate, and foliate.

The *filiform papillæ* (*papillæ filiformes*) are much the most numerous and occupy the greater part of the dorsum. In the anterior half of the tongue they are small, but posteriorly they become larger and finally merge into the next group. The *conical papillæ* (*papillæ conicæ*) are arranged in rows—as, indeed, are all the lingual papillæ—running backwards and towards the median groove. Each elevation is sharply pointed and directed backwards. It will be noted that the conical papillæ are continued somewhat beyond the posterior limits of the tongue.

The *fungiform papillæ* (*papillæ fungiformes*), though less numerous, are distributed over the same area as the filiform papillæ, but do not occur among the conical papillæ in the most posterior part of the dorsum. They can be distinguished readily by their rounded form and pale colour.

The *vallate papillæ* (*papillæ vallatæ*) are usually four in number, two on each side of the median sulcus, but sometimes there may be five or six. Their position is about the line of transition of filiform into conical papillæ. Each vallate papilla is large, with a slightly constricted base and a flattened crown that reaches somewhat above the general level of the mucous membrane. Around a papilla is a circular fossa with an outer wall, known as the *vallum*, slightly raised above the surrounding level.

The *foliate papillæ* (*papillæ foliatæ*) are two in number. One occurs on each side immediately in front of the point of attachment of the glosso-palatine arch to the tongue, and has the form of an oval area crossed transversely by six to eight ridge-like elevations.

The mucous membrane of the tongue is continuous with that lining the interior of the mouth generally. Over the dorsum

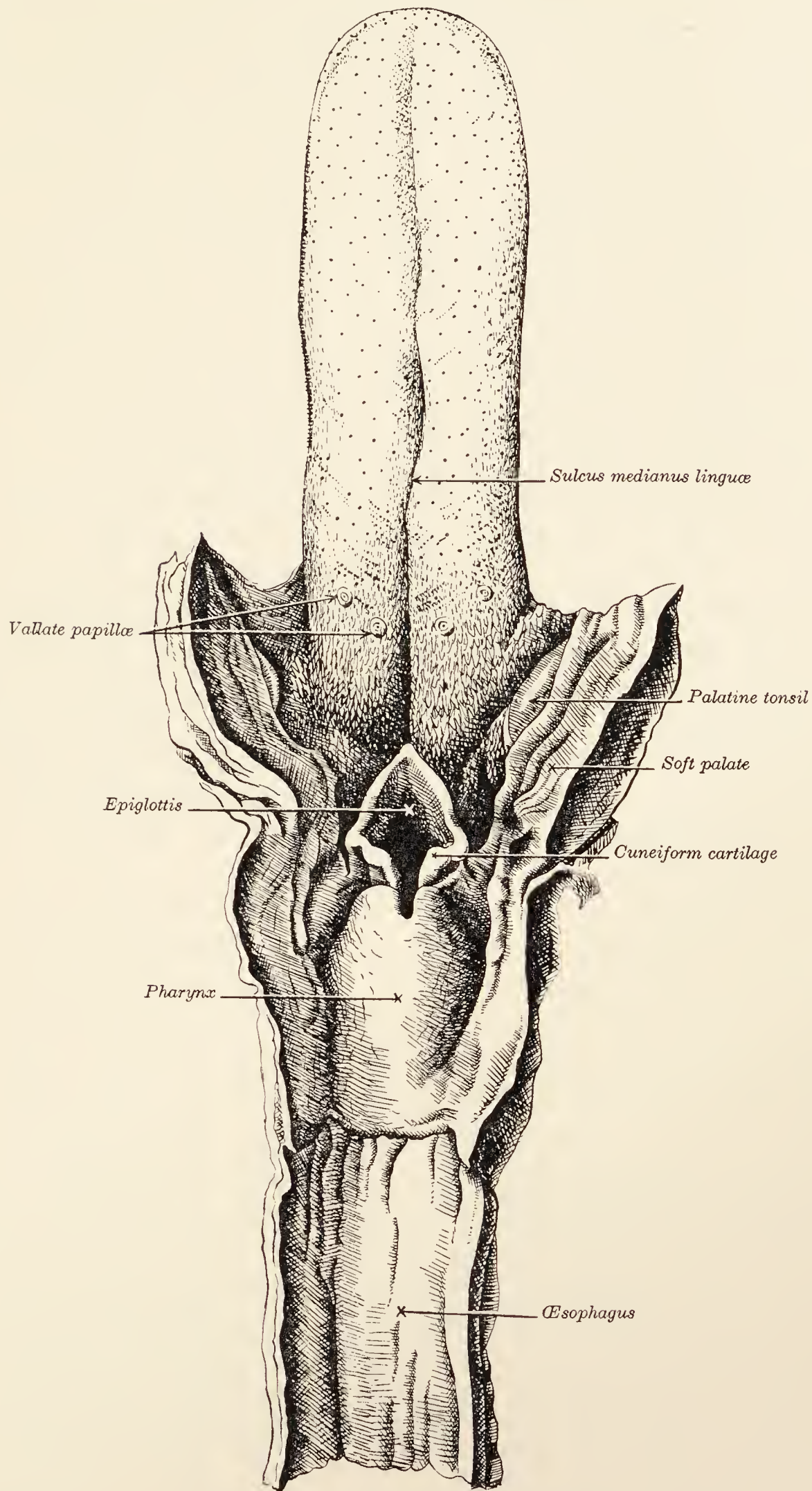

FIG. 71.—The tongue and pharynx.

it is thick, dense, papillated, and firmly adherent to the underlying fibrous and muscular tissue. Beneath the tongue it

is much thinner, smooth, and not so adherent to the subjacent tissues ; and here a median, sagittal fold, the *frænulum* (*frænulum linguæ*) connects it with the mucous membrane of the floor of the mouth. Posteriorly the *glosso-epiglottic fold* (*plica glosso-epiglottica*) connects the tongue and epiglottis. On each side of the fold is a depression known as the *epiglottic vallecula*. The glosso-palatine arch, a fold of mucous membrane passing from the tongue to the soft palate, has been previously noted.

The Muscles of the Tongue (*Musculi linguæ*).—The muscular tissue of the tongue is divisible into that which belongs to extrinsic muscles and that which is intrinsic to the tongue itself. The extrinsic muscle—stylo-glossal, hyo-glossal, and genio-glossal—were examined earlier in the dissection. The intrinsic muscular fibres are longitudinal, transverse, and vertical in direction.

In the dog a thin layer of loose connective tissue in the median plane and separating the muscles of the two halves of the organ, is all that represents the *lingual septum* (*septum linguæ*).

The mucous membrane immediately underneath the tip of the tongue is slightly raised into a median ridge or fold ; and if this is incised longitudinally, an elongated, fusiform structure, rounded or oval in section, the *lyssa*, will be disclosed lying between the two genio-glossal muscles. In length the lyssa is somewhat more than half of that of the tongue as a whole, and is continued backwards by a thin cord that is lost in the lingual septum. It consists of a fibrous capsule containing dense connective tissue, fat, some muscle and islands of cartilage.

The Pharynx.—The pharynx is a muscular and membranous tube succeeding the mouth and reaching from the level of the mandibular articulation to about the joint between the atlas and epistropheus when the head is extended. Functionally the pharynx belongs to the respiratory as well as the digestive system, since through it pass both air and food. The wall of the pharynx may be resolved into four layers, namely :—(1) a very thin layer of pharyngeal fascia ; (2) a layer of muscles ; (3) an aponeurotic layer ; and (4) a lining mucous membrane. The muscles of the pharynx have already been considered, and it will have been noticed that the majority of them are so disposed as to act as constrictors of the cavity. The aponeurotic layer is intimately connected with the muscles, and receives the insertion of many of their fibres. It is continuous with the periosteum covering the bones of the base of the skull and with the other connections of the pharynx.

The mucous membrane of the pharynx is moderately thick and contains collections of lymphoid tissue, most abundant between the opening of the auditory tubes, where it forms the *pharyngeal tonsil* (*tonsilla pharyngea*). In the dorsal part of the cavity the

membrane is redder in colour and somewhat softer than in the more ventral and caudal portion. The junction of the pharynx with the œsophagus is well defined by a transverse mucous fold.

The *cavity of the pharynx* (cavum pharyngis) is divisible into dorsal and ventral portions. The dorsal part communicates with the nasal cavities by the choanæ (posterior nares), and is co-extensive with the soft palate. It is respiratory only. The ventral part of the cavity is both respiratory and alimentary in function, inasmuch as it communicates with the mouth and nose in the one direction, and with the œsophagus and larynx in the other.

In the cavity seven openings must be sought. Of these, the opening from the mouth, the opening into the larynx, and the continuation of the cavity into the œsophagus, are single and median. Two paired openings, namely, from the nasal chambers and from the auditory (Eustachian) tubes, are present in the dorsal part of the cavity.

This is an appropriate time at which to note that the part of the œsophagus immediately succeeding the pharynx has a constricted lumen, due to a collection of glands underlying the ventral part of the mucous membrane.

The Auditory Tube (*Tuba auditiva*).—The auditory or Eustachian tube is a short passage leading from the middle ear to the dorsal or nasal part of the pharyngeal cavity. It should be looked for medial to the tensor muscle of the soft palate. A short part of the tube nearest the middle ear has a wall formed by the temporal bone, and opens into the ear by the *tympanic opening* (ostium tympanicum). The remainder, and by far the greater part, of the tube is provided with a cartilaginous medial and a membranous lateral wall. The pharyngeal end of the cartilage produces a ridge-like projection (torus tubarius) of the mucous membrane of the pharynx, medial to which the *pharyngeal opening* (ostium pharyngeum) of the tube will be found.

Dissection.—The tongue, the pharynx, and the larynx should now be removed, in order that an examination of the last named may be made.

The Larynx.—The larynx is a tubular organ situated behind the root of the tongue and ventral to the pharynx. On each side and ventrally it is related to the constrictor muscles of the pharynx and to the thyro-hyoid, sterno-thyroid, and sterno-hyoid muscles. The organ is provided with a skeleton of cartilages, upon which muscles act in such a way as to cause variations in the character of the interior.

An intelligent grasp of the arrangement of the laryngeal muscles, etc., is impossible without a knowledge of the parts with which they are connected. The dissector, therefore, should

study a set of disarticulated cartilages before beginning the actual dissection of the larynx ; and to help him in doing so a description of the cartilages is given here instead of later.

The Cartilages of the Larynx (*Cartilagine laryngis*).—The larynx of the dog contains three single cartilages—thyroid, cricoid, and epiglottis ; and three paired—arytenoid, corniculate, and cuneiform.

The *thyroid cartilage* (cartilago thyreoidea) is the largest and consists of two *laminæ* meeting and fusing in the mid-ventral line at the *laryngeal prominence* (prominentia laryngea). The dorsal border of each lamina terminates in two projections or *cornua*, the anterior of which (cornu craniale) is connected with

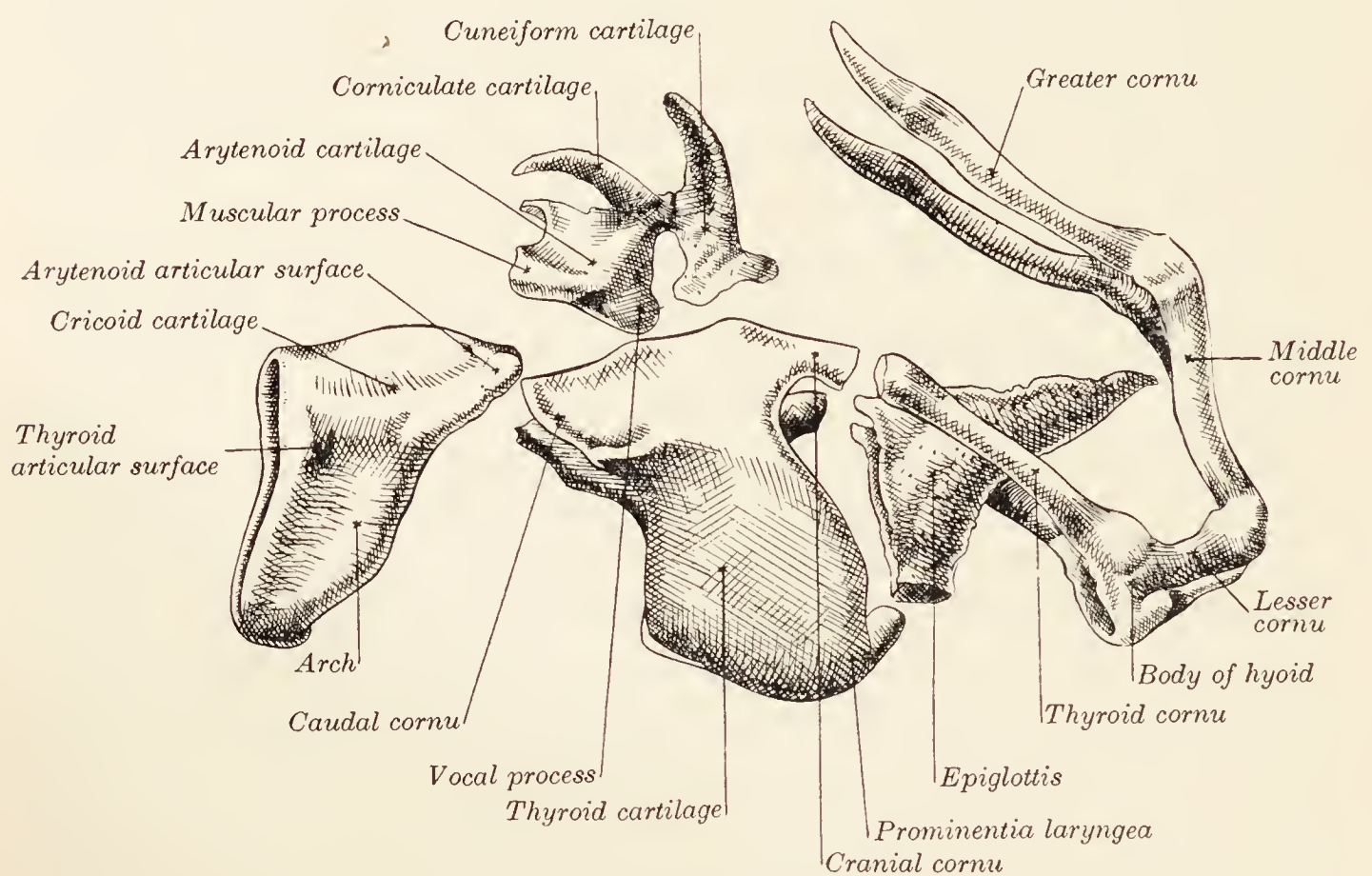

FIG. 72.—The cartilages of the larynx.

the thyroid cornu of the hyoid bone, while the posterior (cornu caudale), less prominent, articulates with the cricoid cartilage. The anterior border of the two laminæ is connected with the hyoid bone by the *hyo-thyroid membrane* (membrana hyothyreoidea). Posteriorly the laminæ bound a notch (incisura thyreoidea caudale) and are joined to the cricoid cartilage by the *crico-thyroid ligament* (ligamentum cricothyreoideum). The lateral surface is crossed by a faint *oblique line* (linea obliqua) to which the sterno-thyroid and thyro-hyoid muscles are inserted.

The *cricoid cartilage* (cartilago cricoidea) is placed behind the thyroid, by the laminæ of which it is partially covered laterally. In form it has some resemblance to a signet ring, and may be divided into a ventral *arch* and a broader dorsal portion or *lamina*. In the middle line of the cranial border there is a shallow notch

and on each side of this an oval, convex facet for articulation with an arytenoid cartilage (*facies articularis arytenoidea*). On the dorsal surface of the lamina there is a median ridge (*processus muscularis*).

Resting on the cranial border of the lamina of the cricoid cartilage are the two irregularly pyramidal *arytenoid cartilages* (*cartilagine arytenoideæ*). The apex of each is directed forwards and is continued by a curved, elastic *corniculate cartilage* (*cartilago corniculata*). The base of the arytenoid has a prominent ventral angle, the *vocal process* (*processus vocalis*) to which the vocal fold is attached, and a lateral angle, the *muscular process* (*processus muscularis*), on which certain muscles terminate. A small, nodular *interarytenoid cartilage* lies over the narrow gap between the two arytenoids.

The *epiglottic cartilage* (*cartilago epiglottica*) is a four-sided elastic plate connected with the thyroid by a narrow stem. The anterior angle of the plate is free and projects towards the base of the tongue; while the lateral angles form marked projections connected, by means of folds of mucous membrane, with the cuneiform cartilages. Of the two surfaces the dorsal is entirely free and covered by mucous membrane. The ventral surface also is largely free, but gives attachment to the glosso-epiglottic fold of mucous membrane and the hyo-epiglottic muscle.

The *cuneiform cartilages* (*cartilagine cuneiformes*) are relatively large and of an irregularly triangular outline. The laterally flattened base of each is intimately associated with a corniculate cartilage, while the apex forms an elongated curved projection.

The Cavity of the Larynx (*Cavum laryngis*).—The lumen of the cavity is constricted opposite two lateral folds of membrane, the *vocal folds* (*plicæ vocales*), which form sharp and prominent ridges running from the angle of convergence of the two thyroid laminae to the vocal processes of the arytenoid cartilages. The folds are close together at their ventral ends, but diverge dorsally. The interval between the folds is known as the intermembranous part (*pars intermembranacea*) of the *glottis* (*rima glottidis*): its continuation between the arytenoid cartilages being the intercartilaginous part (*pars intercartilaginea*) of the glottis. Immediately lateral to each vocal fold there is a slit-like depression, the *ventricle of the larynx* (*ventriculus laryngis*). The depression or opening has two lips, of which one is formed by the vocal fold; the other by a very inconspicuous *ventricular fold* (*plica ventricularis*). Exploration of the ventricle reveals a spacious cavity, its *appendix*, which will be examined more thoroughly later.

Cranial to the vocal folds the cavity of the larynx is more spacious and is distinguished as the *vestibule* (vestibulum laryngis). Its boundaries are formed mainly by the epiglottic and arytenoid cartilages and the folds of mucous membrane that connect them with each other.

The entrance to the vestibule (aditus laryngis) from the pharynx should receive attention. The prominent epiglottis, which forms the anterior boundary of the entrance, is connected with the tongue by the glosso-epiglottic fold of mucous membrane, to the side of which is the epiglottic vallecula, a deep and somewhat triangular depression. Joining the lateral angles of the epiglottis to the apices of the arytenoid and corniculate cartilages are the two *ary-epiglottic folds* (plicæ aryepiglotticæ). Each of these may be considered as divided into two parts. The first part is prominent and transverse in direction, passing from the epiglottis to the cuneiform cartilage, which forms a distinct projection. Then follows a much less prominent part, sagittal in direction, and running from the cuneiform to the corniculate cartilage. Between the ary-epiglottic fold and the lamina of the thyroid cartilage is a shallow elongated pouch of the pharyngeal cavity, the *piriform recess* (recessus piriformis).

Behind the vocal folds the cavity of the larynx is roomy, somewhat compressed laterally, and directly continuous with the lumen of the trachea.

The mucous membrane lining the cavity of the larynx is continuous in one direction with that of the pharynx, and in the other with the mucous membrane of the trachea. It is firmly adherent to the dorsal surface of the epiglottic cartilage, and very thin over the vocal folds to which also it is closely attached.

Dissection.—Remove the remains of the pharyngeal, the sterno-hyoid, sterno-thyroid, and thyro-hyoid muscles. Take care to preserve the laryngeal nerves and vessels. Now examine the structures on the ventral aspect of the larynx.

The connection of the hyoid bone and the thyroid cartilage is established by a continuity of the extremities of the thyroid cornua of the hyoid with the cranial cornua of the thyroid, and by the presence of a *hyo-thyroid membrane* (membrana hyothyreoidea). This fills the gap between the hyoid bone and the thyroid cartilage, and is attached on the one hand to the body and thyroid cornua of the hyoid bone, and on the other to the cranial border of the thyroid laminae. Strongest in the middle line, it becomes thinner laterally where it is pierced by the cranial laryngeal nerve.

M. cricothyreoideus.—The crico-thyroid muscle lies on the side of the cricoid arch, from the caudal border and the lateral surface of which it takes its origin. The insertion of the muscle is into the caudal border and immediately adjacent parts of both

surfaces of the lamina as well as the caudal cornu of the thyroid cartilage.

In the triangular gap between the two crico-thyroid muscles there is a strong ligamentous band, the *crico-thyroid ligament* (ligamentum cricothyroideum). The broader end of the ligament is attached to the margins of the shallow caudal thyroid notch while the narrower end is fixed to the mid-ventral part of the cricoid cartilage. Laterally the ligament is continuous with a thin membrane that will be exposed later.

The articulation between the thyroid cornu and the cricoid cartilage should be looked at now, but its complete examination may be deferred until the dissection of the larynx nears completion.

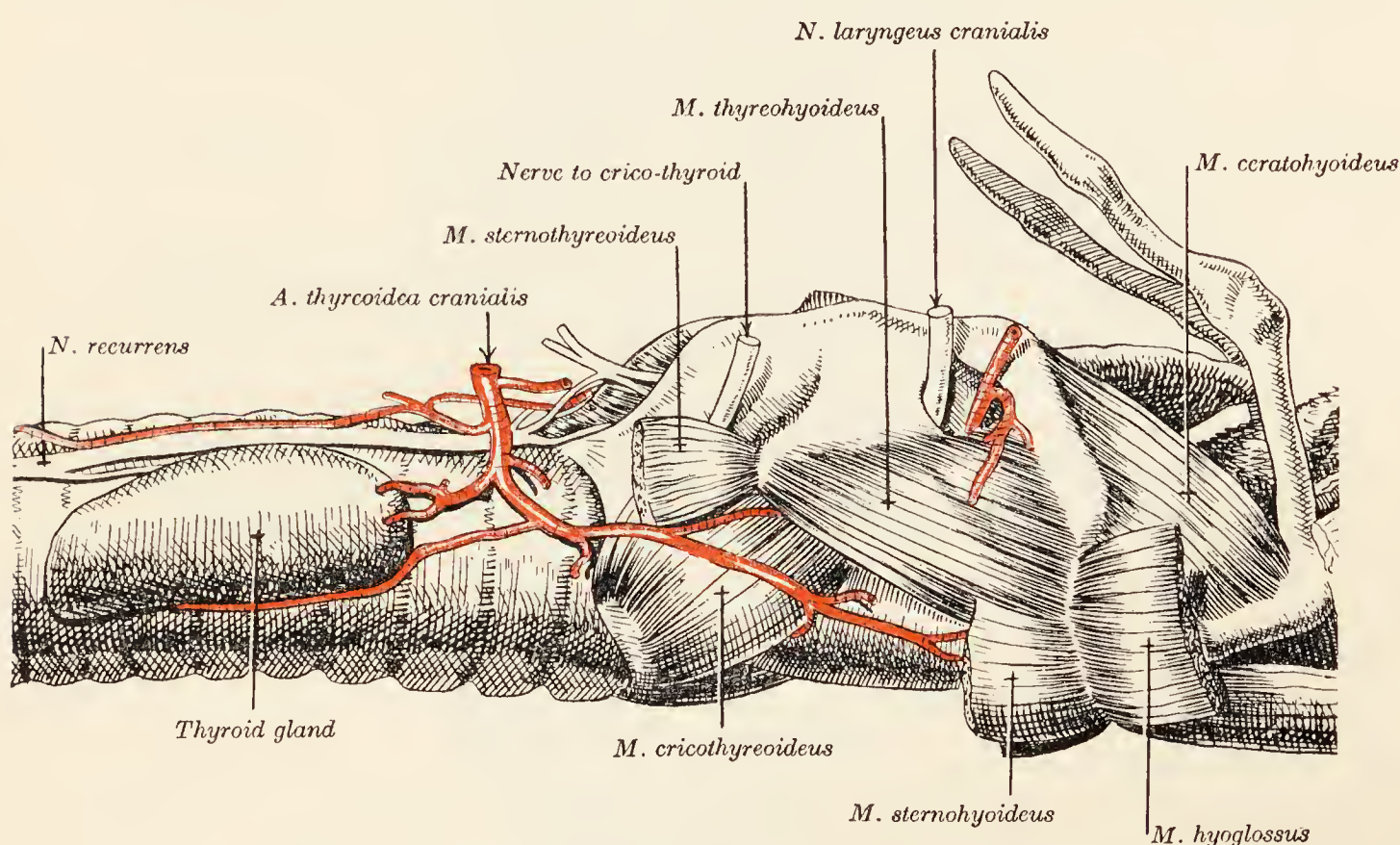

FIG. 73.—Dissection of the larynx. Lateral aspect.

The joint is a diarthrosis provided with the usual joint-capsule attached round the articular margins of the two cartilages.

Dissection.—Now turn to the dorsal part of the larynx. Remove the mucous membrane from the cricoid, arytenoid, and corniculate cartilages, taking care not to destroy the cranial laryngeal and recurrent nerves and the connection between them. The origin of the longitudinal muscular fibres of the œsophagus from the median ridge of the cricoid lamina should be noted. The dorsal layer of the ary-epiglottic fold must be removed. Define the dorsal crico-arytenoid and transverse arytenoid muscles.

M. cricoarytænoideus dorsalis.—The dorsal crico-arytenoid muscle arises from the dorsal surface and median ridge of the lamina of the cricoid cartilage. From this extensive origin the muscular fibres converge and are inserted into the muscular process of the arytenoid cartilage. It follows that all the fibres will not possess a like degree of obliquity, nor will they all be

of the same length. The more anterior are the most nearly transverse and are the shortest; the posterior fibres are the longest and most nearly longitudinal; whereas the intermediate fibres are oblique.

M. arytænoideus transversus.—The transverse arytenoid muscle of the dog is neither very well developed nor very distinct.

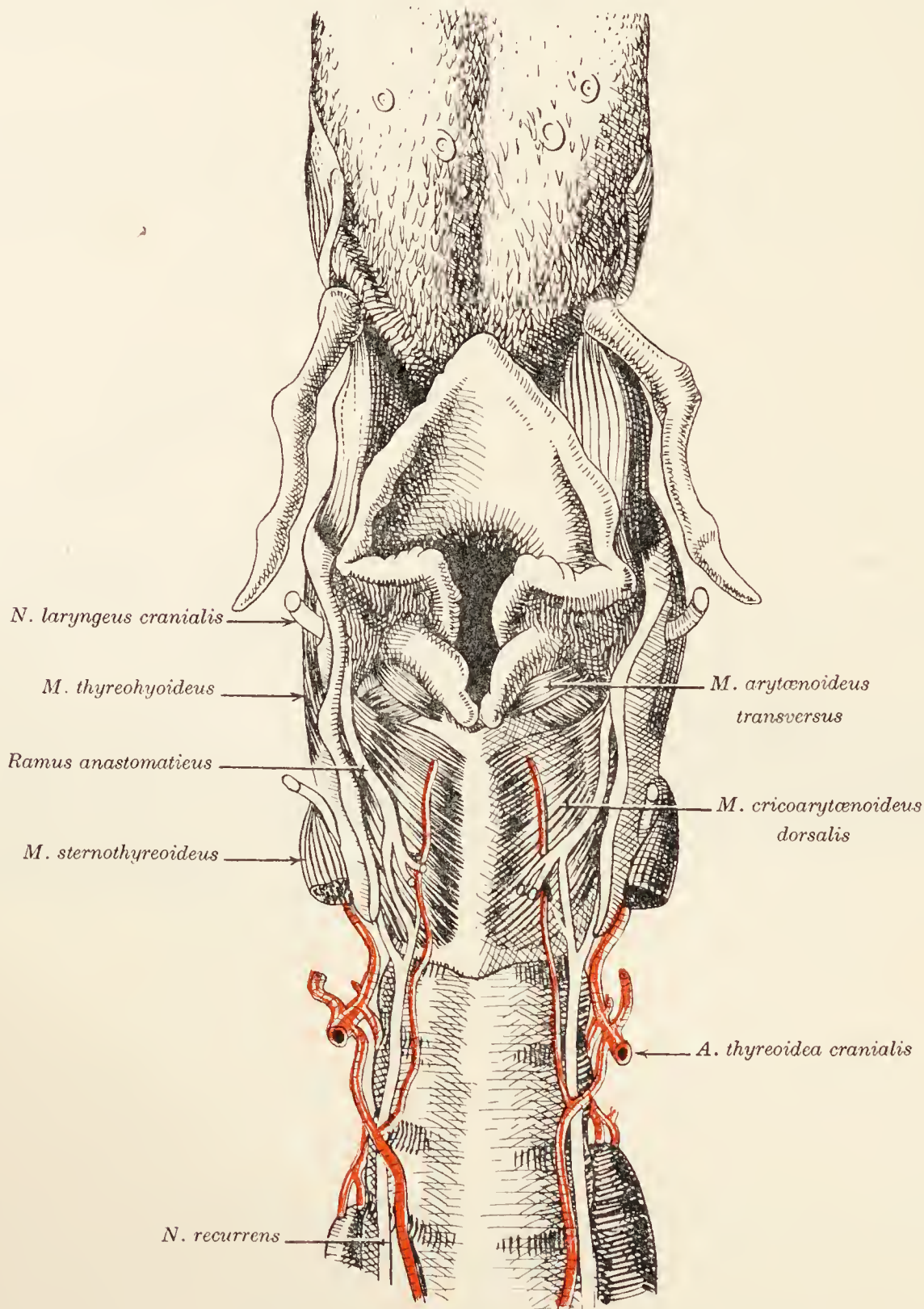

FIG. 74.—Dissection of the larynx. Dorsal aspect.

Its fibres arise from the arytenoid cartilage in the region of the muscular process, and are inserted, along with the bulk of the ventricular muscle, into the inter-arytenoid cartilage. Thus the cartilaginous nodule forms a connection between the muscles of the two sides.

Dissection.—The dissection of the remaining muscles should be confined, for the time being, to one side of the larynx; the other side being reserved for

later examination. Sever the union of one thyroid cornu with the hyoid bone, and cut through the hyo-thyroid membrane on the same side as far as the middle line. Disarticulate the caudal thyroid cornu from the cricoid cartilage and make a longitudinal incision through the thyroid lamina a little distance from the middle line. Cut across the crico-thyroid muscle. Now carefully remove the isolated piece of thyroid cartilage. Clean the three muscles thus exposed to view, and define the appendix of the laryngeal ventricle.

M. cricoarytænoideus lateralis.—The lateral crico-arytenoid muscle is much smaller than the dorsal muscle of the same name. Triangular in form, its origin is from the cranial border of the arch

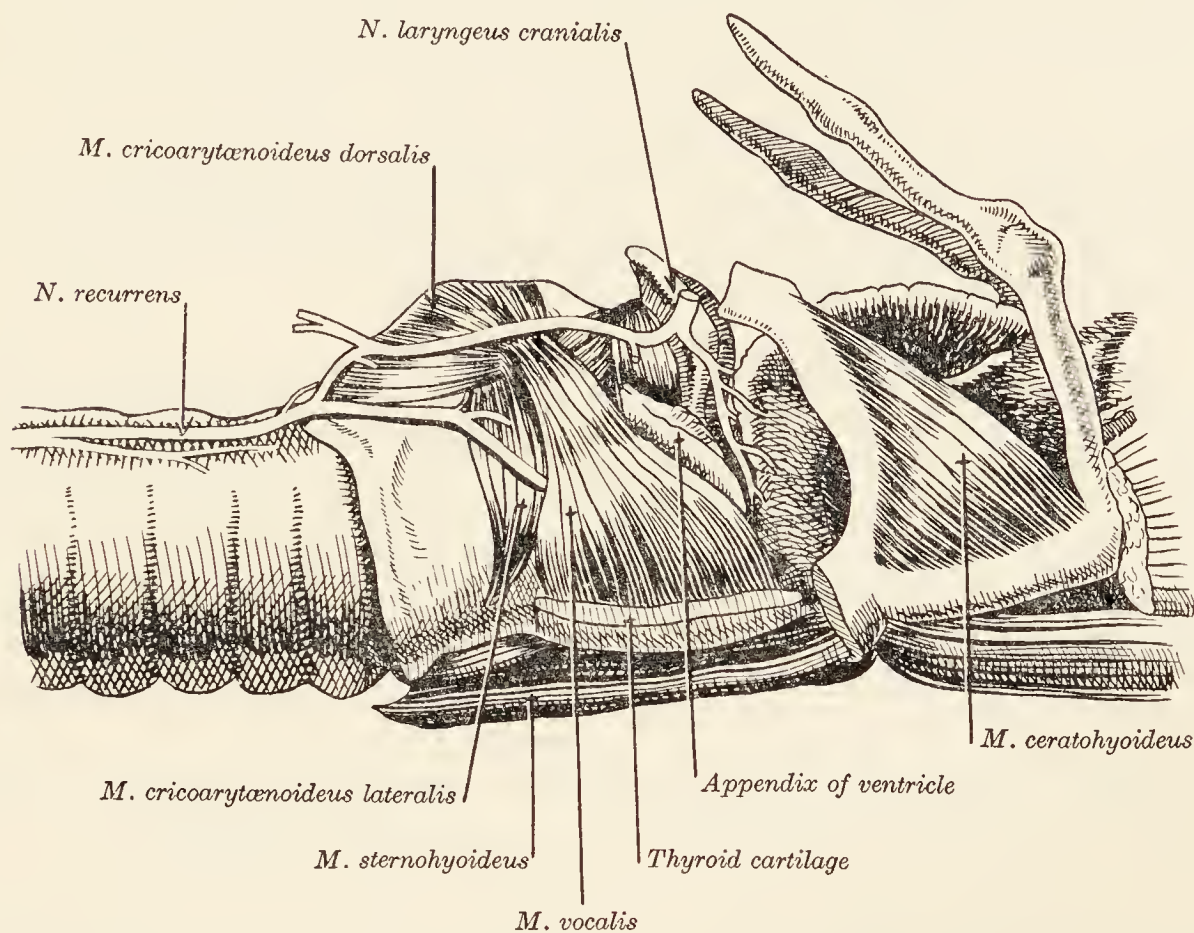

FIG. 75.—Dissection of the larynx. After removal of the lamina of the thyroid cartilage.

of the cricoid, and its insertion into the muscular process of the arytenoid cartilage.

M. vocalis.—Running parallel to the vocal fold is the thick vocal muscle. The fibres composing it arise from the medial surface of the thyroid lamina close to the middle line, and from the crico-thyroid ligament. They are inserted into the muscular process and lateral surface of the arytenoid cartilage, some of them being apparently continuous with the dorsal crico-arytenoid muscle.

M. ventricularis.—The ventricular muscle is anterior to and shorter than the preceding. Its fibres pass from the broad basal part of the cuneiform cartilage to the arytenoid and inter-arytenoid cartilages.

If the vocal muscle be released from its thyroid attachment and turned aside, a thin membrane connected with the cranial

border of the cricoid cartilage will be exposed. The membrane ventrally is continuous with the crico-thyroid ligament, and dorsally reaches the vocal process of the arytenoid cartilage. Its cranial border joins the *vocal ligament* (ligamentum vocale), a definite band stretching from the angle of union of the laminae of the thyroid cartilage to the vocal process of the arytenoid cartilage. The vocal ligaments are covered by the vocal folds of mucous membrane already examined in connection with the interior of the larynx ; and, like the folds, are close together at their ventral ends, but diverge towards their arytenoid attachments.

Appendix ventriculi laryngis.—The appendix of the laryngeal ventricle is a spacious blind diverticulum anterior to the vocal ligament, and between the thyroid lamina and the vocal muscle laterally and the cuneiform and arytenoid cartilages and the ventricular muscle medially. The appendix usually extends as far as the cranial border of the thyroid lamina.

Dissection.—An examination may now be made of the lateral wall of the cavity of the larynx. This is rendered easier by the removal of that part of the ary-epiglottic fold which joins the cuneiform cartilage to the epiglottis.

The ventricle of the larynx can best be studied at this stage of the dissection. It is an elongated depression, bounded behind by the vocal fold and in front by the ventricular fold and the base of the cuneiform cartilage. The ventricular fold forms only a short ventral segment of the cranial boundary ; or, in other words, it forms a boundary to the entrance to the appendix of the ventricle. It should be noted that the fold has, as a basis, a fibrous band, the *ventricular ligament* (lig. ventriculare), reaching from the basal part of the cuneiform cartilage to the thyroid and epiglottis.

If the glosso-epiglottic fold of mucous membrane be removed, the underlying hyo-epiglottic muscle will be revealed. At the same time the hyoid attachment of the genio-glossal muscle will be made more clear than was previously possible.

M. hyoepiglotticus.—The two hyo-epiglottic muscles arise independently from the lesser cornua of the hyoid bone, but blend as they proceed towards their insertion, by a common tendon, into the middle line of the lingual surface of the epiglottis.

Dissection.—Clean the nerves and vessels on the intact side of the larynx.

The nerves of the larynx are the recurrent, the cranial laryngeal and the first pharyngeal ramus of the vagus. The recurrent nerve has already been followed up the neck, where it lies along the dorsal lateral border of the trachea. It ends as the *caudal laryngeal nerve* (n. laryngeus caudalis), which supplies all the intrinsic muscles of the larynx except the crico-thyroid. The cranial laryngeal nerve pierces the hyo-thyroid membrane, close to the thyroid cornu, in company with the laryngeal vessels, and ends in the mucous membrane of the larynx. Under cover of the thyroid lamina a connection is established with the recurrent

nerve; and from this anastomotic ramus a twig is furnished for the adjacent parts of the pharynx and œsophagus. The first pharyngeal ramus of the vagus receives a branch from the cranial laryngeal nerve and ends in the crico-thyroid muscle.

Dissection.—Strip the mucous membrane from the interior of the larynx, and remove the remains of the muscles. Care must be exercised in the removal of the membrane from the epiglottis, cuneiform and corniculate cartilages, as these are readily broken. The description of the various cartilages, already given, should be revised.

The connections of some of the cartilages have been described as the dissection proceeded, but there still remains to be discussed the attachment of the epiglottis to the thyroid, the articulation between the arytenoid and cricoid cartilages, and the union of the two arytenoids.

The epiglottis is attached to the thyroid cartilage by the *thyro-epiglottic ligament* (lig. thyreoepiglotticum), which, in conjunction with the elasticity of the epiglottis itself, allows of free movement.

Now that the restraining muscles have been removed, it is easy to demonstrate that the movement between the thyroid cornua and the cricoid cartilage is mainly rotatory about a transverse axis running between the two joints.

The crico-arytenoid joint is also diarthrodial, enclosed in the customary joint-capsule. Movements are gliding in various directions, and rotatory about a longitudinal axis.

The two arytenoid cartilages are united by fibrous tissue, which is sufficiently loose to allow of the necessary rotation in the crico-arytenoid joint.

Dissection.—The dissector should now turn to those muscles that lie ventral to the thoracic and cervical vertebræ.

M. longus colli.—This composite muscle, the long muscle of the neck, stretches from the sixth or seventh thoracic vertebra to the atlas. It is decidedly complicated in the arrangement of the numerous bundles that compose it, and may be divided for convenience of description into two main portions, thoracic and cervical. The distinction of the two parts is readily made; for, though all the bundles of fibres pass in a cranial direction, those of the thoracic portion slope lateralwards, while those of the cervical portion incline towards the median plane.

The bundles of the thoracic part arise from the ventral aspect of the bodies of the first six or seven thoracic vertebræ, and are inserted into the transverse process of the sixth cervical vertebra. The fibres of the cervical part spring from the transverse processes of the cervical vertebræ from the sixth to the third, and are inserted into the ventral ridge of the vertebra cranial to that from which they arise and the ventral tubercle of the atlas. A small intermediate connecting portion of the muscle may be determined as

passing from the body of the first thoracic vertebra to that of the sixth cervical.

M. longus capitis.—The long muscle of the head arises from the transverse processes of the cervical vertebræ from the sixth to the second, and also occasionally from the lateral part of the caudal border of the wing of the atlas. From this diffuse origin the fibres are gathered together and inserted into the ventral surface of the basilar part of the occipital bone.

M. rectus capitis ventralis.—The ventral straight muscle of the head is small and lies dorsal to the foregoing, which should be reflected by making a transverse incision on a level with the joint between the atlas and the occipital bone. The origin of the straight muscle is from the ventral surface of the atlas, and its insertion is into a depression on the occipital bone immediately behind that of the preceding muscle.

M. rectus capitis lateralis.—Of about the same size as, and parallel to, the ventral muscle, the lateral straight muscle of the head springs from the ventral surface of the wing of the atlas, and is inserted into the jugular process of the occipital bone. The occipital artery curves round its insertion.

Dissection.—An examination of the pterygoid muscles and their associated structures should now be made on that side of the head on which the mandible has been left intact.

M. pterygoideus internus.—The internal pterygoid muscle forms a considerable mass, the fibres of which pass from the pterygoid, palatine, and sphenoid bones to the medial surface of the mandible ventral to the mandibular foramen. At its insertion the pterygoid is partly confused with the masseter muscle.

Dissection.—The internal pterygoid muscle must be removed in order that the external muscle of the same name may be examined. By this dissection the termination of the mandibular nerve, with its inferior alveolar, lingual, and mylo-hyoid branches, will be displayed from the inside. At the same time the dissector will note a part of the internal maxillary artery and its inferior alveolar branch. He should also observe the nerve (n. pterygoideus), a branch of the mandibular, that supplies the pterygoid muscles.

M. pterygoideus externus.—The external pterygoid muscle, much smaller than the internal muscle of the same name, takes origin from a fossa on the lateral face of the pterygoid and palatine bones, and is inserted into a rough area on the medial surface of the mandible ventral to the condyloid process.

Dissection.—Remove as much as possible of the zygomatic bone without injuring the orbit, and open up the infraorbital canal. The full extent of the zygomatic gland will be exposed.

The Zygomatic Gland (*Glandula zygomatica*).—The distinctly lobulated zygomatic gland (representing the upper buccal glands

of other mammals) lies under cover of the anterior end of the zygomatic arch. Its deep face is in contact with the pterygoid muscles, the periorbita, the internal maxillary artery, and the maxillary nerve. The main duct of the gland is of some size and opens into the mouth near the last molar tooth. In addition, there are usually several smaller but inconstant ducts.

The gland must be removed in order to allow of the examination of the reflex vein, the internal maxillary artery, and the maxillary nerve.

V. reflexa.—The reflex vein begins below the orbit by the union of the infraorbital, spheno-palatine and greater palatine veins ; and is joined by a vessel that starts in the cavernous sinus, leaves the cranium by the orbital fissure and pierces the periorbita. The reflex vein thus formed passes in a lateral direction between the zygomatic gland and the maxilla, crosses part of the medial surface of the masseter to gain the anterior border of this muscle, where it ends as one of the roots of the common facial vein. On the lateral surface of the pterygoid muscle a communication is established between the reflex and internal maxillary veins.

A. maxillaris interna.—As previously stated, the passage of the internal maxillary artery through the alar canal permits of its division into two parts. That part of the vessel which occurs before its entrance into the canal has already been examined. The second part, that is to say the part after the artery has traversed the canal, now falls to be discussed.

From the anterior end of the canal the artery pursues a course over the surface of the pterygoid muscles in company with the maxillary nerve. The temporal muscle and the zygomatic gland form its lateral relations. Having arrived close to the entrance to the infraorbital canal, the vessel divides into the infraorbital artery and a common stem from which the spheno-palatine and greater palatine arteries arise.

The following branches leave the second part of the internal maxillary artery : (1) The *ophthalmic artery* (a. ophthalmica) leaves the parent vessel immediately this emerges from the alar canal. A short length of the artery may now be disclosed between the temporal muscle and the periorbita, but its further examination should be deferred. (2) One or two *anterior deep temporal arteries* (aa. temporales profundæ anteriores) run for a short distance on the surface of the temporalis, and then disappear into the substance of this muscle. One of the vessels may arise from the buccinator artery. (3) The *buccinator artery* (a. buccinatoria) accompanies the buccinator nerve across the pterygoid muscles towards the last molar tooth, and ends in the cheek. (4) The *lesser palatine artery* (a. palatina minor) crosses the pterygoid muscle, to which it supplies one or more branches, and ends in the soft

palate. Small twigs also go to the hard palate. (5) The *infra-orbital artery* (a. infraorbitalis) traverses the infraorbital canal, within which it supplies vessels to the teeth, and ends on the face as the dorsal and lateral nasal arteries. A branch of some size, the *malar artery* (a. malaris) leaves the infraorbital as it enters the bony canal, and ends in the face below the eye. (6) Usually arising from a stem which also gives origin to the sphenopalatine, the *greater palatine artery* (a. palatina major) runs along the palatine canal into the hard palate. Here it is continued towards the incisor teeth, behind which it ends by anastomosing, in the form of an arch, with its fellow. Twigs anastomose with branches of the lesser palatine vessel, and a branch of some size passes through the palatine fissure into the nose. (7) The *spheno-palatine artery* (a. sphenopalatina) at once enters the nasal cavity by way of the sphenopalatine foramen. As will be seen later, the main branches of the artery ramify on the lateral wall of the nasal cavity, while smaller branches supply the mucous membrane of the ethmoidal cells and the nasal septum.

N. maxillaris.—The maxillary nerve—a division of the fifth cerebral nerve—leaves the cranium by the foramen rotundum and accompanies the second part of the internal maxillary artery across the pterygoid muscles. The nerve is medial and somewhat dorsal to the artery.

The following are the branches of the maxillary nerve: (1) The *lachrymal nerve* (n. lacrimalis¹) and (2) the *zygomatic nerve* (n. zygomaticus), after an intracranial origin, part company with the stem of the maxillary at its exit from the foramen rotundum, and soon pierce the periorbita. Their terminal filaments were examined in connection with the face. The middle part of their course will be disclosed during the dissection of the contents of the orbit. (3) The largest branches of the maxillary nerve are the two *infraorbital nerves* (nn. infraorbitales). These accompany the artery of the same name along the infraorbital canal. Immediately on their emergence from the canal, they divide into several large branches, which, after further division, arrange themselves roughly into a dorsal and a ventral group. (a) The dorsal nerves—the *external nasal branches* (rami nasales externi)—spread out over the side of the nose. (b) The ventral nerves—the *superior labial branches* (rami labiales superiores)—supply the

¹ Some authorities describe the lachrymal nerve as a branch of the ophthalmic. Analogy and its mode of origin support this view; but its association with the maxillary and its exit from the cranium along with the maxillary and zygomatic nerves seem sufficient to justify the description as here given.

upper lip, and more particularly the tactile hairs thereof. While within the infraorbital canal, the more ventral infraorbital nerve contributes *dental branches* to the teeth. (4) The *spheno-palatine nerve* (n. sphenopalatinus). The dissection of this nerve and its branches is facilitated by the extraction of the last two cheek teeth and the removal of the lateral wall of their alveoli. The spheno-palatine nerve, as such, has only a short course, inasmuch as it soon divides into the lesser and greater palatine and posterior nasal nerves: (a) The *lesser palatine nerve* (n. palatinus minor) accompanies the artery of the same name into the soft palate; (b) the *greater palatine nerve* (n. palatinus major) also follows the vessel of the same name; (c) the *posterior nasal nerve* (n. nasalis posterior) enters the nasal cavity by the spheno-palatine foramen.

Ganglion sphenopalatinum.—Lying on the pterygoid muscle, and usually underneath the infraorbital nerves, is the spheno-palatine ganglion, an elongated object of greyish colour connected by fine filaments with the spheno-palatine nerve. The (Vidian) nerve of the pterygoid canal joins the posterior extremity of the ganglion.

N. mandibularis.—The opportunity should now be seized to examine again the mandibular nerve—the most ventral division of the fifth cerebral nerve—as it leaves the cranium by the oval foramen and lies alongside the first part of the internal maxillary artery, ventral to the mandibular joint and lateral to the pterygoid muscles. The various branches of the nerve are the deep temporal, the masseteric, the buccinator, the auriculo-temporal, the pterygoid, the lingual, the inferior alveolar, and the mylo-hyoid nerves, all of which have been described as the dissection proceeded.

Ganglion oticum.—Close to the foramen ovale, the small otic ganglion lies on the mandibular nerve, with which it is connected by fine filaments. A small bundle of fibres, the lesser superficial petrosal nerve, forms a link between the ganglion and the tympanic nerve, a branch of the ninth cerebral.

The Orbit (*Orbita*).—The orbit and its contents now claim the attention of the dissector. The bony boundaries of the orbit of the dog are very imperfect, the medial wall alone being represented in the macerated skull. Of such bony wall as exists the frontal bone forms by far the greater part; though the lachrymal bone assists, as does also a narrow strip of the palatine above the crest limiting the depression from which the pterygoid muscles have their origin. Moreover, the entrance to the orbit from the face is not completely encircled by bone. Only some three-fourths of it is formed by the frontal, lachrymal, and zygomatic bones. The rest is completed by the *orbital ligament*, a strong fibrous cord bridging the gap

between the rudimentary zygomatic process of the frontal and a small projection on the zygomatic bone.

An exact definition of the orbit is produced by the stout, conical, fibrous *periorbita*, the apex of which is adherent to the bone in the neighbourhood of the optic foramen, while the base is fused with the orbital ligament, and the periosteum of the bony orbital margin. The periorbita, therefore, forms a definite separation between the orbit and the temporal and pterygo-palatine fossæ, and contains the eyeball and its various accessory structures.

The axis of the orbital cavity is not parallel to the long axis of the head; nor are the two orbital axes parallel to each other. Each axis runs in a dorsal and lateral direction from the optic foramen, and if the two axes were produced backwards they would enclose an angle of about 79° (Koschel).

Dissection.—In order to effect a proper exposure of the contents of the orbit it is necessary to remove the coronoid process of the mandible and the temporal muscle attached thereto. For convenience the orbital ligament and a part of the periorbita should also be taken away. In the removal of the periorbita care must be exercised not to injure the structures lying close to its deep face.

The *lachrymal gland* (*glandula lacrimalis*) will be found under the orbital band and over the dorsal and lateral part of the eyeball. Flat in form and curved conformably to the structures with which it is in contact, the gland is pale red in colour and distinctly lobulated. Generally its numerous ducts, which open into the superior fornix, are too small to be satisfactorily dissected.

Previously parts of the lachrymal and zygomatic nerves have been examined. The middle part of their course is now revealed. These two nerves—branches of the maxillary—lie immediately under the periorbita, and run together, or a very short distance apart, on the surface of the lateral straight muscle of the eyeball, towards the entrance to the orbit. The lachrymal nerve is the more lateral and gives branches to the lachrymal gland. The zygomatic nerve pierces the orbital ligament in order to reach the lower eyelid.

N. ophthalmicus.—The ophthalmic nerve—the most dorsal division of the fifth cerebral nerve—enters the orbit at its apex, and should be looked for between the origins of the superior and lateral straight muscles of the eyeball. It divides into the frontal, and naso-ciliary nerves.¹ Of these the first named can be examined at once, but the dissection of the naso-ciliary and its branches should be deferred for a little.

The *frontal nerve* (*n. frontalis*) lies just within the periorbita, and runs obliquely across the levator of the upper eyelid and the superior straight muscle of the eyeball to the point of

¹ See footnote, p. 210.

attachment of the orbital ligament to the zygomatic process of the frontal bone. Its distribution is to the upper eyelid and the adjacent part of the side of the nose.

M. levator palpebræ superioris.—The thin, narrow levator muscle of the upper eyelid is dorsal to the eyeball and just underneath the periorbita. Its origin is from the margin of the optic foramen, and its expanded insertion is into the upper eyelid.

M. obliquus superior.—Of the two oblique muscles of the eye, the more superior arises medial to the optic foramen. Under the

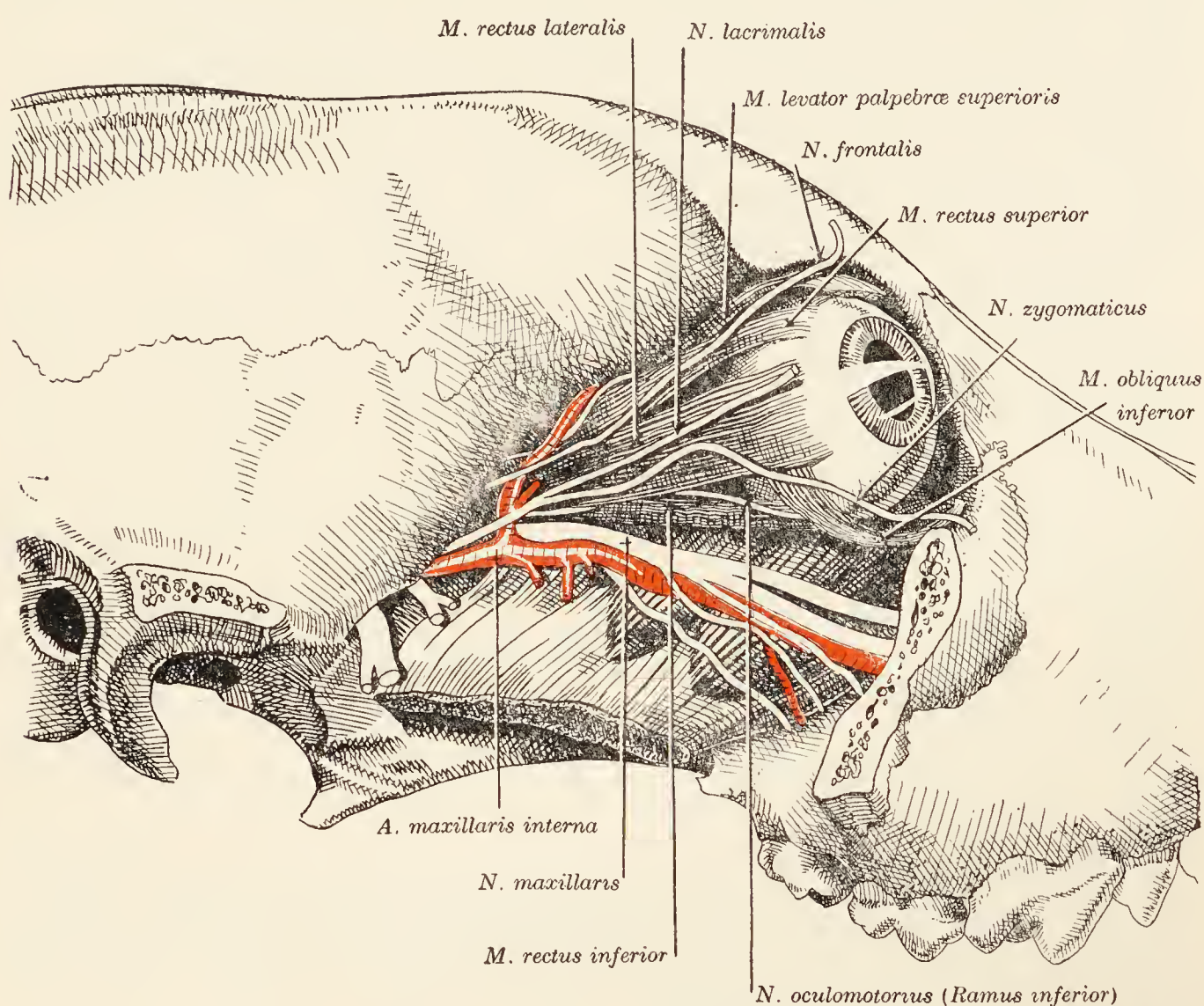

FIG. 76.—Dissection of the orbit.

zygomatic process of the frontal bone, its fleshy belly gives place to a thin rounded tendon, which, playing through a pulley, forms an angle with the rest of the muscle and is attached to the sclera after passing under the tendon of insertion of the superior-straight muscle.

N. trochlearis.—The trochlear or fourth cerebral nerve lies lateral to the superior oblique muscle, which it enters after a very short intraorbital course.

N. nasociliaris.—The naso-ciliary nerve may be regarded as ending by dividing into infratrochlear and ethmoidal nerves. The *infratrochlear nerve* (n. infratrochlearis) lies at first between the medial and superior straight muscles, but later it proceeds

towards the entrance to the orbit between the medial straight and superior oblique muscles. In order to gain the skin of the face medial to the eye, it passes below the trochlea of the oblique muscle: hence its name.

The *ethmoidal nerve* (n. ethmoidalis) gains the ethmoidal foramen, by which it leaves the orbit, by turning round the border of the medial straight muscle and then passing between this muscle and the superior oblique.

The naso-ciliary gives origin to the *long ciliary nerve* (n. ciliaris longus) which accompanies the optic nerve to the back of the eyeball and there divides into three or four filaments that pierce the sclera, and the *long root of the ciliary ganglion*.

Mm. recti oculi.—There are four straight muscles of the eyeball, namely, superior, inferior, medial, and lateral. They all arise in the neighbourhood of the optic foramen and are inserted by flattened tendons into the fore part of the eyeball.

N. oculomotorius.—The oculo-motor or third cerebral nerve enters the orbit at its apex and supplies all the muscles of the eyeball with the exception of the superior oblique, the lateral rectus and the retractor.

Two main divisions of the nerve may be distinguished. Of these the upper (ramus superior) supplies branches to the superior straight muscle of the eyeball and the levator of the upper eyelid. The lower division (ramus inferior) is larger and travels between the inferior and lateral straight muscles to end in the inferior oblique. In addition it furnishes nerves to the inferior and medial straight muscles, and parasympathetic fibres to the ciliary ganglion.

The small *ciliary ganglion* (ganglion ciliare) lies between the origins of the nerves to the inferior oblique and inferior straight muscles. Two or three *short ciliary nerves* leave it to accompany the optic nerve into the eyeball.

N. abducens.—A part of the abducent or sixth cerebral nerve will be found running along the border of the lateral straight muscle, into which it disappears at a point about the middle of the length of the muscle. In addition, the nerve supplies the retractor muscle.

M. obliquus inferior.—The inferior oblique muscle is ventral and lateral to the eyeball, and differs from the other muscles in not having its origin in the vicinity of the optic foramen. The origin is close to the lachrymal fossa, from which place the muscle passes under cover of the lateral rectus to be inserted into the sclera.

M. retractor oculi.—Composed of four distinct parts which all arise about the optic foramen, the retractor of the eyeball lies and is inserted into the sclera within the four straight muscles.

N. opticus.—The thick, rounded, cord-like optic or second cerebral nerve forms a conspicuous object in its transit from the optic foramen to the back of the eyeball.

A. ophthalmica.—As has been seen, immediately the internal maxillary artery emerges from the alar canal it give off the ophthalmic artery. This pursues a somewhat circuitous course round the structures at the apex of the orbit in order to gain the ethmoidal foramen, which it enters as the ethmoidal artery.

The branches of the ophthalmic artery are as follows: (1) Close to its origin a branch leaves it to be joined by a twig (a. ophthalmica interna) from the internal carotid artery. From this anastomosis arises the small *central artery of the retina* (a. centralis retinæ), which enters the eyeball within the optic nerve and is distributed over the anterior surface of the retina. (2) There are usually two main muscular branches (rami musculares) that supply the ocular muscles, the fat within the orbit, the periorbita, and the lachrymal gland. They also furnish *anterior ciliary arteries* to the eyeball. (3) The *lachrymal artery* (a. lacrimalis) is a small vessel accompanying the nerve of the same name and terminating in the lachrymal gland and the upper eyelid. (4) The *supraorbital artery* (a. supraorbitalis) courses along the lateral border of the superior straight muscle to reach the upper eyelid, where it anastomoses with the superficial temporal artery. (5) Two *posterior ciliary arteries* (aa. ciliares posteriores) accompany the optic nerve into the eyeball. (6) The continuation of the ophthalmic artery, the *ethmoidal artery* (a. ethmoidalis), traverses the ethmoidal foramen and gains the interior of the cranium where it divides into meningeal and nasal branches.

The Third Eyelid (*Palpebra tertia*).—On making an examination of the undissected orbit, a prominent fold of conjunctiva is observable medial to the eyeball. This is the *membrana nictitans* or free edge of the third eyelid, the basis of which is formed by a roughly triangular plate of cartilage. The deeper part of the cartilage is surrounded by a reddish glandular mass (glandula palpebræ tertiæ).

Dissection.—Before entering on the dissection of the eyeball, it is well that several specimens be secured. Some of these should be examined in the fresh condition; others should be hardened in a formol solution preparatory to their dissection. From all of them the muscles should be removed. When doing this, notice the exit of the vorticose veins about the equator of the eyeball, and the entrance of the optic nerve and the posterior ciliary arteries.

In the first place the dissector should gain some idea of the general structure of the eyeball by making sections of two specimens. One should be cut in a vertical, antero-posterior direction; the other in the plane of the equator.

The Eyeball (*Bulbus oculi*).—Although more spherical than in other domestic animals the eyeball of the dog is not a perfect sphere, as is shown by certain proportions given by Koschel. According to this observer the average transverse, vertical and antero-posterior diameters are in the proportion of 19·7, 18·7, and 20 in small dogs, and 24, 23, and 24·2 in large dogs. The excess in the antero-posterior diameter depends upon the bulging of the cornea, a part of a sphere with a shorter radius than that of the sclera by which the greater portion of the curve of the eyeball is determined.

It is found convenient to employ certain terms in the description of the eyeball. The *anterior* and *posterior poles* (polus anterior: polus posterior) are the central points of the anterior and posterior curvatures respectively. They are joined by an imaginary line—the *axis oculi*—the shortest distance between the two poles, and by *meridians* (meridiani) which follow the surface of the eyeball. The *equator* (æquator) is a line drawn equidistant from the two poles cutting the meridians at right angles.

The eyeball is composed of three concentric tunics enclosing three refracting media. The tunics are: (1) An outer, dense, fibrous coat (tunica fibrosa oculi) consisting of the posterior opaque *sclera* and the anterior transparent *cornea*; (2) a middle vascular and pigmented envelope (tunica vasculosa oculi) comprising a posterior and most extensive portion, the *choroid* (chorioid), an intermediate *ciliary body* (corpus ciliare), and an anterior diaphragm, the *iris*; and (3) an internal and thin nervous tunic, the *retina*.

The refracting media are: (1) The most posterior and most voluminous, the *vitreous body* (corpus vitreum), of jelly-like consistence; (2) the *crystalline lens* (lens crystallina), the most dense of the media; and (3) an aqueous humour that occupies the most anterior part of the eyeball.

Dissection.—In order that a complete examination may be made of the sclera and cornea it is necessary to separate them from the structures within. With great care make an incision with a knife through the sclera at the equator. The underlying choroid must not be injured; therefore the incision must stop as soon as pigment becomes visible. Then complete the incision round the equator by means of scissors. The separation of the sclera can be very readily effected, except at the junction of the sclera and cornea and at the entrance of the optic nerve. In the former position resistance is offered by the attachment of the ciliary muscle, but can be easily overcome by using a pair of closed forceps or a similar blunt instrument. The optic nerve must be severed immediately it has pierced the sclera. The fibrous tunic of the eyeball is now divided into two parts. The rest of the specimen must be preserved for future examination.

The *sclera* is a dense, resisting, white tunic, of considerable thickness in the neighbourhood of the optic nerve, and fairly thick

close to the margin of the cornea. The intermediate part, however, is relatively thin, so much so, indeed, that usually the shimmer of the dark underlying choroid imparts a bluish colour to this part of the sclera.

The free margin of the sclera (*rima cornealis*), with which the cornea is connected, is almost perfectly circular. The point of entrance of the optic nerve is not quite at the posterior pole of the eyeball, but slightly below and lateral to it. Here the fibrous sheath of the nerve—derived from the dura mater of the brain—is continuous with the sclera, and bundles of nerve-fibres pass through small orifices in the sclera. The area so pierced is known as the *cribrose lamina* (*lamina cribrosa scleræ*).

Between the sclera and the choroid is the *perichoroideal lymph space* (*spatium perichorioideale*), crossed by the fine ciliary vessels and nerves and a loose network of pigmented connective tissue known as the *lamina fusca*.

The *cornea* is transparent, of great density, and nearly circular in outline. Its thickness is greatest in the central part and becomes less towards the periphery. The edge of the cornea is overlapped by the sclera in much the same manner as a watch-glass is overlapped by the metal rim into which it fits.

The *choroid* (*chorioidea*) forms the greater part of the middle tunic of the eyeball, and is thickest about the entrance of the optic nerve. If the choroid is viewed from the front, a triangular or crescentic area, beginning either above or medial to the entrance of the optic nerve, is readily distinguished from the rest. This is the *tapetum*, and the distinctive appearance of the choroid in this position is caused by the presence of a number of superposed layers of cells (*tapetum cellulosum*). In the dog the tapetum has a metallic lustre and is often of a golden colour with a whitish or bluish periphery.

The choroid contains four strata:—(1) The outermost, the *lamina suprachorioidea*, resembling the lamina fusca of the sclera; (2) the *lamina vasculosa*, containing the larger blood-vessels; (3) the *lamina choriocapillaris*, mainly consisting of a rich network of capillary vessels; and (4) a homogeneous *lamina basalis*. The tapetum occurs between the two vascular layers.

Dissection.—In order to display the ciliary body an eyeball should be cut across a little distance in front of the equator, and the vitreous body and crystalline lens carefully removed from the anterior segment.

The *ciliary body* (*corpus ciliare*) consists of the ciliary processes and the ciliary muscle. The *ciliary processes* (*processus ciliares*) are some seventy to eighty radially arranged ridge-like thickenings of the body; each ridge becoming taller from the periphery centralwards and ending abruptly as a slightly expanded

prominence. A portion of the *hyaloid membrane* (*membrana hyaloidea*), which surrounds the vitreous body, is applied to the ciliary processes, and is radially thickened and folded, so as to present grooves and elevations intimately connected with the processes and the depressions between them. Immediately behind the ciliary processes there is a circular area, almost entirely smooth, known as the *orbiculus ciliaris*, which, however, is very narrow or even absent in the medial half of the eye.

The *ciliary muscle* (*m. ciliaris*) consists of involuntary fibres arranged, for the most part, in a meridional or radiating manner. Some fibres, however, are circular in direction. In a sagittal section of the eyeball the ciliary muscle forms a triangular mass in the neighbourhood of the junction of the sclera and cornea. The radiating fibres arise from the corneo-scleral junction and the pectinate ligament of the iris and are attached to the ciliary processes and the orbiculus ciliaris.

Dissection.—The iris must now be examined. Its posterior surface can be studied in the preparation used to show the ciliary body. To reveal its anterior surface the cornea must be removed from another eyeball.

The *iris* is a muscular diaphragm placed immediately in front of the crystalline lens. About its centre is an almost circular opening, the *pupil* (*pupilla*), which during life varies in size to regulate the amount of light entering the eye. The variations in size are governed by muscular fibres within the substance of the iris. Some of these are disposed in a circular manner and act as a sphincter (*m. sphincter pupillæ*), while others are radially arranged (*m. dilatator pupillæ*).

The iris has two margins. One (*margo pupillaris*) circumscribes the pupil. The other (*margo ciliaris*) is connected with the ciliary body and, by the *pectinate ligament* of the iris (*ligamentum pectinatum iridis*), with the posterior lamina of the cornea.

Dissection.—The retina may be demonstrated in several ways. By carefully removing the vitreous body from the eyeballs which have been sectioned sagittally and transversely, a good view of the retina from within can be obtained. It may also be studied in the specimen in which the sclera and cornea have been removed for the exhibition of the vascular tunic. In this specimen the choroid, ciliary body, and iris must be cautiously removed bit by bit.

The pigmentary (outermost) layer of the *retina* is so closely adherent to the deep face of the choroid that it is removed with this tunic. The rest of the retina consists of nervous and connective tissue. It is in the nervous layers that the fibres of the optic nerve have their origin, a circumstance that accounts for the gradual increase in the thickness of the membrane as its point of connection with the nerve is approached.

At an indistinct line, the *ora serrata*, close to the margin of the ciliary body, the nerve elements cease, and the retina suddenly becomes thinner. From this line the membrane is continued over the ciliary body (*pars ciliaris retinæ*), and thence on to the posterior surface of the iris (*pars iridica retinæ*).

When the retina is viewed from within, the entrance of the optic nerve is distinguished as a slight, round, or triangular elevation, the *optic papilla* (*papilla nervi optici*), lying a little below and lateral to the posterior pole of the eyeball. Three or four small arteries, branches of the central artery of the retina, with their satellite veins, radiate from the papilla.

Dissection.—To obtain the isolated vitreous body and crystalline lens, the method suggested by Anderson Stuart should be followed. An eyeball is allowed to lie untouched for some time—one to three days according to season. An incision is then made along the equator through the three tunics, and the two halves of the eyeball gently separated. If this is properly done, the vitreous body and lens may be allowed to drop entire into water, or still better into a stain in which they may remain for some minutes. If stained, the specimen should be well washed before examination.

The *vitreous body* (*corpus vitreum*) is a transparent, jelly-like substance occupying the posterior part of the cavity of the eyeball, and intervening between the crystalline lens and the retina. In front, adaptation to the lens necessitates the presence of a concavity, the *hyaloid fossa* (*fossa hyaloidea*). The rest of the surface of the body is convex and applied to the retina (optic and ciliary parts), but is not in any way connected with this tunic of the eyeball, except at the entrance of the optic nerve.

The surface of the vitreous body is covered by the delicate *hyaloid membrane* (*membrana hyaloidea*), which, over the ciliary body, is thickened by the accession of radial fibres. This thickened part of the membrane is known as the *ciliary zonule* (*zonula ciliaris*), and is firmly adherent to the ciliary processes to which it is adapted by a series of radial folds and grooves. Close to the margin or equator of the crystalline lens the zonule splits into two layers. The thinner of the two lines the hyaloid fossa; while the much thicker anterior layer is connected with the capsule of the lens, and thus forms its suspensory ligament.

Running through the vitreous body from the optic papilla to the back of the lens is the minute *hyaloid canal* (*canalis hyaloideus*) marking the line of the embryonic *hyaloid artery* (*a. hyaloidea*), a branch of the central artery of the retina. The canal cannot be detected in adult material unless the vitreous body has been stained.

If a blow-pipe be introduced through the suspensory ligament, a varicose canal surrounding the equator of the lens can be inflated. This is formed by the *zonular spaces* (*spatia zonularia*), bounded in

front by the suspensory ligament of the lens and behind by the hyaloid membrane covering the vitreous body.

Dissection.—Separate the lens from the vitreous body by cutting through the suspensory ligament.

The transparent and biconvex *crystalline lens* (lens crystallina) lies between the iris and the vitreous body. It should be noted that its surfaces in the dog are not so convex as in other domestic mammals. A zone between the extreme periphery and the centre of the anterior surface (facies anterior lentis) is in contact with the iris; whereas a variable amount of the central part of the surface coincides with the pupil. The posterior surface (facies posterior lentis) has a greater curve than the anterior and is received into the hyaloid fossa of the vitreous body. The central points of the surfaces are known as the *anterior* and *posterior poles* of the lens (polus anterior lentis: polus posterior lentis). Joining the two poles is the *axis* of the lens (axis lentis). In accordance with the comparative flatness of the surfaces, the margin or *equator* (æquator lentis) is moderately sharp.

If the lens be held up to the light, fine radiating lines may be detected spreading out from the central point of each surface. These indicate the planes of contact of the ends of the fibres (fibræ lentis) that compose its intimate structure. Covering the surface of the lens is a homogeneous membrane, the *capsule* (capsula lentis), thicker over the anterior than over the posterior surface.

If a fresh lens be crushed between the fingers, the peripheral part will be found to be much softer than the more central part. A hardened lens also should be broken by pressure, in order to demonstrate the concentric disposition of the laminæ of fibres that compose it.

Between the cornea in front and the iris and central part of the lens behind is the *anterior chamber of the eye* (camera oculi anterior). In the angle formed by the cornea and iris, the *angulus iridis*, the aqueous humour finds its way into the spatia anguli iridis of the ligamentum pectinatum iridis. The *posterior chamber of the eye* (camera oculi posterior) is a circular interval bounded by the iris, the peripheral part of the anterior surface of the lens, and the projection produced by the anterior extremities of the ciliary processes. The two chambers communicate with each other through the pupil, and are filled with the *aqueous humour*.

Dissection.—Remove all the muscles, etc., from about the joint between the mandible and the temporal bone on that side of the head which is yet more or less intact.

The Mandibular Joint (*Articulatio mandibularis*).—The mandibular joint occurs between the mandibular fossa of the temporal bone and the condyloid process of the mandible. The two bony

surfaces, however, are not in contact, for between them is a thin *articular disc* of cartilage (*discus articularis*) moulded upon the bony articular areas.

The joint is enclosed by a *capsule* (*capsula articularis*) attached around the articular surfaces of the two bones and also to the circumference of the articular disc. Thus it comes to pass that there are two joint-cavities; one between the temporal bone and the disc, the other between the disc and the condyloid process of the mandible; each with its own synovial lining. In general the capsule is strong, but the presence of the *temporo-mandibular ligament* (*lig. temporomandibulare*) makes it especially so laterally.

From the conformation of the bony surfaces, the only movements possible in the joint are such as result in depression and elevation of the mandible.

Dissection.—As a preliminary to the removal of the brain, the remains of muscles, etc., should be cleared away from the cranial bones. That part of the mandible which is still in position should also be taken away, as well as the zygomatic arch of that side. The cranial bones must now be cut away piecemeal with bone forceps down to the level of the zygomatic arch. This must be done very cautiously, in order that the fibrous membrane covering the brain, the *dura mater*, may escape injury. It will be observed that the *dura* is closely applied to the inner surface of the cranial bones, and that it is particularly adherent along the line of sutures. Some difficulty will be experienced in the removal of the bony tentorium, but this may be overcome by the gradual stripping of the membrane from the bone.

In the region of the foramen magnum the bone between the two occipital condyles should be removed. As this means partial destruction of a connection between the occipital bone and the atlas, note should be taken of the presence of the *dorsal atlanto-occipital membrane* (*membrana atlanto-occipitalis dorsalis*), a strong membrane passing from the edge of the arch of the atlas to the margin of the foramen magnum.

It will be noticed that the *dura mater* is firmly attached to the edge of the foramen magnum.

Dura mater encephali.—The brain is enclosed within three membranes, or meninges, of which the outermost, and at the same time the thickest and strongest, is the *dura mater*. The function of this membrane is a double one. In the first place it affords protection to the brain, which it completely surrounds. In addition it constitutes the periosteum of the inner surface of the cranial bones, as evidenced by the appearance of the membrane when it is stripped from the bones. The exposed surface of the *dura* in the specimen now being examined presents a more or less ragged appearance, due to the presence of stumps of vessels ruptured during separation of bone from membrane.

Consequently, the *dura mater* within the cranium may be regarded as composed of two layers: (1) an endocranial or periosteal layer, and (2) a supporting layer applied to the brain and forming folds between certain parts of this organ. In certain

regions the two layers are separated by venous channels, the blood-sinuses of the dura. One of these, the *sagittal sinus* (sinus sagittalis), is easily recognised as it runs in a longitudinal direction in the middle line. At the osseous tentorium the sagittal sinus divides into right and left *transverse sinuses* (sinus transversi), which are mainly contained in the temporal meatus, and consequently suffer considerable injury during the removal of the bone.

A much smaller sinus, the *occipital* (sinus occipitalis), sometimes difficult of demonstration, lies in or about the middle line behind the tentorium, that is to say, over the cerebellum.

Dissection.—Raise the dura mater from the underlying brain and make as long an incision as possible through it on each side of and parallel to the sagittal and occipital sinuses. At right angles to the first incisions, and from about the middle of their length, make an incision on each side as far as the cut edge of the cranial bones.

The *subdural cavity* (cavum subdurale)—a potential space between the dura and the arachnoid—is now opened. It will be observed that the opposed surfaces of the two membranes are smooth and glistening, and moistened by a small quantity of a serous fluid.

The *falx cerebri* is one of the folds of the supporting layer of the dura mater. It lies in the median plane between the two cerebral hemispheres, and in form resembles a sickle with a gentle curve. The convex border is attached to the middle line of the cranial vault from the crista galli to the osseous tentorium, and contains the sagittal sinus. The concave border is inferior and free.

Dissection.—Cut across the falx cerebri as close as possible to its anterior end, and turn it backwards. Veins from the interior of the brain will now be noted joining the system of blood-sinuses at the tentorium. The deep veins join to form a *straight sinus* (sinus rectus) and this, in its turn, joins the sagittal sinus. The converging point of the sinuses is known as their confluence (confluens sinuum).

The brain must now be removed. Begin by cutting across the medulla oblongata on a level with the foramen magnum. At the same level cut the basilar artery, which will be found immediately ventral to the medulla, and the spinal roots of the accessory nerves, which run lateral to the medulla. Now introduce the handle of the knife under the medulla and gently raise the brain from the base of the cranium. If the head be placed in a vertical position, with the nose resting on the table, the removal of the brain will be facilitated. The nerves and vessels associated with the base of the brain are thus put on the stretch, and should be severed one by one. In cutting the cerebral nerves it is well to divide them close to the dura on the one side, and close to the brain on the other. The last eight nerves are fairly close together, but may be distinguished by differences in size and mode of exit from the cranium. The twelfth nerve alone leaves by the hypoglossal foramen. Then comes a group formed by the eleventh, tenth, and ninth, which leave by the jugular foramen. The eighth and seventh nerves enter the internal acoustic meatus in company.

The sixth, a small nerve, and the fifth, the largest of the cerebral nerves, pierce the dura mater close together at the medial border of the temporal bone. At this stage notice that a small lobule of the cerebellum is lodged in a depression of the temporal bone. Care is necessary to remove the lobule without injury.

The fourth nerve is the smallest of all the cerebral nerves and appears round the side of the cerebral peduncle. The third nerve is much larger. The next structure interfering with the removal of the brain is the infundibulum, a hollow, median connection between the tuber cinereum and the hypophysis. Just in front of the infundibulum, and only a little distance from the median plane, are the two internal carotid arteries. A little farther forward and about the same distance from the median plane are the optic or second cerebral nerves.

The last connection of the brain is that of the olfactory nerves as they pierce the ethmoid bone. It is usually very difficult to extract the olfactory bulbs, from which the nerves arise, without injury.

If the brain when removed is not sufficiently hardened to allow of satisfactory dissection, it should be placed in a 5 per cent. solution of formaldehyde. In any case its dissection is better postponed.

The dura mater and the other structures at the base of the cranium should now be examined. The dura mater covering the basal bones of the cranium is removed with difficulty. Not only is it adherent to the bones; in addition it forms sheaths for the various cerebral nerves, and is continuous, through the foramina of the cranium, with the periosteum of the exterior.

One of the folds of dura mater, the falx cerebri, has been examined. There remain two others: the tentorium of the cerebellum and the diaphragm of the sella turcica.

The *tentorium cerebelli* is interposed between the cerebral hemispheres and the cerebellum, and, in the dog, contains an extensive central bony portion. The lateral membranous part is attached to the projecting border of the temporal bone. The free edge of the partition bounds an opening (*incisura tentorii*) by which the middle and posterior cranial fossæ communicate with each other, and can be traced forwards as far as a small projection of the sphenoid overhanging the orbital fissure.

A rudimentary *diaphragma sellæ* surrounds, and in a manner defines, the sella turcica. By means of the diaphragm the hypophysis is firmly retained within its bony bed.

Nervi cerebrales.—Each cerebral nerve, on its exit from the cranium, is provided with a sheath derived from all three cranial meninges. With the exception of the optic nerve, however, the identity of the three membranes is soon lost because of the disappearance of the arachnoid and the subsequent blending of the *aura* and *pia mater*.

The numerous small olfactory nerves leave the cranium at once by the foramina of the ethmoid bone. The optic nerve also makes a rapid exit by the foramen which bears its name. The oculo-motor nerve, on the contrary, travels for some distance

within the substance of the dura mater before it reaches its point of exit, the orbital fissure. The course of the nerve can usually be seen without dissection as it follows a line crossing, very obliquely lateralwards, the continuation of the free margin of the tentorium cerebelli. The trochlear nerve will be found just under the free edge of the tentorium in a shallow groove on the anterior surface of the temporal bone close to its apex. Thence it runs in a slightly curved manner to the orbital fissure.

To follow the trigeminal nerve, a certain amount of dissection is needed. The nerve has two roots: a large *sensory root* (portio major), and a much smaller *motor root* (portio minor). Soon after the nerve leaves the brain it passes through a short canal in the temporal bone. In order to follow the nerve satisfactorily it is necessary to strip the dura mater from the bone, and snip away the wall of the canal. Immediately the sensory root has left the canal its volume is considerably increased by the presence of the *semilunar ganglion* (ganglion semilunare), from which arise the three main divisions of the nerve, namely, the ophthalmic, maxillary, and mandibular nerves. To obtain an adequate view of the ganglion and the nerves arising therefrom, the dura mater must be raised from them. Very great care is needed in doing this, since the membrane is intimately adherent to the ganglion and the nerves. The relatively small ophthalmic nerve (n. ophthalmicus) has an intracranial course along the side of the cavernous blood-sinus to the orbital fissure. The maxillary nerve (n. maxillaris) travels to the foramen rotundum parallel to the ophthalmic nerve, but on a slightly lower level. The mandibular nerve (n. mandibularis), immediately on leaving the semilunar ganglion, traverses the foramen ovale and thus gains the exterior of the cranium. The small compact motor root of the trigeminal joins the mandibular nerve, and will be found underneath the semilunar ganglion.

The abducent nerve pierces the dura mater just below the point at which the trigeminal nerve enters the canal in the temporal bone, and runs to the orbital fissure medial to the ophthalmic nerve in the wall of the cavernous blood-sinus.

As previously noted, the seventh and eighth nerves enter the internal acoustic meatus. In a later dissection the seventh nerve will be found in the facial canal, which it traverses to gain the exterior of the cranium. The eighth nerve ends in the temporal bone in association with the internal ear.

The ninth, tenth, and eleventh nerves should be followed through the jugular foramen. As the ninth nerve emerges from the foramen it bears the *petrosal ganglion* (ganglion petrosum), from which arises the small *tympanic nerve* (n. tympanicus). This, after passing through the cavity of the tympanum, where it assists

filaments from the carotid plexus (sympathetic filaments surrounding the internal carotid artery) to form the *tympanic plexus*, unites with a delicate nerve from the geniculate ganglion of the facial to become the *lesser superficial petrosal nerve*, which joins the otic ganglion. Delicate filaments connect the petrosal ganglion with the jugular ganglion of the vagus and the cranial cervical sympathetic ganglion.

The presence of the jugular ganglion on the vagus as it is passing through the foramen of this name should be verified; as should also the origin of the auricular ramus from the ganglion.

The Sinuses of the Dura Mater (*Sinus duræ matris*).—The sagittal, transverse, occipital and straight sinuses have already been examined. There still remain for dissection the cavernous and petrosal sinuses, and the basilar plexus.

The *cavernous sinus* (sinus cavernosus) lies to the side of the sella turcica, and, behind the infundibulum, is connected with its fellow by an *intercavernous sinus*. Posteriorly the cavernous sinus is continuous with the *ventral petrosal sinus* (sinus petrosus ventralis), which lies between the apex of the petrosal bone and the body of the sphenoid, and is thence continued into the venous canal between the petrosal bone and the basilar part of the occipital. There is a transverse connection (plexus basilaris) between the two inferior petrosal sinuses just behind the dorsum sellæ.

The *dorsal petrosal sinus* (sinus petrosus dorsalis), running along the projecting border of the temporal bone and communicating with the confluence of the sinuses, is of small size in the dog.

A. carotis interna.—Entering the cranium by emerging from the carotid canal at the apex of the petrous part of the temporal bone, the internal carotid artery pursues a course in the cavernous sinus, at first sinuous, but afterwards more direct. Close to the orbital fissure, the artery pierces the dura mater and divides into branches that supply blood to the brain.

The branches at present available for examination are one or two small twigs that anastomose with the middle meningeal artery, and a larger anastomosis (by the so-called internal ophthalmic artery) with the ophthalmic artery.

A. meningea media.—The middle meningeal artery has been observed to leave the first part of the internal maxillary artery and enter the cranium by the foramen ovale. Within the cranium the artery lies between the parietal bone and the dura mater, occupying a deep groove in the bone. An anastomosis is effected with the internal carotid artery.

N. petrosus superficialis major.—A very minute nerve, the greater superficial petrosal, should be looked for underneath the

semilunar ganglion. Arising from the geniculate ganglion of the facial nerve, it enters the cranium by the carotid canal and is joined by the deep petrosal nerve from the sympathetic carotid plexus. The compound structure thus formed, known as the *Vidian nerve* or *nerve of the pterygoid canal* (n. canalis pterygoidei), finally joins the sphenopalatine ganglion.

Dissection.—The cavity of the nose must next be examined. In order to expose the interior of the cavity the skull should be sawn across on a level with the sella turcica, and a sagittal section then made by sawing parallel

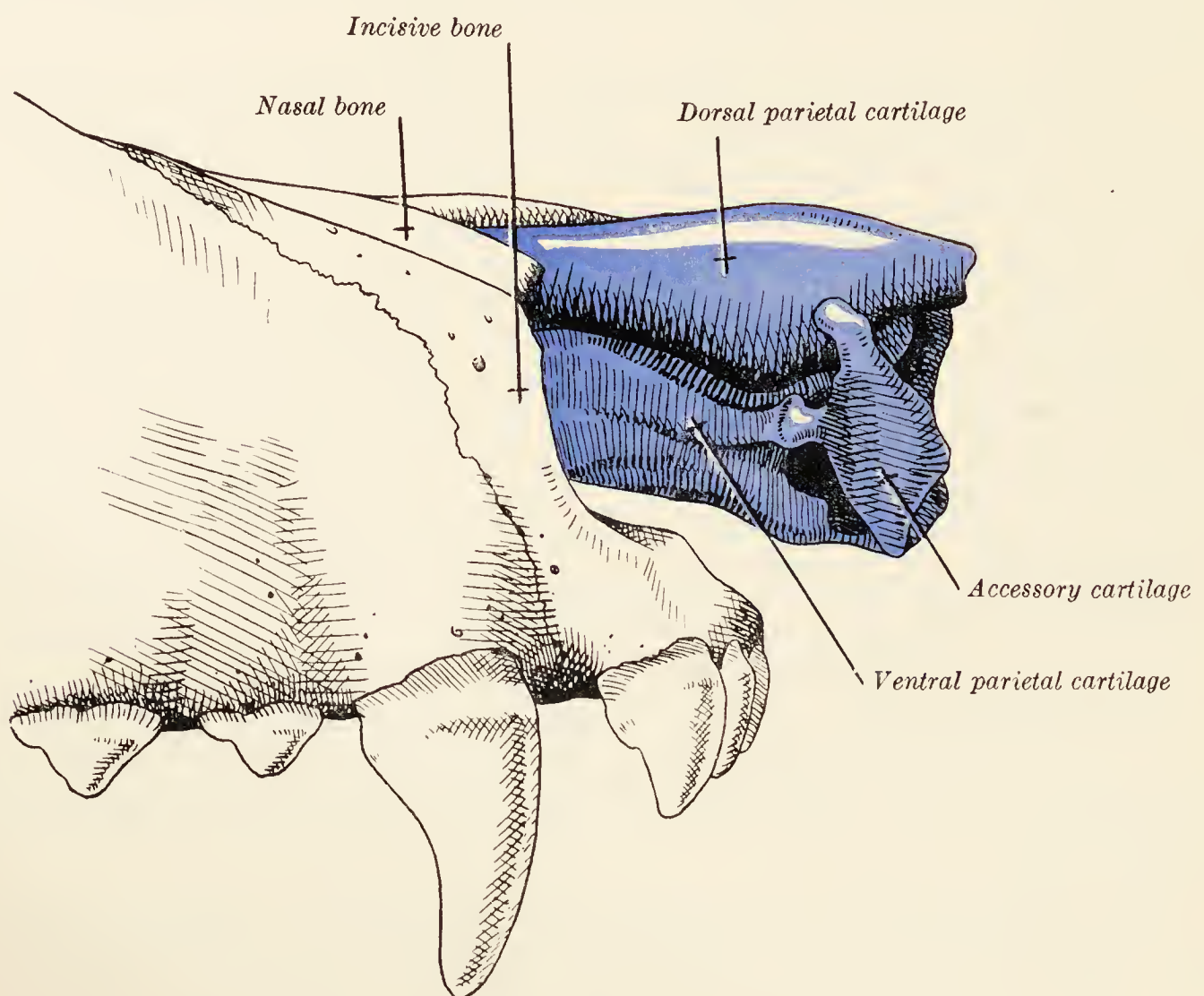

FIG. 77.—The cartilages of the nose.

to and slightly to one side of the median plane. Thus the septum of the nose will be preserved intact on one side of the plane of section.

Next examine the entrance to the nasal cavity. Observe the area of pigmented skin surrounding the nostrils. The area is covered with depressed papules, is free from hairs, and in a state of health is moist and cool. The cartilages associated with the nostrils must also be displayed.

The Nasal Cavity (*Cavum nasi*).—The nasal cavities are elongated passages extending from the nostrils to the choanæ (posterior nares), by which they communicate with the upper part of the pharynx.

The cartilaginous skeleton of the nose consists almost entirely of the *cartilage of the nasal septum* (cartilago septi nasi) with its various appendages. This projects above and beyond the incisive

bones and has its dorsal and ventral borders prolonged and curved (as dorsal and ventral *parietal cartilages*) to such an extent and in such a manner that they meet laterally. In addition, there is an independent *accessory cartilage* of roughly triangular form, lateral to the foregoing, and articulating by a diarthrodial joint with the ventral parietal cartilage.

The composition of the septum between the two nasal cavities will be disclosed by stripping off the mucous membrane covering it. The septum is partly bony, partly cartilaginous. By far the greater portion of the *bony nasal septum* (septum nasi osseum) is formed by the vomer and the perpendicular plate of the ethmoid,

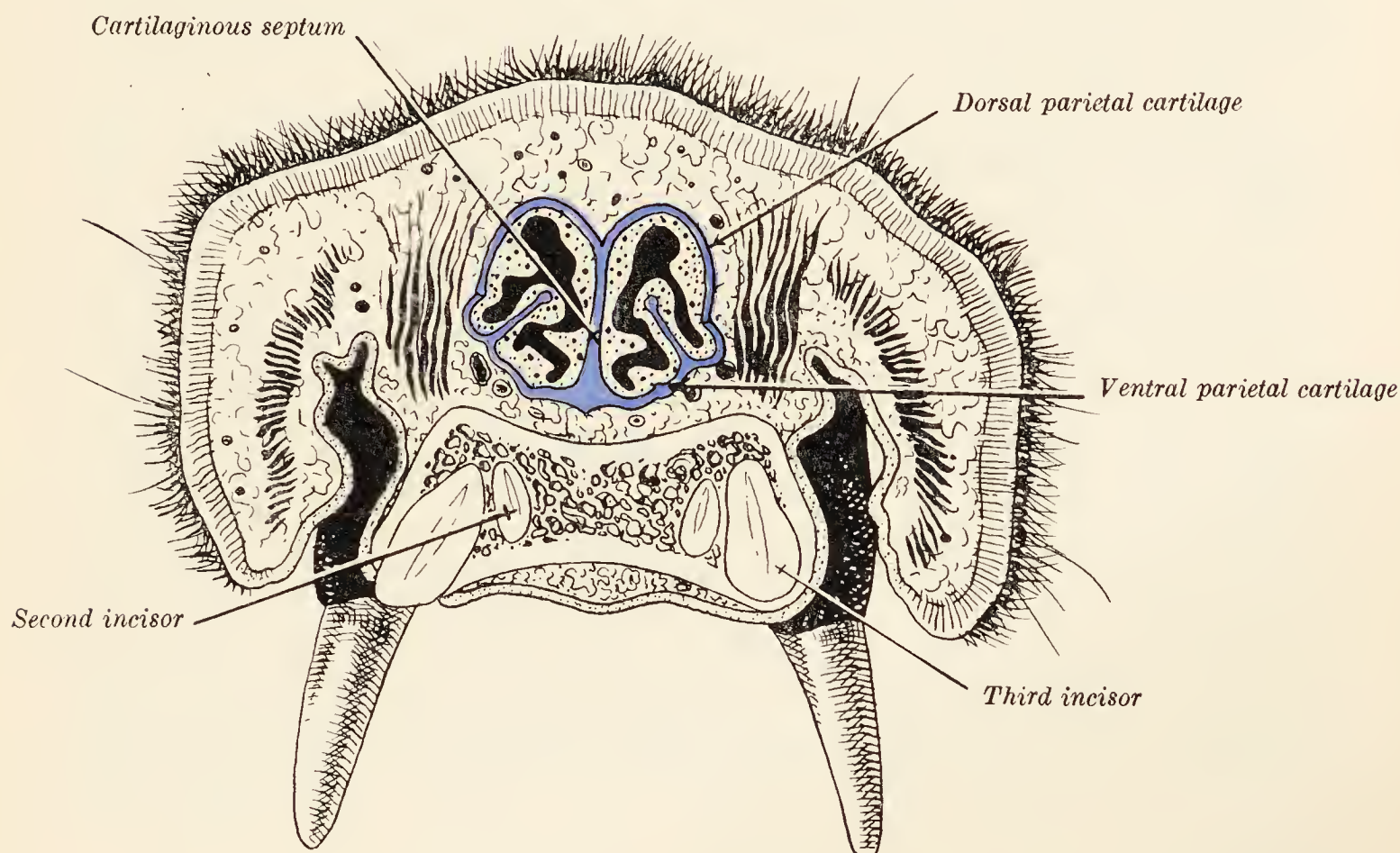

FIG. 78.—Transverse section of the nose on a level with the third incisor tooth.

but ridges projecting from the frontal and nasal bones play an auxiliary part.

The cartilage of the septum fits between the two plates of the vomer, and fills the interval between this bone, the perpendicular plate of the ethmoid and the nasal bones. As already stated, the cartilage is continued forwards above and beyond the incisive bones, where it is more or less movable.

Dissection.—By the exercise of a reasonable amount of care, the septum may be removed bit by bit in such a way that the mucous membrane clothing its opposite side is left intact. This permits the dissector to examine the blood-vessels and nerves of the partition. In removing the posterior part of the septum a horizontal plate of bone, the transverse lamina of the ethmoid, which joins the vomer, will be observed to cut the nasal cavity into upper and lower divisions.

Like that of the nasal cavity generally, the mucous membrane covering the septum is richly supplied with both vessels and nerves. The vessels are derived from the ethmoidal branch of the ophthalmic artery, which ramifies over the upper area of the septum, and the nasal branch of the sphenopalatine artery, which supplies the lower region.

The nerves are derived from two sources: (1) The olfactory nerves are distributed over the dorsal and posterior part of the septum and also supply the vomero-nasal organ; (2) the trigeminal nerve contributes branches from both its ophthalmic and its maxillary divisions. The ethmoidal branch of the ophthalmic nerve terminates over the dorsal part of the septum, and the nasal branch of the sphenopalatine nerve supplies the lower part.

Dissection.—With a pair of scissors cut along the upper border of the septal mucous membrane, and so obtain a view of the interior of the nasal cavity.

Each nasal cavity is narrow and elongated, but its relative length in the dog is largely dependent upon the breed. Its narrow dorsal boundary or roof is formed by the nasal and frontal bones, while the palatine, maxillary, and incisive bones enter into the composition of its floor. The nasal septum constitutes the medial wall. The lateral wall is very uneven as the result of the projection of the turbinated bones and the ethmoidal cells into the cavity. The dorsal turbinated bone (*concha nasalis superior*) is relatively much narrower and has a smoother surface than the ventral turbinated bone (*concha nasalis inferior*). The ethmoidal cells form an elongated triangular mass insinuated between the posterior ends of the two turbinated bones.

The intrusion of the turbinated bones divides the nasal cavity into passages, the *meatus nasi*. The *upper meatus* (*meatus nasi superior*) is narrow and shallow; the *middle meatus* (*meatus nasi medius*) is short and narrow and divides posteriorly into two parts, the upper of which joins the meatuses of the ethmoid; and the *lower meatus* (*meatus nasi inferior*) is narrow in front but becomes more spacious behind after having been joined by the lower limb of the middle meatus. These three passages are put into communication with each other by the *common meatus* (*meatus nasi communis*), a cleft-like channel intervening between the turbinated bones and the nasal septum.

As was observed during the removal of the septum, the posterior part of the cavity of the nose is divided into two parts by the transverse lamina of the ethmoid. The dorsal and more extensive portion is olfactory in function, and is furnished with a thick and yellowish mucous membrane. Below the lamina is the

naso-pharyngeal meatus (meatus nasopharyngeus), communicating with the pharynx and respiratory in function.

The most anterior part of the nasal cavity, *i.e.* that part corresponding to the movable septum, forms the *vestibule* of the nose (vestibulum nasi) and contains two mucous folds continuous with the two turbinated bones. The dorsal fold as such soon disappears, and its place may be said to be taken by two short, oblique folds. The ventral fold expands anteriorly and ends abruptly. Close to the floor of the vestibule, and on a level with the end of the ventral mucous fold, is the opening of the *naso-lachrymal duct* (ductus nasolacrimalis) by which the tears reach the nose.

If a fine probe be introduced into a small opening at the side of the incisor papilla, it will traverse the *naso-palatine duct* (ductus nasopalatinus) and appear in the floor of the nasal cavity close to the septum and on a level with the canine tooth. Into the duct opens the tubular *vomero-nasal organ* (organon vomeronasale), which is enclosed in the *vomero-nasal cartilage* (cartilago vomeronasale) situated along the base of the nasal septum, and is innervated by the olfactory nerve and the nasal branch of the sphenopalatine.

Dissection.—The frontal and maxillary sinuses must now be examined. The former was opened when the skull was sawn longitudinally.

The maxillary sinus is best opened from the outside. As a preliminary step the infraorbital canal should be opened up and cleared of its contents. The inner wall of the canal is formed by a thin plate of bone that may be easily removed without injury to the underlying mucous lining of the sinus. The bony opening may be enlarged as much as desired and the mucous membrane may then be incised to such an extent as will allow of a good view of the interior.

The *maxillary sinus* (sinus maxillaris) has an oval outline and coincides in extent with the last four maxillary teeth. It will be noted that the communication between the sinus and the nasal cavity (aditus nasomaxillaris) is large and oval, but is not in the lowest part of the sinus. The aditus opens into the nasal cavity close to where the ventral limb of the middle meatus joins the inferior meatus.

The *frontal sinus* (sinus frontalis) is usually of good size, and more or less perfectly divided into two or more parts, but in this respect much depends upon the breed of the dog that is being dissected. The sinus opens into the upper ethmoidal meatus of the nasal cavity.

Examination of the mucous membrane covering the lateral wall of the nasal cavity shows that a certain zone in the vestibule is distinguished by the possession of pigment. The rest of the mucous membrane of the lateral wall, like that of the septum, is divided into an upper olfactory (regio olfactoria) and a lower

respiratory region (*regio respiratoria*). Though the olfactory membrane is thicker than that over the rest of the wall, the limits of the regions are not recognisable with the naked eye. The nerves supplying the lateral wall of the cavity are similar in origin to those of the septum.

Dissection.—Remove the muscles that still remain attached to the spinous and transverse processes of the vertebræ. Then open the vertebral canal by cutting through the arches of the vertebræ just within the articular processes. Those parts of the bones that are now removed must be left attached to each other: in other words, the ligaments connecting them must be preserved intact for future study.

This dissection will expose the spinal cord within its membranes, the roots of the spinal nerves, and certain blood-vessels.

Little difficulty will be experienced in demonstrating a series of spinal veins emerging from the vertebral canal by the intervertebral foramina; and, if the spinal cord is raised somewhat from the bodies of the vertebræ, their connection with a *longitudinal vertebral sinus* on each side will be revealed. Into the sinuses open veins that drain the bodies of the vertebræ.

Unless the subject has been well injected it will be difficult to detect the small spinal arteries that enter the vertebral canal by the intervertebral foramina. These are derived from the vertebral, intercostal, lumbar, and sacral vessels, reinforce the ventral spinal artery, and supply blood to the spinal cord, the spinal meninges, and the bodies of the vertebræ.

The Spinal Meninges.—Surrounding the spinal cord are three membranous envelopes—the meninges—continuous with those that cover the brain. A certain amount of soft fat covers the outermost of these and must be removed before a satisfactory examination can be made.

The *spinal dura mater* (*dura mater spinalis*) is in the form of a tough, fibrous tube, continuous with the cranial dura mater at the foramen magnum and extending into the sacrum. The tube is of uneven calibre. Wide and fitting the spinal cord loosely in the cervical and lumbar regions, it is narrower and much more closely applied to the cord in the thoracic region. Posteriorly it tapers rapidly to its sacral termination. Along each side the roots of the spinal nerves pierce the wall of the dural tube, and in doing so derive a thin fibrous sheath therefrom.

Dissection.—The dura mater must now be carefully slit along the middle line. This having been done, the smooth nature of the interior of the tube will be manifest. The interval between the dura and the arachnoid is known as the *subdural cavity* (*cavum subdurale*).

It is obvious that differences exist between the dura mater covering the brain and its continuation over the spinal cord. The cranial dura mater is closely adherent to, and forms the periosteum

of, the cranial bones. The spinal dura mater is separated from the vertebræ by a space (*cavum epidurale*) in which is a certain amount of fatty tissue. The cranial dura mater consists of two layers, from one of which membranous partitions are formed. The spinal dura mater corresponds to the inner of these two layers only. Venous sinuses are present in the cranial dura mater, while the corresponding membrane of the spinal cord is devoid of them.

The *spinal arachnoid* (*arachnoidea spinalis*), the second tubular investment of the spinal cord, is very delicate and transparent. Continuous anteriorly with the arachnoid of the brain, posteriorly it forms a loose investment for the cauda equina and ends by joining the other meninges. Between the arachnoid and the underlying pia mater is the *subarachnoid space* (*cavum subarachnoidale*).

Dissection.—Remove the arachnoid mater from a length of the cord and so expose the pia mater.

The *spinal pia mater* (*pia mater spinalis*) is a thin but tough, fibrous and vascular membrane closely applied to the surface of the cord and continued into the ventral median fissure.

Connecting the pia mater with the dura mater and suspending the cord in the dural sheath, the *denticulate ligament* (*ligamentum denticulatum*) is attached continuously along the lateral border of the spinal cord. Its connection with the dura mater, however, is interrupted and in the form of pointed teeth, which reach the dura mater between the apertures of exit of successive spinal nerves.

The Spinal Cord (*Medulla spinalis*).—The spinal cord is a bilaterally symmetrical cylindrical mass of nerve matter extending from the foramen magnum, where it is continuous with the medulla oblongata of the brain, to the seventh lumbar vertebra. Its caudal extremity rapidly tapers, thus forming the *conus medullaris*, beyond which is the *filum terminale*. The last named is a thin, thread-like structure, mainly composed of pia mater, but containing some small amount of nervous tissue.

A certain degree of dorso-ventral flattening is observable in most of the spinal cord, but this is trifling in the thoracic region and absent in the conus medullaris. The thickness of the cord is not uniform. Those parts are thickest from which spring the nerves forming the limb-plexuses. Thus it comes to pass that there are two enlargements, a *cervical swelling* (*intumescentia cervicalis*) and a *lumbar swelling* (*intumescentia lumbalis*). The longest stretch with a uniform diameter is the thoracic part of the cord.

Leaving each side of the spinal cord are thirty-four or thirty-five spinal nerves (*nervi spinales*), classified according to the vertebræ

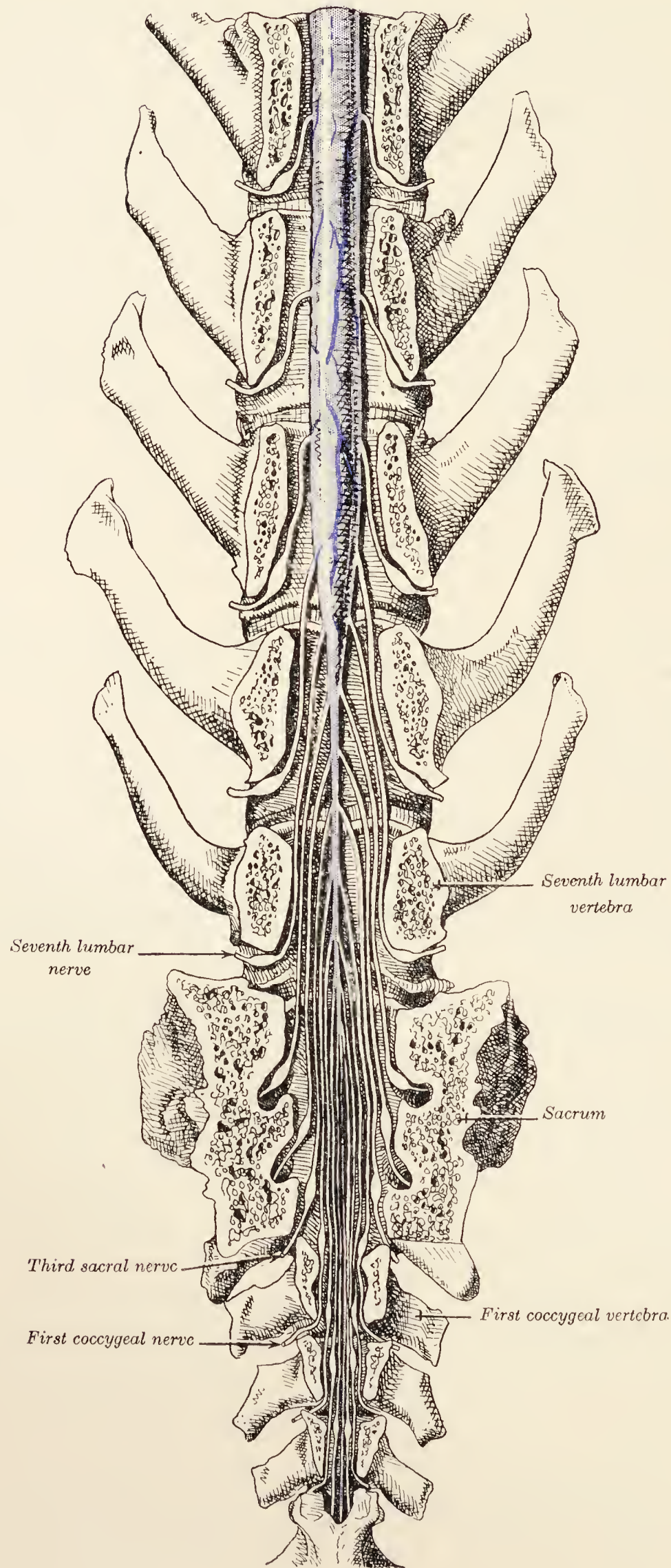

FIG. 79.—Cauda equina. The dura mater is coloured blue.

behind which they leave the vertebral canal. The number of nerves agrees with the number of vertebræ in the thoracic, lumbar, and sacral regions; but in the cervical region there are eight nerves, the first leaving the vertebral canal by the intervertebral foramen of the atlas. The number of coccygeal nerves is four or five.

Each spinal nerve is formed by the union of two roots, a dorsal and a ventral. Each root in its turn is compounded of a number of rootlets that leave the lateral aspect of the cord. The rootlets of the dorsal root leave the cord along a definite line; but those of the ventral root emerge from a narrow longitudinal area. The two roots pierce the dura mater separately, though close together, and join to form the mixed spinal nerve within the intervertebral foramen, except in the sacral and coccygeal regions, where union takes place within the vertebral canal. Immediately before the union is effected the dorsal root expands into an oval grey swelling, the *spinal ganglion* (ganglion spinale).

Because of the disparity in the length of the spinal cord and the vertebral canal that contains it, and because the cord only reaches as far as the seventh lumbar vertebra, it follows that all the spinal nerves do not leave the cord on a level with their foramina of exit from the canal. In other words, it is necessary that most of the nerves must travel, for a longer or shorter distance, within the vertebral canal before gaining egress. Only the first six nerves pass straight and immediately from the spinal cord to the intervertebral foramina. At the seventh cervical nerve an obliquity begins and thereafter gradually increases to such a degree that the terminal part of the cord is surrounded by a cluster of nerve-roots known as the *cauda equina*.

Dissection.—Now cut the spinal nerves at the intervertebral foramina and remove the spinal cord from the vertebral canal.

The membranes should be re-examined at this stage, and the ventral spinal artery (a. spinalis ventralis) recognised as it runs along the ventral median fissure of the cord. When this has been done, the membranes must be removed, so that the exterior of the cord itself may be studied.

By examination of the exterior of the spinal cord the dissector may readily satisfy himself as to its bilateral symmetry. A deep *ventral median fissure* (fissura mediana ventralis) runs the full length of the ventral aspect and, in conjunction with a faint *dorsal median groove* (sulcus medianus dorsalis), divides the surface into two symmetrical halves. Each half is subdivided into three *funiculi* (ventral, lateral, and dorsal) by the *dorsal* and *ventral lateral grooves* (sulcus lateralis dorsalis: sulcus lateralis ventralis) along which the dorsal and ventral rootlets of the spinal nerves emerge. Of the two, the dorsal lateral groove is

much the more definite, and persists on the conus medullaris after the ventral lateral groove has disappeared. In the cervical region, a *dorsal intermediate groove* (sulcus intermedius dorsalis) divides the dorsal funiculus into a medial *fasciculus gracilis* of Goll and a lateral *fasciculus cuneatus* of Burdach. Goll's fasciculus is much the narrower.

Sections should be made across the cord in different regions and the cut surfaces studied. In these the bilateral nature of the cord is obvious. The ventral median fissure cuts into it to a considerable depth, and a *dorsal median septum* (septum medianum dorsale) continues the dorsal median groove into the interior. Each half contains grey and white matter; the former more deeply placed and in the form of a curved or comma-shaped mass. The grey matter is continued from one side of the cord to

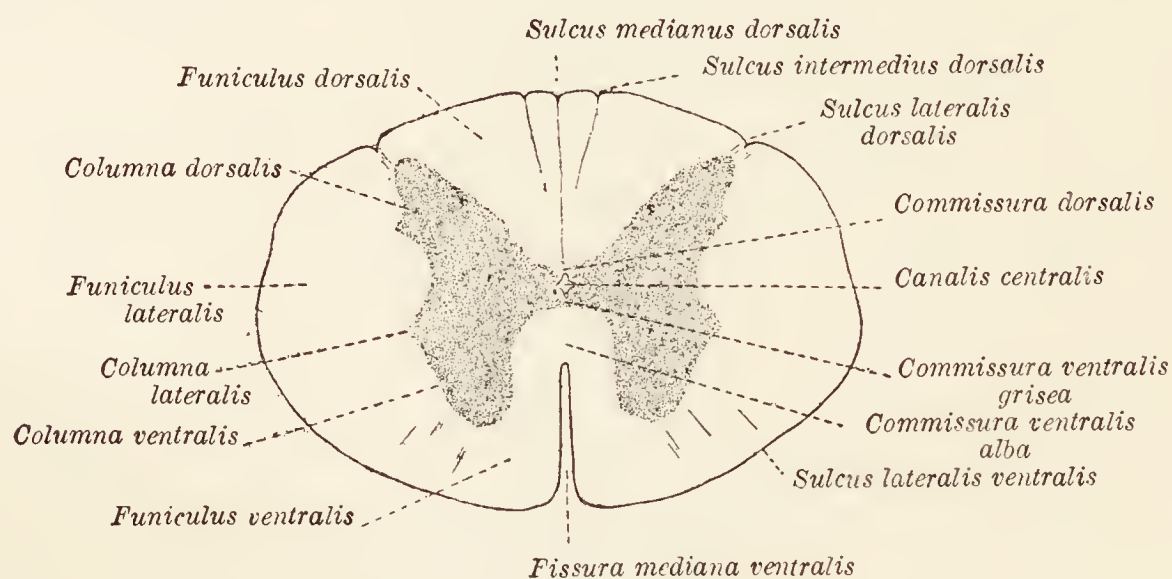

FIG. 80.—Diagram of a transverse section of the spinal cord.

the other by the *dorsal* and *ventral grey commissures* (*commissura dorsalis grisea* : *commissura ventralis grisea*), between which is the *central canal* of the cord (*canalis centralis*) surrounded by the *central grey matter*.

The exact shape of the sectional area of the grey matter varies considerably in different regions, but in the main it may be indicated by saying that it resembles the capital letter **H**; the cross-bar of the letter being represented by the grey commissures. Each half of the cord contains a *dorsal* and *ventral column* of grey matter (*columna dorsalis* : *columna ventralis*), of which the ventral is the larger, and terminates bluntly some distance from the surface. The dorsal column approaches the surface very nearly, and terminates in sections in a pointed apex, which is capped by a particular kind of grey matter called *substantia gelatinosa* (Rolandi) from its semi-transparent character. Occasionally a slight constriction, or *neck* (*cervix columnæ dorsalis*), marks off this column from the rest of the grey matter.

In some regions of the cord a projection—the *lateral column* (columna lateralis)—may be detected opposite the grey commissures; and it is often difficult to define clearly the boundary of the grey matter in the concavity formed by the dorsal and ventral columns, owing to the presence of the *formatio reticularis*, an admixture of grey and white matter.

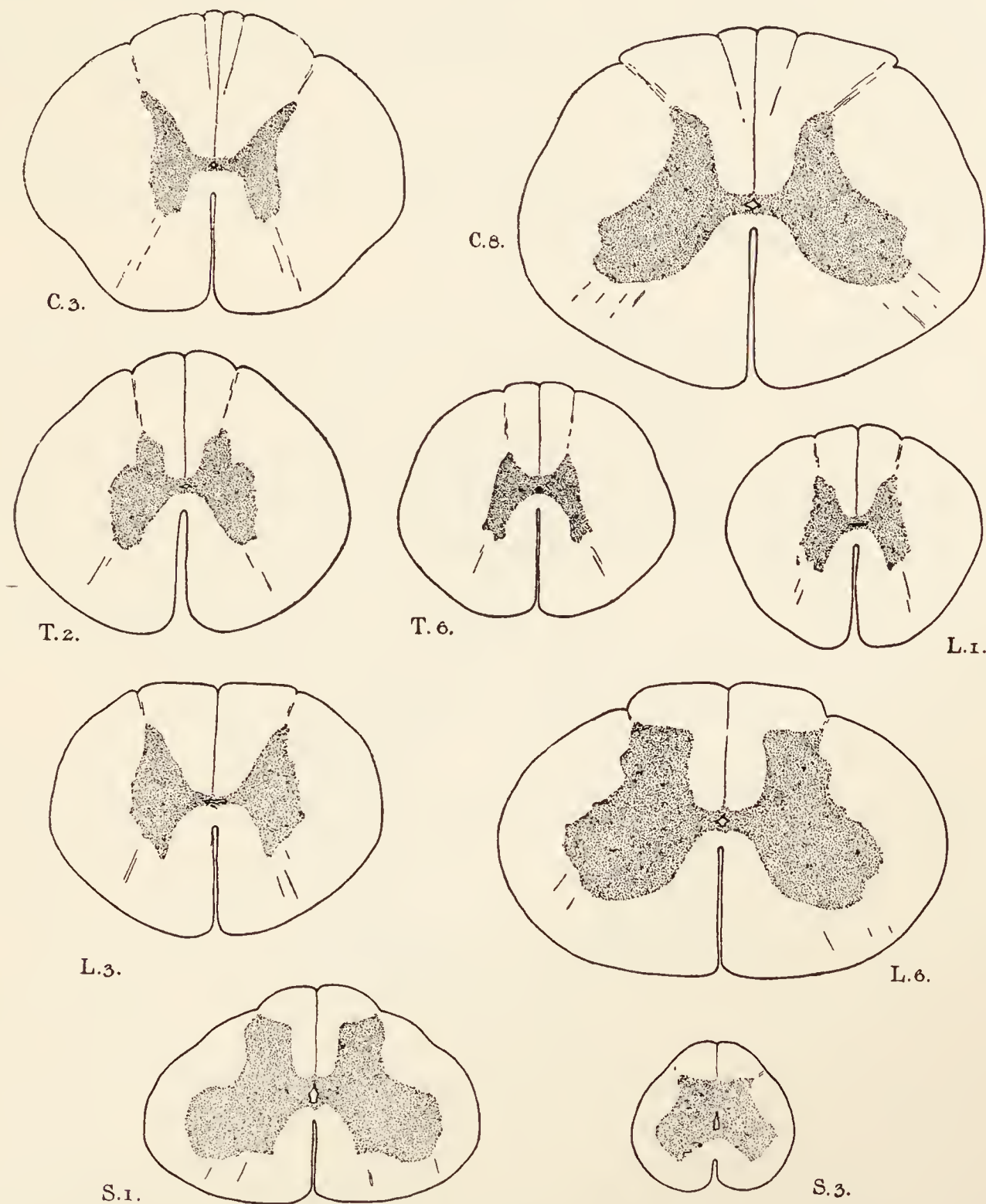

FIG. 81.—Transverse sections of the spinal cord at different levels, drawn to scale.
C. 3, etc., indicate the segments.

The grey columns are largest in the cervical and sacral regions and particularly so on a level with the origin of those nerves that form the limb-plexuses; while they are smallest in the thoracic and early lumbar regions.

The white matter is disposed external to the grey columns, and consequently is divided into the three funiculi already mentioned. A *dorsal funiculus* (funiculus dorsalis), triangular in section, lies

between the dorsal grey column and the dorsal median septum. A *lateral funiculus* (funiculus lateralis) occupies the concavity lateral to the grey columns. A *ventral funiculus* (funiculus ventralis) fills the interval between the ventral grey column and the ventral median fissure. The two ventral funiculi are connected across the bottom of the fissure by the *white commissure* (commissura ventralis alba). From the circumstance that the ventral grey column does not reach the surface, it is obvious that the lateral and ventral white funiculi are only imperfectly separated.

As previously stated, in the cervical region the dorsal funiculus is divided into a fasciculus gracilis and a fasciculus cuneatus by the dorsal intermediate groove.

The Brain (*Encephalon*).—It is best to begin the examination of the brain by a general inspection of its external conformation. The organ in its entirety has an irregularly ovoid shape, the broader, posterior end being formed mainly by the medulla oblongata and the cerebellum, but partly also by the cerebral hemispheres. The laterally compressed anterior extremities of the cerebral hemispheres, capped by the olfactory bulbs, constitute the narrow end of the ovoid. Of all the component parts of the organ, the cerebral hemispheres are by far the most bulky, and it is these that contribute the greatest transverse diameter.

Viewed from the dorsal aspect the hemispheres are the most conspicuous objects, though a part of the cerebellum may be seen as well as a small section of the medulla oblongata. A *longitudinal fissure* (fissura longitudinalis cerebri) separates the two hemispheres, while a *transverse fissure* (fissura transversa cerebri) divides the hemispheres and the cerebellum from each other.

On regarding the brain from the ventral aspect a considerable number of structures are distinguishable. Of these, only the most conspicuous need be mentioned here. Continuous with the spinal cord at the posterior end of the brain is the *medulla oblongata*, a dorso-ventrally flattened column somewhat similar to the spinal cord in external appearance. Immediately in front of the medulla there is a broad, transverse band, the *pons*, which can be readily followed laterally into the cerebellum. Appearing at the anterior border of the pons are two thick, rounded cords, the *cerebral peduncles*, which, after a diverging course, disappear into the cerebral hemispheres. Between the two peduncles is a depression, the *interpeduncular fossa*, containing a white eminence, the *mammillary body*, and a grey prominence, the *tuber cinereum*. With the latter, the hypophysis is connected by the hollow stalk-like *infundibulum*. The *optic tracts* approach each other and finally blend at the *optic chiasma*, which lies immediately in front

of the tuber cinereum. The rest of the ventral view is occupied by parts of the cerebral hemispheres.

The Cranial Meninges.—Of the three membranous coverings of the brain, the dura mater has already been examined.

Continuous with, and structurally similar to the corresponding membrane of the spinal cord, the *arachnoid* of the brain (*arachnoidea encephali*) is, for the most part, closely related to the pia mater. Over the summit of the cerebral convolutions the two membranes form practically a single covering, but in other

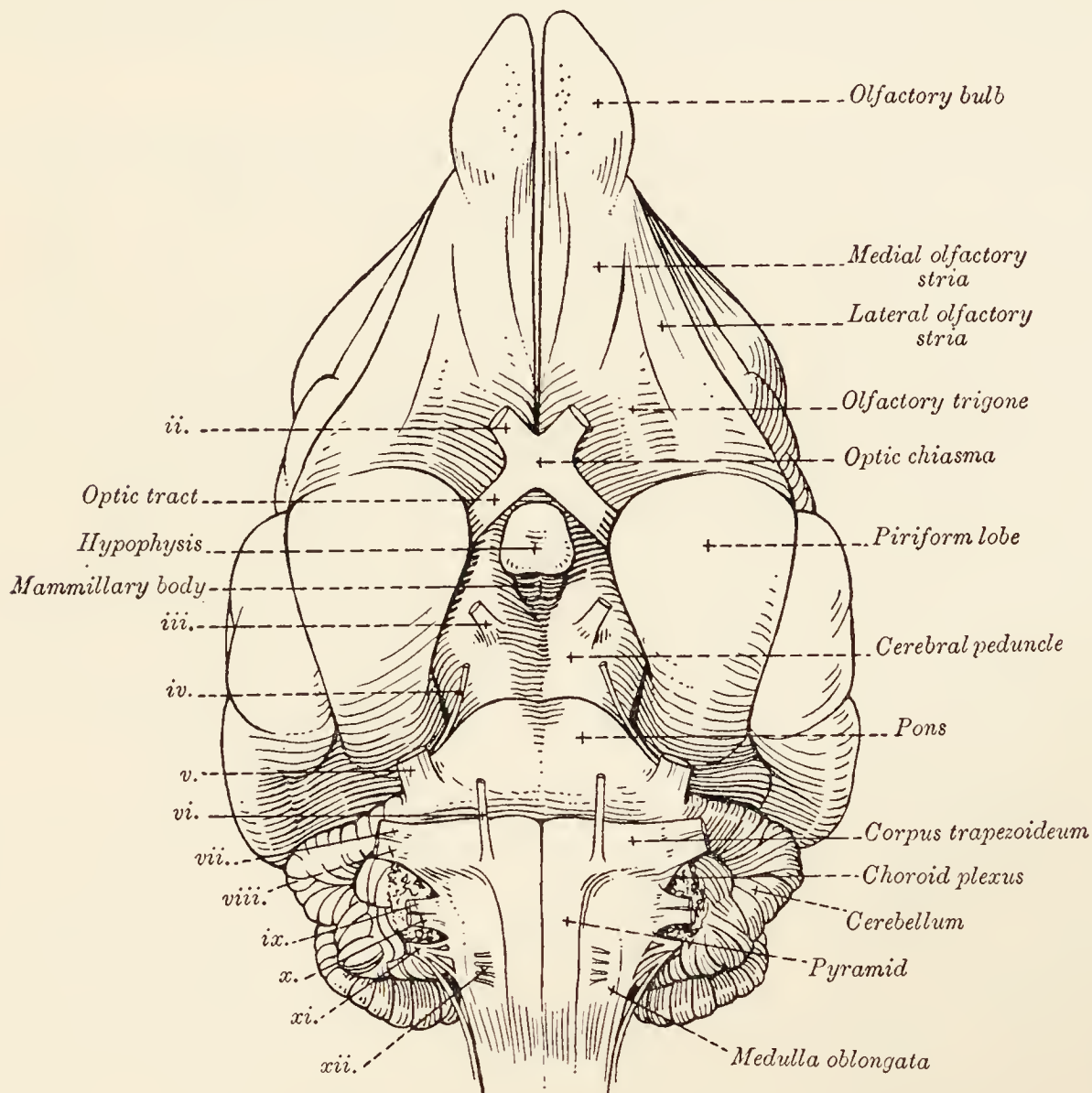

FIG. 82.—The base of the brain.
ii, iii, etc., refer to the cerebral nerves.

situations they are separated by a *subarachnoid space* (cavum subarachnoidale), of variable depth, across which passes a felt-work of fine fibres. In some places, for example at the base of the brain, the subarachnoid space is considerable and forms *subarachnoid cisterns* (cisternæ subarachnoidales). A cistern of some magnitude exists between the medulla and the cerebellum (cisterna cerebellomedullaris). Another lies over the interpeduncular fossa (cisterna interpeduncularis). A third is related to the optic chiasma (cisterna chiasmatis), and is continuous on each side with a small cistern in the lower part of the Sylvian fissure (cisterna fossæ lateralis cerebri).

The thin *pia mater* of the brain (*pia mater encephali*) follows all the inequalities of its surface, and is highly vascular since the smaller branches of the chief cerebral arteries ramify in it preparatory to entering the brain-tissue. Consequently, when the membrane is raised, its deep surface is rough and shaggy from the presence of minute ruptured vessels.

Later dissection will show that folds of *pia mater* are included in the transverse fissure between the cerebrum and the cerebellum, and between the cerebellum and the medulla oblongata.

Dissection.—Cautiously strip the arachnoid from the base of the brain, and follow the arteries thus exposed as far as possible without injury to the brain-tissue.

The Arteries of the Brain.—The brain is supplied with blood from three main sources, namely, the single basilar artery and the right and left internal carotid arteries.

Arteria basilaris.—The basilar artery is formed within the vertebral canal by the union of branches of the right and left cerebro-spinal arteries. The single, median vessel, so formed, enters the cranium by the foramen magnum and runs ventral to the medulla and pons to end by dividing into right and left branches a short distance behind the mammillary body. In its course the basilar artery contributes a number of small branches to the medulla and pons, and about its termination a multitude of fine branches leave it to enter the apertures of the posterior perforated substance between the cerebral peduncles.

In addition the basilar artery has branches of larger size and specific name. (1) The *posterior cerebellar arteries* (aa. cerebelli posteriores) arise close to the foramen magnum and run, right and left, round the lateral margins of the medulla oblongata to be expended in the cerebellum. (2) The small *internal auditory arteries* (aa. auditivæ internæ) are branches either of the basilar or of the posterior cerebellar arteries. Each enters a temporal bone along with the acoustic nerve and ends in the tympanum. (3) The *anterior cerebellar arteries* (aa. cerebelli anteriores) leave the terminal branches of the basilar artery. Bending round the lateral borders of the mid-brain, and following the pons, they terminate chiefly over the anterior surface of the cerebellum. (4) After the origin of the anterior cerebellar arteries, the two terminal branches of the basilar may be regarded as becoming the *posterior cerebral arteries* (aa. cerebri posteriores). Each of these is joined by the posterior communicating branch of the internal carotid artery, and then disappears from the present dissection by passing between the cerebral hemisphere and the cerebral peduncle. The posterior cerebral arteries are chiefly concerned in supplying the posterior part of the cerebral hemispheres.

Arteria carotis interna.—The termination of the internal carotid artery will be found immediately lateral to the optic chiasma. About this point the artery contributes a *posterior communicating* branch (a. communicans posterior) to the posterior cerebral artery, and then immediately divides into the middle and anterior cerebral arteries.

The *middle cerebral artery* (a. cerebri media) gains the lateral cerebral (Sylvian) fissure, and spreads out over almost the whole of the lateral surface of the cerebral hemisphere. A small *choroidal artery* (a. chorioidea) leaves the middle cerebral close to its

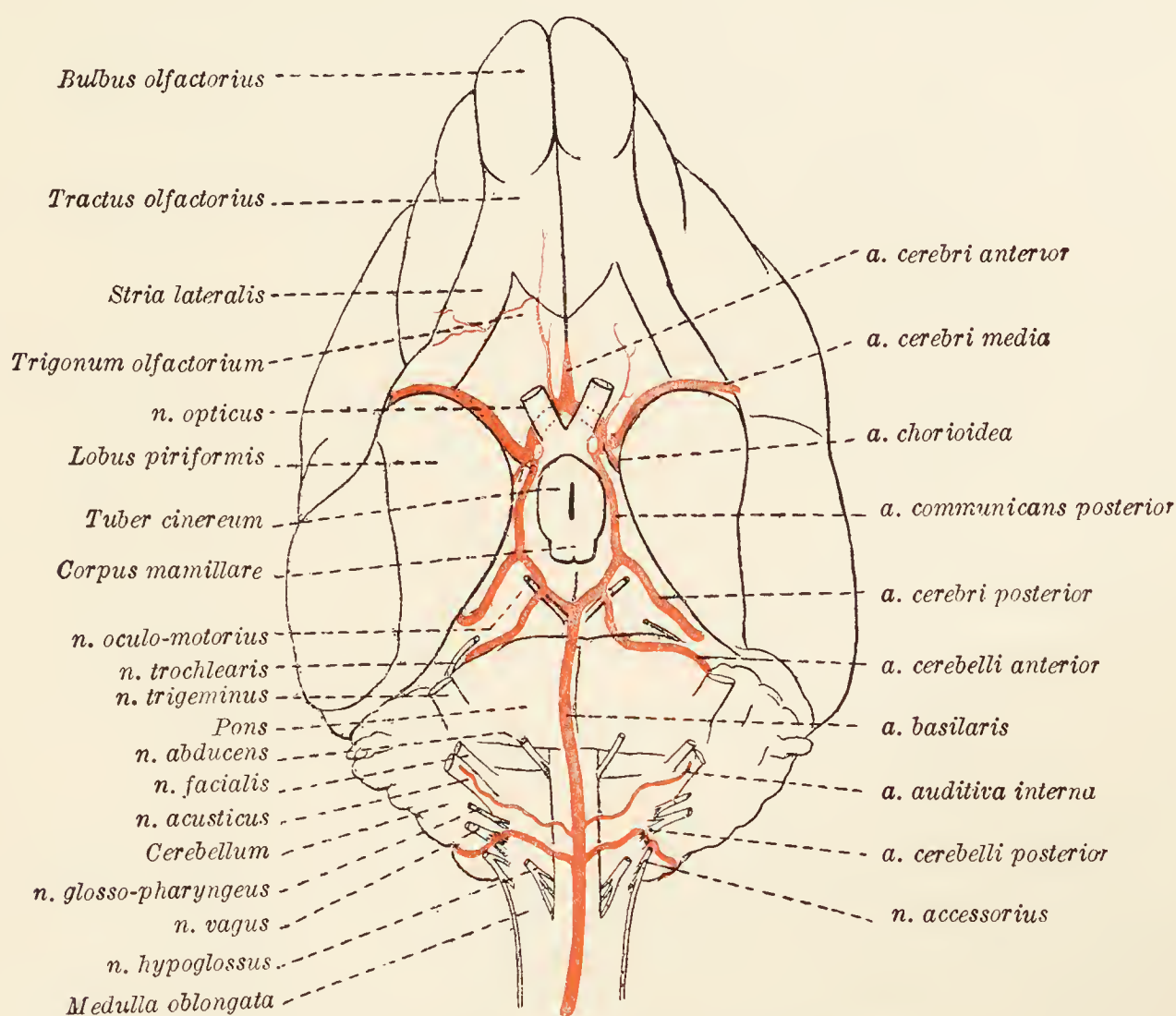

FIG. 83.—Arteries at the base of the brain.

origin, and follows the optic tract to end in the choroid plexus of the lateral ventricle.

The *anterior cerebral artery* (a. cerebri anterior) passes dorsal to the optic nerve, and, converging upon the median plane, either fuses with its fellow artery of the other side of the brain, or is joined to this by a transverse *anterior communicating artery* (a. communicans anterior). It ends by ramifying over the medial surface of the hemisphere.

Circulus arteriosus.—The anastomoses mentioned above result in the production of the *arterial circle* (of Willis) which lies in the depressed area in front of the pons. Anteriorly the circle is formed by the direct or indirect union of the anterior cerebral arteries. Laterally the posterior communicating arteries link the

anterior to the posterior part of the circle, which is completed behind by the two terminal branches of the basilar artery.

Dissection.—Remove the membranes and vessels from the base of the brain. This must be done with the utmost care in order to avoid injury to the brain-tissue generally, but especially to prevent tearing away the roots of the several cerebral nerves. The relation of the pia mater to the nerve-roots is so intimate that it is safest to cut the membrane with scissors around each root.

It is well to preface the detailed examination of the brain by a cursory inspection of certain structures at its base.

The ventral aspect of the medulla oblongata is divided into two lateral halves by a *median ventral fissure* continuous with the ventral fissure of the spinal cord and bounded on each side by a prominent white strand, the *pyramid*, which disappears under the pons. The median fissure terminates abruptly at the *foramen cæcum*, a blind depression close to the pons. Lateral to the pyramid, and separated from it by a shallow groove, is the oval *facial tubercle*. Immediately in front of this is a transverse prominence, the *corpus trapezoides*. The prominent pons forms a convex elevation, and is continued laterally into the cerebellum. The broad rounded *cerebral peduncles* appear from underneath the pons and, diverging somewhat, disappear into the cerebral hemispheres. Consequent upon their divergence, a depressed area, the *interpeduncular fossa* (*fossa interpeduncularis*) is produced; the anterior boundaries of which are formed by the *optic tracts*—white cords appearing at the edge of the piriform lobe of the cerebrum—and the *optic chiasma* produced by the union of the two tracts. The posterior part of the fossa is formed mainly by the *posterior perforated substance* (*substantia perforata posterior*), which derives its name from the presence in it of numerous small openings by which blood-vessels reach the deeper brain-tissue. The anterior portion of the fossa is occupied by the *mammillary body* and the *tuber cinereum*. The mammillary body (*corpus mamillare*) is a prominent white object, frequently showing indications of its double nature, connected with the two columns of the fornix. The tuber cinereum is a less prominent grey elevation, between the mammillary body and the optic chiasma, connected by a hollow stalk, the *infundibulum*, with the *hypophysis*.

On a level with the interpeduncular fossa, the cerebral hemisphere is raised into a *piriform lobe* (*lobus piriformis*), a small anterior continuation of which is separated from the main mass by a deep transverse depression in which the middle cerebral artery lies. In front of the depression is the *olfactory lobe* (*lobus olfactorius*), consisting of the *olfactory bulb* (*bulbus olfactorius*) from which arises a flattened white band, the *olfactory tract* (*tractus*

olfactorius). At its posterior extremity the tract divides into *medial* and *lateral striæ*; the former disappearing into the fissure between the two hemispheres; the lateral stria coursing, as a white band, across the surface of the anterior prolongation of the piriform lobe, and finally disappearing in the prominent part of this lobe. Between the two striæ is a grey eminence, the *olfactory trigone* (trigonum olfactorium), the greater part of which is pitted with holes and thus constitutes the *anterior perforated substance* (substantia perforata anterior).

The Cerebral Nerves (*Nervi cerebrales*).—Twelve cerebral nerves arise from each half of the brain. These are either named numerically or are given names signifying their function, distribution, or some notable characteristic, as follows :—

| | | | |
|----------------------|---|---|----------------------------|
| First cerebral nerve | . | . | <i>Nervus olfactorius.</i> |
| Second | „ | „ | <i>„ opticus.</i> |
| Third | „ | „ | <i>„ oculomotorius.</i> |
| Fourth | „ | „ | <i>„ trochlearis.</i> |
| Fifth | „ | „ | <i>„ trigeminus.</i> |
| Sixth | „ | „ | <i>„ abducens.</i> |
| Seventh | „ | „ | <i>„ facialis.</i> |
| Eighth | „ | „ | <i>„ acusticus.</i> |
| Ninth | „ | „ | <i>„ glossopharyngeus.</i> |
| Tenth | „ | „ | <i>„ vagus.</i> |
| Eleventh | „ | „ | <i>„ accessorius.</i> |
| Twelfth | „ | „ | <i>„ hypoglossus.</i> |

Each cerebral nerve is connected with cells in the interior of the brain from which it can be traced to some definite point on the exterior where it has what is generally called its “superficial origin.” The superficial origins of the various nerves should now be determined.

Numerous small *olfactory nerves* leave the olfactory bulb and immediately enter the foramina of the ethmoid bone. They are usually left behind when the brain is removed. The *optic nerve* is a large round cord leaving the optic chiasma. The *oculomotor nerve* has origin from the cerebral peduncle about the middle of its length and towards its medial border. Since the origin of the *trochlear nerve* is from the anterior medullary velum, it cannot be demonstrated at present. The nerve itself, however, will be found curving round the lateral border of the cerebral peduncle, in the interval between this and the cerebrum and cerebellum. The trochlear is the smallest of the cerebral nerves. The *trigeminal nerve* is the largest of the cerebral group, and arises by two roots from the lateral part of the pons. Of the roots, the larger (portio major) is sensory in function; while the much smaller medial root

(*portio minor*) is motor. The *abducent nerve* has its origin from the most anterior part of the groove forming the lateral limit of the pyramid of the medulla oblongata. The *facial* and *acoustic nerves* arise together from the lateral extremity of the corpus trapezoideum. The facial is the more medial, and slightly the smaller. From the lateral border of the ventral surface of the medulla, a series of nerve rootlets take origin. These join to form the *glosso-pharyngeal*, *vagus*, and *accessory nerves*. The accessory nerve, in addition to its medullary roots, contains fibres derived from the cervical part of the spinal cord. These unite to form a single strand that enters the cranium by the foramen magnum and joins the medullary roots to form the complete nerve. The *hypoglossal nerve* arises by several rootlets from the posterior part of the groove lateral to the pyramid.

Dissection.—As a preliminary to the examination of the surface of the cerebral hemispheres, they must be carefully denuded of the covering formed by the pia mater and arachnoid. Since the whole of their surface cannot be examined without the separation of the two hemispheres from each other, two brains should be procured if possible. One of these should be left intact; while the cerebellum, medulla oblongata, and pons of the other should be separated from the cerebrum by a transverse incision made just in front of the pons. The two hemispheres of this specimen may now be isolated by an incision in the plane of the great longitudinal fissure.

The Cerebral Hemispheres (*Hemisphæria cerebri*).—The two cerebral hemispheres form the greater part of the bulk of the brain. Each is flattened laterally in a varying degree, and may be described as having three surfaces—dorso-lateral, medial, and ventral—though there is no definite line of distinction between the dorso-lateral and ventral surfaces. The dorso-lateral surface, for the most part convex, is applied to the walls of the cranium. The medial surface is flattened, and much of it faces the corresponding surface of the opposite hemisphere: the most posterior part, however, faintly concave, joins the rest at an angle and faces the cerebellum, from which it is separated by the tentorium only. The irregular ventral surface is formed by the olfactory and piriform lobes.

The extremities of the hemisphere are known as the *frontal* and *occipital poles*, of which the anterior is much flattened laterally, while the posterior is bluntly pointed.

If, in the intact specimen, the hemispheres are separated as far as possible by opening the longitudinal fissure between them, it will be found that they are connected by a broad commissural band, the *corpus callosum*. It will be observed, however, that the width of the commissure is not as great as the length of the hemisphere; *i.e.* the corpus callosum does not reach the frontal and occipital poles of the hemisphere.

The surface of the hemisphere is sculptured by lines, known as *fissures* (fissuræ) and *sulci*, which separate winding ridges referred to generally as *convolutions* (gyri). The *rhinal fissure* (fissura rhinalis) is of fundamental importance since it separates the olfactory and piriform lobes, which are the parts of the *rhinencephalon* that are at present visible, from the much larger and more dorsal *pallium* of the hemisphere.

Pallium. Dorso-lateral surface.—The dorso-lateral surface of the pallium is covered with convolutions, rising tier above tier, and arranged in a curved manner about a short straight fissure of considerable depth, the *lateral cerebral fissure* of Sylvius (fissura cerebri lateralis [Sylvii]). This occurs on a level with the transverse depression that crosses the piriform lobe. In the

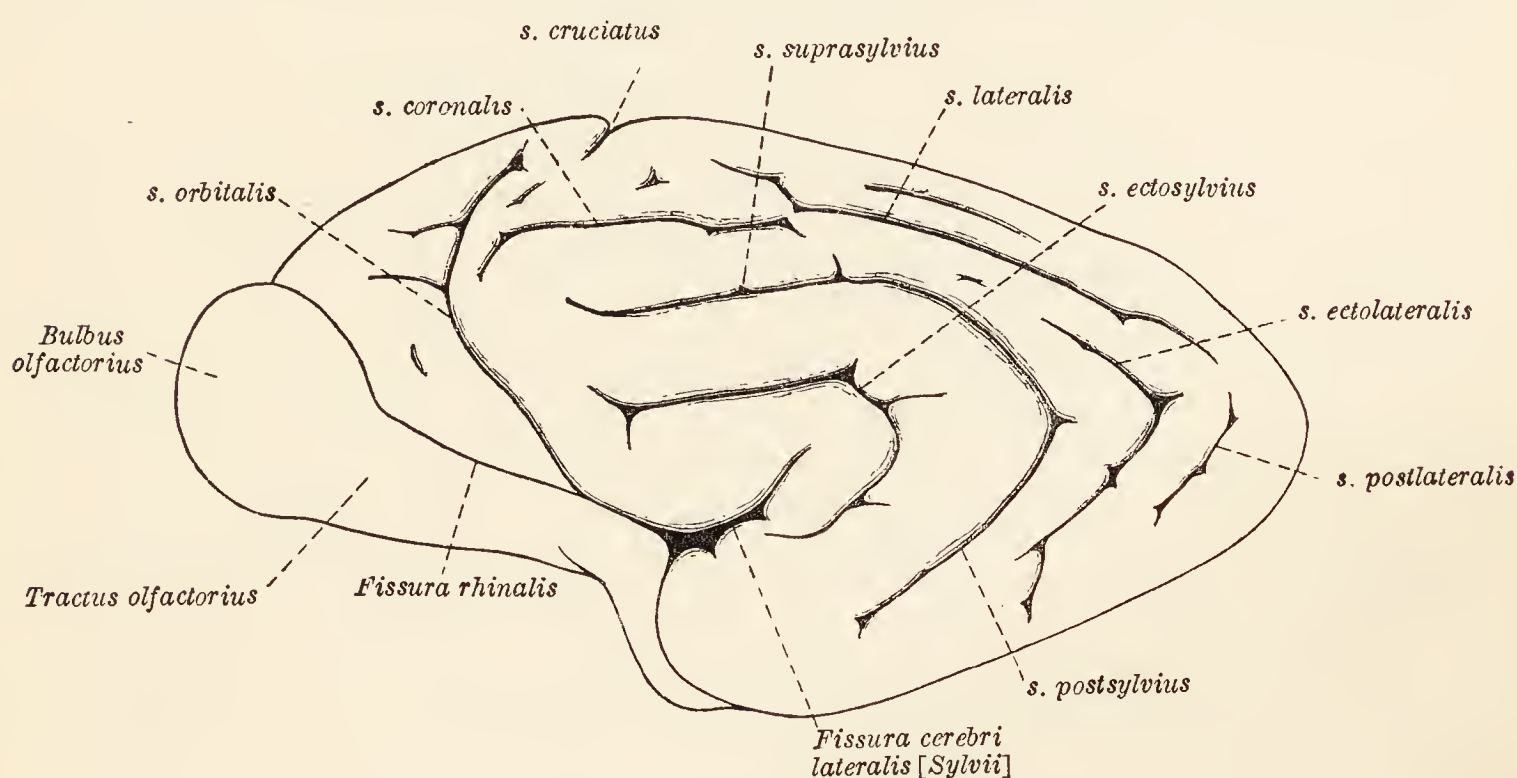

FIG. 84.—Lateral surface of the cerebral hemisphere.

depths of the fissure, and in the natural condition hidden from sight, are several short convolutions composing the *insula*.

Bent round the Sylvian fissure is a convolution bounded on the other side by a sharply curved *ectosylvian sulcus* (sulcus ectosylvius). More dorsal in position is a sulcus composed in reality of two parts, though in the majority of specimens its double character is not apparent. The anterior segment is one of the deepest of the several cerebral sulci, and is known as the *suprasylvian sulcus* (s. suprasylvius). Continuous with it, and united to it at an angle, is the *post-sylvian sulcus* (s. postsylvius). The area between the suprasylvian sulcus and the dorsal margin of the hemisphere is cut by the *lateral sulcus* (s. lateralis) usually, but not always, continuous anteriorly with the *coronal sulcus* (s. coronalis). The coronal can be distinguished from the lateral sulcus by its greater distance from the margin of the hemisphere.

Small sulci of little moment—*ectolateral* and *post-lateral*—indent the surface of the hemisphere in the neighbourhood of the occipital pole. Consequent upon the lateral inclination of the coronal sulcus, an area of cerebral cortex, roughly quadrilateral in form, is isolated. In this area is the *cruciate sulcus* (s. cruciatus) that crosses the border of the hemisphere and is continued on to its medial surface. In the anterior part of the dorso-lateral surface is the long, curved *orbital sulcus* (s. orbitalis), one end of which lies close to the cruciate sulcus, while the other joins the rhinal fissure.

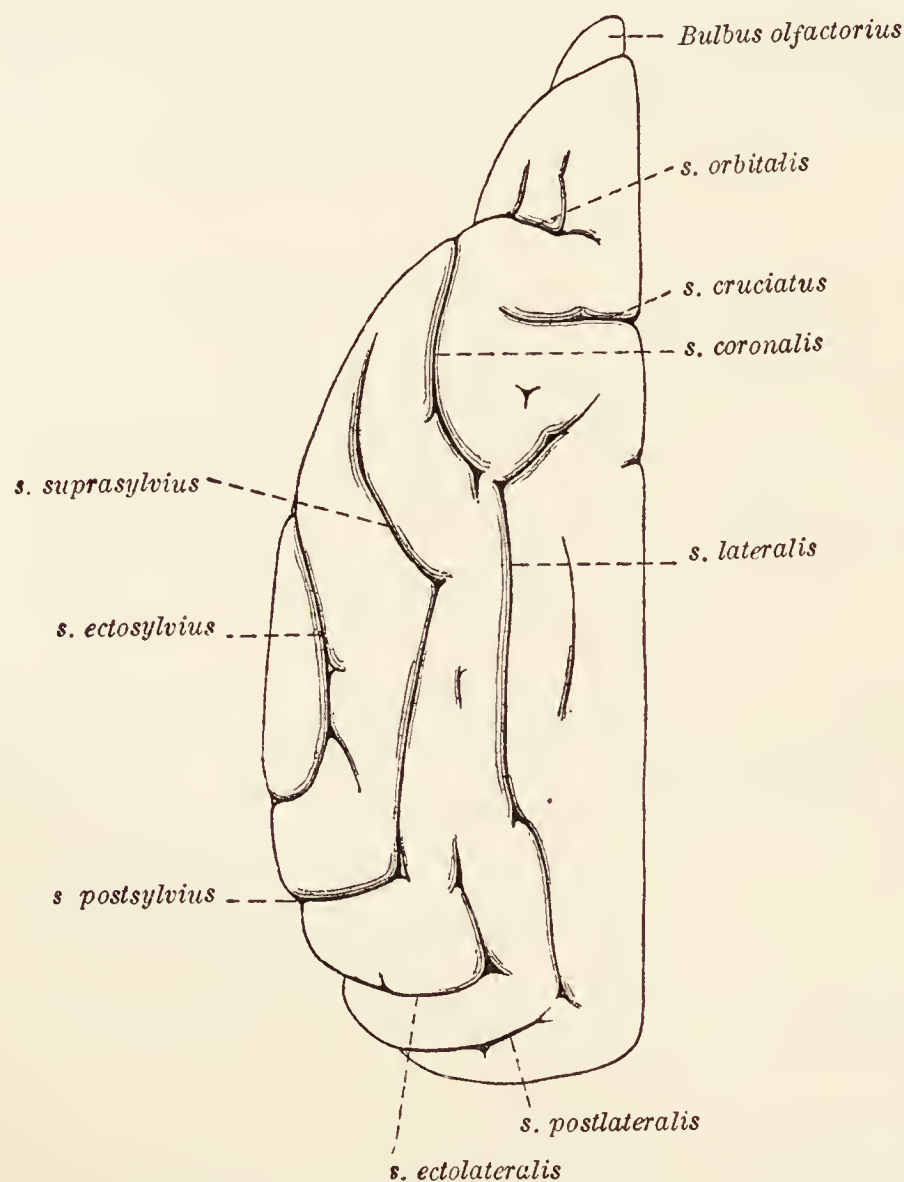

FIG. 85.—Dorsal aspect of the cerebral hemisphere.

Medial surface.—The cruciate sulcus is prolonged, as has been said, to the medial surface of the hemisphere, where it is very commonly continuous with the *intercalary sulcus* (s. intercalaris), so named because of its interposition between the cruciate sulcus on the one hand and the calcarine sulcus on the other.

The *calcarine sulcus* (sulcus calcarinus), one of the most important of the cerebral grooves, forms an angle with the intercalary sulcus, with which it is continuous, and is confined to that part of the medial surface in contact with the tentorium of the cerebellum. Between the margin of the hemisphere and the intercalary and calcarine sulci are one or two secondary grooves of no great depth and inconstant in disposition. The medial

surface of the hemisphere anterior to the cruciate sulcus is also indented by a number of grooves of no great moment.

A fissure of fundamental importance—the *hippocampal fissure* (*fissura hippocampi*)—forms the medial boundary of the piriform lobe.

Rhinencephalon.—A considerable number of structures may be included under the term rhinencephalon. Among the most conspicuous and readily determined of these are the olfactory and piriform lobes, to which attention has already been directed. Other parts, such as the fornix, septum pellucidum, hippocampus, etc., will be revealed at a later stage of the dissection.

Dissection.—Part of one cerebral hemisphere should be removed to the level of the corpus callosum. This must be done by making a succession of

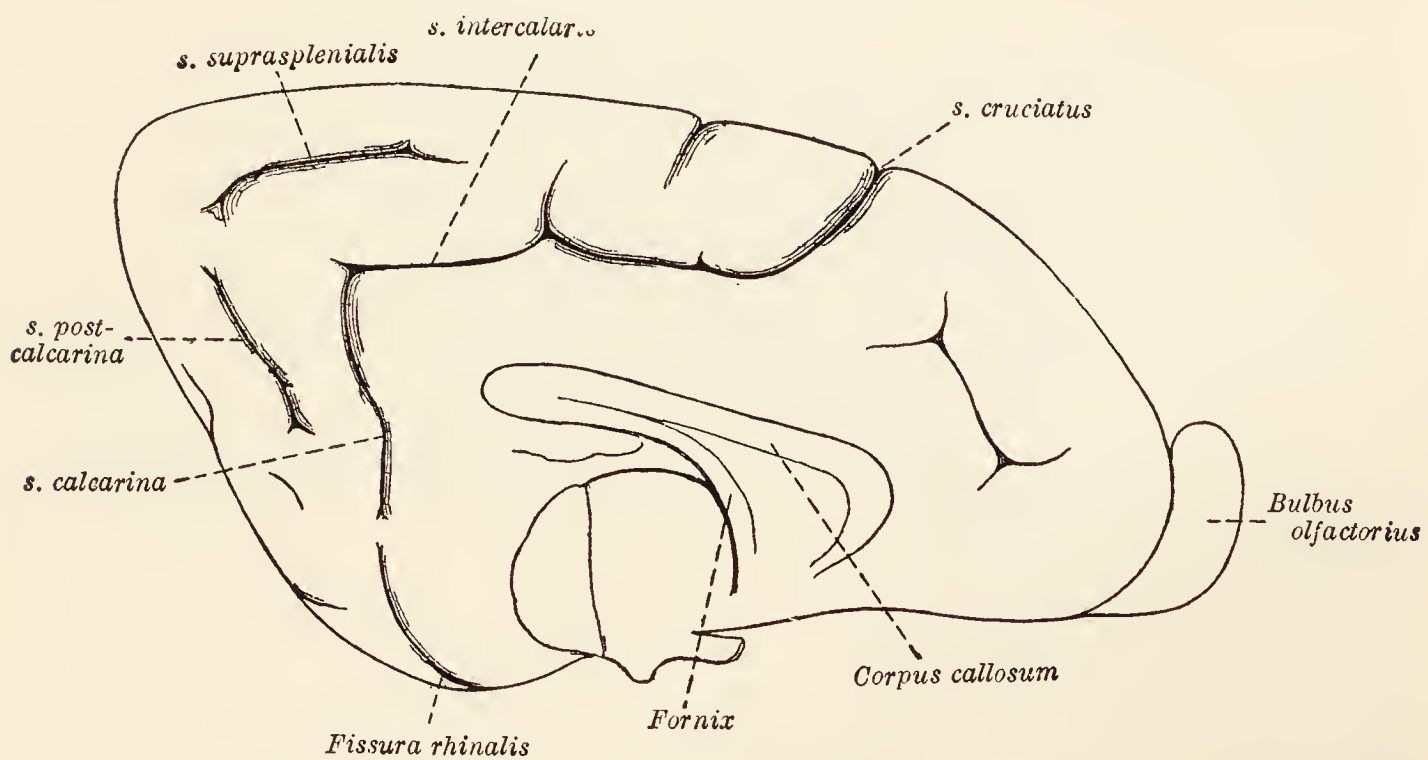

FIG. 86.—Medial aspect of the cerebral hemisphere.

slices in planes parallel to that of the corpus. The specimen in which the two hemispheres have been separated by a longitudinal incision is of service in acting as a guide to the direction of the cuts and the depth to which the slices should be removed. As soon as the corpus callosum can be plainly seen, it is well to remove the remains of the convolution immediately above it by tearing rather than cutting. This is necessary because the lateral ventricle, a cavity roofed over by the corpus callosum, projects above the level of the medial part of the body. There is, therefore, danger of opening the ventricle if the slicing process is continued.

When sufficient of one hemisphere has been removed the other should be treated in the same way.

During this dissection some features of the inner structure of the cerebrum will be revealed. The depth of some of the sulci will be demonstrated, and the fact that the convolutions are composed of an outer rind of grey matter enclosing a core of white matter will be disclosed. In the deeper sections the white cores of the convolutions become confluent, and finally a large island of white matter connected by the corpus callosum with a similar island in the other hemisphere occupies the central part of the section of each hemisphere.

The study of the corpus callosum is best carried out by an examination of the hemi-sectioned brain concurrently with that of the specimen just dissected.

Corpus callosum.—The corpus callosum is a broad, transverse band mainly concerned in connecting the two hemispheres with each other. It is not co-extensive with the hemispheres, but coincides roughly with the middle two-fourths of the length of these structures.

The dorsal surface of the corpus callosum is flat or has a slight longitudinal convexity. Numerous transverse lines (*striæ transversæ*) denote that the body is mainly composed of

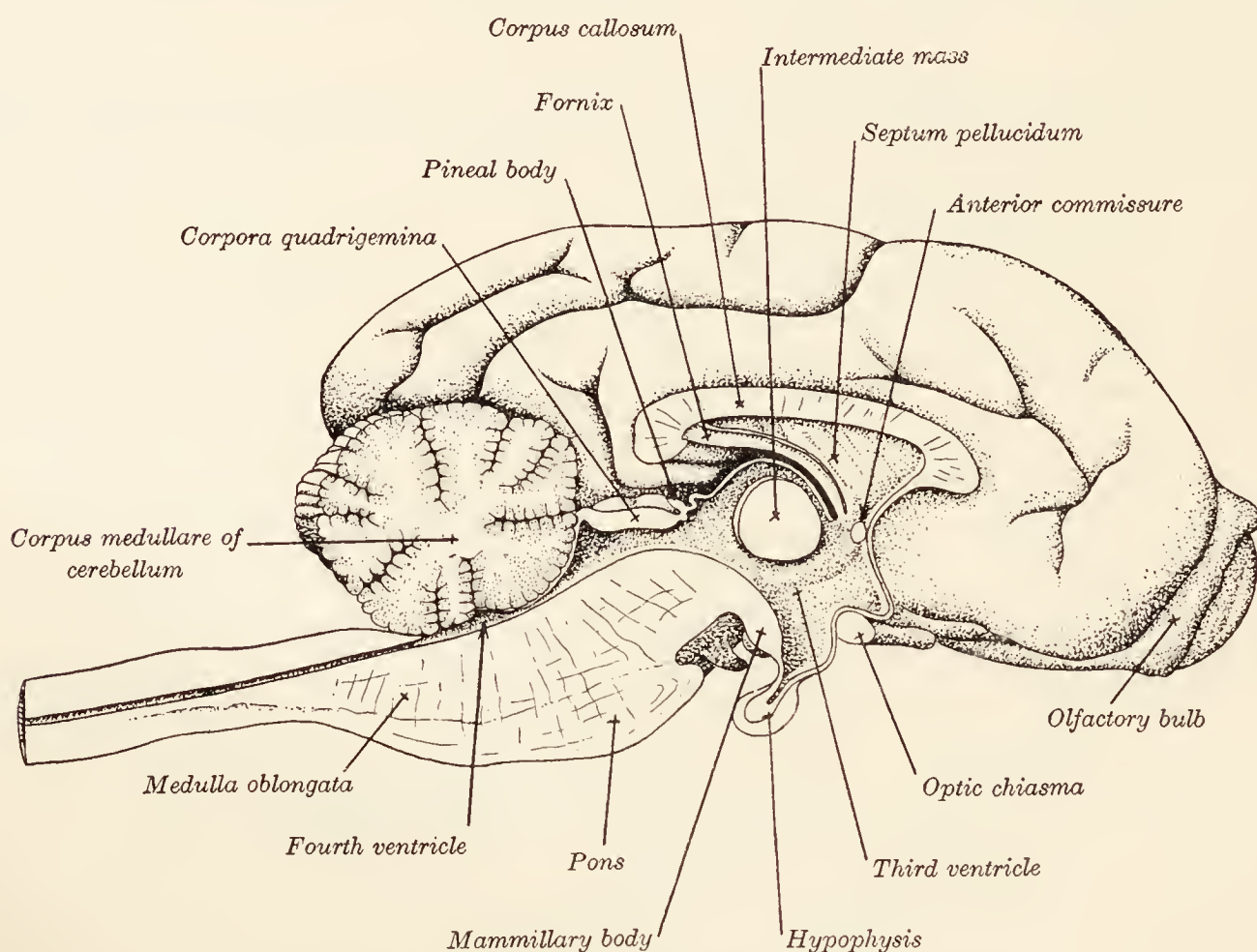

FIG. 87.—Median sagittal section of the brain.

commissural fibres. In addition, faint longitudinal markings, equivalent to the *striæ longitudinales* of the human brain, may be detected. The ventral surface forms the roof of the lateral ventricles, and in the median plane is connected with the septum pellucidum, a partition separating the cavities of the two ventricles. The lateral boundaries of the corpus callosum are lost in the white substance of the hemispheres.

The main part of the corpus callosum is known as the *truncus corporis callosi*. Its posterior end is thickened and forms the *splenium corporis callosi*. An examination of the sagittal median section of the brain shows that the anterior end of the body makes an abrupt bend, the *genu corporis callosi*, from which is continued a recurved, tapering (in section) *rostrum corporis callosi* connected in its turn with the *lamina terminalis*.

Dissection.—It is now necessary to expose the interior of the lateral ventricles. Make a longitudinal incision through the corpus callosum about three or four mm. from the middle line. Then remove that part of the body which is lateral to the incision by tearing it away with either forceps or the end of the handle of the scalpel. When both ventricles have been opened in this manner a narrow strip of the corpus callosum will be left undisturbed. From the main part of the ventricle so exposed two cornua proceed. One of these is anterior in position and can be followed to its termination without difficulty. The other (inferior) cornu must be followed by the piecemeal removal of portions of the hemisphere. When doing this, it should be borne in mind that the cornu is at first directed in a lateral, backward and ventral direction, and that later its course is medialwards and forwards.

A proper understanding of the lateral ventricle and its boundaries will be facilitated by dissection from the medial aspect. To do this, remove the corpus callosum and the immediately adjacent part of the hemisphere from the hemisected brain. Though the anterior cornu may be completely investigated in this specimen, it is better to do no more than expose the first part of the inferior cornu.

The Lateral Ventricle (*Ventriculus lateralis*).—The lateral ventricle represents the cavity of the vesicle from which the cerebral hemisphere originally developed, and is in communication with the third ventricle by way of the *interventricular foramen* (of Monro) (foramen interventriculare), a small opening immediately beneath the fornix. Generally the cavity of the ventricle is not spacious, since its roof and floor are mostly in contact.

For descriptive purposes the lateral ventricle is divided into three parts—a central part, an anterior cornu, and an inferior cornu. The *central part* (pars centralis) has a roof formed by the corpus callosum, and a medial wall, by which it is separated from the other ventricle, consisting of the septum pellucidum and the fornix. There is no lateral wall, because the roof and floor meet and thus form the lateral boundary. The floor of the central part of the ventricle is formed by several important objects. Of these the most anterior is a pear-shaped grey eminence, the *caudate nucleus* (nucleus caudatus), the narrow end of which is continued into the inferior cornu. Along the medial border of the caudate nucleus runs a vascular fringe, the *choroid plexus* (plexus chorioideus ventriculi lateralis), the appearance of which might lead to the assumption that it is actually within the ventricle. It is, however, excluded from the cavity by a thin cellular investment, the *ependyma*, continuous with that lining the whole of the interior of the ventricles of the brain and the central canal of the spinal cord. Parallel to, and partially covered by, the choroid plexus, is the edge of the *fornix* and its backward prolongation, the *fimbria hippocampi*. The last named is a white hem appended to the greyer, rounded, ridge-like eminence, the *hippocampus*, which is continued down the inferior cornu to the piriform lobe. The deeper part of the

hippocampus is grey in colour, but its ventricular surface is covered by a layer of white fibres, the *alveus*, derived from the fornix. The hippocampi of the two sides of the brain are connected with each other by the *hippocampal commissure* (commissura hippocampi), also composed of fibres from the fornix.

The *anterior cornu* (cornu anterius) of the ventricle is, strictly speaking, a mere extension of the central part beyond the inter-

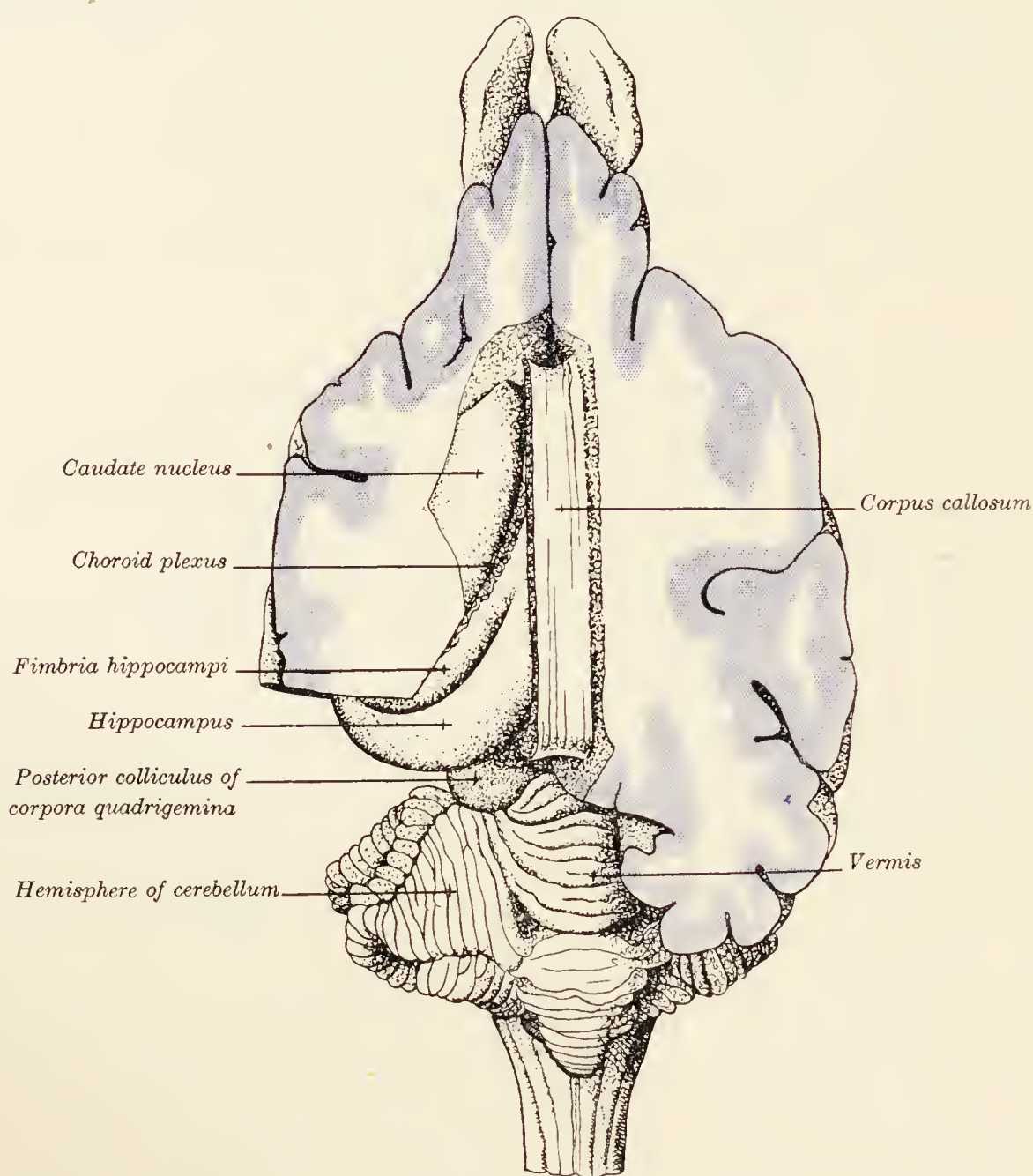

FIG. 88.—Dissection to show the corpus callosum, lateral ventricle, etc.

ventricular foramen. It inclines in a ventral direction and, in the dog, ends blindly about the level of the olfactory trigone. In many mammals the cornu is continuous with the cavity of the olfactory bulb.

The *inferior cornu* (cornu inferius) is a tapering curved prolongation of the ventricle traceable into the piriform lobe, where it ends on a level with the point at which the optic tract makes its appearance on the surface of the brain. The cornu contains the tail of the caudate nucleus (cauda nuclei caudati) reduced to a narrow grey ridge, and the diminished continuations of the choroid plexus, fimbria, and hippocampus.

The *septum pellucidum* is a thin, medial partition that separates the anterior part of the pars centralis of the two ventricles, and fills in the triangular gap between the corpus callosum and the fornix. It is composed of two thin laminæ with a narrow chink-like cavity intervening.

Dissection.—The fornix must now be exposed as completely as the present stage of the dissection permits. Cut across the remains of the corpus callosum about the genu, and remove it from this point to the splenium. Its connection with the septum pellucidum is necessarily destroyed in the proceeding.

The hemi-sected brain affords much assistance in the study of the fornix, which there appears as a curved white band, ventral to the corpus callosum.

Fornix.—The fornix consists of two bands of longitudinal fibres pursuing an arched course and intimately connected with each other at one place. The fused bands constitute the *body* of the fornix (*corpus fornicis*), which is connected with the corpus callosum and the septum pellucidum. At each end of the body the right and left constituent parts of the fornix separate and diverge. At the anterior end the amount of divergence is not very great and results in the production of the *columnæ fornicis*, two rounded white cords which curve ventralwards in front of the interventricular foramen, to be continued to the base of the brain where they end in the prominent mammillary body, the double character of which is thus explained. From the posterior end of the body of the fornix arise two *crura fornicis*. These, widely diverging, are at first connected with the corpus callosum. Soon, however, they form the white hem—*fimbria hippocampi*—adherent to the hippocampus; and, as such, are continued down the inferior cornu of the lateral ventricle. Some fibres of each crus are spread out as a white layer (*alveus*) on the surface of the hippocampus.

Dissection.—Cut across the fornix about the point where the crura are leaving the body. Then, with the utmost care, remove the isolated posterior part of the hemispheres; *i.e.* the hippocampus and adjacent part of the wall of the inferior cornu of the ventricle.

This is a convenient opportunity to study the association of the hippocampal fissure of the exterior with the hippocampus in the interior. It will be observed that the two coincide in position; indeed, the fissure causes the elevation of the hippocampus. Between the fissure and the fimbria hippocampi is a narrow, somewhat corrugated strip, the *fascia dentata hippocampi*.

The *choroid tela of the third ventricle* (*tela chorioidea ventriculi tertii*) is a triangular double fold of pia mater containing a layer of arachnoid and some blood-vessels. It is interposed between the fornix and part of the hippocampus on the one hand and the thalami and the third ventricle on the other. The apex of the triangle lies at the interventricular foramen of Monro. Each of its sides is bounded by the choroid plexus of the central part

of the lateral ventricle. At its base the tela divides into its two component sheets of pia mater continuous with the pia covering the surface of the brain generally.

The cleft into which the choroid tela and the choroid plexuses of the inferior cornua of the lateral ventricles are insinuated is the *transverse cerebral fissure* (fissura transversa cerebri).

Dissection.—Seize the apex of the choroid tela with forceps and strip it from the surface of the thalami upon which it lies. As this is done the cleft-like third ventricle is exposed.

Thalamus.—The thalamus is an oval mass of grey matter separated from the caudate nucleus by an oblique groove containing a narrow white band, the *stria terminalis*. The dorsal surface of the thalamus is convex in the main and bounded medially by a prominent border formed by a longitudinal ridge, white in colour, known as the *medullary stria* (stria medullaris). The anterior end of the stria appears to join one of the columns of the fornix, while posteriorly it is apparently connected with the pineal body. The medial surfaces of the two thalami are flattened and form the lateral walls of the narrow third ventricle. Crossing the ventricle and uniting the two thalami is a thick, rounded grey bridge of tissue, the *intermediate mass* (massa intermedia). Since they are connected with and hidden by other parts of the brain, the lateral and ventral surfaces of the thalamus cannot be demonstrated at present. The lateral surface is in contact with the internal capsule, and the ventral surface rests on the dorsal or tegmental part of the cerebral peduncle (the hypothalamic tegmental region).

In the middle line where the posterior part of the two thalami are in contact, the small and inconspicuous *pineal body* (corpus pineale) will be found.

The *geniculate bodies* are intimately related to the thalamus. The *lateral geniculate body* (corpus geniculatum laterale) is closely applied to the posterior part of the thalamus; while the *medial geniculate body* (corpus geniculatum mediale), oval in form and more definite in outline, lies between the optic tract and the brachium of the posterior colliculus of the corpora quadrigemina.

The *optic tract* (tractus opticus) is a conspicuous white band that curves round the lateral part of the cerebral peduncle to meet its fellow in the *optic chiasma* (chiasma opticum) on the ventral aspect of the brain. To the naked eye the optic tract appears to begin in the lateral and medial geniculate bodies.

The Third Ventricle (*Ventriculus tertius*).—The third ventricle is the narrow space between the two thalami. The choroid tela forms the roof of the ventricle, while its floor corresponds to the optic chiasma, tuber cinereum, mammillary body and the posterior

perforated substance. Anteriorly the cavity is bounded by the lamina terminalis, the columns of the fornix, and the anterior commissure. The ventricle communicates with the lateral ventricles through the interventricular foramen of Monro, and posteriorly an *aditus* (*aditus ad aquæductum cerebri*) gives access to the aqueduct of Sylvius.

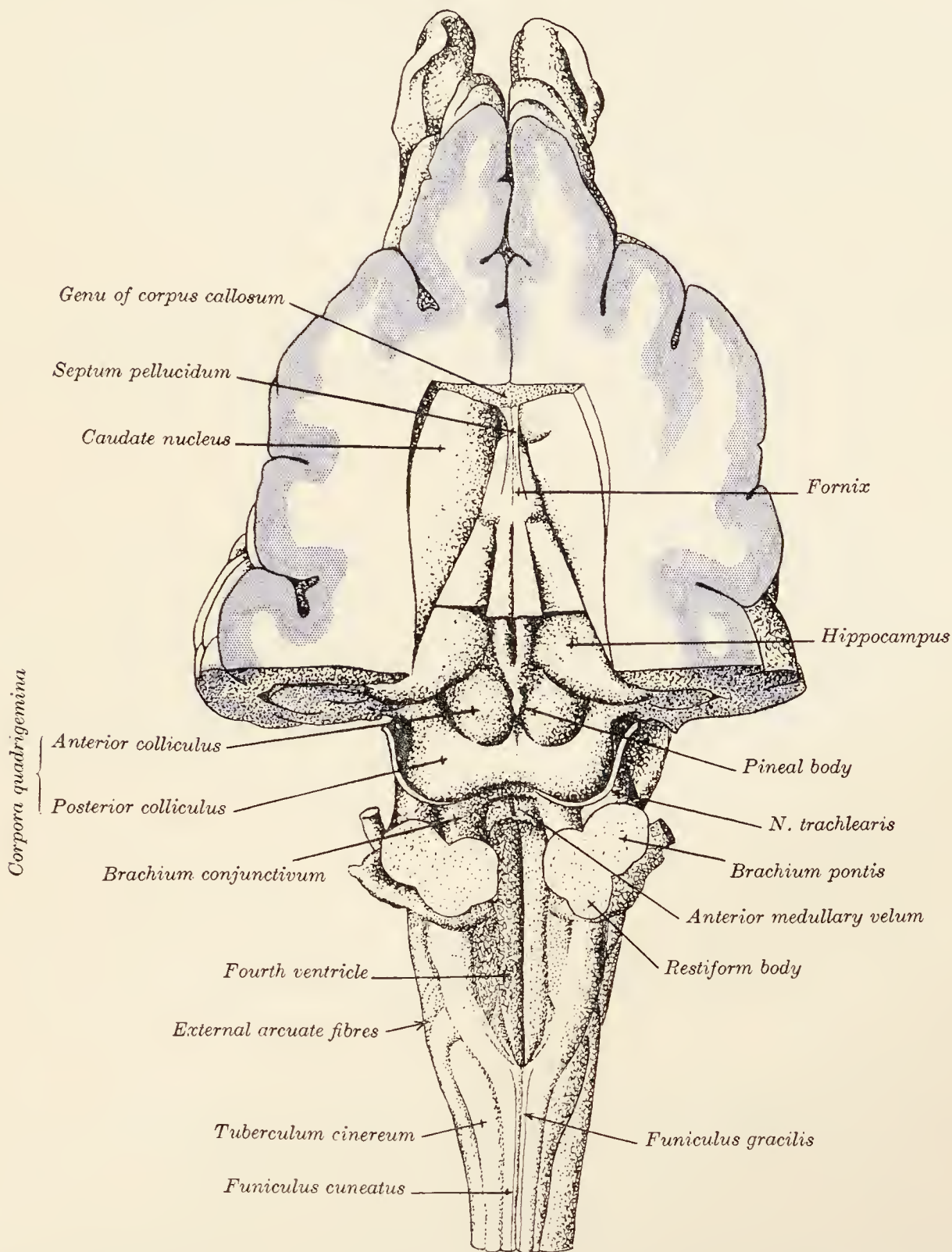

FIG. 89.—Dissection to show the lateral ventricles, dorsal part of the mid-brain and floor of the fourth ventricle.

The regularity of the contour of the ventricle is broken by several recesses. The *recess of the infundibulum* (*recessus infundibuli*) extends into the hypophysis. The *optic recess* (*recessus opticus*) is immediately dorsal to the optic chiasma. In the base of the pineal body is a small *pineal recess* (*recessus pinealis*), and above it a much more extensive *suprapineal recess* (*recessus suprapinealis*).

The *anterior commissure* (commissura anterior) is a transverse band of fibres readily demonstrated in the hemi-sected brain. If such a specimen is examined, the commissure will be seen in section as a small oval white object, immediately in front of the columns of the fornix. In the specimen from which the structures overlying the thalami have been removed, a glimpse of the commissure may be obtained between the slightly divergent columns of the fornix.

The *posterior commissure* (commissura posterior) consists of a narrow white strand crossing the brain transversely at the base of the pineal body. It is best demonstrated in a median longitudinal section.

Dissection.—This is a convenient time at which to make a complete examination of the mid-brain. Strip the membranes from the corpora quadrigemina that lie immediately behind the thalami, and from the adjacent parts of the cerebellum. Be careful to preserve the small trochlear nerve that lies deep in the depression between the cerebellum and the corpora quadrigemina.

The Mid-Brain (*Mesencephalon*).—The mid-brain is the short and narrow segment joining the pons and cerebellum on the one hand with the cerebrum on the other. It has a dorsal part formed by the *corpora quadrigemina*, and a larger ventral portion consisting of the *cerebral peduncles*. Running through the mid-brain is a passage, the *aquæductus cerebri* (of Sylvius), which connects the third and fourth ventricles.

Corpora quadrigemina.—These are four rounded elevations lying between the thalami and the cerebellum and arranged in two pairs. The anterior elevations (colliculi anteriores) are larger and more clearly defined, and are closer together than the posterior colliculi. The latter are separated from each other by a wide and shallow groove. The two colliculi of the same side are separated by a narrow but not very deep transverse groove.

Laterally each colliculus is continued by a *brachium*, of which the anterior (brachium quadrigeminum anterius) is scarcely demonstrable, since it becomes buried immediately on leaving the colliculus. The brachium of the posterior colliculus (brachium quadrigeminum posterius), on the contrary, is easily traced as a rounded ridge-like eminence, running downwards and forwards to disappear under the medial geniculate body.

The Cerebral Peduncles (Pedunculi cerebri).—Forming the ventral part of the mid-brain, each cerebral peduncle is divisible into two portions—the *tegmentum* and the *basis pedunculi*. Of these, the basis pedunculi is the smaller and the more ventral, and is separated from its fellow by the interpeduncular fossa. The superficial distinction between the two parts of the peduncle is indicated by two grooves. The *lateral groove* (sulcus lateralis)

is visible when the mid-brain is viewed from the side, and runs from the pons to the medial geniculate body. The extent of the basis pedunculi in a medial direction is marked by a shallow groove from which the roots of the oculomotor nerve take their superficial origin—the *sulcus nervi oculomotorii*.

An indistinct narrow ridge of fibres winds round the cerebral peduncle beginning at the brachium of the anterior colliculus and ending vaguely about the mammillary body. This is the *transverse peduncular fasciculus* (*fasciculus peduncularis transversus*).

Dissection.—Cut across the mid-brain, making the section through the anterior colliculus but not so far forwards as to injure the geniculate bodies.

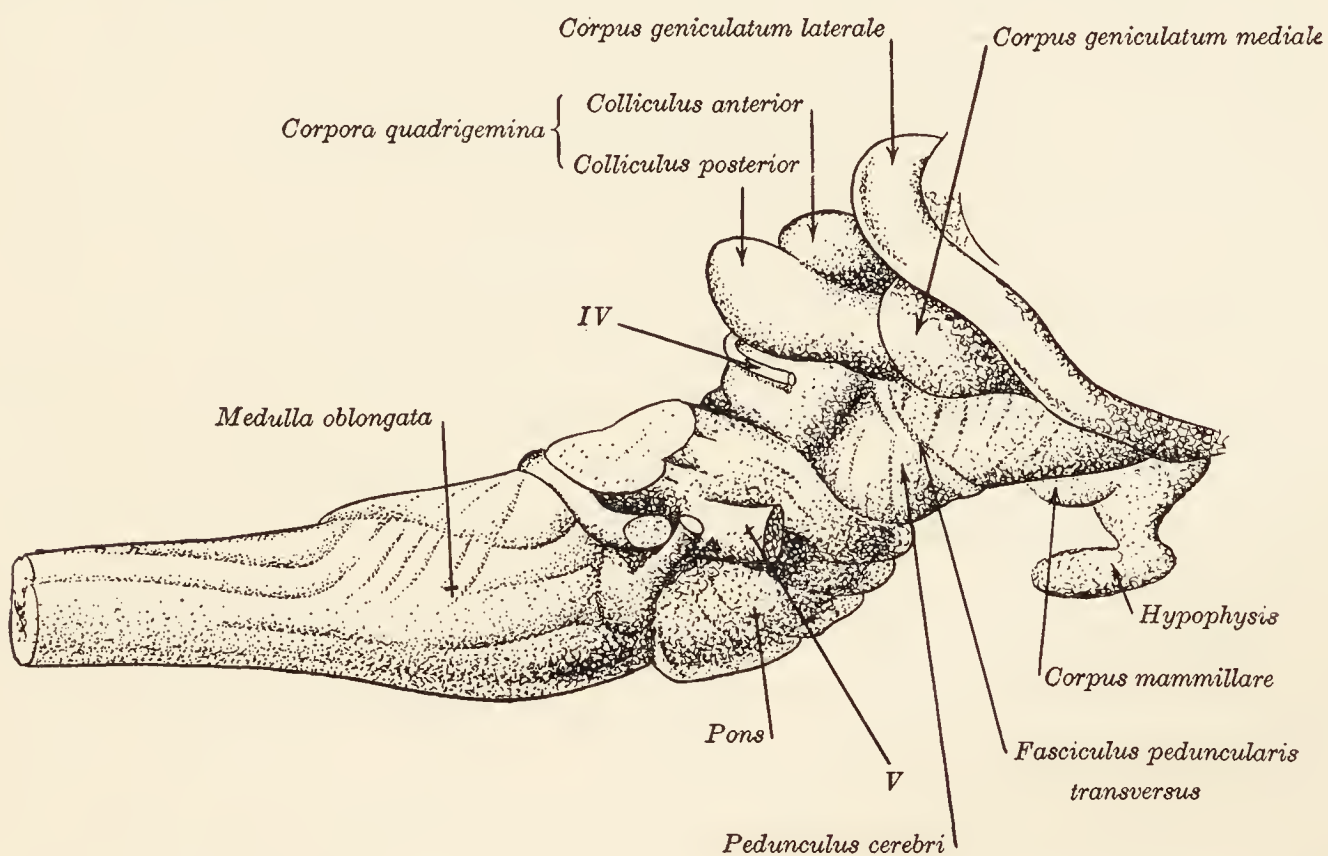

FIG. 90.—Lateral aspect of the mid-brain and hind-brain, after removal of the cerebellum.

An examination of the cut surface of the mid-brain reveals the *aquæductus cerebri* (aqueduct of Sylvius), which places the third and fourth ventricles in communication with each other. In general the outline of the aqueduct is lozenge-shaped, and around it is a mass of grey nerve matter, the *stratum griseum centrale*.

The differentiation of the tegmentum and basis pedunculi can readily be made by an observation of the position of the two grooves already noted on the surface. In addition, a stratum of nerve tissue, the *substantia nigra*, of somewhat different colour lies between the two structures.

Dissection.—By a median incision separate the two halves of what remains of the cerebrum. Of one half, make a series of horizontal sections about two or three millimetres thick. The other half should be cut into slices by vertical transverse incisions. In making these sections it is well to use a broad-bladed knife or a razor.

The Corpus Striatum, etc.—The so-called basal ganglia of the cerebral hemisphere consist of masses of grey matter separated by intervening strata of white matter. The ganglia are the caudate and lentiform nuclei of the corpus striatum, the claustrum, and the amygdaloid nucleus.

A partial examination of the *caudate nucleus* (nucleus caudatus) was made after the lateral ventricle had been opened. The nucleus consists of a mass of grey matter of curved pear-shaped form, with a *head* (caput nuclei caudati) that is thick and forms a projection in the anterior part of the ventricle. From the head the nucleus tapers somewhat rapidly to a *tail* (cauda nuclei caudati), which follows the inferior cornu of the ventricle to end in the *amygdaloid nucleus* (nucleus amygdalæ) in the roof of the extremity of the cornu. From what has previously been seen and from the sections now under examination, it is manifest that two surfaces of the caudate nucleus may be described. A free ventricular surface is covered by the ependyma of the lateral ventricle. Along the medial border of this surface runs the *stria terminalis*, some of the fibres of which begin in the amygdaloid nucleus. Traced forwards, the stria finally ends in the vicinity of the anterior perforated substance. The deeper surface of the nucleus is embedded in the substance of the cerebral hemisphere, and is mainly in contact with the internal capsule.

The *lentiform nucleus* (nucleus lentiformis) is an irregularly lens-shaped mass of grey matter placed lateral and ventral to the caudate nucleus and the thalamus. Smaller than the caudate nucleus, it is connected with this by strands of grey matter that cross the intervening white stratum. In addition the two nuclei are connected with each other and with the grey matter of the surface of the hemisphere at the olfactory trigone.

The *claustrum* is a thin layer of grey matter lateral to the corpus striatum and very nearly co-extensive with the insula, *i.e.* the convolutions hidden in the Sylvian fissure. It gradually disappears dorsalwards, but its ventral border becomes continuous with the cortical grey matter of the cerebral hemisphere at the anterior perforated substance.

The term *internal capsule* (capsula interna) is applied to the white matter separating the caudate nucleus and the thalamus on the one side from the lentiform nucleus on the other. The continuity of the capsule is much interfered with anteriorly by grey strands crossing from one nucleus to the other. In horizontal sections the capsule is bent opposite the stria terminalis at what is known as its *genu* (genu capsulæ internæ). The limb in front of the genu may be named the *frontal part* (pars frontalis capsulæ internæ), and that behind the genu the *occipital part* of the capsule (pars occipitalis capsulæ internæ).

The internal capsule is of great importance since it contains fibres derived from or passing to various parts of the cerebral cortex. The divergence of the fibres dorsal to the capsule is referred to as the *corona radiata*.

The so-called *external capsule* (capsula externa) is the layer of white matter between the lentiform nucleus and the claustrum.

The Hind-Brain (*Rhombencephalon*).—The hind-brain consists of the medulla oblongata, the pons, and the cerebellum.

Medulla oblongata.—An arbitrary limit to the spinal cord is set on a level with the foramen magnum; but, when the brain and cord have been removed from the body, it is difficult to say exactly where the cord ends and the medulla oblongata begins. The medulla extends as far forwards as the pons. At first it has the same general form as the spinal cord, but soon becomes dorso-ventrally flattened and expanded laterally; a change of form associated with the opening out of the central canal into the fourth ventricle.

The bilateral character of the medulla oblongata is made manifest on the surface by the presence of ventral and dorsal median fissures continuous with corresponding land-marks on the spinal cord. While the *ventral median fissure* (fissura mediana ventralis) can be traced as far as the pons, where it terminates abruptly at the *foramen cæcum*, it is not of uniform depth throughout. Near the posterior end of the medulla numerous fibres pass from one side to the other (the decussation of the pyramids) and cause the fissure to be very shallow at this point. The *dorsal median fissure* (fissura mediana dorsalis) is not so extensive. It is continued only to the extremity of the fourth ventricle, where it apparently widens out in conformity with the lateral divergence of the two halves of the dorsal portion of the medulla oblongata.

Along each side of the ventral median fissure is a very definite strand of nerve fibres known as the *pyramid* (pyramis medullæ oblongatæ). Followed towards the cerebrum, the pyramid disappears under the pons. The fibres composing it are derived from nerve cells in the grey matter of that part of the cerebral cortex which lies in the neighbourhood of the cruciate sulcus. From their origin these fibres, which are motor in function, pass by way of the corona radiata and internal capsule into the basis pedunculi and so through the pons into the medulla oblongata, where, close to the foramen magnum, they cross over from one side to the other (decussatio pyramidum) and travel along the *crossed pyramidal tract* of the opposite side of the spinal cord.

Lateral to the pyramid is a groove, of no great depth, from which the rootlets of the abducent and hypoglossal nerves arise. The groove separates the pyramid from an elevation known as

facial tubercle (tuberculum faciale). In an adult dog the tubercle is not very conspicuous, because its surface is crossed by the *external arcuate fibres* (fibræ arcuatæ externæ) that traverse the lateral border of the medulla oblongata obliquely. Behind the facial tubercle the medulla oblongata resembles the lateral part of the spinal cord, and to the naked eye it appears as if the lateral columns of the cord were merely prolonged into the medulla. This appearance is, however, contrary to fact; for the lateral column of the cord contains fibres not present in a similar position in the medulla.

On each side of the dorsal median fissure is a very narrow strand of fibres forming the *funiculus gracilis*, which deviates a little from the middle line when the end of the fourth ventricle is reached and expands slightly to form the *clava*. Lateral to the gracile funicle is the much wider *funiculus cuneatus*, which also diverges laterally on reaching the ventricle and forms an eminence. The gracile and cuneate funicles are the direct continuation of the dorsal funicle of the spinal cord, and the swellings in which they end contain collections of nerve cells (nucleus funiculi gracilis: nucleus funiculi cuneati) in association with which fibres of the dorsal funicle of the cord terminate.

A third elevation, the *tuberculum cinereum*, in the form of an elongated pear, lies lateral to the funiculus cuneatus. This is produced by the substantia gelatinosa of the spinal cord coming close to the surface in this region. A thin layer of nerve fibres, the *spinal tract of the trigeminal nerve* (tractus spinalis nervi trigemini) forms a superficial covering over the gelatinous substance.

A superficial naked-eye examination of the medulla oblongata leads to the conclusion—an erroneous one—that the gracile and cuneate funicles are continued forwards as the *restiform body* (corpus restiforme), a thick strand that, after forming a floor for the lateral prolongation of the fourth ventricle, turns abruptly upwards and enters the cerebellum. It will be observed that the external arcuate fibres enter largely into the formation of the restiform body.

The Pons.—The pons is a transverse prominence between the medulla oblongata and the cerebral peduncles. Its ventral surface is convex from side to side with a very shallow antero-posterior groove (sulcus basilaris) in the middle line. The dorsal surface assists in the formation of the floor of the fourth ventricle, and will be examined later. On each side the pons is continued into the cerebellum as the *brachium pontis*.

A superficial examination of the pons suffices to show that it is composed largely of transverse fibres. The greater part of these are superficial to the pyramids. Some, however, cross the

dorsal aspect of the pyramids, and, since they are more caudal than the superficial fibres, form an elongated transverse area, the *trapezoid body* (*corpus trapezoideum*) on the surface of the brain. From the lateral part of this body the facial and acoustic nerves have their superficial origin.

Dissection.—The course of the pyramids should be followed through the pons. This can be done by making a longitudinal incision across the middle of the pons, and a similar incision just medial to the origin of the trigeminal nerve. Now, with a pair of forceps, tear away the superficial transverse fibres of the pons until the pyramid is exposed. The continuity of the pyramid with the basis pedunculi can thus be demonstrated.

The Cerebellum.—The cerebellum, a transversely elongated, rounded mass, forms the dorsal and more bulky part of the hind-brain. For descriptive purposes three parts may be distinguished, namely, a central vermis and two hemispheres. The *vermis* is the most prominent part of the organ, and projects beyond the level of the hemispheres as a thick, rounded ridge, more sharply defined in its posterior and ventral parts than elsewhere. The *hemisphere*, lateral in position, is narrow anteriorly but rapidly widens backwards. A small lateral appendage is conspicuous when the brain has been removed from the cranium, and is received into a depression in the temporal bone when the parts are in their natural position. It is with the hemisphere that the restiform body, the brachium pontis, and the brachium conjunctivum are connected; that is to say, access to the vermis is only obtainable by way of the hemisphere. The restiform body and the brachium pontis have been mentioned in connection with the medulla oblongata and pons respectively. At the present stage of the dissection the *brachium conjunctivum* cannot be seen in its entirety, but a glimpse of it is obtained between the brachium pontis and the posterior colliculus of the corpora quadrigemina.

The surface of the cerebellum is beset with narrow ridges or *folia* separated by *fissures*. Deeper fissures cut the organ into *lobes*, the disposition of which can be more easily studied in sections, as will be done presently. It should be observed, however, that the most lateral part of each hemisphere is separated from the rest by a fissure running in a sagittal direction. The portion so defined is composed of the paraflocculus and flocculus. The *paraflocculus* consists of two rows of folia from the more ventral of which projects the *petrous lobule* (*lobulus petrosus*), so named from its location in a fossa of the petrous portion of the temporal bone. Into the depths of the fissure between the paraflocculus and the rest of the hemisphere the brachium pontis can be followed. Between the paraflocculus and the origins of the facial and acoustic nerves is the *flocculus*, a small collection

of folia separated from the paraflocculus by a fissure of considerable depth.

Dissection.—Make a median sagittal section through the vermis of the cerebellum and the two medullary vela—thin membranes forming the roof of the fourth ventricle. By separating the two halves of the cerebellum a view of the floor of the ventricle may be obtained. The cut surface of the vermis should be examined and the arrangement of the lobes and fissures noted.

A sagittal section of the vermis of the cerebellum reveals in a very striking manner the peculiar arrangement of grey and white matter. The grey matter forms a continuous layer on the surface of the organ ; while the white matter within, as a consequence of the presence of numerous fissures, presents a tree-like appearance in sections, and therefore goes by the name of *arbor vitæ*. From the central mass of white matter (*corpus medullare*) various branches (*laminæ medullares*) radiate. Of these, two are conspicuously large and form the core of the two largest lobes of the cerebellum separated from each other by the deepest of the cerebellar fissures.

Two of the connections of the cerebellum, viz. the restiform body and the brachium pontis, have previously been examined. Up to the present, however, the third connection—the *brachium conjunctivum*—could not be examined in its whole length. If the two halves of the cerebellum be separated as much as possible the brachium will be seen connected with the hemisphere immediately within the brachium pontis. Followed towards the mid-brain, each brachium runs in a slightly medial direction to disappear under a posterior colliculus of the corpora quadrigemina.

Ventral to the cerebellum, and connected round the ends of the vermis with the white matter of this organ, are two thin nervous membranes that form the roof of the fourth ventricle. The *anterior medullary velum* (*velum medullare anterius*) is triangular and fills the space between the two brachia conjunctiva. The base of the triangle bends round the end of the vermis and is continuous with its white core. The *posterior medullary velum* (*velum medullare posterius*) is somewhat more complicated. Its cerebellar attachment stretches from the median plane—where it has a connection similar to that of the anterior velum—to the flocculus. The velum soon loses its nervous elements and gives place to a very thin translucent membrane composed of pia mater lined with ependyma. This completes the posterior part of the roof of the fourth ventricle and is attached to the margins of the cavity.

The Fourth Ventricle (*Ventriculus quartus*).—The fourth ventricle represents the cavity of the original vesicle from which the hind-brain developed. Consequently it is in communication with the central canal of the spinal cord at one end and with the

cavities of the rest of the brain at the other. The opening of the central canal into the ventricle has already been noted, and, if the anterior medullary velum be raised, the communication with the aqueduct of the mid-brain—and through this with the third ventricle—will be revealed.

In outline the cavity is rhomboidal; hence the name *fossa rhomboidea* as applied to its floor. From the narrow posterior end—*calamus scriptorius*—it widens to the level of the place where the restiform bodies turn up into the cerebellum. Here the transverse diameter is materially increased by the presence of *lateral recesses* (*recessus laterales*), which curve round the posterior aspect of the restiform bodies. In front of the recesses, the ventricle narrows to the entrance of the aqueduct of Sylvius.

The roof or dorsal boundary of the ventricle is formed by the two medullary vela and the thin pial continuation of the posterior velum. Seen in sagittal section, the roof is somewhat tent-like, being continued into a recess, the *fastigium*, between the vermis attachments of the two vela. The roof, moreover, is rendered irregular on a level with the lateral recesses by an invagination produced by the *choroid plexus* (*plexus chorioideus ventriculi quarti*). That part of the plexus which is related to the recesses can readily be seen in the intact brain as a vascular tuft occupying an angular depression formed by the cerebellum and medulla oblongata.

The membranous roof is defective at the extremity of the lateral recess, where a small irregular opening, the *lateral aperture* (*apertura lateralis ventriculi quarti*), places the cavity of the ventricle in communication with the subarachnoid space.

The floor of the ventricle is formed by the medulla oblongata and the pons. Divided into two lateral halves by a median longitudinal groove, the floor is further subdivided into areas. A longitudinal *limiting groove* (*sulcus limitans*) forms the lateral boundary of an elongated and narrow medial area. The limiting groove is quite shallow, but deepens a little at two places known as the *anterior* and *posterior foveæ*. A prominent *medial eminence* (*eminentia medialis*) occurs about the middle of the length of the strip demarcated by the median and limiting grooves. A triangular area, the *hypoglossal trigone* (*trigonum nervi hypoglossi*) intervenes between the posterior fovea and the median groove, while lateral to it is the grey *ala cinerea*. An elevated *acoustic area* (*area acustica*) forms a conspicuous object lateral to the limiting sulcus and opposite the recess of the ventricle.

Dissection.—The remains of the muscles attached to the vertebral column, the ribs, the pelvis, and the occipital bone must now be removed in order that the ligaments connected with these parts of the skeleton may be examined.

The Joints of the Vertebral Column (*Articulationes columnæ vertebralis*).—The bodies of adjacent vertebræ are connected by disc-shaped *intervertebral fibro-cartilages* (fibrocartilagine intervertebrales). Each cartilage is composed of a peripheral fibrous portion (annulus fibrosus) and a much softer central part (nucleus pulposus). Assisting in the firm union of the vertebræ are two longitudinal bands. The *ventral longitudinal ligament* (lig. longitudinale ventrale) is attached along the ventral aspect of the vertebral bodies from the sacrum to about the fifth thoracic vertebra, where it materially diminishes in volume. The *dorsal longitudinal ligament* (lig. longitudinale dorsale) is more sharply defined. Running along the floor of the vertebral canal from the sacrum to the dens of the epistropheus, it has the form of a band of unequal width. At each intervertebral fibro-cartilage it widens somewhat, to become narrow again opposite the middle of each vertebral body.

Ligamenta flava bridge the narrow gap between neighbouring vertebral arches. In the thoracic region these ligaments are narrow, but are considerably wider in the cervical region. The joint-cavities between contiguous articular processes of the vertebræ are enclosed by *joint-capsules* (capsulæ articulares) with the customary attachment around the articular surfaces, and possessed of the usual synovial lining.

Forming a bond of union between the spinous processes of the vertebræ are supraspinal and interspinal ligaments. The *supraspinal ligament* (lig. supraspinale) is a strong cord-like object attached to the summits of the processes from the sacrum to about the first thoracic vertebra, where it is continuous with the ligamentum nuchæ. The *interspinal ligaments* (ligg. interspinalia) fill the intervals between the spinous processes, and are confined to the thoracic and lumbar regions. In the lumbar region *intertransverse ligaments* (ligg. intertransversaria) connect the transverse processes.

The Atlanto-occipital Joint (*Articulatio atlanto-occipitalis*).—The articulation between the atlas and the condyles of the occipital bone has a cavity continuous with that between the atlas and the epistropheus, and is enclosed by a *joint-capsule* (capsula articularis) on each side. An extensive *ventral atlanto-occipital membrane* (membrana atlanto-occipitalis ventralis), below the joint, closes in the interval between the atlas and the occipital bone; while a *dorsal atlanto-occipital membrane* (membrana atlanto-occipitalis dorsalis), also extensive but rather stronger than the ventral membrane, bridges the space on the dorsal aspect of the articulation. A *lateral atlantal ligament* (lig. laterale atlantis) is connected with the joint-capsule on each side, and runs from the edge of the atlas to the jugular process of the occipital bone.

The Atlanto-epistrophic Joint (*Articulatio atlantoepistrophica*).—The joint cavity of the atlanto-epistrophic articulation, continuous as previously stated with that of the foregoing joint, is enclosed by a roomy *joint-capsule*. Intimately connected therewith, and passing between the arches of the atlas and epistropheus, is a *tectorial membrane* (*membrana tectoria*), from which an *interspinal ligament* (*ligamentum interspinale*) may be separated with difficulty. Associated with the dens of the epistropheus are *alar* and *transverse ligaments*. The former (*ligamenta alaria*) spring from the tip of the dens, and, diverging, proceed forwards to be attached within the occipital condyles. The transverse ligament (*lig. transversum atlantis*), along with the atlas, forms a ring within which the dens rotates.

The Costo-vertebral Joints (*Articulationes costovertebrales*).—Since a rib is in contact by its head with the bodies of two vertebræ, and by its tubercle with the transverse process of the more caudal of the two vertebræ, it follows that there are two joints between a typical rib and the vertebral column.

1. The *capitular articulation* (*articulatio capituli*) possesses two joint-cavities, corresponding to the two vertebral bodies with which the head of the rib is in contact, and separated from each other by an interarticular ligament to which the two joint-capsules are attached. The *interarticular ligament* (*lig. capituli costæ interarticulare*) springs from the depression on the head of the rib, and passes to the middle plane of the body where it is continuous with the same ligament of the corresponding joint of the other side. Broad at its attachment to the head of the rib, the ligament narrows as it lies under cover of the dorsal longitudinal ligament of the vertebral column. There is a slight connection between the ligament and the intervertebral fibro-cartilage. On the ventral aspect of the joint is the *radiate ligament* (*lig. capituli costæ radiatum*) with fibres extending, in a slightly radiating fashion, from the neck of the rib to the bodies of the vertebræ and the interposed intervertebral fibro-cartilage.

2. The *costo-transverse articulation* (*articulatio costotransversaria*) between the tubercle of the rib and the transverse process of the vertebra, is provided with a joint-capsule. A *dorsal ligament* (*lig. costotransversarium dorsale*) passes from the vertebral transverse process to a point on the rib immediately lateral to the tubercle. The *ligament of the neck* (*lig. colli costæ*) runs between the vertebra and the dorsal aspect of the neck of the rib.

The Sacro-Iliac Joint (*Articulatio sacroiliaca*).—The practically immovable articulation between the sacrum and the ilium is provided with a very short joint-capsule. Ligaments disposed in the vicinity of the joint all tend to prevent movement. The

ventral sacro-iliac ligament (lig. sacroiliacum ventrale) consists of short fibres joining the sacrum and ilium, and lies, as its name indicates, ventral to the joint. *Short and long dorsal sacro-iliac ligaments* (lig. sacroiliacum dorsale breve : lig. sacroiliacum dorsale longum) connect the ilium with the spinous processes and the lateral border of the sacrum respectively.

At a distance from the sacro-iliac joint, but conveniently considered in this place, is the *sacro-tuberous ligament* (lig. sacrotuberosum), which, in the form of a stout cord, stretches from the edge of the sacrum to the sciatic tuber of the ischium.

Symphysis pelvis.—The two pubes and the two ischia join in the median plane at the symphysis of the pelvis. Occasionally in old animals the union becomes bony. A few transverse fibres, crossing the ventral aspect of the symphysis, constitute the *arcuate ligament* (lig. arcuatum).

The Organ of Hearing (*Organon auditus*).—The organ of hearing is divisible into three parts : The external ear or auricle (auricula), the middle ear or cavity of the tympanum, and the internal ear. An examination of the cartilages of the external ear and the muscles concerned in their movements was made at an earlier stage of the dissection. The canal circumscribed by the external ear, the *external acoustic meatus* (meatus acusticus externus), is continued beyond the cartilaginous skeleton into the temporal bone. The meatus terminates at the membrana tympani, by which its cavity is separated from that of the tympanum.

Dissection.—For a satisfactory examination of the tympanum and the internal ear it is necessary to have several specimens, so that sections across some of them may be made with a fine saw, while at least one should be examined by the piecemeal removal of parts of the bone. From all the specimens the auricular cartilages must be removed, and the surface of the bone should be cleaned as thoroughly as possible.

In order to examine the cavity of the tympanum, the lower part of the osseous bulla must be snipped away bit by bit, a ring of bone being left round the external acoustic meatus. It will be observed that the cavities of the tympanum and the osseous bulla communicate freely through a wide opening bounded by the serrated edge of a thin plate of bone ; indeed, the cavity of the bulla must be regarded as an extension or recess of the tympanic cavity.

The Cavity of the Tympanum (*Cavum tympani*).—The cavity of the tympanum is a narrow, air-containing chamber within the temporal bone, between the deep end of the acoustic meatus and the internal ear. Its outer wall is formed almost entirely by the thin, translucent *membrana tympani*. On the inner wall, which separates the cavity from the labyrinth of the internal ear, there is a well-marked projection, the *promontory* (promontorium), above and slightly in front of which is the *fenestra vestibuli*

closed by the base of the stapes. Below the promontory is the *fenestra cochleæ*, occluded by the *membrana tympani secundaria*. Leading from the anterior and lower part of the cavity is the narrow opening of the auditory tube of Eustachius, which communicates with the pharynx, and by which air enters the tympanum.

The roof of the tympanic cavity is crossed by the facial canal; while the floor, as previously noted, communicates with the interior of the osseous bulla.

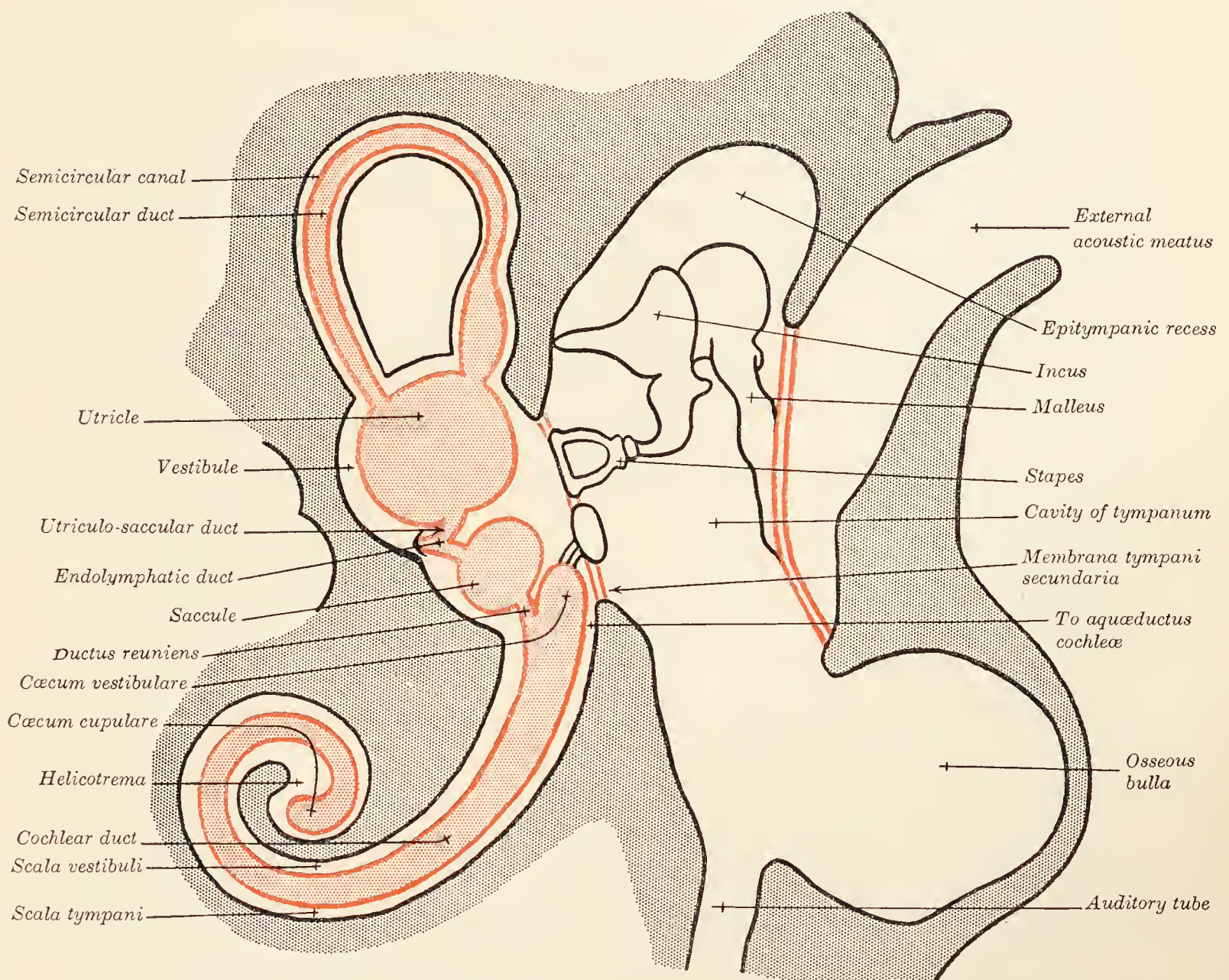

FIG. 91.—Diagram of the tympanum and internal ear.

Dissection.—Snip all round the outer wall of the tympanum so that it may be removed. During this operation an irregular space, the *epitympanic recess* (recessus epitympanicus), containing the incus and the head of the malleus, will be revealed in the roof of the tympanic cavity.

The *membrana tympani*, relatively large in the dog, is oval in outline and placed obliquely to the axis of the acoustic meatus. The handle of the malleus is attached to the membrane, and draws it inwards, so that the outer surface is concave and the inner correspondingly convex.

Crossing the cavity of the tympanum from the membrana tympani to the fenestra vestibuli there is a chain of three

auditory ossicles (ossicula auditus), namely, the malleus, the incus, and the stapes. The *malleus* is the outermost and the largest of the three bones. It consists of a large upper part or *head* (capitulum mallei) below which is a *neck* (collum mallei) and a *manubrium* (manubrium mallei) and two processes. The head carries an articular surface for contact with the incus. The manubrium is attached to the tympanic membrane, as is also the *lateral process* (processus lateralis). The *anterior process* (processus anterior), extremely slender, is attached by ligament to the wall of the tympanic cavity.

The *incus* bears some resemblance to a human bicuspid tooth, and possesses a body and two crura. The *body* (corpus incudis) carries a saddle-shaped surface for articulation with the head of the malleus. The *short crus* (crus breve) is movably connected with the wall of the tympanum; while the *long crus* (crus longum) articulates with the head of the stapes.

The *stapes*, a stirrup-shaped bone, consists of a *head* (capitulum stapedis), two *crura* (crus anterius: crus posterius), and a base. The *base* (basis stapedis) is in the form of an oval plate lodged in, and so connected with the margin of, the fenestra vestibuli that some amount of movement can take place.

Connected with the auditory ossicles are two small muscles. The *tensor of the tympanum* (m. tensor tympani) is short and conical, with an origin from a depression just anterior to the epitympanic recess. A slender tendon connects the muscle with the manubrium of the malleus close to its root. The *stapedius muscle* (m. stapedius) is inserted into the head of the stapes.

The dissector should open up the whole length of the *facial canal* (canalis facialis), beginning at the stylo-mastoid foramen and working toward the internal acoustic meatus. The canal curves round the base of the cochlea and the posterior part of the internal wall of the tympanum, and crosses the roof of this cavity. The chief structure in the canal is the seventh cerebral or facial nerve, which, necessarily following the curve of the canal, has a bend or *geniculum*, where there is a collection of nerve cells, the *geniculate ganglion* (ganglion geniculi). Three branches arise from the facial nerve while in the canal: The greater superficial petrosal nerve, which has already been encountered as, combined with the deep petrosal, it joins the sphenopalatine ganglion; the *n. stapedius*, which supplies the muscle of the same name; and the *chorda tympani*. The last-named leaves the facial nerve shortly before this reaches the stylo-mastoid foramen, gains the cavity of the tympanum—where it passes between the incus and the handle of the malleus—leaves the cavity by the petro-tympanic fissure, and joins the lingual nerve.

In addition, the facial canal contains the small *auricular branch* (ramus auricularis) of the vagus, which, arising from the jugular ganglion, gains the canal, gives filaments to the facial nerve, leaves the canal by the stylo-mastoid foramen, ascends behind the external acoustic meatus, and ends in the skin within the meatus.

The Internal Ear (*Auris interna*).—The internal ear consists of a series of spaces and canals tunnelled out of the temporal bone—the bony labyrinth—containing membranous sacs and tubes—the membranous labyrinth.

The bony labyrinth (labyrinthus osseus).—The central space of the bony labyrinth, the *vestibule*, has a lateral wall formed by part of the medial wall of the tympanic cavity, and a medial wall that corresponds to the depths of the internal acoustic meatus. The medial wall is crossed obliquely by the *crista vestibuli*, in front of which is the *recessus sphaericus*, for the lodgment of the saccule of the membranous labyrinth. A larger and oval *recessus ellipticus*, for the utricle of the membranous labyrinth, occurs behind the crista. Behind the recessus ellipticus is the very narrow entrance to the *aquæductus vestibuli*, which passes through the temporal bone to open on its cerebral surface.

The posterior part of the vestibule contains openings leading into three *semicircular canals*—posterior, superior, and lateral—each of which describes about two-thirds of a circle, and is enlarged at one end into an *ampulla*. The non-ampullated ends of the superior and posterior canals are joined to form a *crus commune*.

The *cochlea* forms the most anterior part of the bony labyrinth, and consists of a *spiral canal* wound round a central column of bone, the *modiolus*. The canal ends blindly at the apex of the cochlea, where it forms the *cupula*. A bony *spiral lamina* projects for some distance from the modiolar wall of the canal, and thus partially divides it into a *scala vestibuli*, which communicates with the vestibule, and a *scala tympani*, which, in the macerated bone, opens into the tympanum by the *fenestra cochleæ*. In the fresh state the fenestra is closed by the *membrana tympani secundaria*. The spiral lamina begins at the floor of the vestibule and ends close to the cupula in the *hamulus*, which assists in the formation of an opening, the *helicotrema*, by which the scala vestibuli and scala tympani communicate with each other.

Close to the fenestra cochleæ a small opening leads into the *aquæductus cochleæ*, which traverses the temporal bone to end on its cerebral surface behind the internal acoustic meatus. The aqueduct places the scala tympani in communication with the subarachnoid space.

The membranous labyrinth (labyrinthus membranaceus).—The membranous labyrinth consists of the saccule, the utricle,

three semicircular ducts, and the cochlear duct. The *sacculæ* occupies the recessus sphaericus of the vestibule. The *ductus endolymphaticus* leaves the sacculæ and is joined by the *ductus utriculosaccularis* from the utricle. The endolymphatic duct occupies the aquæductus vestibuli, and ends under the dura mater as the *sacculus endolymphaticus*. The *utricle* is larger than the sacculæ, and lies in the recessus ellipticus of the vestibule.

The *semicircular ducts* lie within the semicircular canals, and each is ampullated in agreement with the canal containing it. The non-ampullated ends of the superior and posterior ducts are united, with the consequence that the three ducts open into the utricle by five openings.

The *cochlear duct* is attached on one side to the outer wall of the cochlea, and on the other to the bony spiral lamina. Both ends of the duct are blind, but near the vestibular end the *ductus reuniens* places the duct in communication with the sacculæ.

Perilymph, a watery fluid, fills the space between the bony and membranous labyrinths, and *endolymph* is contained in the membranous labyrinth.

ARTERIES AND THEIR CHIEF BRANCHES.

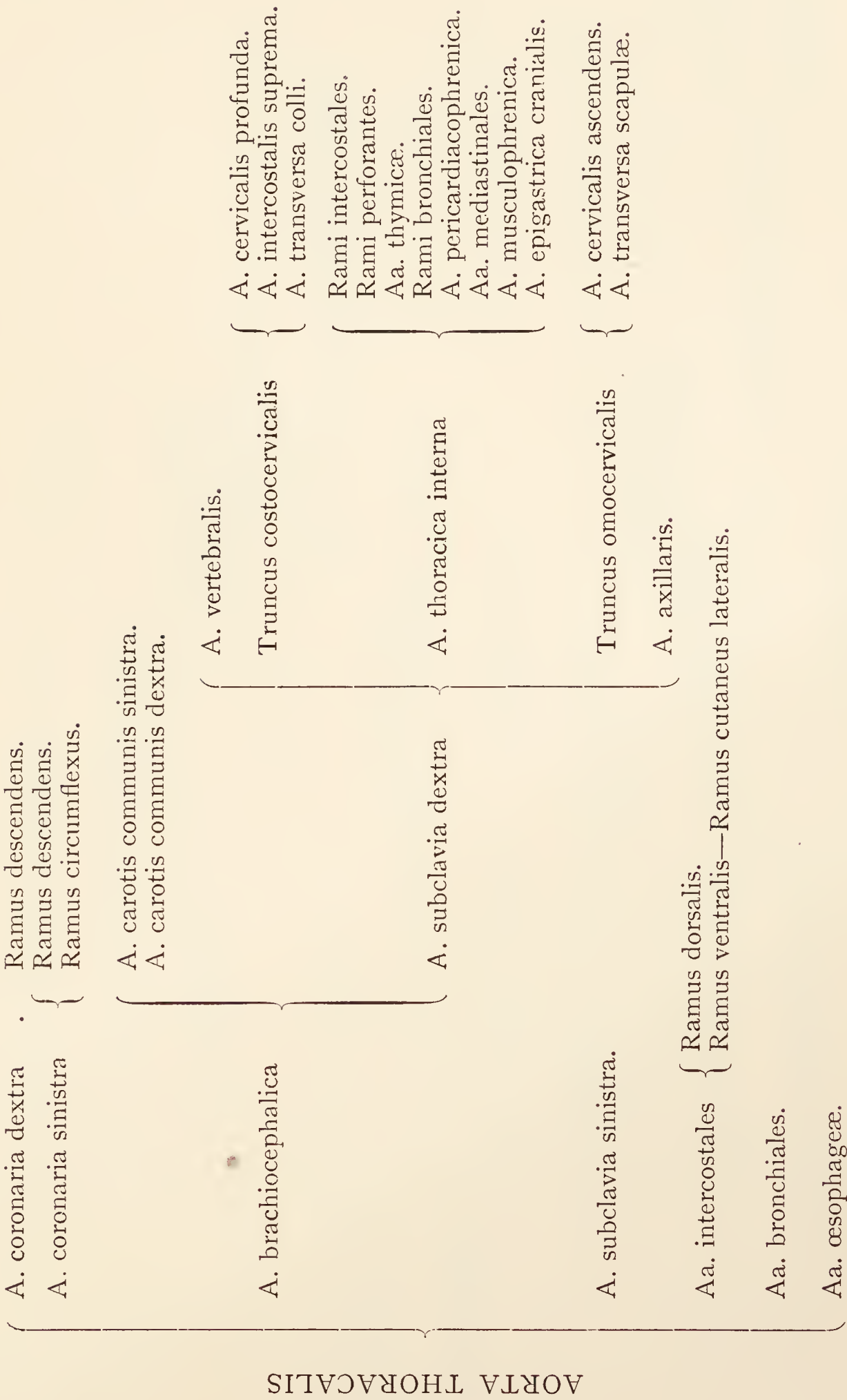

| | | |
|---------------|---|--|
| A. AXILLARIS. | A. carotis interna | $\left\{ \begin{array}{l} \text{A. ophthalmica interna.} \\ \text{A. communicans posterior.} \\ \text{A. cerebri media—A. chorioidea.} \\ \text{A. cerebri anterior—A. communicans anterior.} \end{array} \right.$ |
| | | $\left\{ \begin{array}{l} \text{A. condyloidea.} \\ \text{A. meningea posterior.} \\ \text{A. cerebrospinalis—A. basilaris} \end{array} \right. \left\{ \begin{array}{l} \text{Aa. cerebelli posteriores.} \\ \text{Aa. auditivæ internæ.} \\ \text{Aa. cerebelli anteriores.} \\ \text{Aa. cerebri posteriores.} \end{array} \right.$ |
| | A. occipitalis | |
| | $\left\{ \begin{array}{l} \text{A. thoracoacromialis} \\ \text{A. thoracica externa.} \\ \text{A. subscapularis} \end{array} \right.$ | $\left\{ \begin{array}{l} \text{Ramus pectoralis.} \\ \text{Ramus deltoideus.} \\ \text{A. circumflexa humeri anterior.} \\ \text{A. circumflexa humeri posterior.} \\ \text{A. thoracodorsalis.} \\ \text{A. circumflexa scapulæ.} \\ \text{A. profunda brachii.} \\ \text{A. collateralis ulnaris (proximalis).} \\ \text{A. collateralis radialis proximalis—Aa. metacarpeæ dorsales superficiales II., III., IV.} \\ \text{A. collateralis radialis distalis.} \end{array} \right.$ |
| | A. brachialis | $\left\{ \begin{array}{l} \text{A. interossea dorsalis—Rete carpi dorsale—Aa. metacarpeæ dorsales profundæ II., III., IV.} \\ \text{A. interossea volaris} \left\{ \begin{array}{l} \text{A. metacarpea volaris V.} \\ \text{Arcus volaris profundus—Aa. metacarpeæ volares profundæ II., III., IV.} \end{array} \right. \\ \text{Rete carpi dorsale.} \\ \text{Arcus volaris profundus.} \\ \text{A. mediana} \left\{ \begin{array}{l} \text{A. interossea communis} \\ \text{A. radialis} \\ \text{A. ulnaris} \left\{ \begin{array}{l} \text{A. metacarpea volaris I.} \\ \text{Aa. metacarpeæ volares superficiales II., III., IV.} \end{array} \right. \end{array} \right. \end{array} \right.$ |

Arteries and their Chief Branches—*continued*.

| | |
|--|---|
| Aa. phrenicæ. Aa. phrenicoabdominales. | |
| A. cœliaca | $\left\{ \begin{array}{l} \text{A. hepatica} \left\{ \begin{array}{l} \text{Aa. hepaticæ propriæ.} \\ \text{A. gastrica dextra.} \\ \text{A. gastroduodenalis} \end{array} \right. \left\{ \begin{array}{l} \text{A. gastroepiploica dextra.} \\ \text{A. pancreaticoduodenalis.} \end{array} \right. \\ \text{A. lienalis} \left\{ \begin{array}{l} \text{A. gastrolienalis.} \\ \text{A. gastroepiploica sinistra.} \end{array} \right. \\ \text{A. gastrica sinistra} \end{array} \right.$ |
| | |
| | |
| A. mesenterica cranialis | $\left\{ \begin{array}{l} \text{Aa. intestinales.} \\ \text{A. colica media.} \\ \text{A. colica dextra.} \\ \text{A. ileocæcocolica.} \end{array} \right.$ |
| Aa. renales. Aa. spermaticæ internæ (A. testicularis : A. ovarica). | |
| A. mesenterica caudalis | $\left\{ \begin{array}{l} \text{A. colica sinistra.} \\ \text{A. hæmorrhoidalis cranialis.} \end{array} \right.$ |
| Aa. lumbales. Aa. circumflexæ ilium profundæ. | |

ABDOMINALIS.



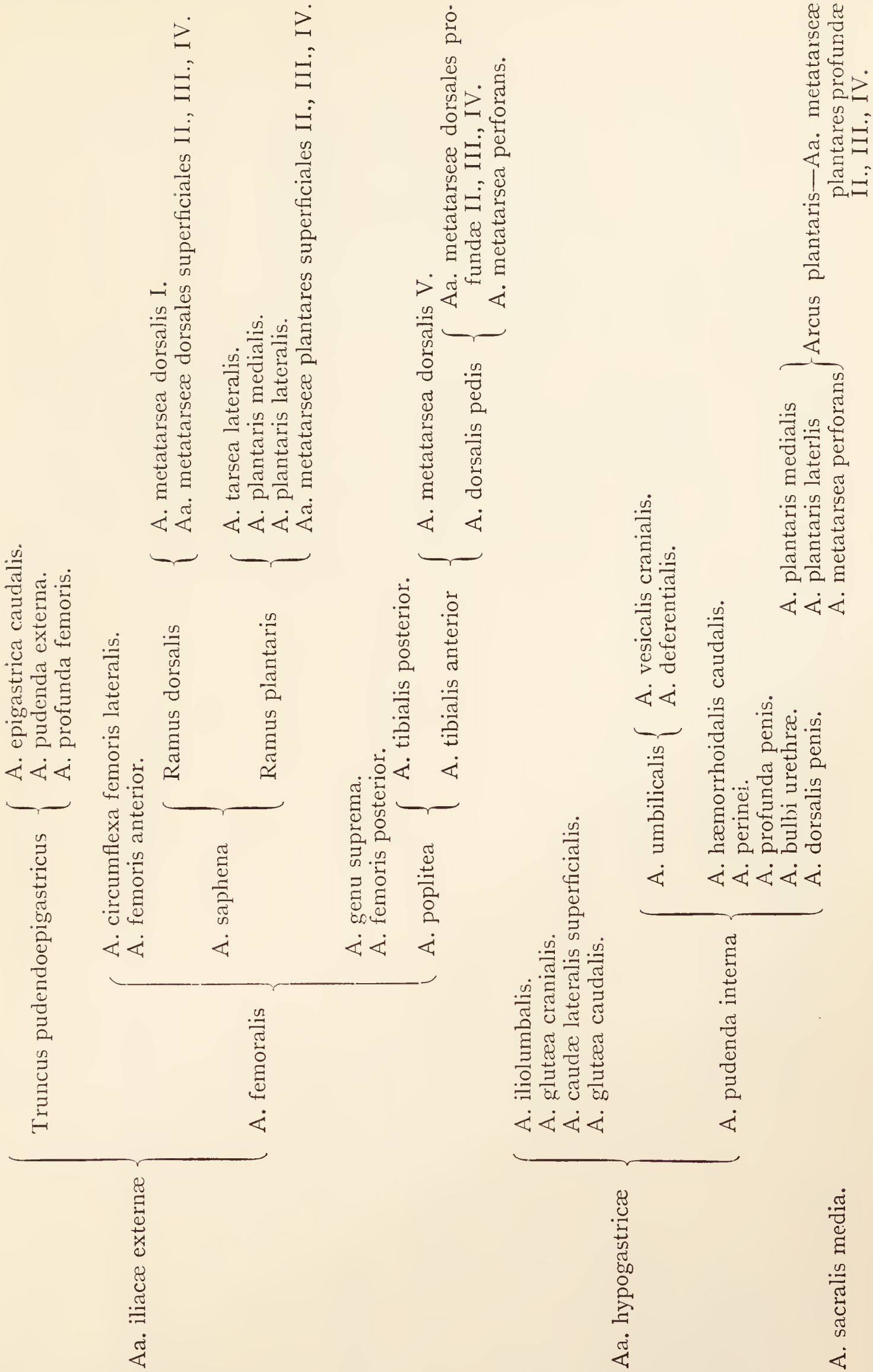

CEREBRAL NERVES AND THEIR CHIEF BRANCHES.

| | Foramen of Exit from Cranium. | | Branches. |
|--------------------------------|-------------------------------|----------------------------|--------------------------------|
| 1st N. olfactorius | . | Ethmoidal. | |
| 2nd N. opticus | . | Optic. | |
| 3rd N. oculomotorius | . | Orbital fissure | { Ramus superior. |
| 4th N. trochlearis | . | Orbital fissure. | { Ramus inferior. |
| | | | |
| | { N. ophthalmicus | Orbital fissure | { N. frontalis. |
| | | | { N. nasociliaris |
| | | | { N. ciliaris longus. |
| | | | { N. infratrochlearis. |
| | | | { N. ethmoidalis. |
| | | | |
| | | | { N. lacrimalis.* |
| | | | { N. zygomaticus. |
| | | | { Nn. infraorbitales |
| | | | { Rami dentales. |
| | | | { Rami nasales externi. |
| | | | { Rami labiales superiores. |
| 5th N. trigeminus | { N. maxillaris | Foramen rotundum | { N. palatinus minor. |
| | | | { N. palatinus major. |
| | | | { N. nasalis posterior. |
| | | | |
| | | | { N. sphenopalatinus |
| | | | { N. temporalis profundus. |
| | | | { N. massetericus. |
| | | | { N. buccinatorius. |
| | | | { N. auriculotemporalis. |
| | | | { N. pterygoideus. |
| | | | { N. lingualis. |
| | | | { N. alveolaris inferior. |
| | | | { N. mentalis. |
| | | | { N. mylohyoideus. |
| | | | |
| | { N. mandibularis | Foramen ovale | |
| | | | |
| 6th N. abducens | . | Orbital fissure. | |

INDEX

ADRENAL GLANDS, 78

Ala cinerea, 259

Alveus, 248

Ansa subclavia, 70

Anus, 117

Appendix ventriculi laryngis, 206

Aquæductus cerebri (Sylvii), 251, 253

cochleæ, 265

vestibuli, 265

Arachnoid, 231, 237

Arbor vitæ, 258

Arch, glosso-palatine, 191

pharyngo-palatine, 191

Arcuate fibres, 256

Area acustica, 259

Arteria or arteriæ—

alveolaris inferior, 187, 268

angularis oris, 179, 268

aorta, 59, 66, 81, 267, 270

arcus plantaris, 109, 271

arcus volaris profundus, 156, 158,
269

auditiva interna, 238, 269

auricularis anterior, 171, 181, 268

auricularis posterior, 171, 186, 268

axillaris, 3, 137, 267, 269

basilaris, 238, 269

brachialis, 138, 269

brachiocephalica, 60, 267

bronchiales, 66, 267

buccinatoria, 209, 268

bulbi urethræ, 122, 271

carotis communis, 60, 61, 166, 185,
267, 268

carotis externa, 185, 268

carotis interna, 191, 225, 239, 269

caudæ lateralis superficialis, 123,
271

centralis retinæ, 215, 268

cerebelli anteriores, 238, 269

cerebelli posteriores, 238, 269

cerebri anterior, 239, 269

cerebri media, 239, 269

cerebri posterior, 238, 269

cerebrospinalis, 191, 269

cervicalis ascendens, 4, 61, 267

Arteria or arteriæ—

cervicalis profunda, 61, 267

chorioidea, 239, 269

ciliares, 215, 268

circulus arteriosus, 239

circumflexa femoris lateralis, 86, 90,
271

circumflexa humeri anterior, 137,
269

circumflexa humeri posterior, 137,
269

circumflexa ilium profunda, 82, 270

circumflexa scapulæ, 137, 269

cœliaca, 42, 270

colica dextra, 29, 270

colica media, 29, 270

colica sinistra, 29, 270

collateralis radialis distalis, 138,
269

collateralis radialis proximalis, 138,
143, 269

collateralis ulnaris (proximalis), 138,
269

communicans anterior, 239, 269

communicans posterior, 239, 269

condyloidea, 190, 269

coronaria dextra, 55, 267

coronaria sinistra, 55, 267

deferentialis, 122, 271

digitales, 97, 103, 110, 156

dorsalis nasi, 179, 268

dorsalis pedis, 102, 271

dorsalis penis, 10, 122, 271

epigastrica caudalis, 13, 271

epigastrica cranialis, 13, 33, 267

ethmoidalis, 215, 268

facialis, 179, 268

femoralis, 86, 271

femoris anterior, 86, 90, 271

femoris posterior, 90, 271

gastrica dextra, 43, 270

gastrica sinistra, 44, 270

gastroduodenalis, 44, 270

gastroepiploica dextra, 44, 270

gastroepiploica sinistra, 44, 270

gastrolienalis, 44, 270

Arteria or arteriæ—

genu suprema, 88, 271
 glutæa caudalis, 95, 123, 271
 glutæa cranialis, 95, 123, 271
 hæmorrhoidalis caudalis, 122, 129, 271
 hæmorrhoidalis cranialis, 29, 270
 hepatica, 43, 270
 hyaloidea, 219
 hypogastrica, 121, 129, 271
 ileocæcocolica, 29, 270
 iliaca externa, 84, 271
 iliolumbalis, 122, 271
 infraorbitalis, 179, 210, 268
 intercostales, 32, 66, 70, 267
 intercostalis suprema, 61, 267
 interossea communis, 155, 269
 interossea dorsalis, 155, 269
 interossea volaris, 156, 269
 intestinales, 27, 270
 labialis inferior, 179, 268
 labialis superior, 179, 268
 lacrimalis, 215, 268
 laryngea, 167, 268
 lateralis nasi, 179, 268
 lienalis, 44, 270
 lingualis, 186, 268
 lumbales, 82, 270
 malaris, 210, 268
 maxillaris externa, 186, 268
 maxillaris interna, 187, 209, 268
 mediana, 154, 269
 mediastinales, 33, 46, 267
 meningeæ media, 187, 225, 268
 meningeæ posterior, 191, 269
 mentalis, 187, 268
 mesenterica caudalis, 29, 270
 mesenterica cranialis, 27, 270
 metacarpeæ, 143, 156, 158, 269
 metatarsæ perforans, 110, 271
 metatarsæ, 96, 102, 109, 271
 musculophrenica, 33, 267
 occipitalis, 190, 269
 œsophageæ, 66, 267
 ophthalmica, 209, 215, 268
 ophthalmica interna, 225, 269
 ovarica, 82, 270
 palatina major, 210, 268
 palatina minor, 209, 268
 pancreaticoduodenalis, 44, 270
 pericardiophrenica, 33, 46, 267
 perinei, 122, 271
 pharyngea ascendens, 167, 268
 phrenica, 81, 270
 phrenicoabdominalis, 81, 270

Arteria or arteriæ—

plantares, 109, 271
 poplitea, 106, 271
 profunda brachii, 138, 269
 profunda femoris, 89, 271
 profunda penis, 122, 271
 pudenda externa, 11, 271
 pudenda interna, 122, 129, 271
 pulmonalis, 59
 radialis, 154, 156, 269
 renalis, 82, 270
 rete carpi dorsale, 156, 269
 sacralis media, 126, 271
 saphena, 86, 105, 109, 271
 spermatica interna, 82, 270
 sphenopalatina, 210, 268
 stylomastoidea, 187, 268
 subclavia, 60, 61, 267
 sublingualis, 186, 268
 submental, 186
 subscapularis, 137, 269
 supraorbitalis, 215, 268
 tarsea lateralis, 105, 271
 temporales profundæ anteriores, 209, 268
 temporalis profunda posterior, 187, 268
 temporalis superficialis, 181, 268
 testicularis, 82, 270
 thoracica externa, 4, 269
 thoracica interna, 33, 45, 61, 267
 thoracoacromialis, 4, 269
 thoracodorsalis, 137, 269
 thymicæ, 33, 46, 267
 thyreoidea caudalis, 167, 268
 thyreoidea cranialis, 167, 268
 tibialis anterior, 102, 271
 tibialis posterior, 106, 271
 transversa colli, 31, 61, 267
 transversa faciei, 179, 181, 268
 transversa scapulæ, 4, 61, 267
 truncus costocervicalis, 61, 267
 truncus omocervicalis, 4, 61, 267
 truncus pudendoepigastricus, 84, 271
 ulnaris, 154, 156, 269
 umbilicalis, 122, 271
 uterina, 129
 vertebralis, 61, 175, 267
 vesicalis caudalis, 129
 vesicalis cranialis, 122, 129, 271
 Articulation or articulations—
 atlanto-epistrophic, 261
 atlanto-occipital, 260
 capitular, of ribs, 261

Articulation or articulations—

carpal, 159
 carpo-metacarpal, 159
 costo-transverse, 261
 costo-vertebral, 261
 digital, 116
 elbow, 159
 femoro-patellar, 112
 femoro-tibial, 112
 hip, 95
 humero-radial, 159
 humero-ulnar, 159
 intercarpal, 159
 intermetatarsal, 115
 intersternal, 38
 laryngeal, 202, 203, 207
 mandibular, 220
 metatarso-phalangeal, 115
 of the pes, 114
 pelvic symphysis, 262
 radio-carpal, 159
 radio-ulnar, 159
 sacro-iliac, 261
 shoulder, 158
 sterno-costal, 37
 talo-crural, 114
 tarsal, 114
 tibio-fibular, 114
 vertebral, 260

Atria of heart, 53, 55, 57

Auricles of heart, 53, 55, 57

Axilla, 3

BASIS PEDUNCULI, 252

Bladder, urinary, 116, 119, 127

Body, *see* Corpus

Brachium conjunctivum, 257, 258
 pontis, 256

Brain, 236

Bronchi, 63

Bulb, of glans penis, 10
 of urethra, 10
 vestibular, 129

Bursa, omental, 18, 26
 ovarian, 75

CÆCUM, 23

Calamus scriptorius, 259

Canal, central, of spinal cord, 234
 facial, 264
 hyaloid, 219
 inguinal, 16
 semicircular, 265
 spiral, 265

Cardia, 40

Cartilage or cartilages—

annular, 170
 arytenoid, 201
 conchal, 170
 corniculate, 201
 cricoid, 200
 cuneiform, 201
 epiglottic, 201
 interarytenoid, 201
 laryngeal, 200
 of nose, 226
 of third eyelid, 176
 scutular, 170
 thyroid, 200
 tracheal, 168
 vomero-nasal, 229

Caruncula lacrimalis, 176

 sublingualis, 182

Cauda equina, 233

Cavities of the heart, 55

Cavity, abdominal, 17

 nasal, 226
 of larynx, 201
 of mouth, 192
 of pharynx, 199
 subdural, 222, 230
 thoracic, 33
 tympanic, 262
 vaginal (of scrotum), 6

Cerebellum, 257

Cerebral peduncles, 236, 240, 252

Chambers of eyeball, 220

Cheeks, 193

Chordæ tendineæ, 57

Choroid, 217

Ciliary body, 217
 processes, 217

Cisterna chyli, 66, 83

Cisternæ subarachnoidales, 237

Claustrum, 254

Clitoris, 128

Cochlea, 265

Colliculus seminalis, 121

Colon, 23

Columns of spinal cord, 234

Commissure, anterior, 252
 posterior, 252

Commissures of spinal cord, 234,
 236

Conjunctiva, 176

Conus arteriosus, 56
 medullaris, 231

Convolutions, cerebral, 243

Cord, spermatic, 7

Cornea, 217

- Corona radiata, 255
 Corpora cavernosa penis, 8
 geniculata, 250
 quadrigenina, 252
 Corpus callosum, 242, 246
 cavernosum clitoridis, 129
 cavernosum urethræ, 8
 striatum, 254
 trapezoideum, 240, 257
 vitreum, 219
 Crista terminalis, 56
 urethralis, 121
 vestibuli, 265
 Cupula, of cochlea, 265
 Cupula pleuræ, 37
- DARTOS, 6
 Diaphragm, 79
 Diaphragma sellæ, 223
 Ductus—
 choledochus, 72
 cochlearis, 266
 cysticus, 72
 deferens, 7, 116
 endolymphaticus, 266
 hepatici, 72
 lacrimales, 176
 nasolacrimalis, 229
 nasopalatinus, 229
 pancreaticus, 41
 parotideus, 178
 reuniens, 266
 semicirculares, 266
 sublinguales, 182
 submaxillaris, 182
 thoracicus, 66, 83
 utriculosaccularis, 266
 Duodenum, 18, 41, 74
 Dura mater, 221, 230
- EAR, 169, 262
 Endocardium, 56, 63
 Endolymph, 266
 Ependyma, 247
 Epicardium, 51, 62
 Epididymis, 7
 Excavation—
 recto-uterine, 75, 126
 recto-vesical, 117
 External capsule, 255
 Eyeball, 216
 Eyelids, 176, 215
- FACIAL TUBERCLE, 240, 256
 Falx cerebri, 222
- Fascia dentata, 249
 lata, 90
 of forearm, 143, 149
 of leg and tarsus, 99
 scrotal, 6
 Fasciculus cuneatus, 234
 gracilis, 234
 peduncularis transversus, 253
 Fastigium, 259
 Fenestra cochleæ, 263, 265
 vestibuli, 262
 Filum terminale, 231
 Fimbria hippocampi, 247, 249
 Fimbræ tubæ, 76
 Flexure, duodeno-jejunal, 41
 Flocculus, 257
 Fold, aryepiglottic, 202
 glosso-epiglottic, 198
 ventricular, 201
 vocal, 201
 Folds, transverse palatine, 195
 umbilical, 116
 Foramen, epiploic, 26
 caval, 80
 cæcum, 240
 ovale, 56
 Formatio reticularis, 235
 Fornix, 247, 249
 Fossa acetabuli, 96
 clitoridis, 128
 for gall-bladder, 39
 hyaloid, 219
 interpeduncular, 236, 240
 ovalis, 56
 rhomboidea, 259
 supratonsillar, 192
 Foveæ, of fourth ventricle, 259
 Frænulum, labial, 193
 lingual, 198
 preputial, 10
 Funiculi of spinal cord, 233, 235
 Funiculus cuneatus, 256
 gracilis, 256
- GALL-BLADDER, 71
 Ganglion or ganglia—
 cervical, 69, 190
 ciliary, 214
 cœliac, 72
 geniculate, 264
 jugular, 189
 lumbar, 126
 mesenteric, caudal, 29
 mesenteric, cranial, 27, 72
 nodose, 189

- Ganglion or ganglia—
 otic, 211
 petrosal, 224
 sacral, 126
 semilunar, 224
 spheno-palatine, 211
 spinal, 233
 stellate, 68
 thoracic, first, 68
 Genital organs, female, 127
 parts, external, male, 6
 Gland or glands—
 adrenal, 78
 buccal, 193, 208
 labial, 193
 lachrymal, 212
 mammary, 1
 of third eyelid, 215
 palatine, 192
 parathyroid, 169
 parotid, 178
 sublingual, 182
 submaxillary, 181
 thyroid, 169
 zygomatic, 208
 Glans penis, 10
 Glottis, 201
 Groove, *see* Sulcus
- HAMULUS, 265
 Heart, 52, 62
 Helicotrema, 265
 Hemispheres, cerebellar, 257
 cerebral, 242
 Hiatus, aortic, 80
 œsophageal, 80
 Hilus, of kidney, 76
 of lung, 47
 of spleen, 40
 Hind-brain, 255
 Hippocampus, 247
 Hypophysis, 240
- ILEUM, 18
 Incus, 264
 Infundibulum, 236, 240
 Internal capsule, 254
 Intestine, interior, 29
 large, 22
 small, 18
 structure, 30
 Iris, 218
 Isthmus faucium, 192
- JEJUNUM, 18
 Joint, *see* Articulation
- KIDNEYS, 76
- LABIA PUDENDI, 128
 Labyrinth, bony, 265
 membranous, 265
 Lacus lacrimalis, 176
 Lamina basalis, 217
 choriocapillaris, 217
 cribrosa, 217
 fusca, 217
 spiralis, 265
 suprachorioidea, 217
 vasculosa, 217
 Larynx, 199
 Lens, crystalline, 220
 Ligament or ligaments—
 alar, 261
 annular, of radius, 159
 annular, of trachea, 168
 arcuate, of pelvic symphysis, 262
 arteriosum, 60
 atlantal, 260
 broad, of uterus, 75, 127
 calcaneo-fibular, 114
 costo-transverse, 261
 crico-thyroid, 200, 203
 crico-tracheal, 168
 cruciate, 113
 deltoid, 114
 denticulate, 231
 digital, 116
 dorsal carpal, 143
 dorsal, of rib, 261
 falciform, 71
 flava, 260
 gastro-splenic, 40
 inguinal (of Poupart), 11
 interarticular, of ribs, 261
 intermetatarsal, 115
 interspinal, 260, 261
 intertransverse, 260
 longitudinal, of vertebræ, 260
 metatarso-phalangeal, 115
 nuchal, 174
 of neck of rib, 261
 of talus, 114
 orbital, 211
 patellar, 112
 pectinate, of iris, 218
 proper, of ovary, 76
 pulmonary, 36
 radiate costal, 261
 round, of hip, 96
 round, of liver, 71
 round, of uterus, 75

Ligament or ligaments—

- sacro-iliac, 262
- sacro-tuberos, 262
- sternal, 38
- sterno-costal, 38
- supraspinal, 260
- talo-fibular, 114
- tarsal, 114
- temporo-mandibular, 221
- thyro-epiglottic, 207
- transverse, of acetabulum, 96
- transverse, of atlas, 261
- transverse, of menisci, 113
- triangular, of liver, 71
- ventricular, 206
- vocal, 206

Linea alba, 15

Lips, 177, 193

Liver, 38

Lobes of liver, 39

- of lung, 46

Lungs, 46

Lymph-glands, 11, 27, 52, 92, 122,
132, 165Lymph-nodules, aggregated, 29
solitary, 30

Lyssa, 198

MALLEUS, 264

Mammary glands, 1

Mammillary body, 236, 240

Massa intermedia, 250

Meatus nasi, 228

Mediastinum, 37

Medulla oblongata, 236, 255

Membrana nictitans, 176, 215

Membrane, atlanto-occipital, 221, 260
hyaloid, 218, 219

- hyo-thyroid, 200, 202

- tectorial, 261

- tympanic, 262, 263

Meninges, cranial, 221, 237
spinal, 230

Menisci of femoro-tibia joint, 113

Mesentery, 18, 25

Mesocolon, 24, 25

Mesometrium, 75

Mesorectum, 117

Mesosalpinx, 75

Mesovarium, 75

Mid-brain, 252

Modiolus, 265

Mouth, 192

Musculus or muscoli—

- abductor cruris posterior, 91

Musculus or muscoli—

- abductor digiti quinti, 108, 157
- abductor pollicis brevis et opponens
pollicis, 157
- abductor pollicis longus, 149
- adductor digiti quinti, 109, 157
- adductor digiti secundi, 109, 157
- adductor femoris, 89
- adductor pollicis, 157
- anconæus, 142
- antitragicus, 171
- arytænoideus transversus, 204
- auriculares, 170
- biceps brachii, 134
- biceps femoris, 91
- biventer cervicis, 173
- brachialis, 142
- brachiocephalicus, 130
- brachioradialis, 144
- buccinator, 177
- bulbocavernosus, 10, 121
- caninus, 177
- capsularis, 95
- ceratohyoideus, 188
- ceratopharyngeus, 188
- chondropharyngeus, 188
- ciliaris, 218
- cleidocervicalis, 130
- cleidomastoideus, 130
- coccygeus, 117
- complexus, 173
- compressor venæ dorsalis penis,
121
- constrictor vestibuli, 128
- constrictor vulvæ, 128
- coracobrachialis, 134
- corrugator supercilii, 176
- cremaster externus, 6
- cricoarytænoideus dorsalis, 203
- cricoarytænoideus lateralis, 205
- cricopharyngeus, 188
- cricothyreoideus, 202
- cutaneus, 129
- deltoideus, 139
- diaphragma, 79
- digastricus, 182
- dilatator pupillæ, 218
- extensor carpi radialis, 144
- extensor carpi ulnaris, 147
- extensor digiti quinti, 100, 147
- extensor digiti tertii et quarti,
147
- extensor digitorum brevis, 100
- extensor digitorum communis, 144
- extensor digitorum longus, 99

Musculus or muscoli—

extensor hallucis longus, 100
 extensor pollicis longus et indicis proprius, 148
 flexor carpi radialis, 151
 flexor carpi ulnaris, 152
 flexor digiti quinti brevis, 157
 flexor digitorum brevis, 107
 flexor digitorum longus, 106, 108
 flexor digitorum profundus, 106, 108, 153
 flexor digitorum sublimis, 151
 flexor hallucis longus, 106, 108
 flexor pollicis brevis, 157
 frontoscutularis, 170
 gastrocnemius, 105
 gemelli, 94
 genioglossus, 183
 geniohyoideus, 183
 glutæus medius, 91
 glutæus profundus, 93
 glutæus superficialis, 91
 gracilis, 86
 helcis, 171
 hyoepiglotticus, 206
 hyoglossus, 183
 hyopharyngeus, 188
 iliacus, 83, 90
 iliocostalis, 161
 iliopsoas, 83, 90
 incisivi, 177
 infraspinatus, 140
 intercostales, 31
 interossei, 109, 157
 interscutularis, 170
 interspinales, 161, 174
 intertransversarii, 161, 174
 ischiocavernosus, 121
 ischiourethralis, 121
 jugulohyoideus, 188
 latissimus dorsi, 12, 132
 levator ani, 118
 levatores costarum, 161
 levator labii superioris proprius, 177
 levator palpebræ superioris, 176, 213
 levator veli palatini, 188
 linguæ, 198
 longissimus atlantis, 173
 longissimus capitis, 172
 longissimus cervicis, 172
 longissimus dorsi, 161
 longus capitis, 208
 longus colli, 207

Musculus or muscoli—

lumbricales, 108, 156
 malaris, 176, 177
 masseter, 178, 180
 multifidus, 161, 174
 mylohyoideus, 167
 nasolabialis, 177
 obliquus capitis caudalis, 175
 obliquus capitis cranialis, 175
 obliquus externus abdominis, 11
 obliquus inferior, 214
 obliquus internus abdominis, 12
 obliquus superior, 213
 obturator externus, 90
 obturator internus, 95, 123
 occipitalis, 172
 omotransversarius, 132
 orbicularis oculi, 176
 orbicularis oris, 177
 palatopharyngeus, 188
 palmaris longus, 153
 papillares, 57, 58
 pectinati, 56, 57
 pectineus, 88
 pectoralis profundus, 2
 pectoralis superficialis, 2
 peronæus brevis, 100
 peronæus longus, 100, 112
 piriformis, 94
 plantaris, 105
 popliteus, 106
 præputialis, 7
 pronator quadratus, 153
 pronator teres, 151
 psoas major, 83
 psoas minor, 83
 pterygoideus externus, 208
 pterygoideus internus, 208
 pterygopharyngeus, 188
 quadratus femoris, 90
 quadratus labii superioris, 177
 quadratus lumborum, 83
 quadratus plantæ, 108
 quadriceps femoris, 88
 recti oculi, 214
 rectococcygeus, 118
 rectus abdominis, 13
 rectus capitis dorsalis major, 175
 rectus capitis dorsalis medius, 175
 rectus capitis dorsalis minor, 175
 rectus capitis lateralis, 208
 rectus capitis ventralis, 208
 rectus femoris, 95
 retractor oculi, 214
 retractor penis, 121

Musculus or musculi—

rhomboideus capitis, 132
 rhomboideus cervicalis, 132
 rhomboideus thoracalis, 132
 risorius, 177
 sacrococcygei, 163
 sacrospinalis, 161
 sartorius, 86
 scalenus, 30, 133
 scutularis, 170
 semimembranosus, 89
 semispinalis capitis, 173
 semitendinosus, 89
 serrati dorsales, 160
 serratus ventralis, 31, 132
 sphincter ani, 118
 sphincter pupillæ, 218
 spinalis (et semispinalis) dorsi et
 cervicis, 161, 174
 splenius, 172
 stapedius, 264
 sternocephalicus, 130
 sternohyoideus, 165
 sternothyreoideus, 165
 styloglossus, 183
 stylohyoideus, 182
 stylopharyngeus, 188
 submultifidus, 161
 subscapularis, 134
 supinator, 149
 supraspinatus, 138
 temporalis, 181
 tensor fasciæ antibrachii, 134
 tensor fasciæ latæ, 91
 tensor tympani, 264
 tensor veli palatini, 188
 teres major, 134
 teres minor, 140
 thyreohyoideus, 183
 thyreopharyngeus, 188
 tibialis anterior, 99
 tibialis posterior, 106
 tragicus, 171
 transversus abdominis, 14
 transversus auriculæ, 171
 transversus costarum, 12
 transversus thoracis, 33
 trapezius cervicalis, 130
 trapezius thoracalis, 131
 triceps brachii, 134, 142
 urethralis, 121
 uvulæ, 192
 vastus intermedius, 88
 vastus lateralis, 94
 vastus medialis, 88

Musculus or musculi—

ventricularis, 205
 vocalis, 205
 zygomaticus, 177

Myocardium, 62

NASAL CAVITY, 226

Nervus or nervi—

abducens, 214, 224, 242, 272
 accessorius, 132, 190, 224, 242,
 273
 acusticus, 224, 242, 273
 alveolaris inferior, 217, 272
 auricularis internus, 172, 273
 auricularis magnus, 130
 auricularis posterior, 172, 273
 auriculopalpebralis, 178, 273
 auriculotemporalis, 179, 272
 axillaris, 136
 buccales, 178, 273
 buccinatorius, 179, 272
 canalis pterygoidei, 226, 273
 cerebrales, 223, 241, 272
 cervicalis primus, 190
 cervicalis secundus, 130
 chorda tympani, 183, 264, 273
 ciliares breves, 214
 ciliaris longus, 214, 272
 coccygei, 163
 cutaneus antibrachii lateralis, 136,
 143
 cutaneus colli, 130
 cutaneus dorsalis medialis, 98
 cutaneus femoris lateralis, 84, 124
 cutaneus femoris posterior, 91, 124
 cutaneus suræ lateralis, 94, 103
 cutaneus suræ medialis, 103
 digastricus, 183, 273
 digitales, 108, 112, 143, 154, 158
 dorsalis penis, 10, 123
 ethmoidalis, 214, 272
 facialis, 178, 183, 224, 242, 273
 femoralis, 84, 90, 124
 frontalis, 179, 212, 272
 genitofemoralis, 84, 124
 glossopharyngeus, 189, 224, 242,
 273
 glutæus caudalis, 95, 124
 glutæus cranialis, 95, 124
 hæmorrhoidalis caudalis, 124, 126
 hæmorrhoidalis medius, 123
 hypoglossus, 183, 242, 273
 iliohypogastricus, 14, 84, 124
 ilioinguinalis, 14, 84, 124
 infraorbitales, 179, 210, 272

Nervus or nervi—

infratrochlearis, 179, 213, 272
 intercostales, 14, 32, 70
 ischiadicus, 94, 124
 lacrimalis, 179, 210, 212, 272
 laryngeus caudalis, 167, 206, 273
 laryngeus cranialis, 189, 273
 lingualis, 183, 272
 lumbales, 124
 mandibularis, 179, 211, 224, 272
 massetericus, 180, 272
 maxillaris, 179, 210, 224, 272
 medianus, 136, 153
 mentalis, 179, 272
 metacarpei, 154, 158
 metatarsi, 98, 102, 109
 musculocutaneus, 136
 mylohyoideus, 211, 272
 nasalis posterior, 211, 272
 nasociliaris, 213, 272
 obturatorius, 89, 124
 occipitales, 175
 oculomotorius, 214, 223, 241, 272
 olfactorii, 223, 241, 272
 ophthalmicus, 179, 212, 224, 272
 opticus, 215, 223, 241, 272
 palatinus major, 211, 272
 palatinus minor, 211, 272
 pectorales, 4
 perinei, 123
 peronæus communis, 100
 peronæus profundus, 98, 102
 peronæus superficialis, 97, 102
 petrosus superficialis major, 225, 273
 petrosus superficialis minor, 211, 225
 phrenicus, 4, 51
 plantares, 106, 108, 109, 111
 plexus brachialis, 4
 plexus sacrolumbalis, 124
 pterygoideus, 211, 272
 pudendus, 123, 124
 radialis, 136, 142, 143, 149
 ramus colli, 178, 273
 recurrens, 65, 167, 273
 sacrales, 124
 saphenus, 86, 88
 spermaticus externus, 11, 84
 sphenopalatinus, 211, 272
 spinales, 231
 splanchnicus major, 79
 splanchnicus minor, 79
 stapedius, 264, 273
 subscapulares, 136

Nervus or nervi—

suprascapularis, 136
 sympathicus, 68, 79, 126, 167
 temporalis profundus, 187, 272
 temporalis superficialis, 179
 thoracales, 14
 thoracalis longus, 31
 thoracodorsalis, 4
 tibialis, 105, 108
 trigeminus, 178, 224, 241, 272
 trochlearis, 213, 224, 241, 272
 truncus œsophageus dorsalis, 65, 72, 273
 truncus œsophageus ventralis, 65, 72, 273
 tympanicus, 224, 273
 ulnaris, 136, 154, 158
 vagus, 63, 72, 167, 189, 224, 242, 273
 zygomaticus, 179, 210, 212, 272
 Nucleus, amygdaloid, 254
 caudate, 247, 254
 funiculi cuneati, 256
 funiculi gracilis, 256
 lentiform, 254

ŒSOPHAGUS, 65, 168

Olfactory bulb, 240

lobe, 240
 striæ, 241
 tract, 240
 trigone, 241

Omentum, greater, 18, 25

lesser, 26, 71

Optic chiasma, 236, 240, 250

tracts, 236, 240, 250

Ora serrata, 219

Orbiculus ciliaris, 218

Orbit, 211

Organ, vomero-nasal, 229

Orifices, atrio-ventricular, 56, 57

cardiac, 63

Os penis, 8

Ossicles, auditory, 264

Ovaries, 75

PALATE, hard, 195

soft, 191

Pallium, 243

Pancreas, 41

Papilla, common renal, 78

incisor, 195

optic, 219

salivary, 193

Papillæ, lingual, 196

Paraflocculus, 257

- Pars analis recti, 117
 Pelvis, female, 126
 male, 116
 renal, 78
 Penis, 8
 Pericardium, 51
 Perilymph, 266
 Periorbita, 212
 Peritoneum, 24, 71, 116, 126
 Pharynx, 198
 Philtrum, 177
 Pia mater, 231, 238
 Pineal body, 250
 Piriform lobe, 240
 Pleura, 34
 Plexus, brachial, 4
 cardiac, 62
 caudal mesenteric, 29
 cranial mesenteric, 27, 73
 choroid, 247, 259
 cœliac, 72
 lumbo-sacral, 124
 pulmonary, 62
 tympanic, 225
 Pons, 236, 256
 Porta of liver, 39
 Prepuce, 7
 Promontory, 262
 Prostate, 120
 Prostatic utricle, 121
 Puncta lacrimalia, 176
 Pupil, 218
 Pylorus, 40
 Pyramid, 240, 255

 RECESSUS ELLIPTICUS, 265
 laterales, 259
 piriformis, 202
 sphæricus, 265
 Rectum, 117, 127
 Restiform body, 256
 Retina, 218
 Rhinencephalon, 245
 Root of the lung, 50

 SACCULE, 266
 Saccus endolymphaticus, 266
 Scala tympani, 265
 vestibuli, 265
 Sclera, 216
 Scrotum, 6
 Semicircular canals, 265
 ducts, 266
 Septum, atrial, 56
 lingual, 198
 Septum—
 mediastinal, 34, 37
 nasal, 227
 pellucidum, 249
 penis, 8
 scrotal, 6
 ventricular, 56
 Sheath of rectus abdominis, 14
 Sinus—
 cavernous, 225
 coronary, 55
 dorsal petrosal, 225
 frontal, 229
 inter-cavernous, 225
 maxillary, 229
 occipital, 222
 of aorta, 60
 para-anal, 117
 renal, 76
 sagittal, 222
 straight, 222
 tonsillar, 192
 transverse, of dura mater, 222
 transverse, of pericardium, 52
 ventral petrosal, 225
 vertebral, 230
 Sole of the pes, 107
 Space, perichoroidal, 217
 subarachnoid, 231, 237
 Spaces, zonular, 219
 Spermatic cord, 7
 Spinal cord, 231
 Spleen, 40
 Stapes, 264
 Stomach, 40, 73
 Stria medullaris, 250
 terminalis, 254
 Substantia gelatinosa, 234
 nigra, 253
 perforata anterior, 241
 perforata posterior, 240
 Sulci, cerebral, 243
 longitudinal, of heart, 54
 coronary, 53
 terminalis, of heart, 56
 Sympathetic system, 68, 126
 Symphysis pelvis, 262

 TAPETUM, 217
 Tarsus, of eyelid, 176
 Teeth, 193
 Tegmentum, 252
 Tela, choroid, 249
 Tentorium cerebelli, 223
 Testis, 6

- Thalamus, 250
 Thymus, 46
 Tongue, 195
 Tonsil, palatine, 192
 pharyngeal, 198
 Trabeculæ carneæ, 57, 58
 Trachea, 63, 167
 Trigone, femoral, 86
 hypoglossal, 259
 of urinary bladder, 119
 olfactory, 241
 Tube, auditory, 199
 uterine, 76
 Tuber cinereum, 236, 240
 Tubercle, intervenous, 56
 Tunica vaginalis, 6
- UMBILICUS, 15
 Ureter, 78
 Urethra, female, 127
 male, 120
 Urinary bladder, 116, 119, 127
 Uterine tube, 76
 Uterus, 75, 127
 Utricle, of labyrinth, 266
 prostatic, 121
- VAGINA, 128
 Vallecula, epiglottic, 198
 Valve, bicuspid, 58
 of colon, 30
 of vena cava, 56
 semilunar, 62
 tricuspid, 57
 Vela, medullary, 258
 Vena or venæ—
 anonyma, 52
 arcus volaris superficialis, 142
 axillaris, 3, 140
 azygos, 52, 70, 83
 brachialis, 140
 cava caudalis, 52, 82
 cava cranialis, 52
 cephalica, 140, 142
 cephalica accessoria, 143
 circumflexa ilium profunda, 82
 cordis, 55
 digitales, 96
- Vena or venæ—
 dorsalis penis, 10
 epigastrica caudalis, 13
 epigastrica cranialis, 13
 facialis, 179
 femoralis, 86, 88
 hepaticæ, 82
 hypogastrica, 123
 iliaca communis, 82
 iliaca externa, 85
 intercostales, 32, 70
 jugularis externa, 163
 jugularis interna, 166, 191
 lingualis, 165
 lumbales, 82
 maxillaris externa, 165, 179
 maxillaris interna, 165, 187
 metatarsæ, 96
 phrenicæ, 82
 phrenicoabdominalis, 82
 portæ, 44
 reflexa, 180, 209
 renalis, 82
 saphena magna, 86
 saphena parva, 96
 sinus vertebrales longitudinales,
 230
 spermatica, 82
 temporalis superficialis, 181
 thoracica interna, 46
 Ventricle, fourth, 258
 lateral, 247
 third, 250
 of the larynx, 201, 206
 Ventricles of the heart, 54, 56, 57
 Vermis of cerebellum, 257
 Vestibular bulb, 129
 Vestibule of the labyrinth, 265
 of the larynx, 202
 of the mouth, 192
 of the nose, 229
 of the vagina, 128
 Villi, 30, 74
 Vitreous body, 219
 Vomero-nasal organ, 229
 Vulva, 128
- ZONULE, ciliary, 219



